

DATE: 31.03.2024

ADD ROLL: 02632

TO WHOM IT MAY CONCERN

THIS IS TO CERTIFY THAT HE **MR. IBNUL AFTAB**, AGE-20 YRS, CAME FOR MEDICAL CHECK-UP FROM INTERNATIONAL MARITIME ACADEMY (IMA). ON PHYSICAL EXAMINATION AND SOME RELEVANT INVESTIGATIONS HE IS PHYSICALLY AND MENTALLY FIT TO CONTINUE HIS ACADEMIC LIFE.

THIS IS FOR YOUR KIND INFORMATION AND TAKE NECESSARY ACTION PLEASE.




Dr. Mir Md. Raihan

MBBS, (DU) DFM, CCD (Birdem), PGT (Ophth)

Reg- A55144 BGD-016 (MMC)

DG Shipping Bangladesh Approved

Malaysian Medical Council Approved

General Physician

Radical Hospitals Limited

ID NO : 24030852

Date : 31/03/2024

Patient's Name : IBNUL AFTAB

Age : 20Y 2M 9D

Ref. By : DR.MIR MD.RAIHAN MBBS,(DU),CCD(BIRDEM),PGT(EYE),DFM-02632

Sex : Male

Specimen : Blood

(Relevant estimations were carried out by KT-44 Haematology Analyzer with checked manually)

HAEMATOLOGY REPORT

Parameter	Results		Reference Values	Histogram
Haemoglobin(Hb)	14.8	g/dl	M:12-16, F:10-14.0 g/dl	

ESR(Westergren)	06	mm/1st hr	M:0-10, F:0-20 mm/1st hr	
TOTAL WBC COUNT	6,100	/cumm	4,000 - 11,000 /cumm	
<u>DIFFERENTIAL COUNT</u>				
Neutrophils	57	%	(40 - 75)%	
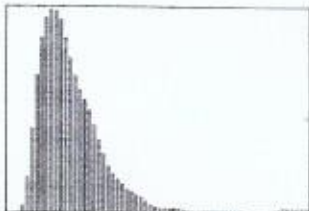

Lymphocytes	35	%	(20-45)%	
Monocytes	05	%	(2-10)%	
Eosinophils	03	%	(1-6)%	
Basophil	00	%	0-1 %	
TOTAL CIR. EOSIONOPHIL COUNT	183	/cumm	40 - 450 /cumm	

TOTAL PLATELET COUNT(PC)	191,000	/cumm	1,50,000-4,50,000 /cumm	
MPV	11.7	fL	7.0 -11.0 fL	
PDW-CV	17.1	%	10 - 18 %	
PCT	0.22	%	0.10 - 0.28	
P-LCR	40	%	9.00 - 45.00%	
P-LCC	76	x10^3/uL	13 - 129 x10^3/uL	
RBC COUNT	5.8	m/uL	M: 4.5-6.5, F: 3.8-5.8 m/uL	
HCT/PCV	49.0	%	M: 40-54%, F: 37-47%	
MCV	84.4	fL	76-94 fL	
MCH	25.6	pg	27-32 pg	
MCHC	30.3	g/dL	29-34 g/dL	
RDW SD	46	fL	30.0-57.0 fL	
RDW CV	16.3	%	10-16%	

Checked By...
Medical Technologist.
Radical Hospital Ltd.
Uttara,Dhaka.

Dr. Sumaiya Khatun
MBBS,MD (Gold Medilist) (BSMMU)
Associate Professor
Dept.Of Microbiology
East West Medical College & Hospital.

Bill No	DIA240307852	Received Date	31/03/2024
Patient's Name	IBNUL AFTAB		
Patient's Age	20Y 2M 9D	Patient's Sex	Male
Ref. by	Dr. Mir Md. Raihan MBBS,(DU),CCD(BIRDEM),PGT(Eye),DFM	AD ROLL	02632
Sample	BLOOD		

BIOCHEMISTRY REPORT

Test Name	Result	Reference Range
HbA1C	5.0 %	4.0- 6.0 %
Random Blood Sugar (RBS)	4.7 mmol/L	4.2 – 6.4 mmol/L
Serum Creatinine	0.76 mg/dl	0.3 - 1.3 mg/dl
Serum Bilirubin (Total)	0.59 mg/dl	0.2 - 1.1 mg/dl
Serum AST (SGOT)	21.0 U/L	Up to 37 U/L

REMARKS (IF ANY)

IN VIEW OF THE LIVER FUNCTION TEST RESULT, HIS BLOOD IS FREE FROM TOXIC EFFECT OF CHEMICALS.

Checked By

Medical Technologist.
Radical Hospital Ltd.



Dr. Sumaiya Khatun
MBBS, MD (Microbiology)
Associate Professor
Dept. of Microbiology
East West Medical College and Hospital.

Bill No	DIA240307852	Received Date	31/03/2024
Patient's Name	IBNUL AFTAB		
Patient's Age	20Y 2M 9D	Patient's Sex	Male
Ref. by	Dr. Mir Md. Raihan MBBS,(DU),CCD(BIRDEM),PGT(Eye),DFM	AD ROLL	02632
Sample	BLOOD		

SEROLOGICAL REPORT

Test Name

Result

HBs Ag (Method : (ICT)	Negative
HIV 1 & 2 (Method : (ICT)	Negative
VDRL	Non-reactive
TB (M.T.)	Negative

Checked By

Medical Technologist.
Radical Hospital Ltd.



Dr. Sumaiya Khatun
MBBS, MD (Microbiology)
Associate Professor
Dept. of Microbiology
East West Medical College and Hospital.

Bill No	DIA240307852	Received Date	31/03/2024
Patient's Name	IBNUL AFTAB		
Patient's Age	20Y 2M 9D	Patient's Sex	Male
Ref. by	Dr. Mir Md. Raihan MBBS,(DU),CCD(BIRDEM),PGT(Eye),DFM	AD ROLL	02632
Sample	URINE		

URINE ROUTINE EXAMINATION

PHYSICAL EXAMINATIONMICROSCOPIC EXAMINATION

Quantity	Sufficient	CELLS / HPF	
Color	Straw	R B C	Nil
Appearance	Clear	Pus Cells	0-1/HPF
Sediment	Nil	Epithelial	0-1/HPF

CHEMICAL EXAMINATIONCASTS / LPF

Reaction	Acidic	R B C	Nil
Albumin	NIL	W B C	Nil
Sugar	NIL	Epithelial	Nil
Ex.Phosphate	Nil	Granular	Nil
		Hyaline	Nil

ON REQUESTCRYSTALS & OTHERS

Bile Salt	Not Done	Urates	Nil
Bile Pigment	Not Done	Uric Acid	Nil
Ketones	Not Done	Calcium oxalate	Nil
Urobilinogen	Not Done	Amor. Phos	Nil
B.J. Protein	Not Done	Hippurate crystal	NIL

Checked By

Medical Technologis

Dr. Sumaiya Khatun

Dr. Sumaiya Khatun
MBBS, MD (Microbiology)
Associate Professor
Dept. of Microbiology



Bill No	DIA240307852	Received Date	31/03/2024
Patient's Name	IBNUL AFTAB		
Patient's Age	20Y 2M 9D	Patient's Sex	Male
Ref. by	Dr. Mir Md. Raihan MBBS,(DU),CCD(BIRDEM),PGT(Eye),DFM	AD ROLL	02632
Sample	Urine		

DRUG ABUSE TEST

METHOD: Immunochromatographic Assay (Rapid one Step Test)

Test Name	Result
-----------	--------

Drug Level of Urine

Cocaine	Negative
Morphine	Negative
Marijuana	Negative
Barbiturates	Negative
Amphetamines	Negative
Phencyclidine	Negative
Alcohol	Negative
Benzodiazepines	Negative
Methadone	Negative
Propoxyphene	Negative

Checked By


Medical Technologist
Radical Hospitals Ltd.



Dr. Sumaiya Khatun
MBBS, MD (Microbiology)
Associate Professor
Dept. of Microbiology
East West Medical College and Hospital

DEPARTMENT OF RADIOLOGY & IMAGING

ID. No. : 24030852 Receive: 31/03/2024 Print: 31/03/2024
Patient's Name : IBNUL AFTAB
Age : 20 YRS Sex : M
Refd. by : Dr. Mir Md. Raihan MBBS, (DU), CCD (BIRDEM), PGT (Eye), DFM

X-RAY OF CHEST (DIGITAL)

Diaphragm : Both hemidiaphragm are normal in position.
C-P angles are clear.

Heart : Normal in T.D.

Lung : Lung fields are clear.

Bony thorax : Reveals no abnormality.

Comments : Normal chest skiagram.



Prof. Dr. Md. Mojibor Rahman
MBBS, DMRD (Radiology & Imaging)
Head of the Department (Radiology & Imaging)
Sylhet Women's Medical College Hospital

ID: 24020579

31-03-2024 13:11:28
Male
Years

HR : 72 bpm

P : 90 ms

PR : 136 ms

QRS : 88 ms

QT/QTc : 372/408 ms

P/QRS/T : 75/85/75 °

RV5/SV1 : 1.06/0.770 mV

Diagnosis Information:

Sinus arrhythmia

Normal ECG

Report Confirmed by:



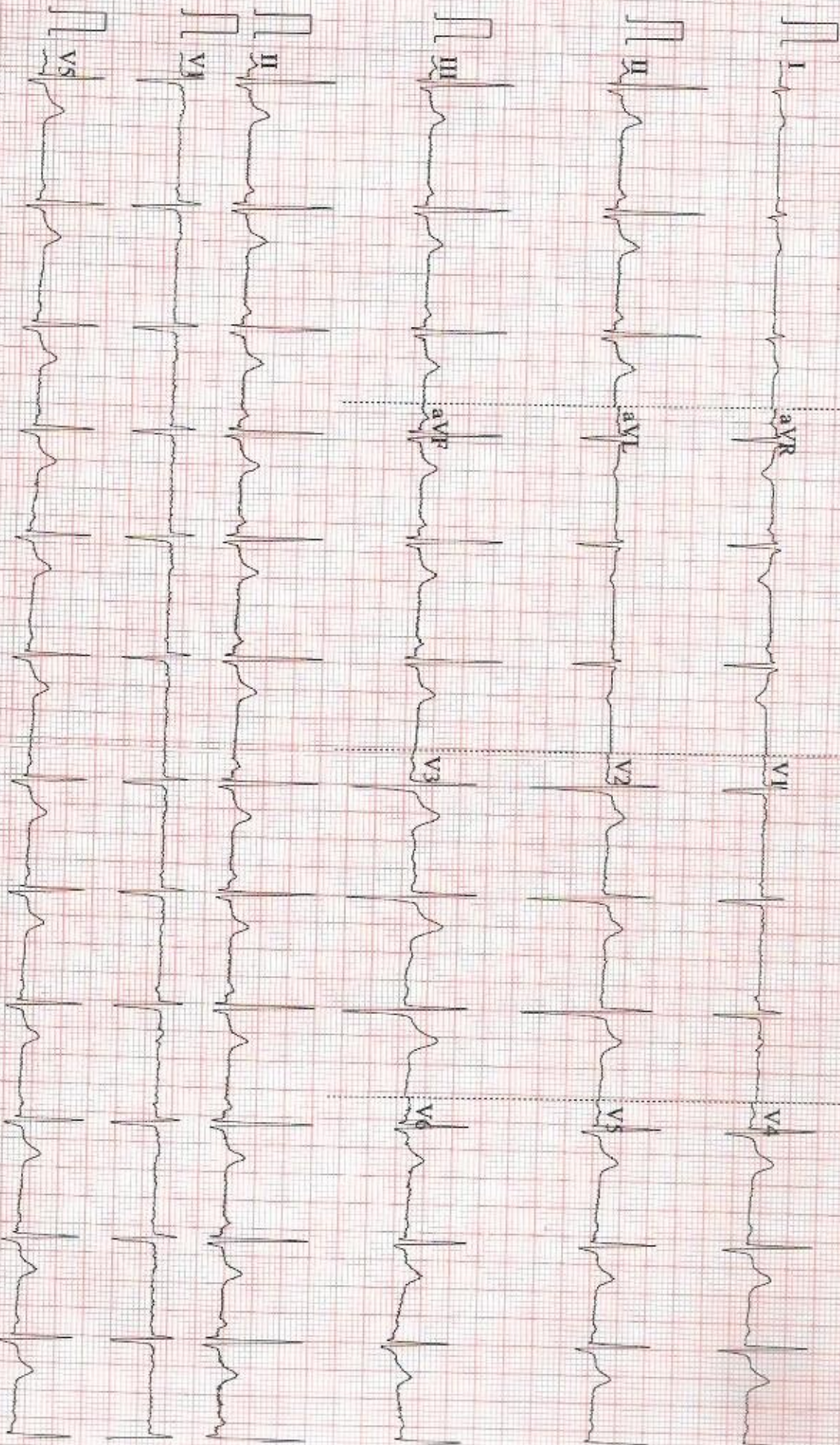

0.67-100Hz AC50 25mm/s 10mm/mV 4*2.5s+3r 72

SE-1200Express V2.21 Glasgow V28.6.0 Radical Hospital

DEPARTMENT OF RADIOLOGY & IMAGING

ID. No. : 24030852 Receive: Print: 31/03/2024
Patient's Name : IBNUL AFTAB
Age : 20 YRS Sex : M
Refd. by : Dr. Mir Md. Raihan MBBS,(DU),CCD(BIRDEM),PGT(Eye),DFM

ELECTROCARDIOGRAM (E.C.G) REPORT

Rate : 72 b/min
Rhythm : Regular
P-Wave : Normal
P-R Interval : Normal
QRS Complex : Normal
ST. Segment : Is electric
T. Wave : Normal

Impression : Findings are within normal limit.


Dr. Debashish Paul
MBBS, MD (Cardiology)
Associate Professor
Department of Cardiology
Sylhet Women's Medical College Hospital

This report has been electronically signed

Page 1 of 1