

DATE: 23.03.2024

ADD ROLL: 01087

TO WHOM IT MAY CONCERN

THIS IS TO CERTIFY THAT HE **MR. ANTOR BARUA**, AGE-20 YRS, CAME FOR MEDICAL CHECK-UP FROM INTERNATIONAL MARITIME ACADEMY (IMA). ON PHYSICAL EXAMINATION AND SOME RELEVANT INVESTIGATIONS HE IS PHYSICALLY AND MENTALLY FIT TO CONTINUE HIS ACADEMIC LIFE.

THIS IS FOR YOUR KIND INFORMATION AND TAKE NECESSARY ACTION PLEASE.



Dr. Mir Md. Raihan

MBBS, (DU) DFM, CCD (Birdem), PGT (Ophth)

Reg- A55144 BGD-016 (MMC)

DG Shipping Bangladesh Approved

Malaysian Medical Council Approved

General Physician

Radical Hospitals Limited

ID NO : 24030576

Patient's Name : ANTOR BARUA

Ref. By : DR.MIR MD.RAIHAN MBBS,(DU),CCD(BIRDEM),PGT(EYE),DFM-01087

Specimen : Blood

Date : 22/03/2024

Age : 20Y2M15D

Sex : Male

(Relevant estimations were carried out by KT-44 Haematology Analyzer with checked manually)

HAEMATOLOGY REPORT

Parameter	Results	Reference Values	Histogram
Haemoglobin(Hb)	14.9	g/dl	M:12-16, F:10-14.0 g/dl
ESR(Westergren)	04	mm/1st hr	M:0-10, F:0-20 mm/1st hr
TOTAL WBC COUNT	9,500	/cumm	4,000 - 11,000 /cumm
DIFFERENTIAL COUNT			
Neutrophils	76	%	(40 - 75)%
Lymphocytes	17	%	(20-45)%
Monocytes	04	%	(2-10)%
Eosinophils	03	%	(1-6)%
Basophil	00	%	0-1 %
TOTAL CIR. EOSINOPHIL COUNT	285	/cumm	40 - 450 /cumm
TOTAL PLATELET COUNT(PC)	297,000	/cumm	1,50,000-4,50,000 /cumm
MPV	10.9	fL	7.0 -11.0 fL
PDW-CV	16.8	%	10 - 18 %
PCT	0.32	%	0.10 - 0.28
P-LCR	34	%	9.00 - 45.00%
P-LCC	101	$\times 10^3/\mu\text{L}$	13 - 129 $\times 10^3/\mu\text{L}$
RBC COUNT	5.89	m/μL	M: 4.5-6.5, F: 3.8-5.8 m/ μL
HCT/PCV	48.6	%	M: 40-54%, F: 37-47%
MCV	82.6	fL	76-94 fL
MCH	25.3	pg	27-32 pg
MCHC	30.7	g/dL	29-34 g/dL
RDW SD	46	fL	30.0-57.0 fL
RDW CV	17.1	%	10-16%



WBC CURVE



PLT CURVE



RBC CURVE

Checked By.....
Medical Technologist.
Radical Hospital Ltd.
Uttara,Dhaka.

Dr. Sumaiya Khatun
MBBS,MD (Gold Medilist) (BSMMU)
Associate Professor
Dept.Of Microbiology
East West Medical College & Hospital.

Bill No	DIA24030576	Received Date	22/03/2024
Patient's Name	ANTOR BARUA		
Patient's Age	20Y 2M 15D	Patient's Sex	Male
Ref. by	Dr. Mir Md. Raihan MBBS,(DU),CCD(BIRDEM),PGT(Eye),DFM	CDC NO	01087
Sample	BLOOD		

BIOCHEMISTRY REPORT

Test Name	Result	Reference Range
Random Blood Sugar (RBS)	4.9 mmol/L	4.2 – 6.4 mmol/L
Serum Bilirubin (Total)	0.45 mg/dl	0.2 - 1.1 mg/dl
Serum Creatinine	0.75 mg/dl	0.3 - 1.3 mg/dl
Serum AST (SGOT)	18.0 U/L	Up to 37 U/L
HbA1C	4.8 %	4.0- 6.0 %

REMARKS (IF ANY)

IN VIEW OF THE LIVER FUNCTION TEST RESULT, HIS BLOOD IS FREE FROM TOXIC EFFECT OF CHEMICALS.

Checked By

Medical Technologist.
Radical Hospital Ltd.

Dr. Sumaiya Khatun
MBBS, MD (Microbiology)
Associate Professor
Dept. of Microbiology
East West Medical College and Hospital.

Bill No	DIA24030576	Received Date	22/03/2024
Patient's Name	ANTOR BARUA		
Patient's Age	20Y 2M 15D	Patient's Sex	Male
Ref. by	Dr. Mir Md. Raihan MBBS,(DU),CCD(BIRDEM),PGT(Eye),DFM	CDC NO	01087
Sample	BLOOD		

SEROLOGICAL REPORT

Test Name

Result

HIV 1 & 2 (Method : (ICT)	Negative
HBsAg (Method : (ICT)	Negative
VDRL	Non-reactive
TB (Method : (ICT)	Negative

Checked By 

Medical Technologist
Radical Hospitals Ltd.


Dr. Sumaiya Khatun
MBBS, MD (Microbiology)
Associate Professor
Dept. of Microbiology

East West Medical College and Hospital

Bill No	DIA24030576	Received Date	22/03/2024
Patient's Name	ANTOR BARUA		
Patient's Age	20Y 2M 15D	Patient's Sex	Male
Ref. by	Dr. Mir Md. Raihan MBBS,(DU),CCD(BIRDEM),PGT(Eye),DFM	CDC NO	01087
Sample	URINE		

URINE ROUTINE EXAMINATION**PHYSICAL EXAMINATIONMICROSCOPIC EXAMINATION**

Quantity	Sufficient	CELLS / HPF	
Color	Straw	RBC	Nil
Appearance	Clear	Pus Cells	1-2/HPF
Sediment	Nil	Epithelial	0-1/HPF

CHEMICAL EXAMINATION CASTS / LPF

Reaction	Acidic	RBC	Nil
Albumin	Nil	WBC	Nil
Sugar	Nil	Epithelial	Nil
Ex.Phosphate	Nil	Granular	Nil
		Hyaline	Nil

ON REQUESTCRYSTALS & OTHERS

Bile Salt	Not Done	Urates	Nil
Bile Pigment	Not Done	Uric Acid	Nil
Ketones	Not Done	Calcium oxalate	Nil
Urobilinogen	Not Done	Amor. Phos	Nil
B.J. Protein	Not Done	Hippurate crystal	Nil

Checked By

Medical Technologist.
Radical Hospital Ltd.

Dr. Sumaiya Khatun
 MBBS, MD (Microbiology)
 Associate Professor
 Dept. of Microbiology
 East West Medical College and Hospital.



Bill No	DIA24030576	Received Date	22/03/2024
Patient's Name	ANTOR BARUA		
Patient's Age	20Y 2M 15D	Patient's Sex	Male
Ref. by	Dr. Mir Md. Raihan MBBS,(DU),CCD(BIRDEM),PGT(Eye),DFM	CDC NO	01087
Sample	URINE		

DRUG ABUSE TEST

METHOD: Immunochromato graphic Assay (Rapid one Step Test)

Test Name	Result
-----------	--------

Drug Level of Urine

Cocaine	Negative
Morphine	Negative
Marijuana	Negative
Barbiturates	Negative
Amphetamines	Negative
Phencyclidine	Negative
Alcohol	Negative
Benzodiazepines	Negative
Methadone	Negative
Propoxyphene	Negative

Checked By

Medical Technologist.
Radical Hospital Ltd.

Dr. Sumaiya Khatun

MBBS, MD (Microbiology)
Associate Professor
Dept. of Microbiology
East West Medical College and Hospital.

DEPARTMENT OF RADIOLOGY & IMAGING

ID. No. : 24030576 Receive: 23/03/2024 Print: 23/03/2024
Patient's Name : **ANTOR BARUA**
Age : 20 YRS Sex : M
Refd. by : Dr. Mir Md. Raihan MBBS,(DU),CCD(BIRDEM),PGT(Eye),DFM

X-RAY OF CHEST (DIGITAL)

Diaphragm : Both hemidiaphragm are normal in position.
C-P angles are clear.

Heart : Normal in T.D.

Lung : Lung fields are clear.

Bony thorax : Reveals no abnormality.

Comments : Normal chest skiagram.



Prof. Dr. Md. Mojibor Rahman
MBBS. DMRD (Radiology & Imaging)
Head of the Department (Radiology & Imaging)
Sylhet Women's Medical College Hospital

ID: 24020577

22-03-2024 13:28:45

Male 20 Years

HR : 63 bpm

P : 104 ms

PR : 136 ms

QRS : 88 ms

QT/QTc : 404/414 ms

P/QRS/T : 75/57/16 °

RV5/SV1 : 2.708/1.411 mV

Diagnosis Information:

Sinus rhythm

Normal ECG

Report Confirmed by:



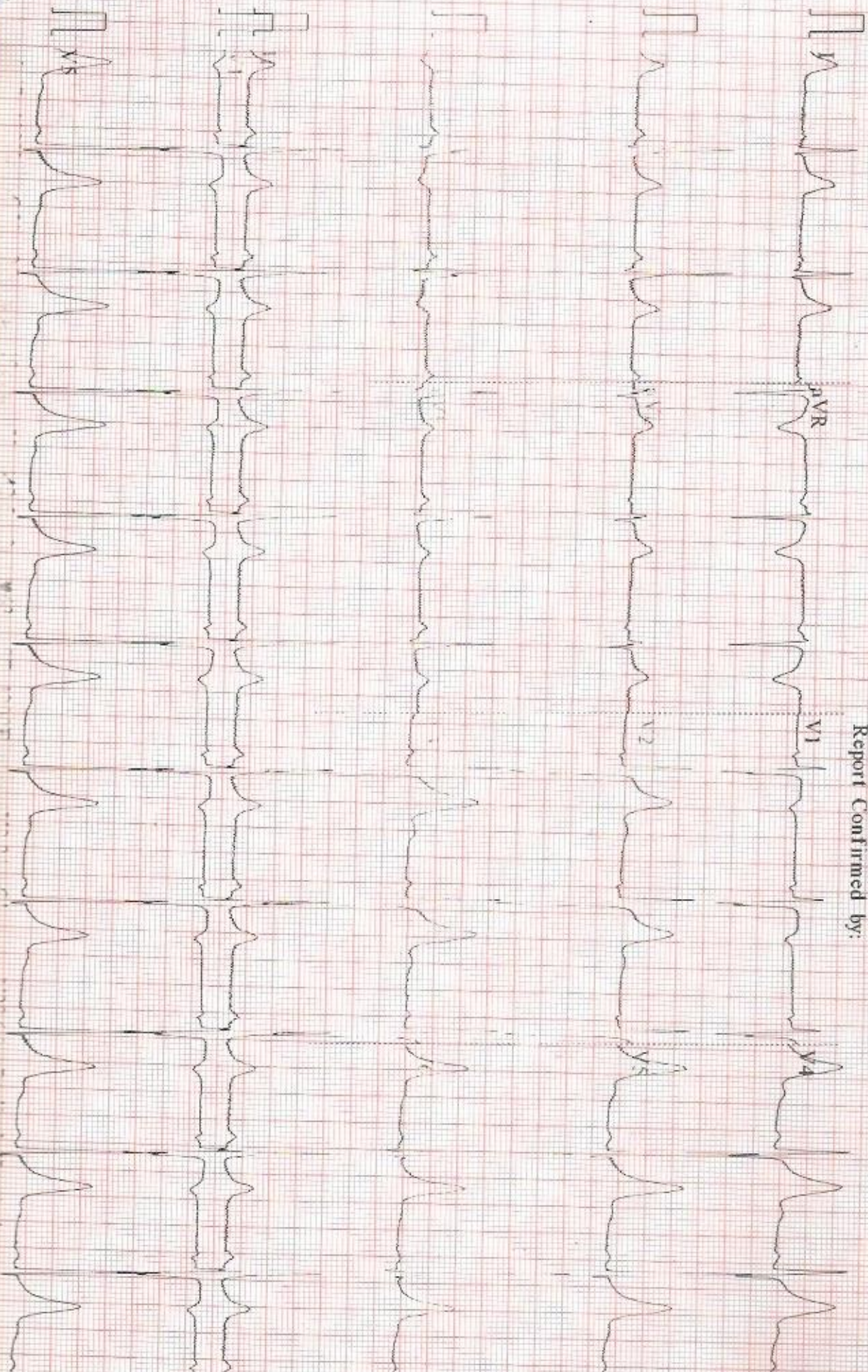

DEPARTMENT OF RADIOLOGY & IMAGING

ID. No. : 24030576 Receive: Print: 23/03/2024
Patient's Name : **ANTOR BARUA**
Age : 20 YRS Sex : M
Refd. by : Dr. Mir Md. Raihan MBBS,(DU),CCD(BIRDEM),PGT(Eye),DFM

ELECTROCARDIOGRAM (E.C.G) REPORT

Rate : 63 b/min

Rhythm : Regular

P-Wave : Normal

P-R Interval : Normal

QRS Complex : Normal

ST. Segment : Is electric

T. Wave : Normal

Impression : Findings are within normal limit.

Dr. Debashish Paul

MBBS, MD (Cardiology)

Associate Professor

Department of Cardiology

Sylhet Women's Medical College Hospital

This report has been electronically signed

Page 1 of 1