

DATE: 23.03.2024

ADD ROLL: 00612

TO WHOM IT MAY CONCERN

THIS IS TO CERTIFY THAT HE **MR. ANIMESH SAHA**, AGE-21 YRS, CAME FOR MEDICAL CHECK-UP FROM INTERNATIONAL MARITIME ACADEMY (IMA). ON PHYSICAL EXAMINATION AND SOME RELEVANT INVESTIGATIONS HE IS PHYSICALLY AND MENTALLY FIT TO CONTINUE HIS ACADEMIC LIFE.

THIS IS FOR YOUR KIND INFORMATION AND TAKE NECESSARY ACTION PLEASE.



Dr. Mir Md. Raihan

MBBS, (DU) DFM, CCD (Birdem), PGT (Ophth)

Reg- A55144 BGD-016 (MMC)

DG Shipping Bangladesh Approved

Malaysian Medical Council Approved

General Physician

Radical Hospitals Limited

ID NO : 24030544

Date : 21/03/2024

Patient's Name : ANIMESH SAHA

Age : 21Y7M26D

Ref. By : DR.MIR MD.RAIHAN MBBS,(DU),CCD(BIRDEM),PGT(EYE),DFM-00612

Sex : Male

Specimen : Blood

(Relevant estimations were carried out by KT-44 Haematology Analyzer with checked manually)

HAEMATOLOGY REPORT

Parameter	Results	Reference Values	Histogram
Haemoglobin(Hb)	15.5	g/dl	M:12-16, F:10-14.0 g/dl
ESR(Westergren)	05	mm/1st hr	M:0-10, F:0-20 mm/1st hr
TOTAL WBC COUNT	11,100	/cumm	4,000 - 11,000 /cumm
DIFFERENTIAL COUNT			
Neutrophils	77	%	(40 - 75)%
Lymphocytes	18	%	(20-45)%
Monocytes	03	%	(2-10)%
Eosinophils	02	%	(1-6)%
Basophil	00	%	0-1 %
TOTAL CIR. EOSIONOPHIL COUNT	222	/cumm	40 - 450 /cumm
TOTAL PLATELET COUNT(PC)	226,000	/cumm	1,50,000-4,50,000 /cumm
MPV	13.9	fL	7.0 - 11.0 fL
PDW-CV	17.5	%	10 - 18 %
PCT	0.31	%	0.10 - 0.28
P-LCR	51.1	%	9.00 - 45.00%
P-LCC	116	$\times 10^3/\mu\text{L}$	13 - 129 $\times 10^3/\mu\text{L}$
RBC COUNT	5.98	m/ul	M: 4.5-6.5, F: 3.8-5.8 m/ul
HCT/PCV	51.7	%	M: 40-54%, F: 37-47%
MCV	86.5	fL	76-94 fL
MCH	25.9	pg	27-32 pg
MCHC	29.9	g/dL	29-34 g/dL
RDW SD	46	fL	30.0-57.0 fL
RDW CV	16.3	%	10-16%



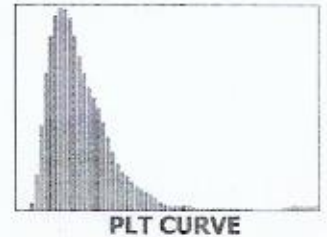

Checked By: 

Medical Technologist.
Radical Hospital Ltd.
Uttara, Dhaka.


Dr. Sumaiya Khatun
MBBS, MD (Gold Medilist) (BSMMU)
Associate Professor
Dept. Of Microbiology
East West Medical College & Hospital.

Bill No	DIA24030544	Received Date	21/03/2024
Patient's Name	ANIMESH SAHA		
Patient's Age	21Y 7M 26D	Patient's Sex	Male
Ref. by	Dr. Mir Md. Raihan MBBS, (DU), CCD(BIRDEM), PGT(Eye), DFM	AD ROLL	00612
Sample	BLOOD		

BIOCHEMISTRY REPORT

<u>Test Name</u>	<u>Result</u>	<u>Reference Range</u>
Random Blood Sugar (RBS)	5.0 mmol/L	4.2 – 6.4 mmol/L
Serum Creatinine	0.72 mg/dl	0.3 - 1.3 mg/dl
Serum Bilirubin (Total)	0.61 mg/dl	0.2 - 1.1 mg/dl
Serum AST (SGOT)	21.0 U/L	Up to 37 U/L
HbA1C	5.0 %	4.0- 6.0 %

REMARKS (IF ANY)

IN VIEW OF THE LIVER FUNCTION TEST RESULT, HIS BLOOD IS FREE FROM TOXIC EFFECT OF CHEMICALS.

Checked By

Medical Technologist,
Radical Hospital Ltd.

Dr. Sumaiya Khatun
MBBS, MD (Microbiology)
Associate Professor
Dept. of Microbiology
East West Medical College and Hospital.

Bill No	DIA24030544	Received Date	21/03/2024
Patient's Name	ANIMESH SAHA		
Patient's Age	21Y 7M 26D	Patient's Sex	Male
Ref. by	Dr. Mir Md. Raihan MBBS,(DU),CCD(BIRDEM),PGT(Eye),DFM	AD ROLL	00612
Sample	BLOOD		

BIOCHEMISTRY REPORT

Test Name	Result	Reference Range
Random Blood Sugar (RBS)	5.0 mmol/L	4.2 – 6.4 mmol/L
Serum Creatinine	0.72 mg/dl	0.3 - 1.3 mg/dl
Serum Bilirubin (Total)	0.61 mg/dl	0.2 - 1.1 mg/dl
Serum AST (SGOT)	21.0 U/L	Up to 37 U/L
HbA1C	5.0 %	4.0- 6.0 %

REMARKS (IF ANY)

IN VIEW OF THE LIVER FUNCTION TEST RESULT, HIS BLOOD IS FREE FROM TOXIC EFFECT OF CHEMICALS.

Checked By

Medical Technologist,
Radical Hospital Ltd.

Dr. Sumaiya Khatun
MBBS, MD (Microbiology)
Associate Professor
Dept. of Microbiology
East West Medical College and Hospital.



Bill No	DIA24030544	Received Date	21/03/2024
Patient's Name	ANIMESH SAHA		
Patient's Age	21Y 7M 26D	Patient's Sex	Male
Ref. by	Dr. Mir Md. Raihan MBBS,(DU),CCD(BIRDEM),PGT(Eye),DFM	AD ROLL	00612
Sample	BLOOD		

SEROLOGICAL REPORT

Test Name	Result
HBs Ag (Method : (ICT)	Negative
HIV 1 & 2 (Method : (ICT)	Negative
VDRL	Non-reactive
TB (M.T.)	Negative

RADICAL

Checked By

Medical Technologist,
Radical Hospital Ltd.

Dr. Sumaiya Khatun
MBBS, MD (Microbiology)
Associate Professor
Dept. of Microbiology
East West Medical College and Hospital.

Bill No	DIA24030544	Received Date	21/03/2024
Patient's Name	ANIMESH SAHA		
Patient's Age	21Y 7M 26D	Patient's Sex	Male
Ref. by	Dr. Mir Md. Raihan MBBS,(DU),CCD(BIRDEM),PGT(Eye),DFM	AD ROLL	00612
Sample	URINE		

URINE ROUTINE EXAMINATION

PHYSICAL EXAMINATION MICROSCOPIC EXAMINATION

Quantity	Sufficient	CELLS / HPF	
Color	Straw	RBC	Nil
Appearance	Clear	Pus Cells	0-1/HPF
Sediment	Nil	Epithelial	0-1/HPF

CHEMICAL EXAMINATION CASTS / LPF

Reaction	Acidic	RBC	Nil
Albumin	Nil	WBC	Nil
Sugar	Nil	Epithelial	Nil
Ex.Phosphate	Nil	Granular	Nil
		Hyaline	Nil

ON REQUEST CRYSTALS & OTHERS

Bile Salt	Not Done	Urates	Nil
Bile Pigment	Not Done	Uric Acid	Nil
Ketones	Not Done	Calcium oxalate	Nil
Urobilinogen	Not Done	Amor. Phos	Nil
B.J. Protein	Not Done	Hippurate crystal	Nil

Checked By

Medical Technologist.
Radical Hospital Ltd.

Dr. Sumaiya Khatun

Dr. Sumaiya Khatun
MBBS, MD (Microbiology)
Associate Professor
Dept. of Microbiology
East West Medical College and Hospital.



Bill No	DIA24030544	Received Date	21/03/2024
Patient's Name	ANIMESH SAHA		
Patient's Age	21Y 7M 26D	Patient's Sex	Male
Ref. by	Dr. Mir Md. Raihan MBBS,(DU),CCD(BIRDEM),PGT(Eye),DFM	AD ROLL	00612
Sample	URINE		

DRUG ABUSE TEST

METHOD: Immunochromato graphic Assay (Rapid one Step Test)

Test Name	Result
-----------	--------

Drug Level of Urine

Cocaine	Negative
Morphine	Negative
Marijuana	Negative
Barbiturates	Negative
Amphetamines	Negative
Phencyclidine	Negative
Alcohol	Negative
Benzodiazepines	Negative
Methadone	Negative
Propoxyphene	Negative

Checked By

Medical Technologist,
Radical Hospital Ltd.


Dr. Sumaiya Khatun
MBBS, MD (Microbiology)
Associate Professor
Dept. of Microbiology
East West Medical College and Hospital.

DEPARTMENT OF RADIOLOGY & IMAGING

ID. No. : 24030544 Receive: Print: 23/03/2024
Patient's Name : ANIMESH NSAHA
Age : 21 YRS Sex : M
Refd. by : Dr. Mir Md. Raihan MBBS,(DU),CCD(BIRDEM),PGT(Eye),DFM

ELECTROCARDIOGRAM (E.C.G) REPORT

Rate : 60 b/min

Rhythm : Regular

P-Wave : Normal

P-R Interval : Normal

QRS Complex : Normal

ST. Segment : Is electric

T. Wave : Normal

Impression : Findings are within normal limit.


Dr. Debashish Paul
MBBS, MD (Cardiology)
Associate Professor
Department of Cardiology
Sylhet Women's Medical College Hospital

This report has been electronically signed

Page 1 of 1

Provisional
Male 21 years

HR : 60 bpm
P : 100 ms
PR : 162 ms
QRS : 94 ms
QT/QTc : 396/396 ms
P/QRS/T : 59/71/37 °
RV5/SV1 : 1.518/0.552 mV

Diagnosis Information:
Sinus rhythm
Normal ECG

Report Confirmed by:



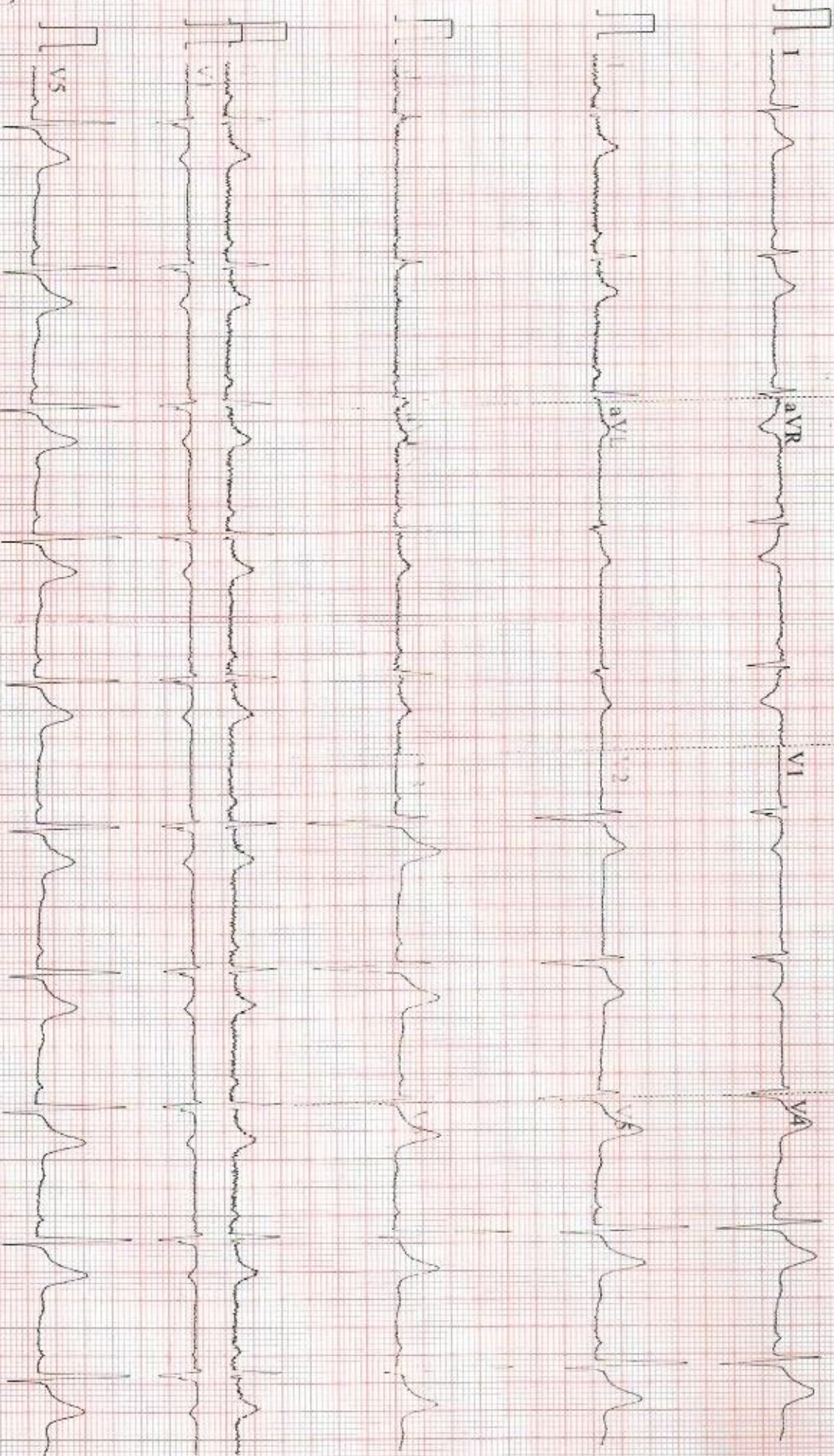

DEPARTMENT OF RADIOLOGY & IMAGING

ID. No. : 24030544 Receive: 23/03/2024 Print: 23/03/2024
Patient's Name : ANIMESH NSAHA
Age : 21 YRS Sex : M
Refd. by : Dr. Mir Md. Raihan MBBS,(DU),CCD(BIRDEM),PGT(Eye),DFM

X-RAY OF CHEST (DIGITAL)

Diaphragm : Both hemidiaphragm are normal in position.
C-P angles are clear.

Heart : Normal in T.D.

Lung : Lung fields are clear.

Bony thorax : Reveals no abnormality.

Comments : Normal chest skiagram.


Prof. Dr. Md. Mojibor Rahman
MBBS, DMRD (Radiology & Imaging)
Head of the Department (Radiology & Imaging)
Sylhet Women's Medical College Hospital