

**DATE: 29.03.2024**

**ADD ROLL: 04722**

**TO WHOM IT MAY CONCERN**

THIS IS TO CERTIFY THAT HE **MR. SHEAKH TASBEH KABIR SAMPAD**, AGE-18 YRS, CAME FOR MEDICAL CHECK-UP FROM INTERNATIONAL MARITIME ACADEMY (IMA). ON PHYSICAL EXAMINATION AND SOME RELEVANT INVESTIGATIONS HE IS PHYSICALLY AND MENTALLY FIT TO CONTINUE HIS ACADEMIC LIFE.

THIS IS FOR YOUR KIND INFORMATION AND TAKE NECESSARY ACTION PLEASE.



**Dr. Mir Md. Raihan**

MBBS, (DU) DFM, CCD (Birdem), PGT (Ophth)

Reg- A55144 BGD-016 (MMC)

**DG Shipping Bangladesh Approved**

**Malaysian Medical Council Approved**

General Physician

Radical Hospitals Limited

ID NO : 24030754

Patient's Name : SHEAKH TASBEH KABIR SAMPAD

Ref. By : DR.MIR MD.RAIHAN MBBS,(DU),CCD(BIRDEM),PGT(EYE),DFM-01939

Specimen : Blood

Date : 27/03/2024

Age : 17Y7M6D

Sex : Male

(Relevant estimations were carried out by KT-44 Haematology Analyzer with checked manually)

### HAEMATOLOGY REPORT

| Parameter                        | Results |           | Reference Values            | Histogram |
|----------------------------------|---------|-----------|-----------------------------|-----------|
| Haemoglobin(Hb)                  | 14.4    | g/dl      | M:12-16, F:10-14.0 g/dl     |           |
| ESR(Westergren)                  | 08      | mm/1st hr | M:0-10, F:0-20 mm/1st hr    |           |
| TOTAL WBC COUNT                  | 3,800   | /cumm     | 4,000 - 11,000 /cumm        |           |
| <b><u>DIFFERENTIAL COUNT</u></b> |         |           |                             |           |
| Neutrophils                      | 55      | %         | (40 - 75)%                  |           |
| Lymphocytes                      | 33      | %         | (20-45)%                    |           |
| Monocytes                        | 07      | %         | (2-10)%                     |           |
| Eosinophils                      | 05      | %         | (1-6)%                      |           |
| Basophil                         | 00      | %         | 0-1 %                       |           |
| TOTAL CIR. EOSIONOPHIL COUNT     | 190     | /cumm     | 40 - 450 /cumm              |           |
| TOTAL PLATELET COUNT(PC)         | 273,000 | /cumm     | 1,50,000-4,50,000 /cumm     |           |
| MPV                              | 9.1     | fL        | 7.0 -11.0 fL                |           |
| PDW-CV                           | 16.4    | %         | 10 - 18 %                   |           |
| PCT                              | 0.25    | %         | 0.10 - 0.28                 |           |
| P-LCR                            | 23.3    | %         | 9.00 - 45.00%               |           |
| P-LCC                            | 64      | x10^3/uL  | 13 - 129 x10^3/uL           |           |
| <b>RBC COUNT</b>                 |         |           |                             |           |
| HCT/PCV                          | 5.29    | m/ul      | M: 4.5-6.5, F: 3.8-5.8 m/ul |           |
| MCV                              | 46.1    | %         | M: 40-54%, F: 37-47%        |           |
| MCH                              | 87.1    | fL        | 76-94 fL                    |           |
| MCHC                             | 27.1    | pg        | 27-32 pg                    |           |
| RDW SD                           | 31.1    | g/dL      | 29-34 g/dL                  |           |
| RDW CV                           | 46      | fL        | 30.0-57.0 fL                |           |
|                                  | 15.8    | %         | 10-16%                      |           |

Checked By.....  
Medical Technologist  
Radical Hospital Ltd.  
Uttara,Dhaka.

Dr. Sumaiya Khatun  
MBBS,MD (Gold Medilist) (BSMMU)  
Associate Professor  
Dept.Of Microbiology  
East West Medical College & Hospital.





|                |                                                       |               |            |
|----------------|-------------------------------------------------------|---------------|------------|
| Bill No        | DIA24030754                                           | Received Date | 27/03/2024 |
| Patient's Name | SHEAKH TASBEH KABIR SAMPAD                            |               |            |
| Patient's Age  | 17Y 7M 6D                                             | Patient's Sex | Male       |
| Ref. by        | Dr. Mir Md. Raihan MBBS,(DU),CCD(BIRDEM),PGT(Eye),DFM | CDC NO        | 01939      |
| Sample         | BLOOD                                                 |               |            |

### BIOCHEMISTRY REPORT

| Test Name                | Result     | Reference Range  |
|--------------------------|------------|------------------|
| Random Blood Sugar (RBS) | 5.4 mmol/L | 4.2 – 6.4 mmol/L |
| Serum Bilirubin (Total)  | 0.55 mg/dl | 0.2 - 1.1 mg/dl  |
| Serum Creatinine         | 0.75 mg/dl | 0.3 - 1.3 mg/dl  |
| Serum AST (SGOT)         | 25.0 U/L   | Up to 37 U/L     |
| HbA1C                    | 5.1 %      | 4.0- 6.0 %       |

### REMARKS (IF ANY)

IN VIEW OF THE LIVER FUNCTION TEST RESULT, HIS BLOOD IS FREE FROM TOXIC EFFECT OF CHEMICALS.

Checked By 

Medical Technologist,  
Radical Hospital Ltd.

  
**Dr. Sumaiya Khatun**

MBBS, MD (Microbiology)  
Associate Professor  
Dept. of Microbiology  
East West Medical College and Hospital.

|                |                                                       |               |            |
|----------------|-------------------------------------------------------|---------------|------------|
| Bill No        | DIA24030754                                           | Received Date | 27/03/2024 |
| Patient's Name | SHEAKH TASBEH KABIR SAMPAD                            |               |            |
| Patient's Age  | 17Y 7M 6D                                             | Patient's Sex | Male       |
| Ref. by        | Dr. Mir Md. Raihan MBBS,(DU),CCD(BIRDEM),PGT(Eye),DFM | CDC NO        | 01939      |
| Sample         | BLOOD                                                 |               |            |

## SEROLOGICAL REPORT

| <u>Test Name</u>          | <u>Result</u> |
|---------------------------|---------------|
| HBs Ag (Method : (ICT)    | Negative      |
| HIV 1 & 2 (Method : (ICT) | Negative      |
| VDRL                      | Non-reactive  |
| TB (M.T.)                 | Negative      |

Checked By

Medical Technologist.  
Radical Hospital Ltd.

**Dr. Sumaiya Khatun**  
MBBS, MD (Microbiology)  
Associate Professor  
Dept. of Microbiology  
East West Medical College and Hospital.



|                |                                                       |               |            |
|----------------|-------------------------------------------------------|---------------|------------|
| Bill No        | DIA24030754                                           | Received Date | 27/03/2024 |
| Patient's Name | SHEAKH TASBEH KABIR SAMPAD                            |               |            |
| Patient's Age  | 17Y 7M 6D                                             | Patient's Sex | Male       |
| Ref. by        | Dr. Mir Md. Raihan MBBS,(DU),CCD(BIRDEM),PGT(Eye),DFM | CDC NO        | 01939      |
| Sample         | URINE                                                 |               |            |

**URINE ROUTINE EXAMINATION****PHYSICAL EXAMINATIONMICROSCOPIC EXAMINATION**

|            |            |             |         |
|------------|------------|-------------|---------|
| Quantity   | Sufficient | CELLS / HPF |         |
| Color      | Straw      | RBC         | Nil     |
| Appearance | Clear      | Pus Cells   | 0-1/HPF |
| Sediment   | Nil        | Epithelial  | 1-2/HPF |

**CHEMICAL EXAMINATION CASTS / LPF**

|              |        |            |     |
|--------------|--------|------------|-----|
| Reaction     | Acidic | RBC        | Nil |
| Albumin      | Nil    | WBC        | Nil |
| Sugar        | Nil    | Epithelial | Nil |
| Ex.Phosphate | Nil    | Granular   | Nil |
|              |        | Hyaline    | Nil |

**ON REQUESTCRYSTALS & OTHERS**

|              |          |                   |     |
|--------------|----------|-------------------|-----|
| Bile Salt    | Not Done | Urates            | Nil |
| Bile Pigment | Not Done | Uric Acid         | Nil |
| Ketones      | Not Done | Calcium oxalate   | Nil |
| Urobilinogen | Not Done | Amor. Phos        | Nil |
| B.J. Protein | Not Done | Hippurate crystal | Nil |

Checked By

Medical Technologist.  
Radical Hospital Ltd.

Dr. Sumaiya Khatun

MBBS, MD (Microbiology)

Associate Professor

Dept. of Microbiology

East West Medical College and Hospital.

|                |                                                       |               |            |
|----------------|-------------------------------------------------------|---------------|------------|
| Bill No        | DIA24030754                                           | Received Date | 27/03/2024 |
| Patient's Name | SHEAKH TASBEH KABIR SAMPAD                            |               |            |
| Patient's Age  | 17Y 7M 6D                                             | Patient's Sex | Male       |
| Ref. by        | Dr. Mir Md. Raihan MBBS,(DU),CCD(BIRDEM),PGT(Eye),DFM | CDC NO        | 01939      |
| Sample         | URINE                                                 |               |            |

## DRUG ABUSE TEST

METHOD: Immunochromato graphic Assay (Rapid one Step Test)

| Test Name | Result |
|-----------|--------|
|-----------|--------|

### Drug Level of Urine

|                 |          |
|-----------------|----------|
| Cocaine         | Negative |
| Morphine        | Negative |
| Marijuana       | Negative |
| Barbiturates    | Negative |
| Amphetamines    | Negative |
| Phencyclidine   | Negative |
| Alcohol         | Negative |
| Benzodiazepines | Negative |
| Methadone       | Negative |
| Propoxyphene    | Negative |

Checked By

Medical Technologist.  
Radical Hospital Ltd.

Dr. Sumaiya Khatun

MBBS, MD (Microbiology)

Associate Professor

Dept. of Microbiology

East West Medical College and Hospital.



**DEPARTMENT OF RADIOLOGY & IMAGING**

ID. No. : 24030754 Receive: 29/03/2024 Print: 29/03/2024  
Patient's Name : **SHEAKH TASBEH KABIR SAMPAD**  
Age : 18 YRS Sex : M  
Refd. by : Dr. Mir Md. Raihan MBBS,(DU),CCD(BIRDEM),PGT(Eye),DFM

**X-RAY OF CHEST (DIGITAL)**

Diaphragm : Both hemidiaphragm are normal in position.  
C-P angles are clear.

Heart : Normal in T.D.

Lung : Lung fields are clear.

Bony thorax : Reveals no abnormality.

Comments : Normal chest skiagram.



**Prof. Dr. Md. Mojibor Rahman**  
MBBS, DMRD (Radiology & Imaging)  
Head of the Department (Radiology & Imaging)  
Sylhet Women's Medical College Hospital

This report has been electronically signed.

Page of 1

Shah Makhdum  
Male 18 Years  
Examined

27-01-2024 10:50 AM  
HR : 68 bpm  
PR : 98 ms  
QRS : 126 ms  
QT/QTc : 82 ms  
P/QRS/T : 366/390 ms  
RV5/SV1 : 56/54/39  
RV5/SV1 : 2.20/1.04 mV

Diagnosis Information:  
Sinus rhythm  
Normal ECG

Report Confirmed by:





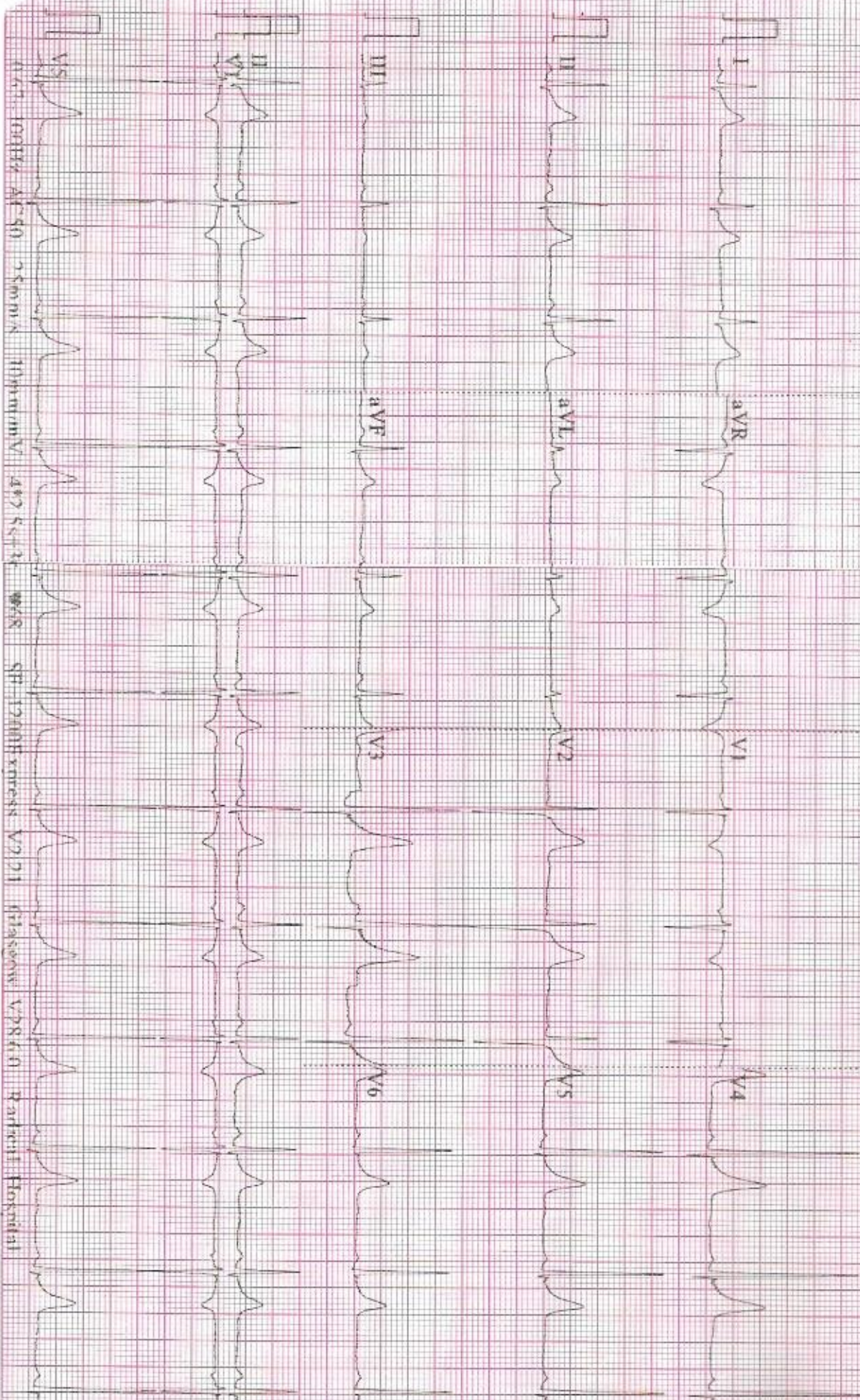

**DEPARTMENT OF RADIOLOGY & IMAGING**

ID. No. : 24030754 Receive: Print: 29/03/2024  
Patient's Name : SHEAKH TASBEH KABIR SAMPAD  
Age : 18 YRS Sex : M  
Refd. by : Dr. Mir Md. Raihan MBBS,(DU),CCD(BIRDEM),PGT(Eye),DFM

**ELECTROCARDIOGRAM (E.C.G) REPORT**

Rate : 68 b/min  
Rhythm : Regular  
P-Wave : Normal  
P-R Interval : Normal  
QRS Complex : Normal  
ST. Segment : Is electric  
T. Wave : Normal

Impression : Findings are within normal limit.

  
**Dr. Debashish Paul**  
MBBS, MD (Cardiology)  
Associate Professor  
Department of Cardiology  
Sylhet Women's Medical College Hospital

This report has been electronically signed

Page 1 of 1