

DATE: 25.03.2024

ADD ROLL: 00963

TO WHOM IT MAY CONCERN

THIS IS TO CERTIFY THAT HE **MR. SHAHRIAR SHOVO**, AGE-19 YRS, CAME FOR MEDICAL CHECK-UP FROM INTERNATIONAL MARITIME ACADEMY (IMA). ON PHYSICAL EXAMINATION AND SOME RELEVANT INVESTIGATIONS HE IS PHYSICALLY AND MENTALLY FIT TO CONTINUE HIS ACADEMIC LIFE.

THIS IS FOR YOUR KIND INFORMATION AND TAKE NECESSARY ACTION PLEASE.



Dr. Mir Md. Raihan

MBBS, (DU) DFM, CCD (Birdem), PGT (Ophth)

Reg- A55144 BGD-016 (MMC)

DG Shipping Bangladesh Approved

Malaysian Medical Council Approved

General Physician

Radical Hospitals Limited

ID NO : 24030706

Date : 25/03/2024

Patient's Name : SHAHRIAR SHOVO

Age : 19Y 3M 15D

Ref. By : DR.MIR MD.RAIHAN MBBS,(DU),CCD(BIRDEM),PGT(EYE),DFM-AD ROLL 963

Sex : Male

Specimen : Blood

(Relevant estimations were carried out by KT-44 Haematology Analyzer with checked manually)

HAEMATOLOGY REPORT

Parameter	Results	Reference Values	Histogram
Haemoglobin(Hb)	16.0 g/dl	M:12-16, F:10-14.0 g/dl	

ESR(Westergren)	08 mm/1st hr	M:0-10, F:0-20 mm/1st hr	
TOTAL WBC COUNT	10,200 /cumm	4,000 - 11,000 /cumm	

<u>DIFFERENTIAL COUNT</u>			
Neutrophils	82 %	(40 - 75)%	

Lymphocytes	13 %	(20-45)%	
Monocytes	03 %	(2-10)%	
Eosinophils	02 %	(1-6)%	
Basophil	00 %	0-1 %	
TOTAL CIR. EOSIONOPHIL COUNT	294 /cumm	40 - 450 /cumm	
TOTAL PLATELET COUNT(PC)	380,000 /cumm	1,50,000-4,50,000 /cumm	
MPV	8.8 fL	7.0 -11.0 fL	
PDW-CV	16.2 %	10 - 18 %	
PCT	0.34 %	0.10 - 0.28	
P-LCR	19.3 %	9.00 - 45.00%	
P-LCC	73 x10 ³ /uL	13 - 129 x10 ³ /uL	
RBC COUNT	5.78 m/uL	M: 4.5-6.5, F: 3.8-5.8 m/uL	
HCT/PCV	51.5 %	M: 40-54%, F: 37-47%	
MCV	89.1 fL	76-94 fL	
MCH	28.3 pg	27-32 pg	
MCHC	31.8 g/dL	29-34 g/dL	
RDW SD	50 fL	30.0-57.0 fL	
RDW CV	17.2 %	10-16%	

Checked By.....
 Medical Technologist.
 Redical Hospital Ltd.
 Uttara,Dhaka.

Dr. Sumaiya Khatun
 MBBS,MD (Gold Medilist) (BSMMU)
 Associate Professor
 Dept.Of Microbiology
 East West Medical College & Hospital.

Bill No	DIA24030706	Received Date	25/03/2024
Patient's Name	SHAHRIAR SHOVO		
Patient's Age	19Y 3M 15D	Patient's Sex	Male
Ref. by	Dr. Mir Md. Raihan MBBS,(DU),CCD(BIRDEM),PGT(Eye),DFM	AD ROLL	963
Sample	BLOOD		

BIOCHEMISTRY REPORT

<u>Test Name</u>	<u>Result</u>	<u>Reference Range</u>
Random Blood Sugar (RBS)	5.0 mmol/L	4.2 – 6.4 mmol/L
Serum Creatinine	0.70 mg/dl	0.3 - 1.3 mg/dl
Serum Bilirubin (Total)	0.57 mg/dl	0.2 - 1.1 mg/dl
Serum AST (SGOT)	24.0 U/L	Up to 37 U/L
HbA1C	4.5 %	4.0- 6.0 %

REMARKS (IF ANY)

IN VIEW OF THE LIVER FUNCTION TEST RESULT, HIS BLOOD IS FREE FROM TOXIC EFFECT OF CHEMICALS.

Checked By

Medical Technologist.
Radical Hospital Ltd.


Dr. Sumaiya Khatun
MBBS, MD (Microbiology)
Associate Professor
Dept. of Microbiology
East West Medical College and Hospital.

Bill No	DIA24030706	Received Date	25/03/2024
Patient's Name	SHAHRIAR SHOVO		
Patient's Age	19Y 3M 15D	Patient's Sex	Male
Ref. by	Dr. Mir Md. Raihan MBBS,(DU),CCD(BIRDEM),PGT(Eye),DFM	AD ROLL	963
Sample	BLOOD		

SEROLOGICAL REPORT

<u>Test Name</u>	<u>Result</u>
HBs Ag (Method : (ICT)	Negative
HIV 1 & 2 (Method : (ICT)	Negative
VDRL	Non-reactive
TB (M.T.)	Negative

Checked By

Medical Technologist,
Radical Hospital Ltd.

Dr. Sumaiya Khatun

MBBS, MD (Microbiology)

Associate Professor

Dept. of Microbiology

East West Medical College and Hospital.

Bill No	DIA24030706	Received Date	25/03/2024
Patient's Name	SHAHRIAR SHOVO		
Patient's Age	19Y 3M 15D	Patient's Sex	Male
Ref. by	Dr. Mir Md. Raihan MBBS,(DU),CCD(BIRDEM),PGT(Eye),DFM	AD ROLL	963
Sample	URINE		

DRUG ABUSE TEST

METHOD: Immunochromato graphic Assay (Rapid one Step Test)

Test Name	Result
Drug Level of Urine	
Cocaine	Negative
Morphine	Negative
Marijuana	Negative
Barbiturates	Negative
Amphetamines	Negative
Phencyclidine	Negative
Alcohol	Negative
Benzodiazepines	Negative
Methadone	Negative
Propoxyphene	Negative

Checked By

Medical Technologist.
Radical Hospital Ltd. **Dr. Sumaiya Khatun**
MBBS, MD (Microbiology)
Associate Professor
Dept. of Microbiology
East West Medical College and Hospital.



Bill No	DIA24030706	Received Date	25/03/2024
Patient's Name	SHAHRIAR SHOVO		
Patient's Age	19Y 3M 15D	Patient's Sex	Male
Ref. by	Dr. Mir Md. Raihan MBBS,(DU),CCD(BIRDEM),PGT(Eye),DFM	AD ROLL	963
Sample	URINE		

URINE ROUTINE EXAMINATION

PHYSICAL EXAMINATIONMICROSCOPIC EXAMINATION

Quantity	Sufficient	CELLS / HPF	
Color	Straw	RBC	Nil
Appearance	Clear	Pus Cells	0-1/HPF
Sediment	Nil	Epithelial	1-2/HPF

CHEMICAL EXAMINATION CASTS / LPF

Reaction	Acidic	RBC	Nil
Albumin	Nil	WBC	Nil
Sugar	Nil	Epithelial	Nil
Ex.Phosphate	Nil	Granular	Nil
		Hyaline	Nil

ON REQUESTCRYSTALS & OTHERS

Bile Salt	Not Done	Urates	Nil
Bile Pigment	Not Done	Uric Acid	Nil
Ketones	Not Done	Calcium oxalate	Nil
Urobilinogen	Not Done	Amor. Phos	Nil
B.J. Protein	Not Done	Hippurate crystal	Nil

Checked By

Medical Technologist.
Radical Hospital Ltd.

Dr. Sumaiya Khatun
 MBBS, MD (Microbiology)
 Associate Professor
 Dept. of Microbiology
 East West Medical College and Hospital.

DEPARTMENT OF RADIOLOGY & IMAGING

ID. No. : 24030706 Receive: Print: 25/03/2024
Patient's Name : SHAHRIAR SHOVO
Age : 19 YRS Sex : M
Refd. by : Dr. Mir Md. Raihan MBBS,(DU),CCD(BIRDEM),PGT(Eye),DFM

ELECTROCARDIOGRAM (E.C.G) REPORT

Rate : 80 b/min

Rhythm : Regular

P-Wave : Normal

P-R Interval : Normal

QRS Complex : Normal

ST. Segment : Is electric

T. Wave : Normal

Impression : Findings are within normal limit.



Dr. Debashish Paul

MBBS, MD (Cardiology)

Associate Professor

Department of Cardiology

Sylhet Women's Medical College Hospital

This report has been electronically signed

Page 1 of 1

ID: 24020578

25-03-2024 17:40:20

Male 29 Years

Shahmirza Shoro

HR	: 80	bpm
P	: 106	ms
PR	: 122	ms
QRS	: 94	ms
QT/QTc	: 352/406	ms
P/QRS/T	: 64/74/38	°
RV5/SV1	: 3.13/2.03/2.0	mV

Diagnosis Information:
Sinus rhythm
Normal ECG

Report Confirmed by:



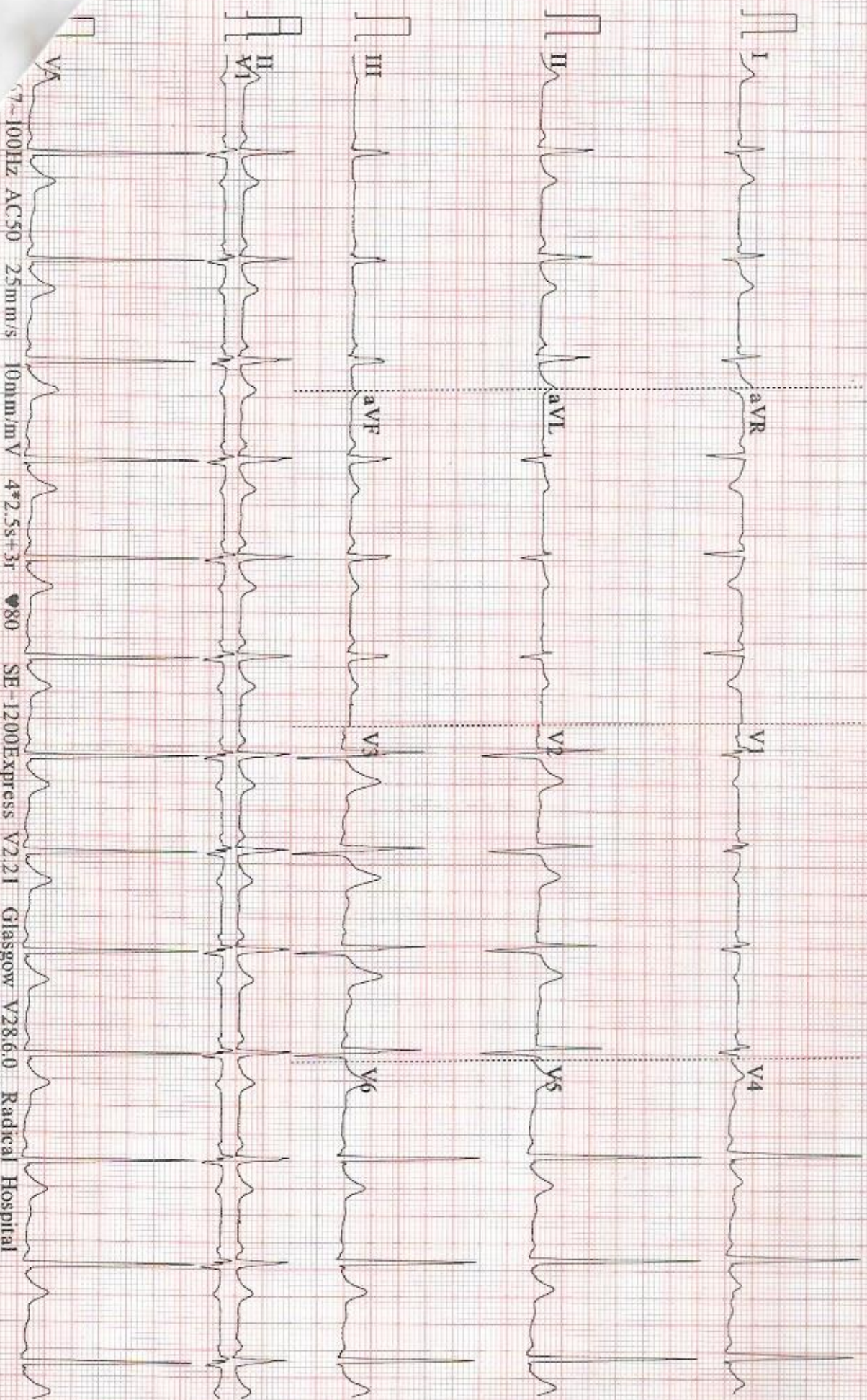

DEPARTMENT OF RADIOLOGY & IMAGING

ID. No. : 24030706 Receive: 25/03/2024 Print: 25/03/2024
Patient's Name : **SHAHRIAR SHOVO**
Age : 19 YRS Sex : M
Refd. by : Dr. Mir Md. Raihan MBBS,(DU),CCD(BIRDEM),PGT(Eye),DFM

X-RAY OF CHEST (DIGITAL)

Diaphragm : Both hemidiaphragm are normal in position.
C-P angles are clear.

Heart : Normal in T.D.

Lung : Lung fields are clear.

Bony thorax : Reveals no abnormality.

Comments : Normal chest skiagram.


Prof. Dr. Md. Mojibor Rahman
MBBS, DMRD (Radiology & Imaging)
Head of the Department (Radiology & Imaging)
Sylhet Women's Medical College Hospital

This report has been electronically signed.

Page of 1