

DATE: 23.03.2024

ADD ROLL: 00768

TO WHOM IT MAY CONCERN

THIS IS TO CERTIFY THAT HE **MR. MD NAFIZUR RAHMAN SAJIN**, AGE-19 YRS, CAME FOR MEDICAL CHECK-UP FROM INTERNATIONAL MARITIME ACADEMY (IMA). ON PHYSICAL EXAMINATION AND SOME RELEVANT INVESTIGATIONS HE IS PHYSICALLY AND MENTALLY FIT TO CONTINUE HIS ACADEMIC LIFE.

THIS IS FOR YOUR KIND INFORMATION AND TAKE NECESSARY ACTION PLEASE.



Dr. Mir Md. Raihan

MBBS, (DU) DFM, CCD (Birdem), PGT (Ophth)

Reg- A55144 BGD-016 (MMC)

DG Shipping Bangladesh Approved

Malaysian Medical Council Approved

General Physician

Radical Hospitals Limited

ID NO : 24030545

Patient's Name : MD.NAFIZUR RAHMAN SAJIN

Ref. By : DR.MIR MD.RAIHAN MBBS,(DU),CCD(BIRDEM),PGT(EYE),DFM-00768

Specimen : Blood

Date : 21/03/2024

Age : 19Y3M6D

Sex : Male

(Relevant estimations were carried out by KT-44 Haematology Analyzer with checked manually)

HAEMATOLOGY REPORT

Parameter	Results	Reference Values	Histogram
Haemoglobin(Hb)	14.1 g/dl	M:12-16, F:10-14.0 g/dl	

ESR(Westergren)	06 mm/1st hr	M:0-10, F:0-20 mm/1st hr	
TOTAL WBC COUNT	7,400 /cumm	4,000 - 11,000 /cumm	
<u>DIFFERENTIAL COUNT</u>			

Neutrophils	78 %	(40 - 75)%	
Lymphocytes	13 %	(20-45)%	
Monocytes	05 %	(2-10)%	

Eosinophils	04 %	(1-6)%	
Basophil	00 %	0-1 %	
TOTAL CIR. EOSINOPHIL COUNT	296 /cumm	40 - 450 /cumm	
TOTAL PLATELET COUNT(PC)	171,000 /cumm	1,50,000-4,50,000 /cumm	
MPV	14.9 fL	7.0 -11.0 fL	
PDW-CV	17.4 %	10 - 18 %	
PCT	0.26 %	0.10 - 0.28	
P-LCR	59.8 %	9.00 - 45.00%	
P-LCC	102 x10 ³ /uL	13 - 129 x10 ³ /uL	
RBC COUNT	5.66 m/uL	M: 4.5-6.5, F: 3.8-5.8 m/uL	
HCT/PCV	46.9 %	M: 40-54%, F: 37-47%	
MCV	82.9 fL	76-94 fL	
MCH	24.9 pg	27-32 pg	
MCHC	30.1 g/dL	29-34 g/dL	
RDW SD	50 fL	30.0-57.0 fL	
RDW CV	18.2 %	10-16%	

Checked By.....
Medical Technologist.
Radical Hospital Ltd.
Uttara,Dhaka.

Dr. Sumaiya Khatun
MBBS,MD (Gold Medilist) (BSMMU)
Associate Professor
Dept.Of Microbiology
East West Medical College & Hospital.

Bill No	DIA24030545	Received Date	21/03/2024
Patient's Name	MD NAFIZUR RAHMAN SAJIN		
Patient's Age	19Y 3M 6D	Patient's Sex	Male
Ref. by	Dr. Mir Md. Raihan MBBS,(DU),CCD(BIRDEM),PGT(Eye),DFM	AD ROLL	00768
Sample	BLOOD		

BIOCHEMISTRY REPORT

Test Name	Result	Reference Range
Random Blood Sugar (RBS)	4.9 mmol/L	4.2 – 6.4 mmol/L
Serum Creatinine	0.91 mg/dl	0.3 - 1.3 mg/dl
Serum Bilirubin (Total)	0.65 mg/dl	0.2 - 1.1 mg/dl
Serum AST (SGOT)	22.0 U/L	Up to 37 U/L
HbA1C	5.0 %	4.0- 6.0 %

REMARKS (IF ANY)

IN VIEW OF THE LIVER FUNCTION TEST RESULT, HIS BLOOD IS FREE FROM TOXIC EFFECT OF CHEMICALS.

Checked By

Medical Technologist,
Radical Hospital Ltd.


Dr. Sumaiya Khatun
 MBBS, MD (Microbiology)
 Associate Professor
 Dept. of Microbiology
 East West Medical College and Hospital.

Bill No	DIA24030545	Received Date	21/03/2024
Patient's Name	MD NAFIZUR RAHMAN SAJIN		
Patient's Age	19Y 3M 6D	Patient's Sex	Male
Ref. by	Dr. Mir Md. Raihan MBBS,(DU),CCD(BIRDEM),PGT(Eye),DFM		AD ROLL
Sample	BLOOD		00768

SEROLOGICAL REPORT

Test Name	Result
HBs Ag (Method : (ICT)	Negative
HIV 1 & 2 (Method : (ICT)	Negative
VDRL	Non-reactive
TB (M.T.)	Negative

Checked By

Medical Technologist.
Radical Hospital Ltd.

Dr. Sumaiya Khatun
Dr. Sumaiya Khatun
MBBS, MD (Microbiology)
Associate Professor
Dept. of Microbiology
East West Medical College and Hospital.

Bill No	DIA24030545	Received Date	21/03/2024
Patient's Name	MD NAFIZUR RAHMAN SAJIN		
Patient's Age	19Y 3M 6D	Patient's Sex	Male
Ref. by	Dr. Mir Md. Raihan MBBS,(DU),CCD(BIRDEM),PGT(Eye),DFM	AD ROLL	00768
Sample	URINE		

URINE ROUTINE EXAMINATION

PHYSICAL EXAMINATIONMICROSCOPIC EXAMINATION

Quantity	Sufficient	CELLS / HPF	
Color	Straw	RBC	Nil
Appearance	Clear	Pus Cells	0-1/HPF
Sediment	Nil	Epithelial	0-1/HPF

CHEMICAL EXAMINATION CASTS / LPF

Reaction	Acidic	RBC	Nil
Albumin	Nil	WBC	Nil
Sugar	Nil	Epithelial	Nil
Ex.Phosphate	Nil	Granular	Nil
		Hyaline	Nil

ON REQUESTCRYSTALS & OTHERS

Bile Salt	Not Done	Urates	Nil
Bile Pigment	Not Done	Uric Acid	Nil
Ketones	Not Done	Calcium oxalate	Nil
Urobilinogen	Not Done	Amor. Phos	Nil
B.J. Protein	Not Done	Hippurate crystal	Nil

Checked By

Medical Technologist.
Radical Hospital Ltd.

Dr. Sumaiya Khatun
Dr. Sumaiya Khatun
MBBS, MD (Microbiology)
Associate Professor
Dept. of Microbiology
East West Medical College and Hospital.

Bill No	DIA24030545	Received Date	21/03/2024
Patient's Name	MD NAFIZUR RAHMAN SAJIN		
Patient's Age	19Y 3M 6D	Patient's Sex	Male
Ref. by	Dr. Mir Md. Raihan MBBS,(DU),CCD(BIRDEM),PGT(Eye),DFM	AD ROLL	00768
Sample	URINE		

DRUG ABUSE TEST

METHOD: Immunochromato graphic Assay (Rapid one Step Test)

Test Name	Result
-----------	--------

Drug Level of Urine

Cocaine	Negative
Morphine	Negative
Marijuana	Negative
Barbiturates	Negative
Amphetamines	Negative
Phencyclidine	Negative
Alcohol	Negative
Benzodiazepines	Negative
Methadone	Negative
Propoxyphene	Negative

Checked By

Medical Technologist.
Radical Hospital Ltd.


Dr. Sumaiya Khatun
 MBBS, MD (Microbiology)
 Associate Professor
 Dept. of Microbiology
 East West Medical College and Hospital.

DEPARTMENT OF RADIOLOGY & IMAGING

ID. No. : 24030545 Receive: Print: 23/03/2024
Patient's Name : MD NAFIZUR RAHMAN SAJIN
Age : 19 YRS Sex : M
Refd. by : Dr. Mir Md. Raihan MBBS,(DU),CCD(BIRDEM),PGT(Eye),DFM

ELECTROCARDIOGRAM (E.C.G) REPORT

Rate : 69 b/min
Rhythm : Regular
P-Wave : Normal
P-R Interval : Normal
QRS Complex : Normal
ST. Segment : Is electric
T. Wave : Normal

Impression : Findings are within normal limit.


Dr. Debashish Paul
MBBS, MD (Cardiology)
Associate Professor
Department of Cardiology
Sylhet Women's Medical College Hospital

This report has been electronically signed

Page 1 of 1

ID: 24020577

22-03-2024 13:29:11

Male 29 Years

Rad. Mahmud

Set in

HR : 69 bpm
P : 100 ms
PR : 136 ms
QRS : 86 ms
QT/QTc : 402/431 ms
P/QRS/T : 74/56/17 °
RV5/SV1 : 2.651/1.390 mV

Diagnosis Information:
Sinus rhythm
Normal ECG

Report Confirmed by:



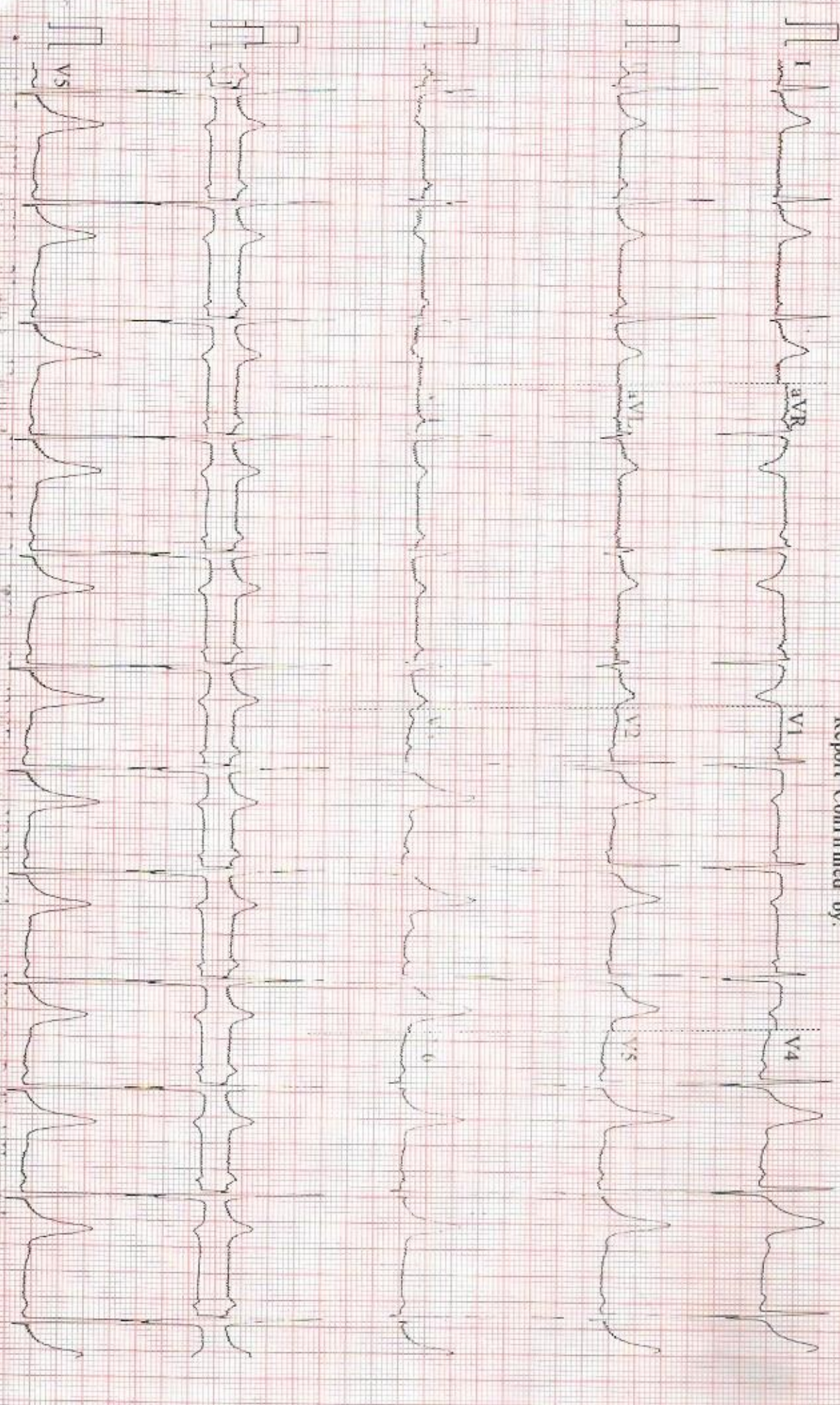

DEPARTMENT OF RADIOLOGY & IMAGING

ID. No. : 24030545 Receive: 23/03/2024 Print: 23/03/2024
Patient's Name : MD NAFIZUR RAHMAN SAJIN
Age : 19 YRS Sex : M
Refd. by : Dr. Mir Md. Raihan MBBS, (DU), CCD (BIRDEM), PGT (Eye), DFM

X-RAY OF CHEST (DIGITAL)

Diaphragm : Both hemidiaphragm are normal in position.
C-P angles are clear.

Heart : Normal in T.D.

Lung : Lung fields are clear.

Bony thorax : Reveals no abnormality.

Comments : Normal chest skiagram.

Prof. Dr. Md. Mojibor Rahman
MBBS, DMRD (Radiology & Imaging)
Head of the Department (Radiology & Imaging)
Sylhet Women's Medical College Hospital

This report has been electronically signed.

Page of 1