

DATE: 25.03.2024

ADD ROLL: 00224

TO WHOM IT MAY CONCERN

THIS IS TO CERTIFY THAT HE **MR. MD ASIFUR ALAM**, AGE-18 YRS, CAME FOR MEDICAL CHECK-UP FROM INTERNATIONAL MARITIME ACADEMY (IMA). ON PHYSICAL EXAMINATION AND SOME RELEVANT INVESTIGATIONS HE IS PHYSICALLY AND MENTALLY FIT TO CONTINUE HIS ACADEMIC LIFE.

THIS IS FOR YOUR KIND INFORMATION AND TAKE NECESSARY ACTION PLEASE.



Dr. Mir Md. Raihan

MBBS, (DU) DFM, CCD (Birdem), PGT (Ophth)

Reg- A55144 BGD-016 (MMC)

DG Shipping Bangladesh Approved

Malaysian Medical Council Approved

General Physician

Radical Hospitals Limited

ID NO : 24030705

Date : 25/03/2024

Patient's Name : MD. ASIFUR ALAM

Age : 18Y 10M 12D

Ref. By : Dr. Mir Md. Raihan MBBS,(DU),CCD(BIRDEM),PGT(Eye),DMF-AD ROLL 224

Sex : Male

Specimen : Blood

(Relevant estimations were carried out by KT-44 Haematology Analyzer with checked manually)

HAEMATOLOGY REPORT

Parameter	Results	Reference Values	Histogram
Haemoglobin(Hb)	12.8	g/dl	M:12-16, F:10-14.0 g/dl
ESR(Westergren)	09	mm/1st hr	M:0-10, F:0-20 mm/1st hr
TOTAL WBC COUNT	6,600	/cumm	4,000 - 11,000 /cumm
DIFFERENTIAL COUNT			
Neutrophils	65	%	(40 - 75)%
Lymphocytes	25	%	(20-45)%
Monocytes	06	%	(2-10)%
Eosinophils	04	%	(1-6)%
Basophil	00	%	0-1 %
TOTAL CIR. EOSIONOPHIL COUNT	264	/cumm	40 - 450 /cumm
TOTAL PLATELET COUNT(PC)	288,000	/cumm	1,50,000-4,50,000 /cumm
MPV	10.9	fL	7.0 -11.0 fL
PDW-CV	16.5	%	10 - 18 %
PCT	0.31	%	0.10 - 0.28
P-LCR	34.2	%	9.00 - 45.00%
P-LCC	98	$\times 10^3/\mu\text{L}$	13 - 129 $\times 10^3/\mu\text{L}$
RBC COUNT	5.78	m/ μL	M: 4.5-6.5, F: 3.8-5.8 m/ μL
HCT/PCV	44.6	%	M: 40-54%, F: 37-47%
MCV	77.1	fL	76-94 fL
MCH	22.1	pg	27-32 pg
MCHC	28.7	g/dL	29-34 g/dL
RDW SD	46	fL	30.0-57.0 fL
RDW CV	18	%	10-16%



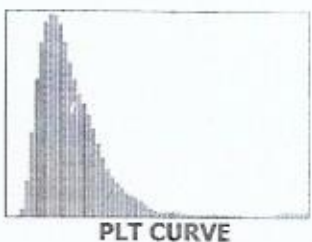

Checked By.....
Medical Technologist.
Radical Hospital Ltd.
Uttara,Dhaka.

Dr. Sumaiya Khatun
MBBS,MD (Gold Medilist) (BSMMU)
Associate Professor
Dept.Of Microbiology
East West Medical College & Hospital.

Bill No	DIA24030705	Received Date	25/03/2024
Patient's Name	MD ASIFUR ALAM		
Patient's Age	18Y 10M 12	Patient's Sex	Male
Ref. by	Dr. Mir Md. Raihan MBBS,(DU),CCD(BIRDEM),PGT(Eye),DFM	AD ROLL	224
Sample	BLOOD		

BIOCHEMISTRY REPORT

<u>Test Name</u>	<u>Result</u>	<u>Reference Range</u>
Random Blood Sugar (RBS)	4.5 mmol/L	4.2 – 6.4 mmol/L
Serum Creatinine	0.69 mg/dl	0.3 - 1.3 mg/dl
Serum Bilirubin (Total)	0.45 mg/dl	0.2 - 1.1 mg/dl
Serum AST (SGOT)	22.0 U/L	Up to 37 U/L
HbA1C	4.2 %	4.0- 6.0 %

REMARKS (IF ANY)

IN VIEW OF THE LIVER FUNCTION TEST RESULT, HIS BLOOD IS FREE FROM TOXIC EFFECT OF CHEMICALS.

Checked By

Medical Technologist,
Radical Hospital Ltd.

Dr. Sumaiya Khatun
MBBS, MD (Microbiology)
Associate Professor
Dept. of Microbiology
East West Medical College and Hospital.

Bill No	DIA24030705	Received Date	25/03/2024
Patient's Name	MD ASIFUR ALAM		
Patient's Age	18Y 10M 12	Patient's Sex	Male
Ref. by	Dr. Mir Md. Raihan MBBS,(DU),CCD(BIRDEM),PGT(Eye),DFM	AD ROLL	224
Sample	BLOOD		

SEROLOGICAL REPORT

<u>Test Name</u>	<u>Result</u>
HBs Ag (Method : (ICT)	Negative
HIV 1 & 2 (Method : (ICT)	Negative
VDRL	Non-reactive
TB (M.T.)	Negative

Checked By

Medical Technologist,
Radical Hospital Ltd.


Dr. Sumaiya Khatun
 MBBS, MD (Microbiology)
 Associate Professor
 Dept. of Microbiology
 East West Medical College and Hospital.

Bill No	DIA24030705	Received Date	25/03/2024
Patient's Name	MD ASIFUR ALAM		
Patient's Age	18Y 10M 12	Patient's Sex	Male
Ref. by	Dr. Mir Md. Raihan MBBS,(DU),CCD(BIRDEM),PGT(Eye),DFM	AD ROLL	224
Sample	URINE		

DRUG ABUSE TEST

METHOD: Immunochromato graphic Assay (Rapid one Step Test)

Test Name	Result
-----------	--------

Drug Level of Urine

Cocaine	Negative
Morphine	Negative
Marijuana	Negative
Barbiturates	Negative
Amphetamines	Negative
Phencyclidine	Negative
Alcohol	Negative
Benzodiazepines	Negative
Methadone	Negative
Propoxyphene	Negative

Checked By

Medical Technologist,
Radical Hospital Ltd.

Dr. Sumaiya Khatun

Dr. Sumaiya Khatun
MBBS, MD (Microbiology)
Associate Professor
Dept. of Microbiology
East West Medical College and Hospital.



Bill No	DIA24030705	Received Date	25/03/2024
Patient's Name	MD ASIFUR ALAM		
Patient's Age	18Y 10M 12	Patient's Sex	Male
Ref. by	Dr. Mir Md. Raihan MBBS,(DU),CCD(BIRDEM),PGT(Eye),DFM	AD ROLL	224
Sample	URINE		

URINE ROUTINE EXAMINATION

PHYSICAL EXAMINATIONMICROSCOPIC EXAMINATION

Quantity	Sufficient	CELLS / HPF	
Color	Straw	RBC	Nil
Appearance	Clear	Pus Cells	0-1/HPF
Sediment	Nil	Epithelial	1-2/HPF

CHEMICAL EXAMINATION CASTS / LPF

Reaction	Acidic	RBC	Nil
Albumin	Nil	WBC	Nil
Sugar	Nil	Epithelial	Nil
Ex.Phosphate	Nil	Granular	Nil
		Hyaline	Nil

ON REQUESTCRYSTALS & OTHERS

Bile Salt	Not Done	Urates	Nil
Bile Pigment	Not Done	Uric Acid	Nil
Ketones	Not Done	Calcium oxalate	Nil
Urobilinogen	Not Done	Amor. Phos	Nil
B.J. Protein	Not Done	Hippurate crystal	Nil

Checked By

Medical Technologist,
Radical Hospital Ltd.

Dr. Sumaiya Khatun
 MBBS, MD (Microbiology)
 Associate Professor
 Dept. of Microbiology
 East West Medical College and Hospital.

DEPARTMENT OF RADIOLOGY & IMAGING

ID. No. : 24030705 Receive: 25/03/2024 Print: 25/03/2024
Patient's Name : MD ASIFUR ALAM
Age : 18 YRS Sex : M
Refd. by : Dr. Mir Md. Raihan MBBS,(DU),CCD(BIRDEM),PGT(Eye),DFM

X-RAY OF CHEST (DIGITAL)

Diaphragm : Both hemidiaphragm are normal in position.
C-P angles are clear.

Heart : Normal in T.D.

Lung : Lung fields are clear.

Bony thorax : Reveals no abnormality.

Comments : Normal chest skiagram.



Prof. Dr. Md. Mojibor Rahman
MBBS, DMRD (Radiology & Imaging)
Head of the Department (Radiology & Imaging)
Sylhet Women's Medical College Hospital

This report has been electronically signed.

Page of 1

ID: 24020578

25-03-2024 17:16:49

Male
18.5 Years

Mr. Asif Ali

HR : 69 bpm

P : 104 ms

PR : 138 ms

QRS : 100 ms

QT/QTc : 336/360 ms

P/QRS/T : 61/63/30 °

RV5/SVI : 1.365/1.104 mV

Diagnosis Information:

Sinus rhythm

Normal ECG

Report Confirmed by:



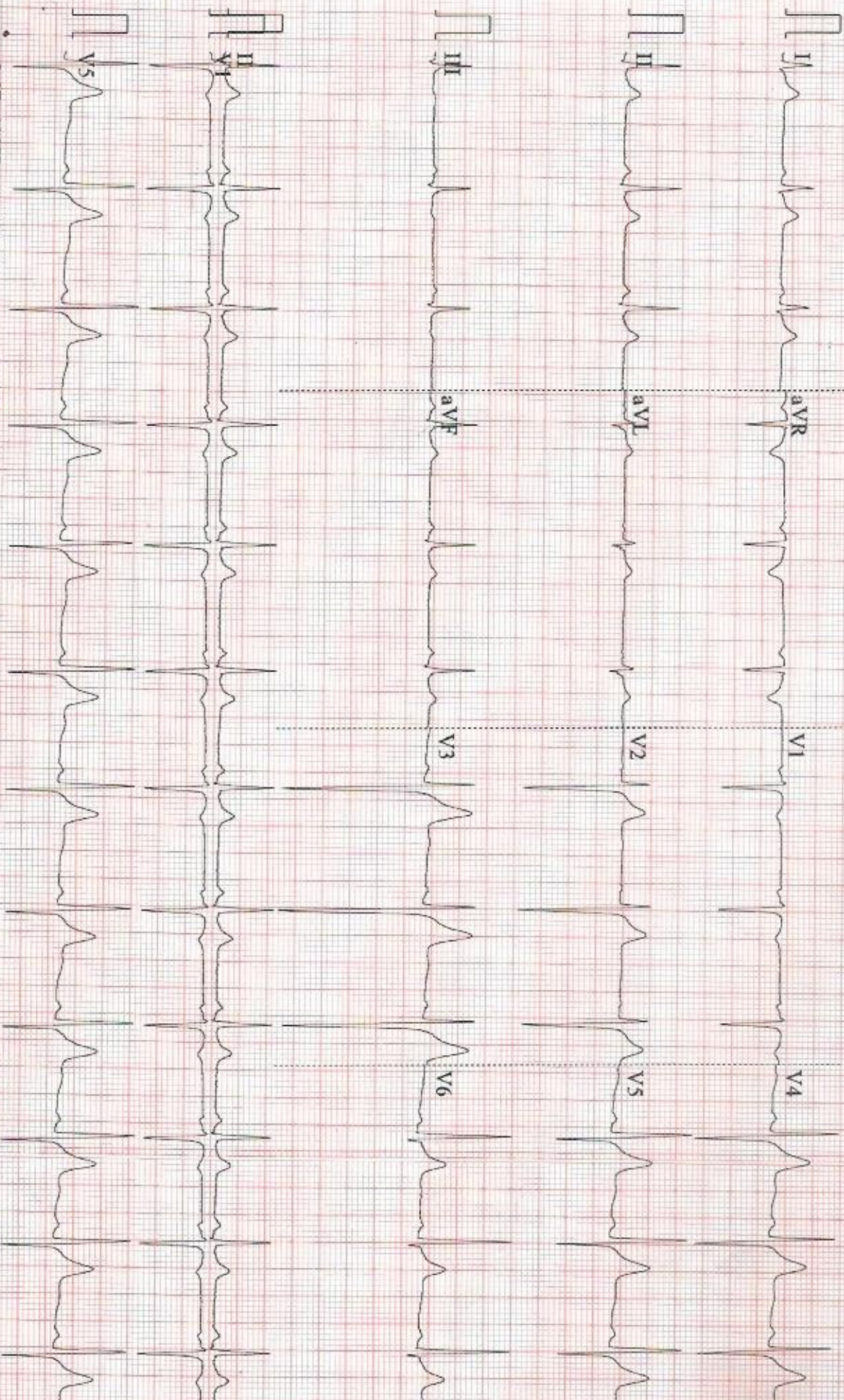

0.67~100Hz AC50

25mm/s

10mm/mV

4*2.5s+3r

W69

SE-1200Express V2.21

Glasgow V28.6.0

Radical Hospital

DEPARTMENT OF RADIOLOGY & IMAGING

ID. No. : 24030705 Receive: Print: 25/03/2024
Patient's Name : MD ASIFUR ALAM
Age : 18 YRS Sex : M
Refd. by : Dr. Mir Md. Raihan MBBS,(DU),CCD(BIRDEM),PGT(Eye),DFM

ELECTROCARDIOGRAM (E.C.G) REPORT

Rate : 69 b/min

Rhythm : Regular

P-Wave : Normal

P-R Interval : Normal

QRS Complex : Normal

ST. Segment : Is electric

T. Wave : Normal

Impression : Findings are within normal limit.

Dr. Debashish Paul
MBBS, MD (Cardiology)
Associate Professor
Department of Cardiology
Sylhet Women's Medical College Hospital

This report has been electronically signed

Page 1 of 1