

DATE: 23.03.2024

ADD ROLL: 03130

TO WHOM IT MAY CONCERN

THIS IS TO CERTIFY THAT HE **MR. MD ABDUL HAMID**, AGE-20 YRS, CAME FOR MEDICAL CHECK-UP FROM INTERNATIONAL MARITIME ACADEMY (IMA). ON PHYSICAL EXAMINATION AND SOME RELEVANT INVESTIGATIONS HE IS PHYSICALLY AND MENTALLY FIT TO CONTINUE HIS ACADEMIC LIFE.

THIS IS FOR YOUR KIND INFORMATION AND TAKE NECESSARY ACTION PLEASE.



Dr. Mir Md. Raihan

MBBS, (DU) DFM, CCD (Birdem), PGT (Ophth)

Reg- A55144 BGD-016 (MMC)

DG Shipping Bangladesh Approved

Malaysian Medical Council Approved

General Physician

Radical Hospitals Limited



ID NO : 24030529

Date : 21/03/2024

Patient's Name : MD.ABDUL HAMID

Age : 19Y6M21D

Ref. By : DR.MIR MD.RAIHAN MBBS,(DU),CCD(BIRDEM),PGT(EYE),DFM-03130

Sex : Male

Specimen : Blood

(Relevant estimations were carried out by KT-44 Haematology Analyzer with checked manually)

HAEMATOLOGY REPORT

Parameter	Results	Reference Values	Histogram
Haemoglobin(Hb)	15.2 g/dl	M:12-16, F:10-14.0 g/dl	

ESR(Westergren)	05 mm/1st hr	M:0-10, F:0-20 mm/1st hr	
TOTAL WBC COUNT	6,500 /cumm	4,000 - 11,000 /cumm	

DIFFERENTIAL COUNT			
Neutrophils	49 %	(40 - 75)%	

Lymphocytes	38 %	(20-45)%	
Monocytes	08 %	(2-10)%	
Eosinophils	05 %	(1-6)%	
Basophil	00 %	0-1 %	
TOTAL CIR. EOSINOPHIL COUNT	325 /cumm	40 - 450 /cumm	
TOTAL PLATELET COUNT(PC)	296,000 /cumm	1,50,000-4,50,000 /cumm	
MPV	10.8 fL	7.0 -11.0 fL	
PDW-CV	16.5 %	10 - 18 %	
PCT	0.32 %	0.10 - 0.28	
P-LCR	32.7 %	9.00 - 45.00%	
P-LCC	97 x10 ³ /uL	13 - 129 x10 ³ /uL	
RBC COUNT	6.08 m/uL	M: 4.5-6.5, F: 3.8-5.8 m/uL	
HCT/PCV	50.5 %	M: 40-54%, F: 37-47%	
MCV	83.1 fL	76-94 fL	
MCH	25 pg	27-32 pg	
MCHC	30.1 g/dL	29-34 g/dL	
RDW SD	48 fL	30.0-57.0 fL	
RDW CV	17.4 %	10-16%	

Checked By.....
Medical Technologist.
Radical Hospital Ltd.
Uttara,Dhaka.

Dr. Sumaiya Khatun
MBBS,MD (Gold Medilist) (BSMMU)
Associate Professor
Dept.Of Microbiology
East West Medical College & Hospital.

Bill No	DIA24030529	Received Date	21/03/2024
Patient's Name	MD ABDUL HAMID		
Patient's Age	19Y 6M 21D	Patient's Sex	Male
Ref. by	Dr. Mir Md. Raihan MBBS,(DU),CCD(BIRDEM),PGT(Eye),DFM	AD ROLL	03130
Sample	BLOOD		

BIOCHEMISTRY REPORT

Test Name	Result	Reference Range
Random Blood Sugar (RBS)	4.9 mmol/L	4.2 – 6.4 mmol/L
Serum Creatinine	0.77 mg/dl	0.3 - 1.3 mg/dl
Serum Bilirubin (Total)	0.55 mg/dl	0.2 - 1.1 mg/dl
Serum AST (SGOT)	23.0 U/L	Up to 37 U/L
HbA1C	5.1 %	4.0- 6.0 %

REMARKS (IF ANY)

IN VIEW OF THE LIVER FUNCTION TEST RESULT, HIS BLOOD IS FREE FROM TOXIC EFFECT OF CHEMICALS.

Checked By

Medical Technologist,
Radical Hospital Ltd.


Dr. Sumaiya Khatun
MBBS, MD (Microbiology)
Associate Professor
Dept. of Microbiology
East West Medical College and Hospital.

Bill No	DIA24030529	Received Date	21/03/2024
Patient's Name	MD ABDUL HAMID		
Patient's Age	19Y 6M 21D	Patient's Sex	Male
Ref. by	Dr. Mir Md. Raihan MBBS,(DU),CCD(BIRDEM),PGT(Eye),DFM	AD ROLL	03130
Sample	BLOOD		

SEROLOGICAL REPORT

<u>Test Name</u>	<u>Result</u>
HBs Ag (Method : (ICT)	Negative
HIV 1 & 2 (Method : (ICT)	Negative
VDRL	Non-reactive
TB (M.T.)	Negative

Checked By



Medical Technologist.
Radical Hospital Ltd.



Dr. Sumaiya Khatun
MBBS, MD (Microbiology)
Associate Professor
Dept. of Microbiology
East West Medical College and Hospital.

Bill No	DIA24030529	Received Date	21/03/2024
Patient's Name	MD ABDUL HAMID		
Patient's Age	19Y 6M 21D	Patient's Sex	Male
Ref. by	Dr. Mir Md. Raihan MBBS,(DU),CCD(BIRDEM),PGT(Eye),DFM	AD ROLL	03130
Sample	URINE		

URINE ROUTINE EXAMINATION

PHYSICAL EXAMINATIONMICROSCOPIC EXAMINATION

Quantity	Sufficient	CELLS / HPF	
Color	Straw	RBC	Nil
Appearance	Clear	Pus Cells	0-1/HPF
Sediment	Nil	Epithelial	0-2/HPF

CHEMICAL EXAMINATION CASTS / LPF

Reaction	Acidic	RBC	Nil
Albumin	Nil	WBC	Nil
Sugar	Nil	Epithelial	Nil
Ex.Phosphate	Nil	Granular	Nil
		Hyaline	Nil

ON REQUESTCRYSTALS & OTHERS

Bile Salt	Not Done	Urates	Nil
Bile Pigment	Not Done	Uric Acid	Nil
Ketones	Not Done	Calcium oxalate	Nil
Urobilinogen	Not Done	Amor. Phos	Nil
B.J. Protein	Not Done	Hippurate crystal	Nil

Checked By

Medical Technologist.
Radical Hospital Ltd.

Dr. Sumaiya Khatun
 MBBS, MD (Microbiology)
 Associate Professor
 Dept. of Microbiology
 East West Medical College and Hospital.

Bill No	DIA24030529	Received Date	21/03/2024
Patient's Name	MD ABDUL HAMID		
Patient's Age	19Y 6M 21D	Patient's Sex	Male
Ref. by	Dr. Mir Md. Raihan MBBS,(DU),CCD(BIRDEM),PGT(Eye),DFM	AD ROLL	03130
Sample	URINE		

DRUG ABUSE TEST

METHOD: Immunochromato graphic Assay (Rapid one Step Test)

Test Name	Result
-----------	--------

Drug Level of Urine

Cocaine	Negative
Morphine	Negative
Marijuana	Negative
Barbiturates	Negative
Amphetamines	Negative
Phencyclidine	Negative
Alcohol	Negative
Benzodiazepines	Negative
Methadone	Negative
Propoxyphene	Negative

Checked By


Medical Technologist.
Radical Hospital Ltd.


Dr. Sumaiya Khatun
MBBS, MD (Microbiology)
Associate Professor
Dept. of Microbiology
East West Medical College and Hospital.

DEPARTMENT OF RADIOLOGY & IMAGING

Id No. : 24030529

Name : Md Abdul Hamid

Print : 21/03/24 09:08 PM

Age : 20Y 0M 0D

Sex: Male

Refd. by : Dr. Mir Md. Raihan MBBS,(DU),CCD(BIRDEM),PGT(Eye),DFM

ELECTROCARDIOGRAM (E.C.G) REPORT

Rate : 80 b/min

Rhythm : Regular

P-Wave : Normal

P-R Interval : Normal

QRS Complex : Normal

ST. Segment : Isoelectric

T. Wave : Normal

Impression : Findings are within normal limit.



PROF. DR. SHAH JAMAL HOSSAIN

MD.Ph.D (Cardiology)

Professor, Dept. of Cardiology

JRR Medical College Hospital, Sylhet

Reg. No : A 13191

Dr. Abdul Hamid
Male, 80 Years

HR	: 81	bpm
P	: 90	ms
PR	: 116	ms
QRS	: 84	ms
QT/QTc	: 352/391	ms
P/QRS/T	: 69/76/60	°
RV5/SV1	: 2.083/1.018	mV

Diagnosis Information:
Sinus rhythm with aberrantly conducted supraventricular complexes

Tall T waves - consider acute ischemia or hyperkalemia
Borderline ECG

Report Confirmed by:



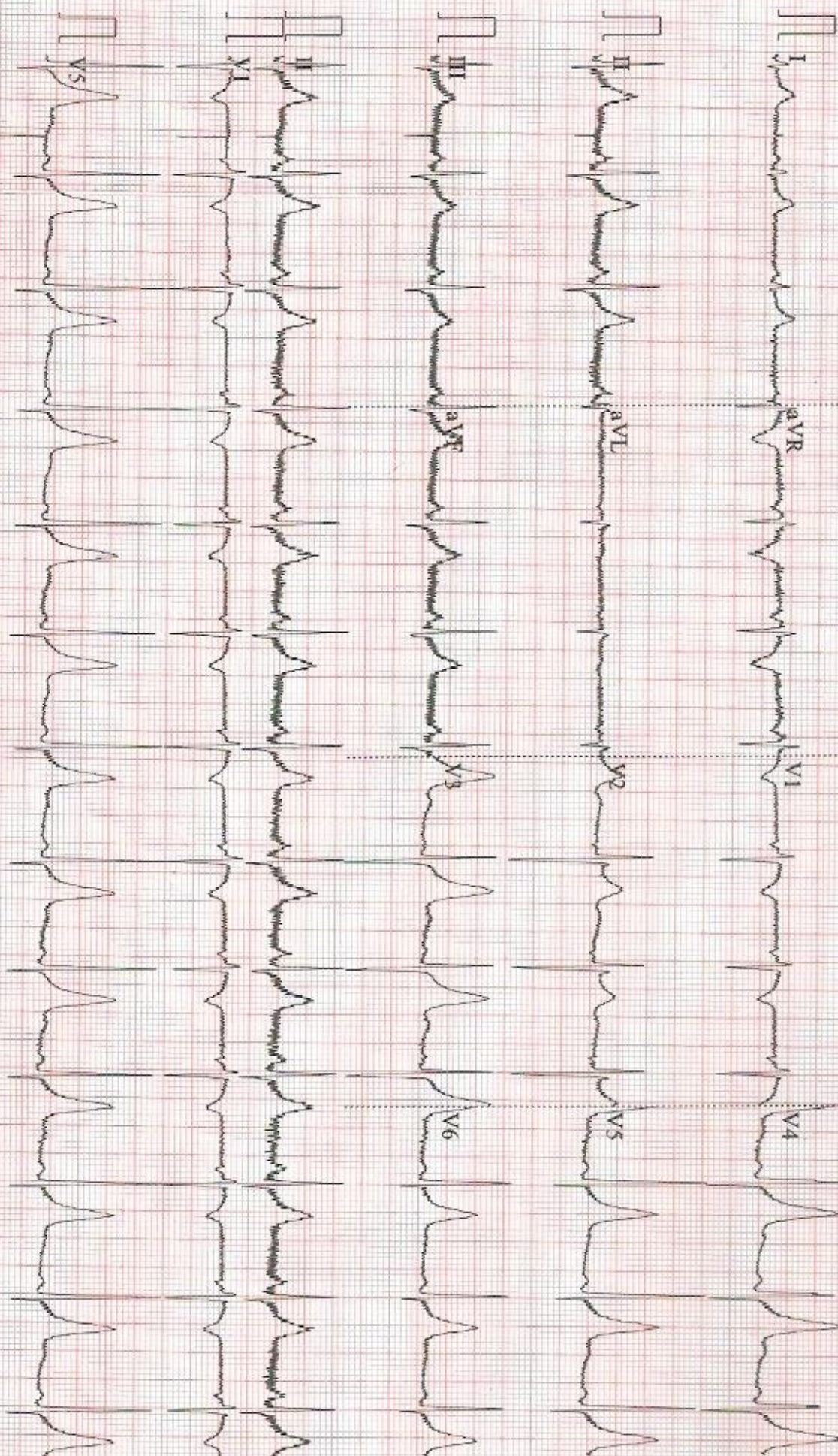

DEPARTMENT OF RADIOLOGY & IMAGING

ID. No. : 24030529 Receive: 23/03/2024 Print: 23/03/2024
Patient's Name : MD ABDUL HAMID
Age : 20 YRS Sex : M
Refd. by : Dr. Mir Md. Raihan MBBS,(DU),CCD(BIRDEM),PGT(Eye),DFM

X-RAY OF CHEST (DIGITAL)

Diaphragm : Both hemidiaphragm are normal in position.
C-P angles are clear.

Heart : Normal in T.D.

Lung : Lung fields are clear.

Bony thorax : Reveals no abnormality.

Comments : Normal chest skiagram.


Prof. Dr. Md. Mojibor Rahman
MBBS, DMRD (Radiology & Imaging)
Head of the Department (Radiology & Imaging)
Sylhet Women's Medical College Hospital

This report has been electronically signed.

Page of 1