

DATE: 23.03.2024

ADD ROLL: 03117

TO WHOM IT MAY CONCERN

THIS IS TO CERTIFY THAT HE **MR. M M MARJUCK MUGDHO**, AGE-21 YRS, CAME FOR MEDICAL CHECK-UP FROM INTERNATIONAL MARITIME ACADEMY (IMA). ON PHYSICAL EXAMINATION AND SOME RELEVANT INVESTIGATIONS HE IS PHYSICALLY AND MENTALLY FIT TO CONTINUE HIS ACADEMIC LIFE.

THIS IS FOR YOUR KIND INFORMATION AND TAKE NECESSARY ACTION PLEASE.



Dr. Mir Md. Raihan

MBBS, (DU) DFM, CCD (Birdem), PGT (Ophth)

Reg- A55144 BGD-016 (MMC)

DG Shipping Bangladesh Approved

Malaysian Medical Council Approved

General Physician

Radical Hospitals Limited

ID NO : 24030527

Patient's Name : MM MARJUCK MUGDHO

Date : 21/03/2024

Ref. By : DR.MIR MD.RAIHAN MBBS,(DU),CCD(BIRDEM),PGT(EYE),DFM-03117

Age : 20Y9M25D

Specimen : Blood

Sex : Male

(Relevant estimations were carried out by KT-44 Haematology Analyzer with checked manually)

HAEMATOLOGY REPORT

Parameter	Results	Reference Values	Histogram
Haemoglobin(Hb)	14.2	g/dl	M:12-16, F:10-14.0 g/dl
ESR(Westergren)	04	mm/1st hr	M:0-10, F:0-20 mm/1st hr
TOTAL WBC COUNT	6,400	/cumm	4,000 - 11,000 /cumm
DIFFERENTIAL COUNT			
Neutrophils	70	%	(40 - 75)%
Lymphocytes	20	%	(20-45)%
Monocytes	06	%	(2-10)%
Eosinophils	04	%	(1-6)%
Basophil	00	%	0-1 %
TOTAL CIR. EOSIONOPHIL COUNT	256	/cumm	40 - 450 /cumm
TOTAL PLATELET COUNT(PC)	297,000	/cumm	1,50,000-4,50,000 /cumm
MPV	10	fL	7.0 - 11.0 fL
PDW-CV	16.2	%	10 - 18 %
PCT	0.3	%	0.10 - 0.28
P-LCR	27.9	%	9.00 - 45.00%
P-LCC	83	x10 ³ /uL	13 - 129 x10 ³ /uL
RBC COUNT	5.33	m/uL	M: 4.5-6.5, F: 3.8-5.8 m/uL
HCT/PCV	46.6	%	M: 40-54%, F: 37-47%
MCV	87.5	fL	76-94 fL
MCH	26.7	pg	27-32 pg
MCHC	30.5	g/dL	29-34 g/dL
RDW SD	52	fL	30.0-57.0 fL
RDW-CV	17.8	%	10-16%



WBC CURVE



PLT CURVE



RBC CURVE

Checked By.....
Medical Technologist
Radical Hospital Ltd.
Uttara, Dhaka.

Dr. Sumaiya Khatun
MBBS,MD (Gold Medilist) (BSMMU)
Associate Professor
Dept.Of Microbiology
East West Medical College & Hospital.

Bill No	DIA24030527	Received Date	21/03/2024
Patient's Name	M M MARJUCK MUGDHO		
Patient's Age	20Y 9M 25D	Patient's Sex	Male
Ref. by	Dr. Mir Md. Raihan MBBS,(DU),CCD(BIRDEM),PGT(Eye),DFM	AD ROLL	03117
Sample	BLOOD		

BIOCHEMISTRY REPORT

Test Name	Result	Reference Range
Random Blood Sugar (RBS)	5.4 mmol/L	4.2 – 6.4 mmol/L
Serum Creatinine	0.91 mg/dl	0.3 - 1.3 mg/dl
Serum Bilirubin (Total)	0.60 mg/dl	0.2 - 1.1 mg/dl
Serum AST (SGOT)	19.0 U/L	Up to 37 U/L
HbA1C	5.1 %	4.0- 6.0 %

REMARKS (IF ANY)

IN VIEW OF THE LIVER FUNCTION TEST RESULT, HIS BLOOD IS FREE FROM TOXIC EFFECT OF CHEMICALS.

Checked By

Medical Technologist.
Radical Hospital Ltd.

Dr. Sumaiya Khatun
MBBS, MD (Microbiology)
Associate Professor
Dept. of Microbiology
East West Medical College and Hospital.

Bill No	DIA24030527	Received Date	21/03/2024
Patient's Name	M M MARJUCK MUGDHO		
Patient's Age	20Y 9M 25D	Patient's Sex	Male
Ref. by	Dr. Mir Md. Raihan MBBS,(DU),CCD(BIRDEM),PGT(Eye),DFM	AD ROLL	03117
Sample	BLOOD		

SEROLOGICAL REPORT

Test Name

Result

HBs Ag (Method : (ICT)	Negative
HIV 1 & 2 (Method : (ICT)	Negative
VDRL	Non-reactive
TB (M.T.)	Negative



Checked By

Medical Technologist.
Radical Hospital Ltd.


Dr. Sumaiya Khatun

MBBS, MD (Microbiology)

Associate Professor

Dept. of Microbiology

East West Medical College and Hospital.

Bill No	DIA24030527	Received Date	21/03/2024
Patient's Name	M M MARJUCK MUGDHO		
Patient's Age	20Y 9M 25D	Patient's Sex	Male
Ref. by	Dr. Mir Md. Raihan MBBS,(DU),CCD(BIRDEM),PGT(Eye),DFM	AD ROLL	03117
Sample	URINE		

URINE ROUTINE EXAMINATION

PHYSICAL EXAMINATIONMICROSCOPIC EXAMINATION

Quantity	Sufficient	CELLS / HPF	
Color	Straw	RBC	Nil
Appearance	Clear	Pus Cells	1-2/HPF
Sediment	Nil	Epithelial	0-1/HPF

CHEMICAL EXAMINATION CASTS / LPF

Reaction	Acidic	RBC	Nil
Albumin	Nil	WBC	Nil
Sugar	Nil	Epithelial	Nil
Ex.Phosphate	Nil	Granular	Nil
		Hyaline	Nil

ON REQUESTCRYSTALS & OTHERS

Bile Salt	Not Done	Urates	Nil
Bile Pigment	Not Done	Uric Acid	Nil
Ketones	Not Done	Calcium oxalate	Nil
Urobilinogen	Not Done	Amor. Phos	Nil
B.J. Protein	Not Done	Hippurate crystal	Nil

Checked By

Medical Technologist,
Radical Hospital Ltd.

Dr. Sumaiya Khatun
Dr. Sumaiya Khatun
MBBS, MD (Microbiology)
Associate Professor
Dept. of Microbiology
East West Medical College and Hospital.

Bill No	DIA24030527	Received Date	21/03/2024
Patient's Name	M M MARJUCK MUGDHO		
Patient's Age	20Y 9M 25D	Patient's Sex	Male
Ref. by	Dr. Mir Md. Raihan MBBS,(DU),CCD(BIRDEM),PGT(Eye),DFM	AD ROLL	03117
Sample	URINE		

DRUG ABUSE TEST

METHOD: Immunochromato graphic Assay (Rapid one Step Test)

Test Name	Result
-----------	--------

Drug Level of Urine

Cocaine	Negative
Morphine	Negative
Marijuana	Negative
Barbiturates	Negative
Amphetamines	Negative
Phencyclidine	Negative
Alcohol	Negative
Benzodiazepines	Negative
Methadone	Negative
Propoxyphene	Negative

Checked By


Medical Technologist.
Radical Hospital Ltd.


Dr. Sumaiya Khatun
MBBS, MD (Microbiology)
Associate Professor
Dept. of Microbiology
East West Medical College and Hospital.

DEPARTMENT OF RADIOLOGY & IMAGING

ID. No. : 24030527 Receive: Print: 23/03/2024
Patient's Name : M M MARJUCK MUGDHO
Age : 21 YRS Sex : M
Refd. by : Dr. Mir Md. Raihan MBBS,(DU),CCD(BIRDEM),PGT(Eye),DFM

ELECTROCARDIOGRAM (E.C.G) REPORT

Rate : 73 b/min
Rhythm : Regular
P-Wave : Normal
P-R Interval : Normal
QRS Complex : Normal
ST. Segment : Is electric
T. Wave : Normal

Impression : Findings are within normal limit.



Dr. Debashish Paul
MBBS, MD (Cardiology)
Associate Professor
Department of Cardiology
Sylhet Women's Medical College Hospital

This report has been electronically signed

Page 1 of 1

ID: 24020576
mm mack
Male Years 22
mehno

HR : 73 bpm

P : 102 ms

QRS : 98 ms

P/Q/R/S/T : 38/66/13

RV5/SV1 : 2.966/0.69

○

III

Sinus rhythm

Normal ECG

Report Confirmed by:



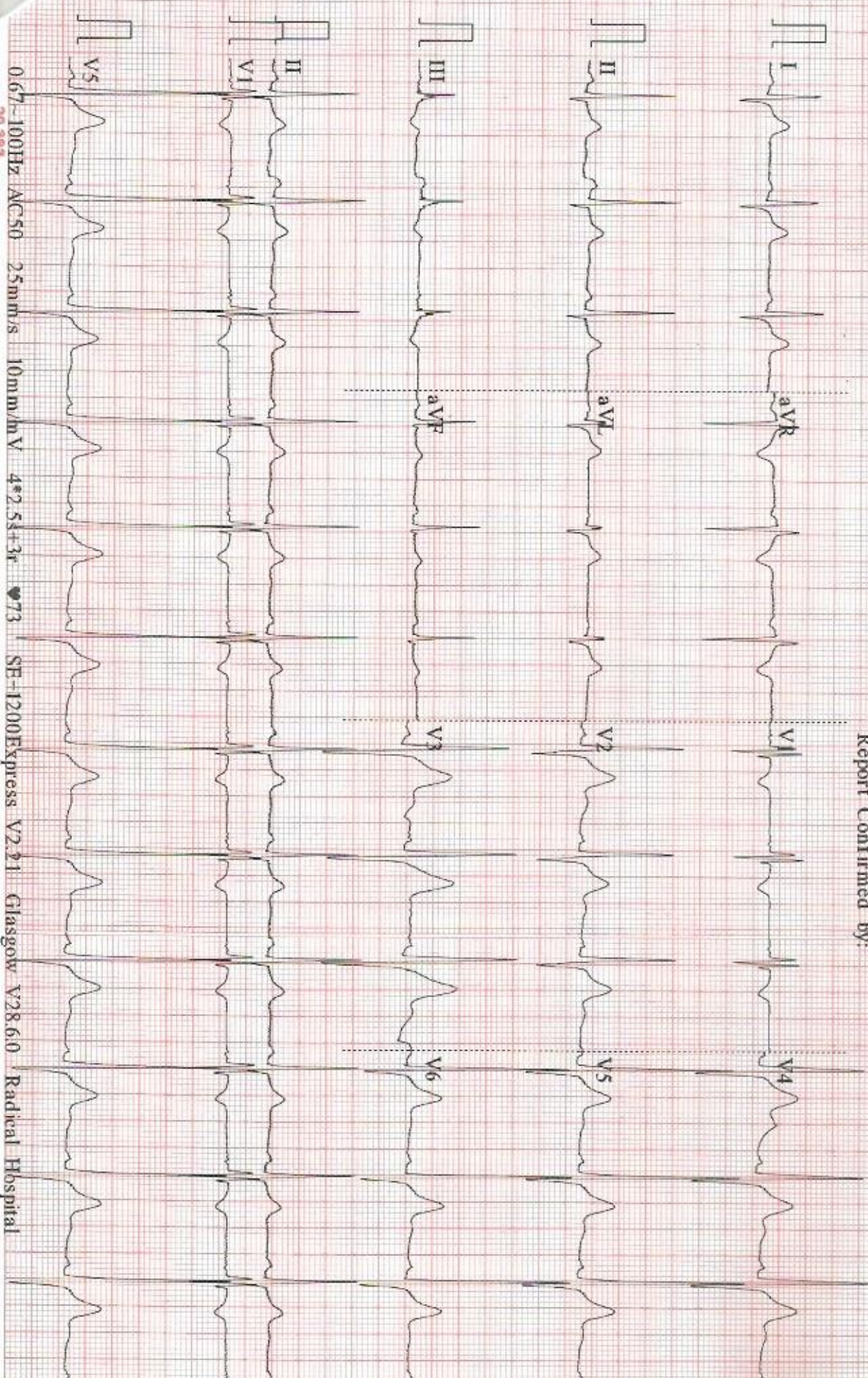

DEPARTMENT OF RADIOLOGY & IMAGING

ID. No. : 24030527 Receive: 23/03/2024 Print: 23/03/2024
Patient's Name : **M M MARJUCK MUGDHO**
Age : 21 YRS Sex : M
Refd. by : Dr. Mir Md. Raihan MBBS, (DU), CCD (BIRDEM), PGT (Eye), DFM

X-RAY OF CHEST (DIGITAL)

Diaphragm : Both hemidiaphragm are normal in position.
C-P angles are clear.

Heart : Normal in T.D.

Lung : Lung fields are clear.

Bony thorax : Reveals no abnormality.

Comments : Normal chest skiagram.


Prof. Dr. Md. Mojibor Rahman
MBBS, DMRD (Radiology & Imaging)
Head of the Department (Radiology & Imaging)
Sylhet Women's Medical College Hospital

This report has been electronically signed.

Page of 1