

DATE: 29.03.2024

ADD ROLL: 04722

TO WHOM IT MAY CONCERN

THIS IS TO CERTIFY THAT HE **MR. EHSANUL HAQUE**, AGE-19 YRS, CAME FOR MEDICAL CHECK-UP FROM INTERNATIONAL MARITIME ACADEMY (IMA). ON PHYSICAL EXAMINATION AND SOME RELEVANT INVESTIGATIONS HE IS PHYSICALLY AND MENTALLY FIT TO CONTINUE HIS ACADEMIC LIFE.

THIS IS FOR YOUR KIND INFORMATION AND TAKE NECESSARY ACTION PLEASE.



Dr. Mir Md. Raihan

MBBS, (DU) DFM, CCD (Birdem), PGT (Ophth)

Reg- A55144 BGD-016 (MMC)

DG Shipping Bangladesh Approved

Malaysian Medical Council Approved

General Physician

Radical Hospitals Limited

ID NO : 24030756

Patient's Name : EHSANUL HAQUE

Ref. By : DR.MIR MD.RAIHAN MBBS,(DU),CCD(BIRDEM),PGT(EYE),DFM-4722

Specimen : Blood

Date : 27/03/2024

Age : 19Y7M4D

Sex : Male

(Relevant estimations were carried out by KT-44 Haematology Analyzer with checked manually)

HAEMATOLOGY REPORT

Parameter	Results	Reference Values	Histogram
Haemoglobin(Hb)	17	g/dl	M:12-16, F:10-14.0 g/dl
ESR(Westergren)	04	mm/1st hr	M:0-10, F:0-20 mm/1st hr
TOTAL WBC COUNT	13,100	/cumm	4,000 - 11,000 /cumm
DIFFERENTIAL COUNT			
Neutrophils	76	%	(40 - 75)%
Lymphocytes	19	%	(20-45)%
Monocytes	03	%	(2-10)%
Eosinophils	02	%	(1-6)%
Basophil	00	%	0-1 %
TOTAL CIR. EOSINOPHIL COUNT	262	/cumm	40 - 450 /cumm
TOTAL PLATELET COUNT(PC)	292,000	/cumm	1,50,000-4,50,000 /cumm
MPV	9.6	fL	7.0 -11.0 fL
PDW-CV	16.4	%	10 - 18 %
PCT	0.28	%	0.10 - 0.28
P-LCR	24.9	%	9.00 - 45.00%
P-LCC	73	x10 ³ /uL	13 - 129 x10 ³ /uL
RBC COUNT	6.28	m/uL	M: 4.5-6.5, F: 3.8-5.8 m/uL
HCT/PCV	54.1	%	M: 40-54%, F: 37-47%
MCV	86.1	fL	76-94 fL
MCH	27.1	pg	27-32 pg
MCHC	31.5	g/dL	29-34 g/dL
RDW SD	48	fL	30.0-57.0 fL
RDW CV	17.2	%	10-16%



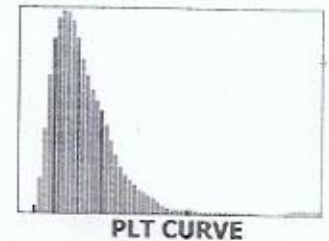

Checked By.....
Medical Technologist.
Radical Hospital Ltd.
Uttara,Dhaka.

Dr. Sumaiya Khatun
MBBS,MD (Gold Medilist) (BSMMU)
Associate Professor
Dept.Of Microbiology
East West Medical College & Hospital.

Bill No	DIA24030756	Received Date	27/03/2024
Patient's Name	EHSANUL HAQUE		
Patient's Age	19Y 7M 4D	Patient's Sex	Male
Ref. by	Dr. Mir Md. Raihan MBBS,(DU),CCD(BIRDEM),PGT(Eye),DFM	CDC NO	4722
Sample	BLOOD		

BIOCHEMISTRY REPORT

Test Name	Result	Reference Range
Random Blood Sugar (RBS)	5.0 mmol/L	4.2 – 6.4 mmol/L
Serum Bilirubin (Total)	0.55 mg/dl	0.2 - 1.1 mg/dl
Serum Creatinine	0.75 mg/dl	0.3 - 1.3 mg/dl
Serum AST (SGOT)	25.0 U/L	Up to 37 U/L
HbA1C	5.1 %	4.0- 6.0 %

REMARKS (IF ANY)

IN VIEW OF THE LIVER FUNCTION TEST RESULT, HIS BLOOD IS FREE FROM TOXIC EFFECT OF CHEMICALS.

Checked By 

Medical Technologist.
Radical Hospital Ltd.


Dr. Sumaiya Khatun
MBBS, MD (Microbiology)
Associate Professor
Dept. of Microbiology
East West Medical College and Hospital.

Bill No	DIA24030756	Received Date	27/03/2024
Patient's Name	EHSANUL HAQUE		
Patient's Age	19Y 7M 4D	Patient's Sex	Male
Ref. by	Dr. Mir Md. Raihan MBBS,(DU),CCD(BIRDEM),PGT(Eye),DFM	CDC NO	4722
Sample	URINE		

DRUG ABUSE TEST

METHOD: Immunochromato graphic Assay (Rapid one Step Test)

Test Name	Result
-----------	--------

Drug Level of Urine

Cocaine	Negative
Morphine	Negative
Marijuana	Negative
Barbiturates	Negative
Amphetamines	Negative
Phencyclidine	Negative
Alcohol	Negative
Benzodiazepines	Negative
Methadone	Negative
Propoxyphene	Negative

Checked By

Medical Technologist.
Radical Hospital Ltd.

Dr. Sumaiya Khatun
MBBS, MD (Microbiology)

Associate Professor
Dept. of Microbiology
East West Medical College and Hospital.

Bill No	DIA24030756	Received Date	27/03/2024
Patient's Name	EHSANUL HAQUE		
Patient's Age	19Y 7M 4D	Patient's Sex	Male
Ref. by	Dr. Mir Md. Raihan MBBS,(DU),CCD(BIRDEM),PGT(Eye),DFM	CDC NO	4722
Sample	URINE		

URINE ROUTINE EXAMINATION

PHYSICAL EXAMINATIONMICROSCOPIC EXAMINATION

Quantity	Sufficient	CELLS / HPF	
Color	Straw	RBC	Nil
Appearance	Clear	Pus Cells	0-1/HPF
Sediment	Nil	Epithelial	1-2/HPF

CHEMICAL EXAMINATION CASTS / LPF

Reaction	Acidic	RBC	Nil
Albumin	Nil	WBC	Nil
Sugar	Nil	Epithelial	Nil
Ex.Phosphate	Nil	Granular	Nil
		Hyaline	Nil

ON REQUESTCRYSTALS & OTHERS

Bile Salt	Not Done	Urates	Nil
Bile Pigment	Not Done	Uric Acid	Nil
Ketones	Not Done	Calcium oxalate	Nil
Urobilinogen	Not Done	Amor. Phos	Nil
B.J. Protein	Not Done	Hippurate crystal	Nil

Checked By

Medical Technologist.
Radical Hospital Ltd.

Dr. Sumaiya Khatun
MBBS, MD (Microbiology)
Associate Professor
Dept. of Microbiology
East West Medical College and Hospital.

DEPARTMENT OF RADIOLOGY & IMAGING

ID. No. : 24030756 Receive: Print: 29/03/2024
Patient's Name : EHSANUL HAQUE
Age : 19 YRS Sex : M
Refd. by : Dr. Mir Md. Raihan MBBS,(DU),CCD(BIRDEM),PGT(Eye),DFM

ELECTROCARDIOGRAM (E.C.G) REPORT

Rate : 70 b/min

Rhythm : Regular

P-Wave : Normal

P-R Interval : Normal

QRS Complex : Normal

ST. Segment : Is electric

T. Wave : Normal

Impression : Findings are within normal limit.


Dr. Debashish Paul
MBBS, MD (Cardiology)
Associate Professor
Department of Cardiology
Sylhet Women's Medical College Hospital

This report has been electronically signed

Page 1 of 1

Ehsanul Haque
Male 29 Years

27-03-2024

11:54

HR : 70 bpm
P : 106 ms
PR : 150 ms
QRS : 74 ms
QT/QTc : 362/391 ms
P/QRS/T : 30/34/28 °
RV5/SV1 : 0.975/1.149 mV

Diagnosis Interpretation:
Sinus rhythm
Normal ECG

Report Confirmed by:



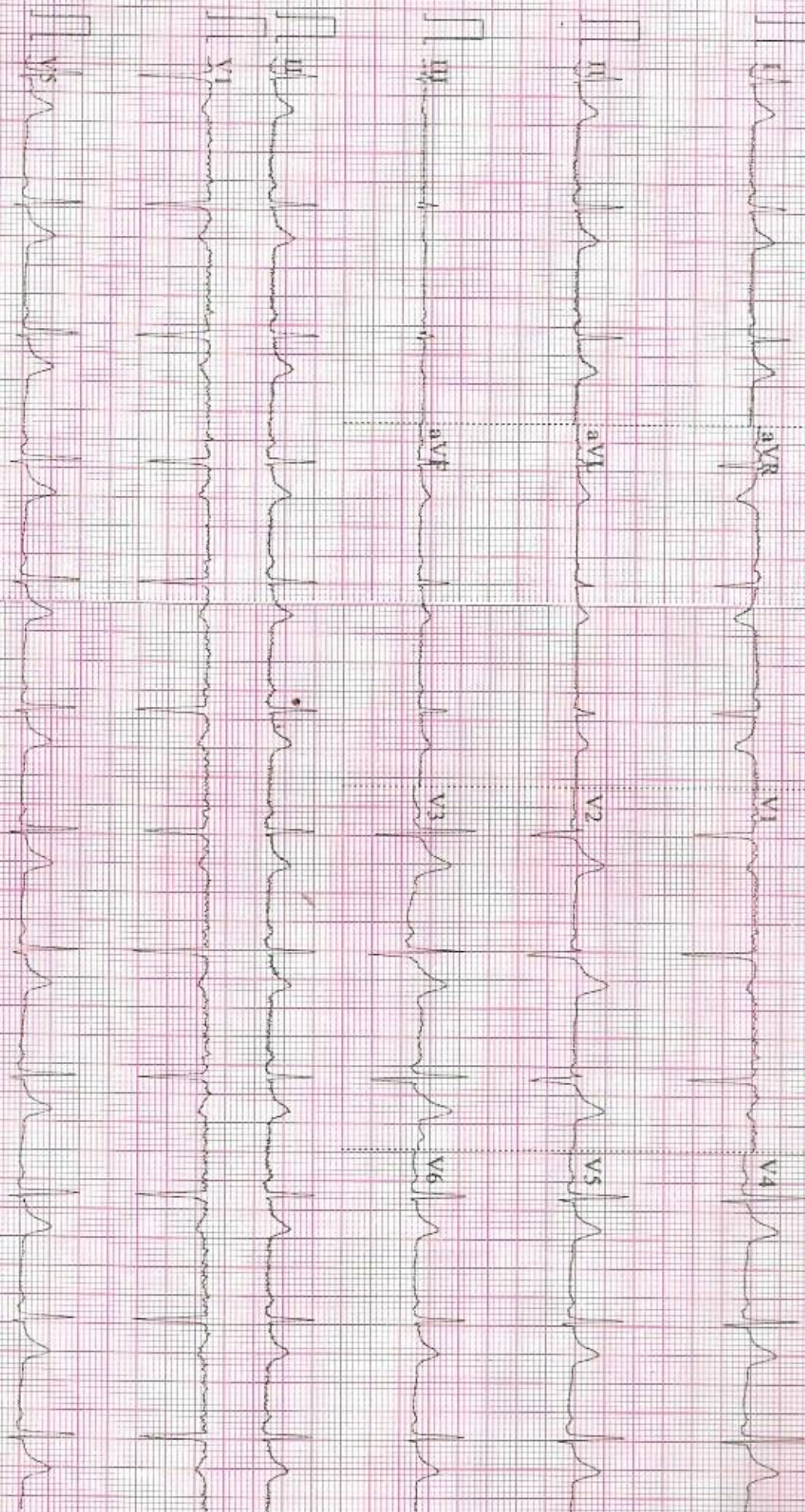

Rate: 100Hz AF50 75mm/s 100mm/V 4x3.5s+3r #70 SE: 120Hz press V2.21 Glasgow V2.6.0 Radical Hospital

DEPARTMENT OF RADIOLOGY & IMAGING

ID. No. : 24030756 Receive: 29/03/2024 Print: 29/03/2024
Patient's Name : EHSANUL HAQUE
Age : 19 YRS Sex : M
Refd. by : Dr. Mir Md. Raihan MBBS, (DU), CCD(BIRDEM), PGT(Eye), DFM

X-RAY OF CHEST (DIGITAL)

Diaphragm : Both hemidiaphragm are normal in position.
C-P angles are clear.

Heart : Normal in T.D.

Lung : Lung fields are clear.

Bony thorax : Reveals no abnormality.

Comments : Normal chest skiagram.


Prof. Dr. Md. Mojibor Rahman
MBBS, DMRD (Radiology & Imaging)
Head of the Department (Radiology & Imaging)
Sylhet Women's Medical College Hospital

This report has been electronically signed.

Page of 1