

REPORT OF MEDICAL EXAMINATION OF SEAFARER BY AN APPROVED MEDICAL EXAMINER.

As per Merchant Shipping (Medical Examination) Rules 2000 and ISM / STCW code 1/9 and ILO convention 147 (MLC 2006)

DR. MIR MD. RAIHAN MBBS,(DU), DFM

RADICAL HOSPITAL LIMITED,

35 SHAH MAKHDUM AVENUE, UTTARA, DHAKA-1230.

TEL: +88027920116, +88 01955567000. EMAIL: radical_hospitals@yahoo.com

Name: MD. EKRAMUL KARIM Sex: M Serial No: _____
 Date of Birth: 21/01/1966 PP/CDC: CAP 2101 Rank: 2/Engl
 Vessel: MV. BUNUN WISDOM Type: BULK Route: _____
 Home Address: MOHESHOR PASHA DAULATPUR, KHULNA
 Company Name: SYNERGY GROUP

Medical History Please answer the following to the best of your knowledge.

Is there any past / present history of any of the following	Candidate Declaration		Examiner Record		Candidate Declaration	Examiner Record	
	Yes	No	Yes	No		Yes	No
Severe one-sided headaches (Migraine)							
Head Injury / Concussion / Loss of Memory							
Fits / Epilepsy / Dizziness / Fainting							
Eye / Vision Problems (Glasses, etc.)							
Hearing Impairment							
Ear / Nose / Throat problems							
Stomach / Bowel disorders							
Gall stones / Kidney disorders							
Jaundice / Liver Disease							
Piles / Varicose veins							
Blood Disorder							
Female Disorder							
Notes							

Medical Examination

Height	Weight in Kgs	Chest Insp-Exp	Blood Pressure in mm of Hg	Pulse-Beats / min	Resp. Rate / min	General Condition
167cm	67kg	95-41	130/85 mmHg	78b/min	19b/min	Good
Distant Vision	Uncorrected	Corrected	Field of Vision	Audiometry	Hearing	
Right Eye		6/6	Normal	Right Ear	dB	
Left Eye		6/6	Normal	Left Ear	dB	
Colour Vision	Ishihara	Normal	Abnormal	Right Ear		
	Other	Normal	Abnormal	Left ear		

Systemic Examination

Systemic Examination	Normal	Abnormal	Notes	Normal	Abnormal
Head & Neck			FIT FOR SEA SERVICE AS 2/E AS PER MLC 2006 Enhanced GARD Medicals done	Respiratory system	
Eyes				Cardiovascular system	
Ears / Nose / Throat				Per Abdomen	
Teeth / Oral Cavity				Genito-urinary system	
Musculo-Skeletal system				Others	
Nervous system			Hernia / Hydrocoele		
Reflexes			Varicose Veins		
Skin			Fissure/Fistula/Piles		

Investigations

Blood	Result	Normal	Urine	PHOTO
Hemoglobin	13.1 gm%	14-16 gm %	Colour	

Total WBC count	5700 cu.mm	4000-11000 / cu.mm	Specific Gravity	
Neu 57 % Lymph	33 % Eos 04 Ba 06 % Mo 06 %		pH	
Malarial parasite	NOT FOUND		Albumin	
ESR	08 mm / 1st hour	1 - 15 mm / hr	Sugar	
SGPT	U/L	9-43 U/L	Bile pigment	
S.Cholesterol	mg/dl	145-260 mg / dl	Bile salts	
S.Triglycerides	mg/dl	upto 200 mg / dl	Occult blood	
Blood Sugar	RBS PPBS	upto 125 mg %	RBC cells	
HbA1c			Leucocytes	
HIV 1 & 2			Others	
VDRL				
Others				
Blood Group				

ECG : Normal **TMT:** NTD **Spirometry:** N/D
X-Ray Chest: Normal **Drugs of Abuse:** None
USG: Normal

Result of Medical Examination

On the basis of the examinee's history, clinical examination and diagnostic tests, I, Dr. MIR MD Raihan, hereby declare the examinee medically
 Fit Unfit Temporarily unfit Permanently unfit Should be re-examined in _____ days / weeks / months.

Remarks / Recommendations:

I, _____ certify that all information required under Annexure E & F of M.S. (Medical Examination) Rules 2000 is incorporated in this Certificate

This certificate is valid till: **26 JUL 2026**

Candidate's Signature: Karim Official Stamp: _____

Date: **27.07.2024**



DR. MIR MD. RAIHAN
 MBBS (DU), DFM, CCD (Bldm), PGT (Opth)
 BMDC A-55144, MMC-BGD-016
 DG Shipping Bangladesh Approved
 General Physician
 Radical Hospitals Limited

04.2024.7065



**MEDICAL CERTIFICATE FOR PERSONNEL SERVICE ON BOARD
REPUBLIC OF PANAMA**

SURNAME: <u>KABIR</u>		GIVEN NAME (S): <u>EKRAMUL</u>	
DATE OF BIRTH: DAY <u>21</u> MONTH <u>01</u> YEAR <u>1966</u>		PLACE OF BIRTH CITY <u>SATCHIRA</u> COUNTRY <u>B-DESH</u>	SEX MALE ☒ FEMALE ☐
POSITION ON BOARD: MASTER ☐ DECK OFFICER ☐ ENGINEERING OFFICER ☒ RADIO OPERATOR ☐ RATING ☐		MAILING ADDRESS OF APPLICANT: <u>HOLDING NO. 02-03, MOHESHO PASHA</u> <u>DIGHIR POSHIM PAR.</u> <u>KHULNA CITY WORD NO. 1</u>	

DECLARATION OF THE AUTHORIZED PHYSICIAN

	VISION		COLOR TEST TYPE	HEARING
	WITHOUT GLASSES	WITH GLASSES		
RIGHT EYE	—	<u>6/6</u>	☒ BOOK ☒ LANTERN YELLOW <u>mf</u> RED <u>mf</u> GREEN <u>mf</u> BLUE <u>mf</u>	RIGHT EAR <u>mf</u>
LEFT EYE	—	<u>6/6</u>		LEFT EAR <u>mf</u>

Confirmation that identification documents were checked at the point of examination: YES ☒ NO ☐

Hearing meets the standards in STCW Code, Section A-1/9? YES ☒ NO ☐ NOT APPLICABLE ☐

Unaided hearing satisfactory? YES ☐ NO ☐

Visual acuity meets standards in STCW Code, Section A-1/9? YES ☒ NO ☐

Colour vision meets standards in STCW Code, Section A-1/9? YES ☒ NO ☐
(the visual test is required every six years)

Date of the last colour vision test: (Day/Month/Year) 27 JUL 2024

Are glasses or contact lenses necessary to meet the required vision standards? YES ☐ NO ☒

Able for watchkeeping? YES ☒ NO ☐

Is applicant taking any non-prescription or prescription medications? YES ☐ NO ☒

Is the seafarer free from any medical condition likely to be aggravated by service at sea or to render the seafarers unfit for such service or to endanger the health of other persons on board? YES ☒ NO ☐

Hereby I declare that I am in knowledge of the contents of the Physical Examination.

Kalir

Signature of Applicant

MD. EKRAMUL KABIR

Name of Applicant

27.07.2024

Date

CIRCLE APPROPRIATE CHOICE: (HE / SHE) IS FOUND TO BE (FIT / NOT FIT) FOR DUTY AS A (MASTER / DECK OFFICER / ENGINEERING OFFICER / RADIO OPERATOR / RATING) (WITHOUT ANY / WITH THE FOLLOWING) RESTRICTIONS:

FIT FOR DUTY ON BOARD SHIP

NAME AND DEGREE OF PHYSICIAN: DR. MIR MD. RAIHAN MBBS, (DU), DFM REG: A-55144
ADDRESS: RADICAL HOSPITAL LIMITED SECTOR-12, UTTARA, DHAKA-1230
NAME OF PHYSICIAN'S CERTIFICATING AUTHORITY: DG SHIPPING BANGLADESH
DATE OF ISSUE PHYSICIAN'S CERTIFICATE: 06-MAY-2014

SIGNATURE OF PHYSICIAN: [Signature] STAMP OF PHYSICIAN: [Stamp] DATE: 27 JUL 2024
EXPIRY DATE OF CERTIFICATE: 26 JUL 2026

This certificate is issued by the Panama Maritime Authority in compliance with the requirements of the STCW Convention, 1978, as amended and the Maritime Labour Convention, 2006.

DR. MIR. MD. RAIHAN
MBBS (DU), DFM, CCD (Bldem), PGT (Ophth)
BMDC A-55144, MMC-BGD-016
DG Shippng-Bangladesh Approved
General Physician
Radical Hospitals Limited

ID NO : 24070686

Patient's Name : MD. EKRAMUL KABIR

Ref. By : DR.MIR MD.RAIHAN MBBS,(DU),CCD(BIRDEM),PGT(EYE),DFM-C/O/10237

Specimen : Blood

Date : 27/07/2024

Age : 58Y 6M 6D

Sex : Male

(Relevant estimations were carried out by KT-44 Haematology Analyzer with checked manually)

HAEMATOLOGY REPORT

Parameter	Results	Reference Values	Histogram
Haemoglobin(Hb)	13.1	g/dl	M:12-16, F:10-14.0 g/dl
ESR(Westergren)	08	mm/1st hr	M:0-10, F:0-20 mm/1st hr
TOTAL WBC COUNT	5,700	/cumm	4,000 - 11,000 /cumm
DIFFERENTIAL COUNT			
Neutrophils	57	%	(40 - 75)%
Lymphocytes	33	%	(20-45)%
Monocytes	06	%	(2-10)%
Eosinophils	04	%	(1-6)%
Basophil	00	%	0-1 %
TOTAL CIR. EOSINOPHIL COUNT	228	/cumm	40 - 450 /cumm
TOTAL PLATELET COUNT(PC)	153,000	/cumm	1,50,000-4,50,000 /cumm
MPV	14.2	fL	7.0 -11.0 fL
PDW-CV	18.4	%	10 - 18 %
PCT	0.16	%	0.10 - 0.28
P-LCR	55.9	%	9.00 - 45.00%
P-LCC	63	$\times 10^3/\mu\text{L}$	13 - 129 $\times 10^3/\mu\text{L}$
RBC COUNT	5.36	m/ul	M: 4.5-6.5, F: 3.8-5.8 m/ul
HCT/PCV	43.2	%	M: 40-54%, F: 37-47%
MCV	80.5	fL	76-94 fL
MCH	24.4	pg	27-32 pg
MCHC	30.4	g/dL	29-34 g/dL
RDW SD	48	fL	30.0-57.0 fL
RDW CV	18	%	10-16%



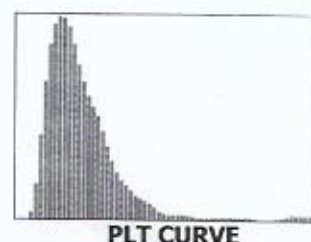

Checked By.....
Medical Technologist.
Radical Hospital Ltd.
Uttara,Dhaka.

Dr. Sumaiya Khatun
MBBS,MD (Gold Medilist) (BSMMU)
Associate Professor
Dept.Of Microbiology
East West Medical College & Hospital.



Bill No	DIA24070686	Received Date	27/07/2024
Patient's Name	MD EKRAMUL KABIR		
Patient's Age	58Y 6M 6D	Patient's Sex	Male
Ref. by	Dr. Mir Md. Raihan MBBS,(DU),CCD(BIRDEM),PGT(Eye),DFM	CDC NO	C/O/2101
Sample	BLOOD		

SEROLOGICAL REPORT

Test Name

Result

HBs Ag (Method : (ICT)	Negative
HIV 1 & 2 (Method : (ICT)	Negative
<u>BLOOD GROUPING RESULT</u>	
ABO Blood Group	"A" (+ve)
Rh(D)Factor	Positive

Checked By

Medical Technologist,
Radical Hospital Ltd.

Dr. Sumaiya Khatun
MBBS, MD (Microbiology)
Associate Professor
Dept. of Microbiology
East West Medical College and Hospital.

Bill No	DIA24070686	Received Date	27/07/2024
Patient's Name	MD EKRAMUL KABIR		
Patient's Age	58Y 6M 6D	Patient's Sex	Male
Ref. by	Dr. Mir Md. Raihan MBBS,(DU),CCD(BIRDEM),PGT(Eye),DFM	CDC NO	C/O/2101
Sample	URINE		

DRUG ABUSE TEST

METHOD: Immunochromato graphic Assay (Rapid one Step Test)

Test Name	Result
-----------	--------

Drug Level of Urine

Cocaine	Negative
Morphine	Negative
Marijuana	Negative
Barbiturates	Negative
Amphetamines	Negative
Phencyclidine	Negative
Alcohol	Negative
Benzodiazepines	Negative
Methadone	Negative
Propoxyphene	Negative

Checked By



Medical Technologist,
Radical Hospital Ltd.

Dr. Sumaiya Khatun

MBBS, MD (Microbiology)

Associate Professor

Dept. of Microbiology

East West Medical College and Hospital.

Bill No	DIA24070686	Received Date	27/07/2024
Patient's Name	MD EKRAMUL KABIR		
Patient's Age	58Y 6M 6D	Patient's Sex	Male
Ref. by	Dr. Mir Md. Raihan MBBS,(DU),CCD(BIRDEM),PGT(Eye),DFM	CDC NO	C/O/2101
Sample	URINE		

URINE ROUTINE EXAMINATION**PHYSICAL EXAMINATIONMICROSCOPIC EXAMINATION**

Quantity	Sufficient	CELLS / HPF	
Color	Straw	RBC	Nil
Appearance	Clear	Pus Cells	1-2/HPF
Sediment	Nil	Epithelial	0-2/HPF

CHEMICAL EXAMINATION CASTS / LPF

Reaction	Acidic	RBC	Nil
Albumin	Nil	WBC	Nil
Sugar	Nil	Epithelial	Nil
Ex.Phosphate	Nil	Granular	Nil
		Hyaline	Nil

ON REQUESTCRYSTALS & OTHERS

Bile Salt	Not Done	Urates	Nil
Bile Pigment	Not Done	Uric Acid	Nil
Ketones	Not Done	Calcium oxalate	Nil
Urobilinogen	Not Done	Amor. Phos	Nil
B.J. Protein	Not Done	Hippurate crystal	Nil

Checked By


Medical Technologist.
Radical Hospital Ltd.

Dr. Sumaiya Khatun

MBBS, MD (Microbiology)

Associate Professor

Dept. of Microbiology

East West Medical College and Hospital.

DEPARTMENT OF RADIOLOGY & IMAGING

ID. No. : 24070686 Receive: 27/07/2024 Print: 27/07/2024
Patient's Name : MD EKRAMUL KABIR
Age : 58 YRS Sex : M
Refd. by : Dr. Mir Md. Raihan MBBS,(DU),CCD(BIRDEM),PGT(Eye),DFM

X-RAY OF CHEST (DIGITAL)

Diaphragm : Both hemidiaphragm are normal in position.
C-P angles are clear.

Heart : Normal in T.D.

Lung : Lung fields are clear.

Bony thorax : Reveals no abnormality.

Comments : Normal chest skiagram.

Prof. Dr. Md. Mojibor Rahman
MBBS, DMRD (Radiology & Imaging)
Head of the Department (Radiology & Imaging)
Sylhet Women's Medical College Hospital

ID: *Mr. Ektamul Kabir*
Male 58 Years
mmHg

27-07-2024 13:48:16
HR : 57 bpm

P : 110 ms
PR : 160 ms
QRS : 90 ms
QT/QTc : 422/411 ms
P/QRS/T : 45/29/17 °
RV5/SV1 : 1.332/0.896 mV

Diagnosis Information:

Sinus bradycardia
Normal ECG except for rate

Report Confirmed by:



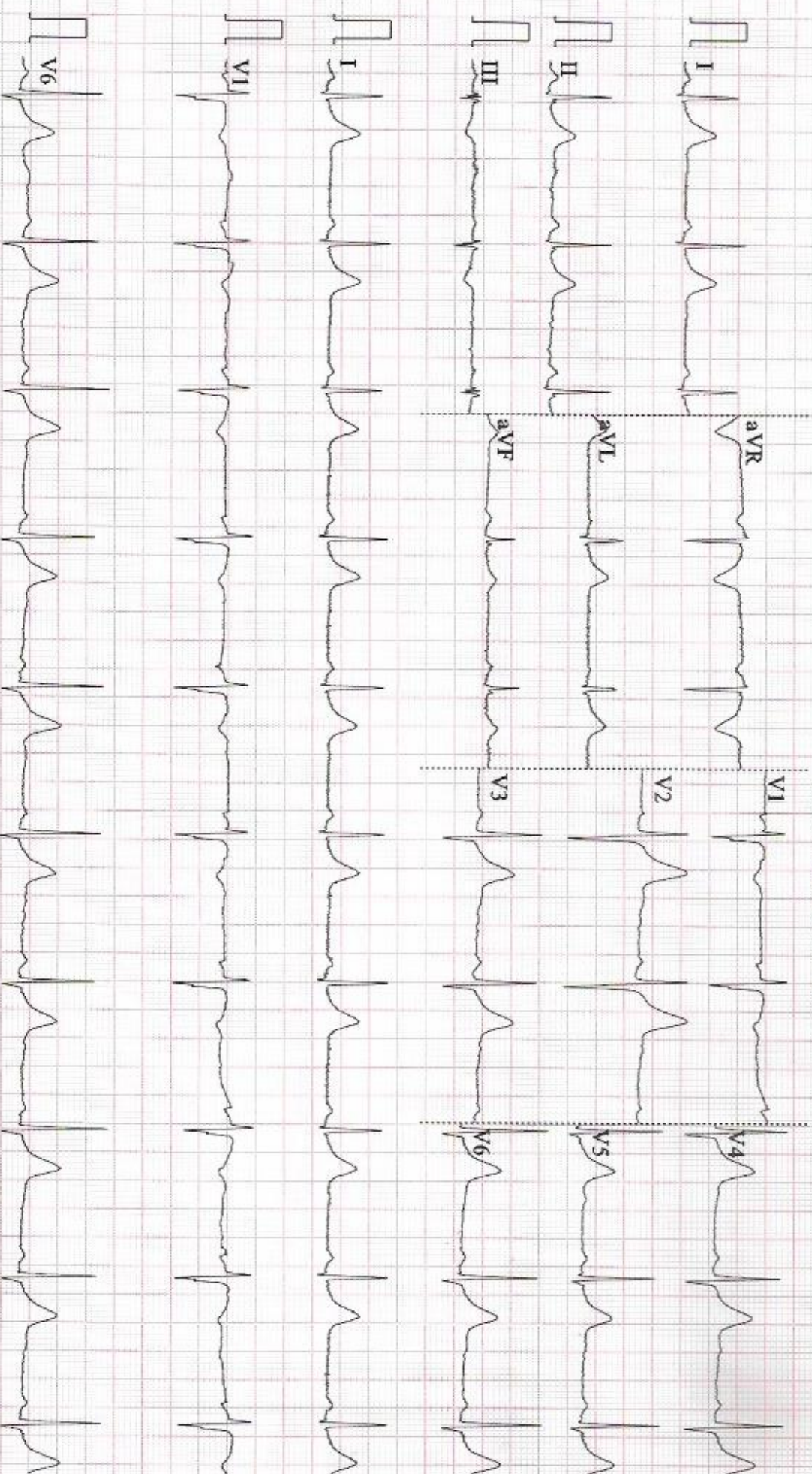

DEPARTMENT OF RADIOLOGY & IMAGING

ID. No. : 24070686 Receive: Print:27/07/2024
Patient's Name : MD EKRAMUL KABIR
Age : 58 YRS Sex : M
Refd. by : Dr. Mir Md. Raihan MBBS,(DU),CCD(BIRDEM),PGT(Eye),DFM

ELECTROCARDIOGRAM (E.C.G) REPORT

Rate : 57 b/min
Rhythm : Regular
P-Wave : Normal
P-R Interval : Normal
QRS Complex : Normal
ST. Segment : Is electric
T. Wave : Normal

Impression : Findings are within normal limit.


Dr. Debashish Paul
MBBS, MD (Cardiology)
Associate Professor
Department of Cardiology
Sylhet Women's Medical College Hospital

This report has been electronically signed

Page 1 of 1