REPORT OF MEDICAL EXAMINATION OF SEAFARER BY AN APPROVED MEDICAL EXAMINER.

As per Merchant Shipping (Medical Examination) Rules 2000 and ISM / STCW code 1/9 and ILO convention 147 (MLC 2006)

DR. MIR MD. RAIHAN MBBS,(DU), DFM

RADICAL HOSPITAL LIMITED,
35 SHAH MAKHDUM AVENUE, UTTARA, DHAKA-1230.
TEL: +88027920116, +88 01955567000. EMAIL: radical_hospitals@yahoo.com

Name: HASAN (Surname) ROBIUL (First Name) (Middle Initial) Sex: MALE Serial No:

Date of Birth: 01/06/1995 PP/CDC: C10/10808 Rank: 4/E

Vessel: M.T HELGA Type: Crude oil Tanker. Route:

Home Address: Bernaiya, Chistoshi Bazar, Shahrasti, Chandpur

Company Name:

Medical History

Please answer the following to the best of your knowledge.

Is there any past / present history of any of the following	Candidate Declaration Yes	Candidate Declaration No	Examiner Record Yes	Examiner Record No
Severe one-sided headaches (Migraine)		✓		✓
Head Injury / Concussion / Loss of Memmory		✓		✓
Fits / Epilepsy / Dizziness / Fainting		✓		✓
Eye / Vision Problems (Glasses, etc)		✓		✓
Hearing Impairment		✓		✓
Ear / Nose / Throat problems		✓		✓
Stomach / Bowel disorders		✓		✓
Gall stones / Kidney disorders		✓		✓
Jaundice / Liver Disease		✓		✓
Piles / Varicose veins		✓		✓
Blood Disorder		✓		✓
Female Disorder		✓		✓
Notes				

	Candidate Declaration Yes	Candidate Declaration No	Examiner Record Yes	Examiner Record No
Hernia / Hydrocoele / Appendicitis		✓		✓
High / Low blood pressure / Heart disease		✓		✓
Asthama / Bronchitis / Tuberculosis		✓		✓
Allergy / Skin disease		✓		✓
Infection / Contagious Disease		✓		✓
Addiction to alcohol / drugs / tobacco		✓		✓
Fracture / Dislocation / Injury / Amputation		✓		✓
Major / Minor Operation		✓		✓
Diabetes		✓		✓
Nervous / Mental disease / Sleep disorder		✓		✓
Mallignant disease (Cancer)		✓		✓
Signed off on medical grounds / Declared Unfit		✓		✓

Medical Examination

Height	Weight in Kgs	Chest Insp-Exp	Blood Pressure in mm of Hg	Pulse--Beats / min	Resp.Rate / min	General Condition
166cm	65kg	40-38 cm	120/70 mm Hg	78/min	18/min	Good

Distant Vision	Unaided	Corrected
Right Eye	6/6	
Left Eye	6/6	

Colour Vision		Normal	Abnormal
	Ishihara	✓	
	Other	Normal	Abnormal

Field of Vision: Normal / Abnormal

Audiometry	Hz	500	1000	2000	3000	4000	5000	6000	8000
Right Ear	dB	20	20	20					
Left Ear	dB	20	20	20					

Hearing	Right Ear	Left ear
	4	4

Systemic Examination

	Normal	Abnormal
Head & Neck	✓	
Eyes	✓	
Ears / Nose / Throat	✓	
Teeth / Oral Cavity	✓	
Musculo Skeletal system	✓	
Nervous system	✓	
Reflexes	✓	
Skin	✓	

Notes

FIT FOR SEA SERVICE
AS
AS PER MLC 2006
Enhanced GARD Medicals done

	Normal	Abnormal
Respiratory system	✓	
Cardiovascular system	✓	
Per Abdomen	✓	
Genito-urinary system	✓	
Others	✓	
Hernia / Hydrocoele	✓	
Varicose Veins	✓	
Fissure/Fistula/Piles	✓	

Investigations

Blood	Result	Normal
Hemoglobin	15.0 gm%	14-16 gm %
Total WBC count	9000 cu.mm	4000-11000 / cu.mm
Neu 71 % Lymp 22 % Eos 03 Ba 00 % Mo 04 %		
Malarial parasite	Not Found.	
ESR	05 mm / 1st hour	1- - 15 mm / hr
SGPT	29 U/L	9--43 U / L
S.Cholesterol	mg/dl	145--260 mg / dl
S.Tnglycerides	mg/dl	upto 200 mg /dl
Blood Sugar	RBS PPBS	upto 125 mg %
HbsAg	Negative	
HIV I & II	Negative	
VDRL	Non Reactive	
Others		
Blood Group		GGTP U/L

Urine	
Colour	Straw
Specific Gravity	N/A
pH	N/A
Albumin	N/A
Sugar	N/A
Bile pigment	N/A
Bile salts	N/A
Occult blood	N/A
RBC cells	N/A
Leucocytes	N/A
Others	

ECG : Normal TMT: N/E

X-Ray Chest: Normal

Spirometry: Normal

Drugs of Abuse: Negative

USG: N/E

Result of Medical Examination

On the basis of the examinee's history, clinical examination and diagnostic tests, I,Dr. MIR MD Raihan , hereby declare the examinee medically

Fit Unfit Temporarily unfit Permanently unfit Should be re-examined in days / weeks / months.

Remarks / Recommendations

I, certify that all information required under Annexure E & F of M.S. (Medical Examination) Rules 2000 is incorporated in this Certificate

This certificate is valid till: 28 JUL 2026

Candidate's Signature

Official Stamp

Doctor's signature:

Date: 29 JUL 2024

Radical Hospital Ltd. As Per-MLC-2006 DG Shipping Bangladesh Approved

DR. MIR. MD. RAIHAN
MBBS (DU), DFM, CCD (Birdem), PGT (Ophth)
BMDC A-55144, MMC-BGD-016
DG Shipping Bangladesh Approved
General Physician
Radical Hospitals Limited

04.2024.7086

ID NO	**: 24070767**	**Date**	**: 29/07/2024**
Patient's Name	**: ROBIUL HASAN**	**Age**	**: 29Y 3M 3D**
Ref. By	**: DR.MIR MD.RAIHAN MBBS,(DU),CCD(BIRDEM),PGT(EYE),DFM-C/O/10808**	**Sex**	**: Male**
Specimen	**: Blood**		

(Relevent estimations were carried out by KT -44 Haematology Analyzer with checked manually)

HAEMATOLOGY REPORT

Parameter	Results		Reference Values
Haemoglobin(Hb)	**15.0**	**g/dl**	M:12-16, F:10-14.0 g/dl
ESR(Westergren)	**05**	**mm/1st hr**	M:0-10, F:0-20 mm/1st hr
TOTAL WBC COUNT	**9,000**	**/cumm**	4,000 - 11,000 /cumm
DIFFERENTIAL COUNT			
Neutrophils	71	%	(40 - 75)%
Lymphocytes	22	%	(20-45)%
Monocytes	04	%	(2-10)%
Eosinophils	03	%	(1-6)%
Basophil	00	%	0-1 %
TOTAL CIR. EOSIONOPHIL COUNT	**270**	**/cumm**	40 - 450 /cumm
TOTAL PLATELET COUNT(PC)	**302,000**	**/cumm**	1,50,000-4,50,000 /cumm
MPV	10.6	fL	7.0 -11.0 fL
PDW-CV	16.5	%	10 - 18 %
PCT	0.32	%	0.10 - 0.28
P-LCR	30.8	%	9.00 - 45.00%
P-LCC	93	x10^3/uL	13 - 129 x10^3/uL
RBC COUNT	**5.74**	**m/ul**	M: 4.5-6.5, F: 3.8-5.8 m/ul
HCT/PCV	48.5	%	M: 40-54%, F: 37-47%
MCV	84.5	fL	76-94 fL
MCH	26.1	pg	27-32 pg
MCHC	31	g/dL	29-34 g/dL
RDW SD	46	fL	30.0-57.0 fL
RDW CV	15.9	%	10-16%

WBC CURVE

PLT CURVE

RBC CURVE

Checked By:
Medical Technologist.
Redical Hospital Ltd.
Uttara,Dhaka.

Dr. Sumaiya Khatun
MBBS,MD (Gold Medilist) (BSMMU)
Associate Professor
Dept.Of Microbiology
East West Medical College & Hospital.

radical_hospitals@yahoo.com, www.radicalhospital.com

RADICAL HOSPITAL LIMITED

Bill No	DIA24070767	Received Date	29/07/2024
Patient's Name	ROBIUL HASAN		
Patient's Age	29Y 3M 3D	Patient's Sex	Male
Ref. by	Dr. Mir Md. Raihan MBBS,(DU),CCD(BIRDEM),PGT(Eye),DFM	CDC NO	C/O/10808
Sample	BLOOD		

BIOCHEMISTRY REPORT

Test Name	Result	Reference Range
Serum Bilirubin (Total)	0.56 mg/dl	0.2 - 1.1 mg/dl
Serum ALT (SGPT)	29.0 U/L	Up to 40 U/L

REMARKS (IF ANY)

IN VIEW OF THE LIVER FUNCTION TEST RESULT, HIS BLOOD IS FREE FROM TOXIC EFFECT OF CHEMICAL

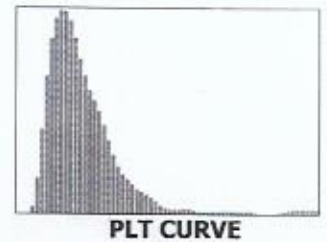

Checked By

Medical Technologist.
Radical Hospital Ltd.

Dr. Sumaiya Khatun
MBBS, MD (Microbiology)
Associate Professor
Dept. of Microbiology
East West Medical College and Hospital.

radical_hospitals@yahoo.com, www.radicalhospital.com

Bill No	DIA24070767	Received Date	29/07/2024
Patient's Name	ROBIUL HASAN		
Patient's Age	29Y 3M 3D	Patient's Sex	Male
Ref. by	Dr. Mir Md. Raihan MBBS,(DU),CCD(BIRDEM),PGT(Eye),DFM	CDC NO	C/O/10808
Sample	**BLOOD**		

SEROLOGICAL REPORT

Test Name	Result
HBs Ag (Method : (ICT)	Negative
HIV 1 & 2 (Method : (ICT)	Negative

Checked By

Medical Technologist.
Radical Hospital Ltd.

Dr. Sumaiya Khatun
MBBS, MD (Microbiology)
Associate Professor
Dept. of Microbiology
East West Medical College and Hospital.

RADICAL HOSPITAL LIMITED

radical_hospitals@yahoo.com, www.radicalhospital.com

Bill No	DIA24070767	Received Date	29/07/2024
Patient's Name	ROBIUL HASAN		
Patient's Age	29Y 3M 3D	Patient's Sex	Male
Ref. by	Dr. Mir Md. Raihan MBBS,(DU),CCD(BIRDEM),PGT(Eye),DFM	CDC NO	C/O/10808
Sample	URINE		

URINE ROUTINE EXAMINATION

PHYSICAL EXAMINATIONMICROSCOPIC EXAMINATION

Quantity	Sufficient	CELLS / HPF	
Color	Straw	RBC	Nil
Appearance	Clear	Pus Cells	1-2/HPF
Sediment	Nil	Epithelial	0-2/HPF

CHEMICAL EXAMINATION CASTS / LPF

Reaction	Acidic	RBC	Nil
Albumin	Nil	WBC	Nil
Sugar	Nil	Epithelial	Nil
Ex.Phosphate	Nil	Granular	Nil
		Hyaline	Nil

ON REQUESTCRYSTALS & OTHERS

Bile Salt	Not Done	Urates	Nil
Bile Pigment	Not Done	Uric Acid	Nil
Ketones	Not Done	Calcium oxalate	Nil
Urobilinogen	Not Done	Amor. Phos	Nil
B.J. Protein	Not Done	Hippurate crystal	Nil

Checked By

Medical Technologist.
Radical Hospital Ltd.

Dr. Sumaiya Khatun
MBBS, MD (Microbiology)
Associate Professor
Dept. of Microbiology
East West Medical College and Hospital.

RADICAL HOSPITAL LIMITED

radical_hospitals@yahoo.com, www.radicalhospital.com

Bill No	DIA24070767	Received Date	29/07/2024
Patient's Name	ROBIUL HASAN		
Patient's Age	29Y 3M 3D	Patient's Sex	Male
Ref by	Dr. Mir Md. Raihan MBBS,(DU),CCD(BIRDEM),PGT(Eye),DFM	CDC NO	C/O/10808
Sample	URINE		

DRUG ABUSE TEST

METHOD: Immunochromato graphic Assay (Rapid one Step Test)

Test Name	Result
Drug Level of Urine	
Cocaine	Negative
Morphine	Negative
Marijuana	Negative
Barbiturates	Negative
Amphetamines	Negative
Phencyclidine	Negative
Alcohol	Negative
Benzodiazepines	Negative
Methadone	Negative
Propoxyphene	Negative

Checked By

Medical Technologist.
Radical Hospital Ltd.

Dr. Sumaiya Khatun
MBBS, MD (Microbiology)
Associate Professor
Dept. of Microbiology
East West Medical College and Hospital.

RADICAL HOSPITAL LIMITED

radical_hospitals@yahoo.com, www.radicalhospital.com

DEPARTMENT OF RADIOLOGY & IMAGING

ID. No.	:	24070767	Receive:29/07/2024	Print: 29/07/2024
Patient's Name	:	ROBIUL HASAN		
Age	:	29 YRS	*Sex*	: M
Refd. by	:	Dr. Mir Md. Raihan MBBS,(DU),CCD(BIRDEM),PGT(Eye),DFM		

X-RAY OF CHEST (DIGITAL)

Diaphragm	:	Both hemidiaphragm are normal in position. C-P angles are clear.
Heart	:	Normal in T.D.
Lung	:	Lung fields are clear.
Bony thorax	:	Reveals no abnormality.
Comments	:	**Normal chest skiagram.**

Prof. Dr. Md. Mojibor Rahman
MBBS. DMRD (Radiology & Imaging)
Head of the Department (Radiology & Imaging)
Sylhet Women's Medical COllege Hospital

This report has been electronically signed.

ID: Rozul Hasan.

Male 29 Years

mmHg

29-07-2024 14:16:20

HR	:	75	bpm
P	:	88	ms
PR	:	148	ms
QRS	:	78	ms
QT/QTc	:	352/394	ms
P/QRS/T	:	29/57/24	°
RV5/SV1	:	1.238/1.291	mV

Diagnosis Information:

Sinus rhythm

Normal ECG

Report Confirmed by:

0.67~100Hz AC50 25mm/s 10mm/mV 4*2.5s+3r ♥75 SE-1200Express V2.21 Glasgow V28.6.0 Radical Hospital

RADICAL HOSPITAL LIMITED

radical_hospitals@yahoo.com, www.radicalhospital.com

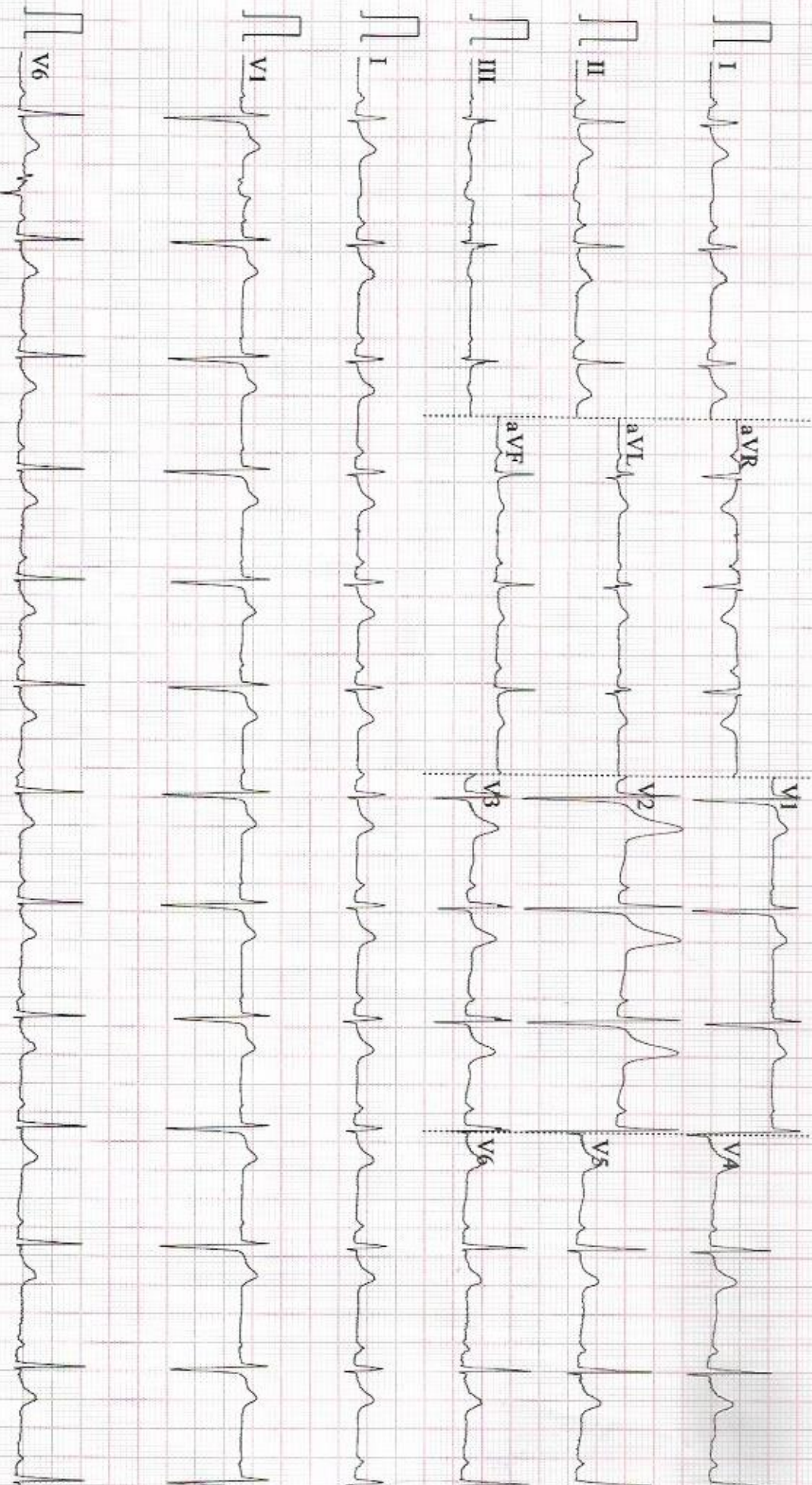

DEPARTMENT OF RADIOLOGY & IMAGING

ID. No.	:	24070767	Receive: Print:29/07/2024		
Patient's Name	:	ROBIUL HASAN			
Age	:	29 YRS	*Sex*	:	M
Refd. by	:	**Dr. Mir Md. Raihan MBBS,(DU),CCD(BIRDEM),PGT(Eye),DFM**			

ELECTROCARDIOGRAM (E.C.G) REPORT

Rate	:	75 b/min
Rhythm	:	Regular
P-Wave	:	Normal
P-R Interval	:	Normal
QRS Complex	:	Normal
ST. Segment	:	Is electric
T. Wave	:	Normal

Impression : **Findings are within normal limit.**

Dr. Debashish Paul
MBBS, MD (Cardiology)
Associate Professor
Department of Cardiology
Sylhet Women's Medical College Hospital

This report has been electronically signed

INTERNATIONAL CERTIFICATE OF VACCINATION OR REVACCINATION AGAINEST CHOLERA
CERTIFICAT INTERNATIONUAX DE VACCINATION OU DE REVACCINATION CON IRE LE CHOLERA

This is to certify that ROBIUL HASAN
JE Soussigne' (e) certifie que

date of birth 01-06-1995 Sex MALE
no' (e) le sexe

Whose signature follows
dont la signature suit

has on the Date indicated been vaccinated or revaccinated against cholera
a e'te' vaccine (e) ar revaccine' (e) contre le fievre jaune a ia datc indiquee.

Date	Signature and professional Status of Vaccinator Signature et qualite profes-sionelle vaccinateur	Approved Stamp Cechet d'authentiftcation
1 17 JAN 2023	DR. MIR. MD. RAIHAN MBBS (DU), DFM, CCD (Birdem), PGT (Ophth) BMDC A-55144, MMC-BGD-016 DG Shipp.ng Bangladesh Approved General Physician Radical Hospitals Limited.	ORAL CHOLERA "DUKORAL" Valid Upto 2 yrs

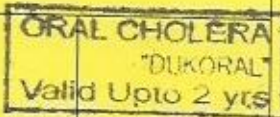

2		
3 30 JAN 2024	30 JAN 2024 Dr. Md. Rafiqul Islam	ORAL CHOLERA DUKORAL Valid for 2 Years

CENTER FOR VACCINATION 35, Shah Makhdum Avenue Uttara, Dhaka BANGLADESH

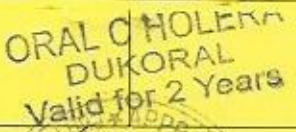

The validity of this certificate shall extend for a period of two years, beginning six days after the first injection of vaccine or, in the event of revaccination within such period of two years, on the date of that revaccination.

Notwithstanding the above provision in the case of a pilgrim, tins certificate shall indicate that two injections have been given at an interval of seven days and its validity shall commence from the date of the second injection.

The approved stamp mentioned above must be in a form prescribed by the health administration of the territory in which the vaccination is perfomed.

Any amendment of this certificate or erasure or failure to complete any pan of it. May render in invalid.

La validity dece certificate couvre unc period de six mois commencent six Jours a prea is premiere injection du vaccin ou, dans le cai a" unc revaccination a, cour. d;;gtte period do six mois jour de cettc revaccination.

Nonobstant les. despositions ci-dessue dans le cas d' un pelerin le present certificate dottlalre mention de deux injections partiquees a sept jours d'. intervaile et sa validite cofllmence lejour dc la seconde. injection:

De cachet d' authentificalion doit etre c_anforme au modele present per I, administration sanitaite du territoire ou la vaccination est effectuee, j

Toute correction ou rahfe sur le certificate ou I o. mission d' une quelconque des mantions qu il comporte pe ut effectersa validite.

INTERNATIONAL CERTIFICATE OF VACCINATION OR REVACCINATION AGAINEST YELLOW FEVER
CERTIFICAT INTERNATIONUAX DE VACCINATION OU DE REVACCINATION CONTRE LA FIEVRE JAUNE

This is to certify that ROBICL HASTAN
JE Soussigne' (e) certifie que

date of birth 01-06-1995 sex MALE
no' (e) le sexe

Whose signature follows
don't la signature suit

has on the Date indicated been vaccinated or revaccinated against cholera
a e'te' vaccine (e) ar revaccine' (e) contre le fievre jaune a ia datc indiquee.

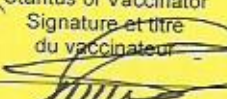

Date	Signature and professional Stahtus of Vaccinator Signature et titre du vaccinateur	Manufacturer and batch no of vaccine Fabricanl du vaccin et nunnc' ro du lot	Official sump of vaccinating centre Cachet officicl du centre de vaccination
1 17 JAN 2023	DR. MIR. MD. RAIHAN MBBS (DU), DFM, CCD (Birdem), PGT (Ophth) BMDC A-55144, MMC-BGD-016 DG Shipp.ng Bangladesh Approved General Physician Radical Hospitals Limited.	YELLOW FEVER VACCINE L NO DATE	CENTER FOR VACCINATION 35, Shah Mokhdum Avenue Uttara, Dhaka BANGLADESH
2			

3			
4			

This certificate is valid only if the vaccine used has been approved by the world I Icalih organization and vaccinating.centre has been designated by health administration for the territory in which that centre Is situated.

The validity of his certificate shall extend for a period of ten years, beginning in days after the date of vaccination or in the event of a revaccination within sch period often years, from the date of the revaccinalion.

This certificate must be signed by a medical practitioner in his own hand; his official stamp is not an accepted substitute for die signature.

Any amendment of this certificate, or erasure, of failure to complete any part of it, may render it invalid.

Ce certificate n' est avalable que si Ic vaccina employe" a c-' tc,' a approve" par I' organisa_ tion Mondiale de la santc" et sile centre a" uaiiif,aiion ae" tc'tra6fiiiie pali-aminsIralion sanitaire du (erriloire dans Icqucl'ce centre est siture;.

La validite' de ce certilicat couvrc une pe'riodc de dix ans comencant dix joursaprcs la date de,la vaccination ou, dans le cas dune reiaccinaiion.u .ou., a.-cittc lie,iio,i. a" dix ans. lejour de cettc revaccination.

Ca certificate do it ctrc signc'uq1 un me'decin de sa propre main, son cachet offiiciar nc pouvant cue conside' commc Icnant lieu de signature.

Toute eoreciion ou rahire sur le certificate ou l'omission d' une quelconque des mentions qu'il comporte pent allectcr sa validite.