



HAQUE & SONS LTD.

Tel: +880 31 716214-6, Fex: +880 31 710530



Rummana Haque Tower, 1267/A, Goshaildanga, Agrabad C/A, Chattogram, Bangladesh.

Accredited By : BMDC Accreditation No. A 55144

PATIENT CONTROL NUMBER: HS4667FF

MEDICAL EXAMINATION CERTIFICATE

RNAME	ISLAM	FIRST NAM		MMAD		MIDDLE NAME	TARIQU	1	
ACE AND D	ATE OF BIRTH	PASSPOR	T NUMBER	57700 TF 9750		SEAMAN'S BO		-	
SIRAJGON		- AUGI ON		44751		ora annua o oo	CO4667		
TIONALITY	1070 (0000000000000000000000000000000000	☑ Male	☐ Female		PE: CHE	EM. TANKER TRA	11.07.000000		RLD WII
RMANENT I	HOME ADDRESS :					CT NUMBER :		361029	(SELF)/0
	MOLITARIO DE CONTRATOR	0.0 051 1/11	OLU DICT	CIDA ICONII	DANK	_	15	ST ASSIS	TANT
. CHAR LA	KSHMIPUR, P.O. SARATOIL,	P.S. BELKU	CHI, DIST.	SIRAJGONJ.	RANK		-	ENGINE	EER
					100.7				
lave you ev	er had any of the following cor	ditions?							
Co	ndition	YES	NO,	Conditi	0.0			YES	NO.
30000	e/vision problem		1		roblems				1
1000	h blood pressure	П	70		smoke?				6
500 H 1000	art/vascular disease	D	1.		on/surger	v		1.1	K
10000	art surgery		6	2000	y/seizures			П	B
1000	ricose veins		A	1955	ss/fainting				6
	thma/bronchitis		11		conscious			(0)	1/4
	od disorder	П	10		tric proble			EJ \	M
	betes	П	100	25 Depres		100	(1)	2/	B
	yroid problem		1/1		ted suicide	0	11	101	1/1
(2) 5759	gestive disorder		Ø.		memory		1		10
101000 10000	Iney problem	()	1	17.55	e problem	C1 1	115	Ò	10
	in problem	[]	hy	2002 17 192 TO	headache		110		19
	ergies		De	30 Ear/nos	se/throat	problems	12		A
	ectious/contagious diseases	П	'\(\pi\)	2000 P. L. L. W. W. C.	ted mobili				n
	mia		1/	32 Back pi	roblems				P,
16 Ge	enital disorders		rh.						1
	ilitar disorders	200	155	33 Amputa	ation				
17 Pre If any of the Additional 35 Ha	egnancy above questions were answer questions ave you ever been signed off as	ed "yes", plea	7/1	34 Fractur	ation es/disloca	ations		YES	NO
17 Pre If any of the Additional 35 Ha 36 Ha 37 Ha 38 Ha 39 An	egnancy above questions were answer questions eve you ever been signed off as eve you ever been hospitalised eve you ever been declared un- es your medical certificate ever e you aware that you have any	ed "yes", pleased sick or repairs for sea duty been restricted medical prob	riated from a	34 Fractur ails. a ship? ed? ses or illnesses	es/disloca			YES	NO STATE OF
17 Pre If any of the Additional 35 Ha 36 Ha 37 Ha 38 Ha 39 Ard 40 Do	above questions were answer questions eve you ever been signed off as eve you ever been hospitalised eve you ever been declared un- es your medical certificate ever e you aware that you have any e you feel healthy and fit to	ed "yes", please sick or repair sick or repair sick or repair sick or restricted medical probable perform the control of the c	riated from a	34 Fractur ails. a ship? ed? ses or illnesses	es/disloca			YES	NO STATE OF
17 Pre If any of the Additional 35 Ha 36 Ha 37 Ha 38 Ha 39 Ari 40 Do 41 An	egnancy above questions were answer questions eve you ever been signed off as eve you ever been hospitalised eve you ever been declared un- es your medical certificate ever e you aware that you have any ever you allergic to any medication	ed "yes", please sick or repair sick or repair sick or repair sick or restricted medical probable perform the control of the c	riated from a	34 Fractur ails. a ship? ed? ses or illnesses	es/disloca			YES	NO STATE OF
17 Pre If any of the Additional 35 Ha 36 Ha 37 Ha 38 Ha 39 Ard 40 Do	egnancy above questions were answer questions eve you ever been signed off as eve you ever been hospitalised eve you ever been declared un- es your medical certificate ever e you aware that you have any ever you allergic to any medication	ed "yes", please sick or repair sick or repair sick or repair sick or restricted medical probable perform the cons?	riated from a revoke alems, disease duties of you	34 Fractur ails. a ship? ed? ses or illnesses	es/disloca			YES	NO DE LA COMPANIA
17 Pre If any of the Additional 35 Ha 36 Ha 37 Ha 38 Ha 39 An 40 Do 41 An Comments:	egnancy above questions were answer questions eve you ever been signed off as eve you ever been hospitalised eve you ever been declared un- est your medical certificate ever e you aware that you have any ever you allergic to any medication	ed "yes", please sick or repair of the sea duty been restricted medical probable perform the cons?	riated from a Ped or revoke lems, disease duties of you	34 Fracturails. a ship? ad? ses or illnesses' ur designated po	es/disloca			YES	De de de la
17 Pre If any of the Additional 35 Ha 36 Ha 37 Ha 38 Ha 39 Ari 40 Do 41 An Comments:	egnancy above questions were answer questions eve you ever been signed off as eve you ever been hospitalised eve you ever been declared un- est your medical certificate ever e you aware that you have any e you feel healthy and fit to e you allergic to any medication F e you taking any non-prescript	ed "yes", please sick or repair of the sea duty been restricted medical probable perform the cons?	riated from and a revoke alems, disease duties of you	34 Fracturails. a ship? ad? ses or illnesses' ur designated po	es/disloca			YES	NO CONTRACTOR
17 Pre If any of the Additional 35 Ha 36 Ha 37 Ha 38 Ha 39 Ari 40 Do 41 An Comments:	egnancy above questions were answer questions eve you ever been signed off as eve you ever been hospitalised eve you ever been declared un- est your medical certificate ever e you aware that you have any ever you allergic to any medication	ed "yes", please sick or repair of the sea duty been restricted medical probable perform the cons?	riated from and a revoke alems, disease duties of you	34 Fracturails. a ship? ad? ses or illnesses' ur designated po	es/disloca			YES	De de de la
17 Pre If any of the Additional 35 Ha 36 Ha 37 Ha 38 Ha 39 Ari 40 Do 41 An Comments:	egnancy above questions were answer questions eve you ever been signed off as eve you ever been hospitalised eve you ever been declared un- est your medical certificate ever e you aware that you have any e you feel healthy and fit to e you allergic to any medication F e you taking any non-prescript	ed "yes", please sick or repair of the sea duty been restricted medical probable perform the cons?	riated from and a revoke alems, disease duties of you	34 Fracturails. a ship? ad? ses or illnesses' ur designated po	es/disloca			YES	De salas
17 Pre If any of the Additional 35 Ha 36 Ha 37 Ha 38 Ha 39 Ari 40 Do 41 An Comments:	egnancy above questions were answer questions eve you ever been signed off as eve you ever been hospitalised eve you ever been declared un- est your medical certificate ever e you aware that you have any e you feel healthy and fit to e you allergic to any medication F e you taking any non-prescript	ed "yes", please sick or repair of the sea duty been restricted medical probable perform the cons?	riated from and a revoke alems, disease duties of you	34 Fracturails. a ship? ad? ses or illnesses' ur designated po	es/disloca			YES	DE STORES
17 Pre If any of the Additional 35 Ha 36 Ha 37 Ha 38 Ha 39 An 40 Do 41 An Comments:	egnancy above questions were answer questions eve you ever been signed off as eve you ever been hospitalised eve you ever been declared un- est your medical certificate ever e you aware that you have any e you feel healthy and fit to e you allergic to any medication F e you taking any non-prescript se list the medications taken and	ed "yes", please sick or repair of the sea duty been restricted medical probable perform the cons?	riated from a red or revoke elems, disease duties of you elems, disease of your elems, disease elems, di	34 Fracturails. a ship? ad? sees or illnesses' ur designated po OARD SHIP ations? sage(s)	es/disloca	cupation?	tions and p	YES	A Control of
17 Pre If any of the Additional 35 Ha 36 Ha 37 Ha 38 Ha 39 Ari 40 Do 41 An Comments: 42 Ar If yes, please	egnancy above questions were answer questions eve you ever been signed off as eve you ever been hospitalised eve you ever been declared un- est your medical certificate ever e you aware that you have any e you feel healthy and fit to e you allergic to any medication F e you taking any non-prescript	ed "yes", please sick or repair of the sea duty been restricted medical probable perform the cons?	riated from a red or revoke elems, disease duties of you elems, of you elems, of you otion medical e(s) and dos	34 Fracturails. a ship? as ship? cd? sees or illnesses' ur designated portions? stage(s) om any health p	es/disloca ? osition/occ	cupation? als, health institu		YES	norities
17 Pre If any of the Additional 35 Ha 36 Ha 37 Ha 38 Ha 39 Ari 40 Do 41 An Comments: 42 Ar If yes, please I hereby au to Dr. Mir M	egnancy above questions were answer questions eve you ever been signed off as eve you ever been hospitalised eve you ever been declared un- est your medical certificate ever e you aware that you have any e you feel healthy and fit to e you allergic to any medication F e you taking any non-prescript se list the medications taken and thorize the release of all my pre-	ed "yes", please sick or repair of the sea duty been restricted medical probable perform the cons?	riated from and or revoke alems, disease duties of your little of your little of the l	34 Fracturails. a ship? as ship? cd? sees or illnesses' ur designated portions? stage(s) om any health p	es/disloca ? osition/occ	cupation? als, health institu		YES	norities
17 Pre If any of the Additional 35 Ha 36 Ha 37 Ha 38 Ha 39 Ari 40 Do 41 An Comments: 42 Ar If yes, please I hereby au to Dr. Mir M	above questions were answer questions eve you ever been signed off as eve you ever been hospitalised eve you ever been declared un- es your medical certificate ever e you aware that you have any e you feel healthy and fit to e you allergic to any medication F e you taking any non-prescript se list the medications taken an ethorize the release of all my pr Md. Raihan (approved medical me from my employment, beneficial	ed "yes", please sick or repair of the sea duty been restricted medical probable perform the cons?	riated from and or revoke alems, disease duties of your little of your little of the l	34 Fracturails. a ship? as ship? cd? sees or illnesses' ur designated portions? stage(s) om any health p	es/disloca ? osition/occ	cupation? als, health institu		YES	norities
17 Pre If any of the Additional 35 Ha 36 Ha 37 Ha 38 Ha 39 Ari 40 Do 41 An Comments: 42 Ar If yes, please I hereby au to Dr. Mir M	egnancy above questions were answer questions eve you ever been signed off as eve you ever been hospitalised eve you ever been declared un- est your medical certificate ever e you aware that you have any e you allergic to any medication F e you taking any non-prescript se list the medications taken an otherize the release of all my pr Md. Raihan (approved medical	ed "yes", please sick or repair of the sea duty been restricted medical probable perform the cons?	riated from and or revoke alems, disease duties of your little of your little of the l	34 Fracturails. a ship? as ship? cd? sees or illnesses' ur designated portions? stage(s) om any health p	es/disloca ? osition/occ	cupation? als, health institu		YES	norities
17 Pre If any of the Additional 35 Ha 36 Ha 37 Ha 38 Ha 39 Ari 40 Do 41 An Comments: 42 Ar If yes, please I hereby au to Dr. Mir M	above questions were answer questions eve you ever been signed off as eve you ever been hospitalised eve you ever been declared un- es your medical certificate ever e you aware that you have any e you feel healthy and fit to e you allergic to any medication F e you taking any non-prescript se list the medications taken an ethorize the release of all my pr Md. Raihan (approved medical me from my employment, beneficial	ed "yes", please sick or repair of the sea duty been restricted medical probable perform the cons?	riated from and or revoke alems, disease duties of your little of your little of the l	34 Fracturails. a ship? as ship? cd? sees or illnesses' ur designated portions? stage(s) om any health p	es/disloca ? osition/occ	cupation? als, health institu		YES	norities
17 Pre If any of the Additional 35 Ha 36 Ha 37 Ha 39 An 40 Do 41 An Comments:	egnancy above questions were answer questions Inve you ever been signed off as tive you ever been hospitalised tive you ever been declared unit is your medical certificate ever the you aware that you have any to you feel healthy and fit to the you allergic to any medication F The you taking any non-prescript tive list the medications taken and thorize the release of all my proper tive from my employment, bench	ed "yes", please sick or repair of the sea duty been restricted medical probable perform the cons?	riated from and or revoke alems, disease duties of your little of your little of the l	34 Fracturails. a ship? as ship? cd? sees or illnesses' ur designated portions? stage(s) om any health p	es/disloca ? osition/occ	cupation? als, health institu		YES	norities
17 Pre If any of the Additional 35 Ha 36 Ha 37 Ha 39 An 40 Do 41 An Comments:	egnancy above questions were answer questions eve you ever been signed off as eve you ever been hospitalised eve you ever been declared un- est your medical certificate ever e you aware that you have any ever you aware that you have any ever you allergic to any medication F e you taking any non-prescript se list the medications taken and thorize the release of all my present the properties of Seafarer AMINATION Signature of Seafarer AMINATION	ed "yes", please sick or repair sick or restrict medical probability of the purposition or prescripted the purposition of the purp	riated from a red or revoke elems, disease duties of you elems of you elems of you elems of you otion medical e(s) and dos al records from also certify the	34 Fracturalis. a ship? d? ses or illnesses' ur designated po OARD SHIP ations? sage(s) om any health p that my history of	es/disloca ? osition/occ	cupation? als, health institu above is true and	any false	YES	norities
17 Pre If any of the Additional 35 Ha 36 Ha 37 Ha 38 Ha 39 Ari 40 Do 41 An Comments: 42 Ar If yes, please I hereby au to Dr. Mir M disqualify m	egnancy above questions were answer questions Inve you ever been signed off as the you ever been hospitalised the you ever been declared un- the you aware that you have any to you feel healthy and fit to e you allergic to any medication. Figure you taking any non-prescript the list the medications taken and thorize the release of all my property of the property	ed "yes", please sick or repair sick or restrict medical probability of the purposition or prescripted the purposition of the purp	riated from a red or revoke elems, disease duties of you elems of you elems of you elems of you otion medical e(s) and dos al records from also certify the	34 Fracturails. a ship? as ship? cd? sees or illnesses' ur designated portions? stage(s) om any health p	es/disloca ? osition/occ	cupation? als, health institu above is true and	any false	YES	norities
17 Pre If any of the Additional 35 Ha 36 Ha 37 Ha 38 Ha 39 Ari 40 Do 41 An Comments: 42 Ar If yes, please I hereby au to Dr. Mir M disqualify m	egnancy above questions were answer questions eve you ever been signed off as eve you ever been hospitalised eve you ever been declared un- est your medical certificate ever e you aware that you have any ever you aware that you have any ever you allergic to any medication F e you taking any non-prescript se list the medications taken and thorize the release of all my present the properties of Seafarer AMINATION Signature of Seafarer AMINATION	ed "yes", please sick or repair sick or restrict medical probability of the purposition or prescripted the purposition of the purp	riated from a red or revoke elems, disease duties of you elems of you elems of you elems of you otion medical e(s) and dos al records from also certify the	34 Fracturalis. a ship? aship? d? sees or illnesses' ur designated po OARD SHIP ations? sage(s) om any health perhat my history of	es/disloca Position/occ professions contained	cupation? als, health institu above is true and	any false	YES	norities
17 Pre If any of the Additional 35 Ha 36 Ha 37 Ha 38 Ha 39 An 40 Do 41 An Comments: 42 An If yes, please I hereby au to Dr. Mir M disqualify m	egnancy above questions were answer questions eve you ever been signed off as eve you ever been declared unit is your medical certificate ever e you aware that you have any e you allergic to any medication F e you taking any non-prescript se list the medications taken and thorize the release of all my prescript and Raihan (approved medical me from my employment, beneficial me from my employment, beneficial and the from the first	ed "yes", please sick or repair sick or restrict medical probability of the purposition or prescripted the purposition of the purp	riated from a revoke alems, disease duties of you better the potion medical e(s) and dos al records from also certify the second process. Blood Pres	34 Fracturalis. a ship? aship? d? sees or illnesses' ur designated po OARD SHIP ations? sage(s) om any health perhat my history of	es/disloca Professiona contained	cupation? als, health institute above is true and above is true and according by Whispe	any false	YES	norities
17 Pre If any of the Additional 35 Ha 36 Ha 37 Ha 38 Ha 39 An 40 Do 41 An Comments: 42 An If yes, please I hereby au to Dr. Mir M disqualify m DICAL EXA Weight	egnancy above questions were answer questions live you ever been signed off as live you ever been declared unit is your medical certificate ever e you aware that you have any by you feel healthy and fit to e you allergic to any medication F e you taking any non-prescript se list the medications taken and thorize the release of all my promote the from my employment, beneficial and thorize the release of all my promote from my employment, beneficial and thorize the release of all my promote from my employment, beneficial and thorize the release of all my promote from my employment, beneficial and thorize the release of all my promote from my employment, beneficial and thorize the release of all my promote from my employment, beneficial and thorize the release of all my promote from my employment, beneficial and thorize the release of all my promote from my employment, beneficial and thorize the release of all my promote from my employment, beneficial and thorize the release of all my promote from my employment, beneficial and thorize the release of all my promote from my employment, beneficial and thorize the release of all my promote from my employment, beneficial and thorize the release of all my promote from my employment, beneficial and thorize the release of all my promote from my employment, beneficial and thorize the release of all my promote from my employment from my	ed "yes", please sick or repair of the sea duty been restricted medical probable perform the cons? IT FOR Division or prescripted the purpose evious medical practioner) I fits and claims	riated from a revoke alems, disease duties of you better the potion medical e(s) and dos al records from also certify the second process. Blood Pres	34 Fracturalis. a ship? aship? aship? ARD SHIP ations? sage(s) om any health per that my history of the source.	es/disloca	cupation? als, health institute above is true and above is true above is true and above is true and above is true above is true and above is true above is true and above is true above is	PULS	YES	norities

Detant Near Weat and early meets the standard lief down in STCW Code Section A-19 Colour vision as per STCW CODE Section A-19 Two parts of flast colour vision test: Date (day/month/year) 31, JAN 2074 Head Normal Abnormal Normal Right eye Light eye Ligh		- 1	Unaided	isual acuity	Λ	ded			Visual	fields
Determined the standard laid down in STCW Code Section A-19: West acousty meets the standard laid down in STCW Code Section A-19: Date of last colour vision test: Date (day/month/year) 3 J.AN 2024 Normal Abnormal Varicose veins Date of last colour vision test: Date (day/month/year) 3 J.AN 2024 Normal Abnormal Varicose veins Sinuses, nose, throat Varicose veins Normal Abnormal Varicose veins Normal Abnor			AND THE RESERVE OF THE PARTY OF	e Right	*******	Market Control			Normal	Defective
Normal Abnormal Defective	Distant			6/	1	6/6	Right e	we -		
Valual aculty meets the standard laid down in STCW Code Section A-197 Colour vision aper STCW CODE Section A-197 Date of last colour vision lest: Date (day/month/year) Date of last colour vision lest: Date (day/month/year) Abnormal Normal Abnormal Varicose veins Varicoseveins Normal Abnormal Normal Abnormal Normal Abnormal Normal Abnormal Normal Abnorm	2000 1000			100	0_	~				
Date of last colour vision test: Date (day/monthyear) 3 1 JAN 2024 Normal Abnormal Varicose veins Sinuses, nose, throat Normal Varicose, nose, throat Sinuses, nose, throat	Visual acuity me	eets the s	tandard laid do	own in STCW	Code	Section A-1/9				
Date of last colour vision test: Date (day/monthywar) 31 JAN 2024 Head Normal Abnormal Varicose veins Vari	Colour vision as	s per STC	W CODE Sec	tion A-I/9:					1 Defective	
Head					-		_ 500011		Delective	
Head Normal Abnormal Varicose veins Varicos	Date of last cold	our vision	test: Date (day	v/month/year)	31	JAN LUL4				27
Head Varicose veins Varicose Varicose veins Varicose veins Varicose veins Varicose Varicose veins Varicose Varicose veins Varicose veins Varicose veins Varicose Varicose veins Varicose Varicose	4000000		100	te incestates						
Head Varicose veins Varicose veins			12/2007/00/00/00							
Head Varicose voins Varicose voins				,						
Sinuses, nose, throat Vascular (inc. podal pulses)	ED-COL			Normal	Abnor	mal			N	ormal Abnorm
Mouthfleeth Ears (general) Tympanic membrane Eyes Anus (not rectal exam) Tympanic membrane Eyes Anus (not rectal exam) Tympanic membrane Eyes Department Tympanic membrane Eyes Department Tympanic membrane Eyes Department	THE PERSON NAMED IN COLUMN TWO IS NOT THE PERSON NAMED IN COLUMN TWO IS NAMED IN COLUMN TW			N			A TOTAL CONTRACTOR OF THE PARTY			000
Ears (general) Tympanic membrane Eyes Opthalmoscopy Opthal		throat		1						DI O
Tympanic membrane Eyes System Opthalmoscopy				1		Abdom	en and viscer	3		11/ 0
Eyes Opthalmoscopy Pupils Spine (CS, T/S and L/S) Eye movement Lungs and chest Breast examination Breast examination Heart Signe (CS, T/S and L/S) Breast examination General appearance Skin SULTS OF ANCILLARY EXAMINATIONS Chest X-Ray BIC CHEMICAL (LIVER FUNCTION TEST) BROOD RIE SGPT URINER NE BLOOD SILE SGPT URINER NE OTHERS BROOD GLUCOSE LEVEL Phenoxicities BLOOD GLUCOSE LEVEL Phenoxicities Barbiquates Chest X-Ray Blood Glucose Level Phenoxicities Barbiquates Companies Blood Glucose Level Phenoxicities Barbiquates Companies Blood Glucose Level Phenoxicities Barbiquates Companies Blood Glucose Level Companies Blood Glucose Level Companies Compani	있는 요. P. 이 이 전에 가장 있는 다시 있다면서.			1		Hemia				DI I
Opthalmoscopy Pupils Spine (C/S, T/S and L/S) Neurologic (full brief) Lungs and chest Breast examination Heart Schest X-Ray BIG CHEMICAL (LIVER FUNCTION TEST) Marijuana BLOOD RIE SGPT URINE RIE BLOOD RIE SGPT URINE RIE BLOOD RIE SSOT DRUG AND AL COHOL TEST HESAG BLOOD RIE SSOT HAEMOGLOBIN (HGB) DRUG AND AL COHOL TEST HESAG BLOOD SIE SER (WESTERGEN) Morphine Phetroycidine UPositive Phetroycidine UPositive Phetroycidine UPositive Phetroycidine UPositive Phetroycidine UPositive Phetroycidine UPositive U		brane		4				n)		7 0
Pupils Spine (C/S, T/S and L/S)				1						9 0
Eye movement		2		FI						0, 0
Lungs and chest Breast examination Heart Breast examination Heart Breast examination Breast examination	10242824			41				/S)		d, 0
Breast examination General appearance Skin General appearance General According General appearance General According General				11						A. 0
Heart Skin Skin				1/2						900
Chest X-Ray BIO CHEMICAL (LIVER FUNCTION TEST) Marijuana Positive Negative ECG BILLOD RIE SGPT URINE RIE OTHERS Normal LIRES Positive Negative Normal Negative Negative Normal Negative Negative Normal Negative Ne	Carlotte State Charles and a second second second	tion		NI			l appearance		1	7/10
Chest X-Ray BIO CHEMICAL (LIVER FUNCTION TEST) Marijuana Positive Negative Negative Record Positive Negative Negative	neart			1.2		Skin			- 1	X / /a.
Chest X-Ray BIO CHEMICAL (LIVER FUNCTION TEST) Marijuana Positive Negative Negativ					-				$\alpha \sqcup i$	2/12
Chest X-Ray BIO CHEMICAL (LIVER FUNCTION TEST) Marijuana Positive Negative Negativ	SUIL TO OF ANY	OILL ADV	EV 64 Balla TION	10					771	20
BLOOD R/E BLOOD R/E BLOOD R/E BLOOD R/E BLOOD R/E SGPT DRUG AND ALCOHOL TEST HBsAg Reactive Norphine Positive Posit		SILLARY	EXAMINATION		MOAL	A B IED CLOSO		11-10	111	
BLOOD RE SGPT URINE RE DOUBLE SGPT URINE RE DOUBLE REACTOR No pread Reactive Reactiv		-	1000		WICAL.				□ Pas	itive Negative
DC(differential count) DRUG AND ALCOHOL TEST		OOD BY	11/10	and the second s	-	0.5	0		Pos	itive Negative
DRUG AND ALCOHOL TEST	The second secon		ma	and the second of the second of		27	Z	URINE R/E		2000
ESR (WESTERGREN) Morphine Positive Pos			11/2					2		
BLOOD GLUCOSE LEVEL Phencyclidine Positive Megative VDRL Reactive Phencyclidine Positive Positive Positive Phencyclidine Positive Positive Phencyclidine Positive Positive Psychological Exam PhBA1C Cocaine Positive Positive Positive Psychological Exam Positive Positive Positive Positive Psychological Exam Positive Positive Positive Positive Positive Psychological Exam Positive Positive Positive Positive Psychological Exam Positive Positive Positive Positive Positive Psychological Exam Positive			14.7		UG A					
BLOOD GLUCOSE LEVEL Phencyclidine Positive Dispative Blood Type RANDOM Barbiturates Positive Pegative Psychological Exam HBATC Positive Positive Psychological Exam HBATC Positive Positive Psychological Exam Negative Othersixus utrascunds MOHAMMAD TARIQUL ISLAM 31 JAN 2024 Name of Seafarer Date Positive Positive Psychological Exam Name of Seafarer Name of Seafarer Date Positive Positive Psychological Exam Name of Seafarer Name of Seafarer Date Positive Positive Psychological Exam Not Mohammad Tarique Islam Name of Seafarer Name of Seafarer Date Positive Psychological Exam Name of Seafarer Name of Seafarer Name of Seafarer Date Positive Psychological Exam Not Mohammad Tarique Islam Not fit for lookout duties Without restrictions With restrictions Positive Psychological Exam Not fit for lookout duties Date Without restrictions With restrictions Positive Psychological Exam Not page the dealer Name of Seafarer Psychological Exam Not fit for lookout duties Not fit for lookout duties With restrictions Positive Psychological Exam Not page the dealer Psychological Exam Not fit for lookout duties Not fit for		GREN)	2500		10			A Description of the last of t	t □ Rea	ctiv Nonreact
RANDOM Barbiturates Positive Positive Psychological Exam Positive Positive Psychological Exam Positive Positive Psychological Exam Positive Positive Psychological Exam Positive Positive Positive Psychological Exam Positive Positive Positive Positive Psychological Exam Psychologi	And the second s	CLUCOCE						A STATE OF THE PARTY OF THE PAR	□ Rea	ctiv Nonreact
HBA1C Cocaine Positive Negative Othersixus utrasound; MOHAMMAD TARIQUL ISLAM Name of Seafarer Name of Seafarer Name of Seafarer Not fit for lookout duties Deck service Engine service Without restrictions With restrictions The Seafarer reference on the seafarer unfit for such service or the seafarer free from any medical conditions likely to be aggravated by service at sea or to render the seafarer unfit for such service or the seafarer free from any medical conditions likely to be aggravated by service at sea or to render the seafarer unfit for such service or the seafarer free from any medical conditions likely to be aggravated by service at sea or to render the seafarer unfit for such service or the seafarer unfit for such service or the seafarer free from any medical conditions likely to be aggravated by service at sea or to render the seafarer unfit for such service or the seafarer unfit for su				1Pheneyclidir	10	Positiva	Negative	Blood Type	1	3442
reby Ldeclare that I am in knowledge of the contents of the Physical examinations: MOHAMMAD TARIQUL ISLAM 31 JAN 2024 Name of Seafarer Name of Seafarer Date	the same of the sa	T		The second secon	and the same of th					The second second
MOHAMMAD TARIQUE ISLAM Name of Seafarer Name of Seafarer Name of Seafarer Name of Seafarer Date Continuous Continuous	RANDOM	LUCUSE	5.7	Barbiturates	and the same of th	☐ Positive [7]	Negative	Psychological E		1000
MOHAMMAD TARIQUE ISLAM Name of Seafarer Name of Seafarer Name of Seafarer Name of Seafarer Date Continuous Continuous	RANDOM	1	5.7	Barbiturates	and the same of th	☐ Positive [7]	Negative	Psychological E		1770
Name of Seafarer Date Name of Seafarer Name of Seafarer Name of Seafarer Name of Seafarer Date Not fitness for service at sea: the basis of the examinee's personal declaration, my clinical examination and the diagnostic test results recorded above, I declare the minee medically: Not fit for lookout duties Not fit for lookout duties Not fit for lookout duties Without restrictions With restrictions With restrictions The Seafarer free from any medical conditions likely to be aggravated by service at sea or to render the seafarer unfit for such service or the seafarer free from any medical conditions likely to be aggravated by service at sea or to render the seafarer unfit for such service or the seafarer free from any medical conditions likely to be aggravated by service at sea or to render the seafarer unfit for such service or the seafarer free from any medical conditions likely to be aggravated by service at sea or to render the seafarer unfit for such service or the seafarer unfit for such service or the seafarer free from any medical conditions likely to be aggravated by service at sea or to render the seafarer unfit for such service or the seafarer unfit for such service or the seafarer free from any medical conditions likely to be aggravated by service at sea or to render the seafarer unfit for such service or the seafarer unfit for such service or the seafarer free from any medical conditions likely to be aggravated by service at sea or to render the seafarer unfit for such services from any medical conditions likely to be aggravated by service at sea or to render the seafarer unfit for such services from any medical conditions from any medical conditions likely to be aggravated by service at sea or to render the seafarer unfit for such services from any medical conditions from any medical con	RANDOM HBA1C		5:3%	Barbiturates Cocaine	7	Positive Positive	Negative Negative	Psychological E		MAN ANDE
Name of Seafarer Date Note:	RANDOM HBA1C eby <u>Lde</u> clare tha	at I am in k	S.3%.	Barbiturates Cocaine	7	Positive Positive	Negative Negative	Psychological E		MA
Deck service Deck service Engine service Without restrictions Without restrictions Without restrictions With restrictions Without restrictions Not grave at sea or to render the seafarer unfit for such service or tanger the health of other persons on board? Yes No	RANDOM HBA1C eby <u>Lde</u> clare tha	at I am in k	S.3%.	Barbiturates Cocaine	f the P	Positive Pos	Negative Negative tions:	Psychological E		1 IAN 2021
the basis of the examinee's personal declaration, my clinical examination and the diagnostic test results recorded above, I declare the minee medically: Fit for lookout duties	RANDOM HBA1C eby Liteclare tha	t I am in i	S.3%.	Barbiturates Cocaine	f the P	Positive Pos	Negative Negative tions:	Psychological E		
Fit for lookout duties Deck service Engine service Catering service Other services	RANDOM HBA1C eby Liteclare tha	t I am in i	S.3%.	Barbiturates Cocaine	f the P	Positive Pos	Negative Negative tions:	Psychological E		
Fit for lookout duties Deck service Engine service Catering service Other services	RANDOM HBA1C eby Lifectare that HJaw nature of Seafare	t I am in I	S. 3×.	Barbiturates Cocaine he contents o	f the P	Positive Pos	Negative Negative tions:	Psychological E		
Deck service Engine service Catering service Other services	RANDOM HBA1C eby Lifectare that Harmonian acture of Seafare essment of fith	gt I am in I	knowledge of the	Barbiturates Cocaine he contents o	f the P	Positive Positive Positive Positive Positive Positive Positive Physical examina PHAMMAD TAR Name of Second Phammad Pha	Negative Negative tions: IQUL ISLAM	Psychological E Others(KUB Ultras	sound)	Date
Deck service Engine service Catering service Other services Without restrictions With restrictions With restrictions With restrictions The Seafarer free from any medical conditions likely to be aggravated by service at sea or to render the seafarer unfit for such service or the seafarer than the health of other persons on board? Yes No Oribe restrictions (e.g., specific position, type of ship, trade area): On taken by medical examiner (e.g., referral):	RANDOM HBA1C eby Lifectare that Harmoniature of Seafare essment of fitn the basis of the o	et I am in I	knowledge of the	Barbiturates Cocaine he contents o	f the P	Positive Positive Positive Positive Positive Positive Positive Physical examina PHAMMAD TAR Name of Second Phammad Pha	Negative Negative tions: IQUL ISLAM	Psychological E Others(KUB Ultras	sound)	Date
Without restrictions Without restrictions With restrictions With restrictions With restrictions With restrictions With restrictions The Seafarer free from any medical conditions likely to be aggravated by service at sea or to render the seafarer unfit for such service or the seafarer unfit for such seafarer	RANDOM HBA1C eby Lifectare that Harmoniature of Seafare essment of fitn the basis of the o	et I am in I	knowledge of the	Barbiturates Cocaine he contents o	f the P	Positive Positive Positive Positive Positive Positive Positive Physical examina PHAMMAD TAR Name of Second Phammad Pha	Negative Negative tions: IQUL ISLAM afarer d the diagnosi	Psychological E Others(KUB Ultras ic test results re	ecorded above	Date
Without restrictions With restrictions With restrictions With restrictions With restrictions With restrictions The Seafarer free from any medical conditions likely to be aggravated by service at sea or to render the seafarer unfit for such service or the seafarer unfit for such seafar	RANDOM HBA1C eby Lifectare that Harmoniature of Seafare essment of fitn the basis of the o	et I am in I	knowledge of the	Barbiturates Cocaine he contents o	f the P	Positive Positive Positive Positive Positive Positive Positive Physical examina PHAMMAD TAR Name of Second Phammad Pha	Negative Negative tions: IQUL ISLAM afarer d the diagnosi	Psychological E Others(KUB Ultras ic test results re	ecorded above	Date
Without restrictions With restrictions With restrictions With restrictions With restrictions With restrictions The Seafarer free from any medical conditions likely to be aggravated by service at sea or to render the seafarer unfit for such service or the seafarer unfit for such seafar	RANDOM HBA1C eby Lifectare that Harmoniature of Seafare essment of fitn the basis of the o	et I am in I	knowledge of the	Barbiturates Cocaine he contents o claration, my offer lookout du k service	f the P	Positive Pos	Negative Negative tions: IQUL ISLAM afarer d the diagnost	Psychological E Others(KUB Ultras ic test results re Not fit for Id	ecorded above	Date
ne Seafarer free from any medical conditions likely to be aggravated by service at sea or to render the seafarer unfit for such service or to anger the health of other persons on board? Yes No Cribe restrictions (e.g., specific position, type of ship, trade area): on taken by medical examiner (e.g., referral):	RANDOM HBA1C eby L declare that the lature of Seafare essment of fitness of the continue medically:	et I am in I	knowledge of the	Barbiturates Cocaine The contents of claration, my of for lookout duck service	f the P	Positive Pos	Negative Negative tions: IQUL ISLAM afarer d the diagnost	Psychological E Others(KUB Ultras ic test results re Not fit for Ic Catering serv	ecorded above	Date e, I declare the Other services
ne Seafarer free from any medical conditions likely to be aggravated by service at sea or to render the seafarer unfit for such service or to anger the health of other persons on board? Yes No Cribe restrictions (e.g., specific position, type of ship, trade area): on taken by medical examiner (e.g., referral):	RANDOM HBA1C eby L declare that the lature of Seafare essment of fitness of the continue medically:	et I am in I	knowledge of the	Barbiturates Cocaine The contents of claration, my of for lookout duck service	f the P	Positive Pos	Negative Negative tions: IQUL ISLAM afarer d the diagnost	Psychological E Others(KUB Ultras ic test results re Not fit for Ic Catering serv	ecorded above	Date Other services
cribe restrictions (e.g., specific position, type of ship, trade area): on taken by medical examiner (e.g., referral):	RANDOM HBA1C eby L declare that the lature of Seafare essment of fitness of the continue medically:	ess for sexaminee	ervice at sea:	Barbiturates Cocaine The contents of claration, my of for lookout duck service	of the P	Positive Pos	Negative Negative tions: IQUL ISLAM afarer d the diagnost	Psychological E Others(KUB Ultras ic test results re Not fit for Ic Catering serv	ecorded above	Date Other services
cribe restrictions (e.g., specific position, type of ship, trade area): on taken by medical examiner (e.g., referral):	RANDOM HBA1C eby L declare that the lature of Seafare essment of fitness of the continue medically:	ess for sexaminee	ervice at sea:	Barbiturates Cocaine The contents of claration, my of for lookout duck service	of the P	Positive Pos	Negative Negative tions: IQUL ISLAM afarer d the diagnost	Psychological E Others(KUB Ultras ic test results re Not fit for Ic Catering serv	ecorded above	Date Other services
roribe restrictions (e.g., specific position, type of ship, trade area): on taken by medical examiner (e.g., referral):	RANDOM HBA1C eby L declare that the declare of Seafare essment of fitnes the basis of the coninee medically:	ess for sexaminee	ervice at sea: 's personal dec	Barbiturates Cocaine The contents of claration, my of for lookout duck service	of the P	Positive Pos	Negative Negative Negative Iduations: Iduations Iduation	Psychological E Others(KUB Ultras	ecorded above	Date Date Other services
cribe restrictions (e.g., specific position, type of ship, trade area): on taken by medical examiner (e.g., referral);	RANDOM HBA1C eby Ldeclare that the lature of Seafare essment of fitne the basis of the coninee medically: the Seafarer free the seafarer free the seafarer free the lature of Seafarer free the latu	ess for sexaminee	ervice at sea: 's personal dec	Barbiturates Cocaine The contents of claration, my of contents of contents of claration and claration are contents of claration.	of the P	Positive Pos	Negative Negative Negative Iduations: Iduations Iduation	Psychological E Others(KUB Ultras	ecorded above	Date Date Other services
or taken by medical examiner (e.g., referral):	RANDOM HBA1C eby Ldeclare that the lature of Seafare essment of fitne the basis of the coninee medically: the Seafarer free the seafarer free the seafarer free the lature of Seafarer free the latu	ess for sexaminee	ervice at sea: 's personal dec	Barbiturates Cocaine The contents of claration, my of contents of contents of claration and claration are contents of claration.	of the P	Positive Pos	Negative Negative Negative Iduations: Iduations Iduation	Psychological E Others(KUB Ultras	ecorded above	Date Date Other services
on taken by medical examiner (e.g., referral):	RANDOM HBA1C eby Ldeclare that the lature of Seafare essment of fitne the basis of the coninee medically: the Seafarer free the seafarer free the seafarer free the lature of Seafarer free the latu	ess for sexaminee	ervice at sea: 's personal dec	Barbiturates Cocaine The contents of claration, my of contents of contents of claration and claration are contents of claration.	of the P	Positive Pos	Negative Negative Negative Iduations: Iduations Iduation	Psychological E Others(KUB Ultras	ecorded above	Date Date Other services
on taken by medical examiner (e.g., referral):	RANDOM HBA1C eby Ldeclare that the lature of Seafare essment of fitne the basis of the coninee medically: the Seafarer free the seafarer free the seafarer free the lature of Seafarer free the latu	ess for sexaminee	ervice at sea: 's personal dec	Barbiturates Cocaine The contents of claration, my of contents of contents of claration and claration are contents of claration.	of the P	Positive Pos	Negative Negative Negative Iduations: Iduations Iduation	Psychological E Others(KUB Ultras	ecorded above	Date Date Other services
	RANDOM HBA1C eby I declare that the passis of the common medically: the Seafarer free sanger the health	without r	ervice at sea: 's personal dec	Barbiturates Cocaine The contents of claration, my of claration of cla	of the P	Positive Pos	Negative Negative Negative Iduations: Iduations Iduation	Psychological E Others(KUB Ultras	ecorded above	Date Date Other services
	RANDOM HBA1C eby I declare that the passis of the common medically: the Seafarer free sanger the health	without r	ervice at sea: 's personal dec	Barbiturates Cocaine The contents of claration, my of claration of cla	of the P	Positive Pos	Negative Negative Negative Iduations: Iduations Iduation	Psychological E Others(KUB Ultras	ecorded above	Date Date Other services
Fitness Date: 3 1 JAN 2024 Valid Umit: 3 0 JAN 2026	RANDOM HBA1C eby I declare that the passis of the common medically: the Seafarer free that the passis of the common medically: the Seafarer free that the passis of the common medically: the Seafarer free that the passis of the common medically: the Seafarer free that the passis of the passis of the common medically:	Without r	ervice at sea: 's personal decircular conditions medical conditions medical conditions on boares	Barbiturates Cocaine he contents of claration, my of claration, my of claration in the contents of claration in the claration in	of the P	Positive Pos	Negative Negative Negative Iduations: Iduations Iduation	Psychological E Others(KUB Ultras	ecorded above	Date Date Other services
Valid Unit. JU JAN 2026	RANDOM HBA1C eby I declare that the passis of the common medically: the Seafarer free that the passis of the common medically: the Seafarer free that the passis of the common medically: the Seafarer free that the passis of the common medically: the Seafarer free that the passis of the passis of the common medically:	Without r	ervice at sea: 's personal decircular conditions medical conditions medical conditions on boares	Barbiturates Cocaine he contents of claration, my of claration, my of claration in the contents of claration in the claration in	of the P	Positive Pos	Negative Negative Negative Iduations: Iduations Iduation	Psychological E Others(KUB Ultras	ecorded above	Date Date Other services
Allin	RANDOM HBA1C eby I declare that the properties of Seafare from the basis of the common medically: e Seafarer free the anger the health cribe restrictions on taken by medically medically.	Without r	ervice at sea: 's personal decirestrictions medical conditionersons on boarecific position, iner (e.g., reference of the condition of the conditionerson on the conditionerson o	Barbiturates Cocaine The contents of claration, my of claration, my of claration of	of the P	Positive Pos	Negative Negative Negative Iduations: Iduations Iduation	Psychological E Others(KUB Ultras	ecorded above pokout duties lice	Date Other services
/1111	RANDOM HBA1C eby I declare that the properties of Seafare from the basis of the common medically: e Seafarer free the anger the health cribe restrictions on taken by medically medically.	Without r	ervice at sea: 's personal decirestrictions medical conditionersons on boarecific position, iner (e.g., reference of the condition of the conditionerson on the conditionerson o	Barbiturates Cocaine The contents of claration, my of claration, my of claration of	of the P	Positive Pos	Negative Negative Negative Iduations: Iduations Iduation	Psychological E Others(KUB Ultras	ecorded above pokout duties lice	Date Other services

MBBS (DU), DFM, CCD (Birdem), PGT (Ophth)
In Accordance with Medical Examination (Sea phroc Conserving MMS-BigD En and STCW 1978/1996 as Amended, MLC 2006
DG Shipping Bangladesh Approved
General Physician
Radical Hospitals Limited.

Revision Date: 24th July 2022

MEDICAL C	ERTIFICATE	FOR	PERSONNEL SERVIC	E ON BOAR	D
					11.
SURNAME: ISLAM		GIVI	EN NAME (S): MOHAMMA	D TARIQUL	
DATE OF BIRTH:		PLACE	OF BIRTH		SEX
DAY 9 MONTH 10 YEA	AR 1980	CITY	SIRAJGONJ COUNTRY	BANGLADESH	A VICTOR OF THE PROPERTY OF TH
POSITION ON BOARD:		MAILIN	IG ADDRESS OF APPLICA		
MASTER DECK OFFICER ENGINEERING OFFICER RADIO OPERATOR RATING		DIST. I	AHFUJA KHATUN, S.O, HO DHAKA LADESH.	OUSE NO. D-1/3	3, BLRI, SAVAR,
DECLARATION OF THE AUTHORIZED PH	YSICIAN				
VISION			COLOR TEST TYPE		HEARING
WITHOUT GLASSE	S WITH GL	ASSES	Воок		
RIGHT EYE	66	6	YELLOW PRED TO	RIGHT EAR	MASS -
LEFT EYE	66-	6	GREEN BLUE	LEFT EAR	affe
Confirmation that identification documents we	ere checked at th	e point of	examination: YES NO	/	.0.2
Hearing meets the standards in STCW Code	Committee of the Commit		NO NOT APLICA	BLE	
	10 []				
Visual acuity meets standards in STCW Code		VEC I	NO 🗆		
(the visual test it is required every six years) Date of the last colour vision test: (Day/Month Are glasses or contact lenses necessary to m Able for watchkeeping? YES NO Separate NO NO Separate NO NO Separate NO	escription medical escription escription medical escription escription medical escription esc	vision sta tions? YE travated b Physical TARIQU of Applica D TO BE ING) (W)	S NO System No render the sea or to render the sea	31-Jan- Date AS A (MASTER OLLOWING) RI	2024 e
ADDRESS: REDICAL HOSPITALS LIMITED, 3 NAME OF PHYSICIAN'S CERTIFICATING A	The state of the s	STREET, STREET		KA-1230, BANGLA	DESH.
			G BANGLADESH		- A
DATE OF ISSUE PHYSICIAN'S CERTIFICA	306-05-2014				
SIGNATURE OF PHYSICIAN	,	STAMP	OF PHYSICIAN:	acam g	3 1 JAN 2024
EXPIRY DATE OF CERTIFICATE:		3 0 J	AN 2026		
DR. MIR. MD. R MBBS (DU), DFM. CCD (Birdem) BMDC A-55144, MMC- DG Shipp.ng Bangladesh General Physicia	AIHAN PGT (Ophth) BGD-016 Approved		rompliance with the requirement and the Maritime Labour Co		
Radical Hospitals Li	in mited.				



HAQUE & SONS LTD.



Rummana Haque Tower, 1267/A, Goshaildanga. Agrabad C/A, Chattogram, Bangladesh. Tel: +88 02333316214-6

Name	MOHAMMAD TARIQUL ISLAM	Date	31-Jan-2024
Age	43	Sex	MALE
Passport No	EB0744751	CDC No	CO4667
Sample	BLOOD	Rank	1ST ASSISTANT ENGINEER

BIOCHEMISTRY REPORT COMPARE

Vessel Name:	GINGA OCELOT	GINGA BOBCAT	
	After Sign-Off	Before Sign-On	Reference Range
Date of Report	10-09-2023	32.02.2024	-
Serum Bilirubin	0.63	0.59	0.2 - 1.1 mg/dl
Serum S.G.O.T/A.S.T	28	22	Up to 37 U/L
Serum S.G.P.T.	26	27	Up to 42 U/L

DOCTOR'S REMARKS:

No Restrictions



Doctor Seal & Signature

DR. MIR. MD. RAIHAN MBBS (DU), DFM, CCD (Birdem), PGT (Ophth) BMDC A-55144, MMC-BGD-016 BMDC A-55144, MMC-BGD-016 DG Shipping Bangladesh Approved General Physician Radical Hospitals Limitedvision Date: 24th July 2022





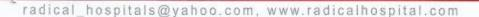

Id No : 0615 Date : 31-Jan-2024 D.Date : 31-Jan-2024

Patient's Name: MOHAMMAD TARIQUL ISLAM Age: 43Y 3M 22D Gender: Male

Specimen : Blood

Doctor Name : Dr. Mir Md. Raihan MBBS,(DU),CCD(BIRDEM),PGT(Eye),DFM- C/O/ 4667

Haematology Report

(Relevant estimations were carried out by Mythic-One Auto Haematology Analyzer & checked manually)

Parameter Name	Results	Reference Range	
Hemoglobin (Hb)	14.7 gm/dl 08 mm/1st hr	M:13-18 gm/dl. F:11.5-16.5 gm/dl. Child:10-13 gm/dl. Infant: (One year):8-10 gm/dl. Male:0-10, F:0-20 mm/1st hr.	
ESR(Westergreen)		Adult: 4000 - 11000/cumm.	5 = \$
Total WBC Count(TC)	7,500 /cumm	Children: 5,000-15,000/cumm Infant(One Year): 6,000-18,000/cumm	
Differential WBC Count (DC)			
Neutrophils	66 %	Child: 25-66 %, Adult: 40-75 %	
Lymphocytes	29 %	Child: 52-62 %, Adult: 20-50 %	
Monocytes	03 %	Child: 03-07 %, Adult: 02-10 %	
Eosinophils	02 %	Child: 01-03 %, Adult: 01-06 %	
Basophils	00 %	Adult: 00-01 %	
Total Cir. Eosinophils	150 /cumm	50-450/cumm	
Total RBC Count	5.01 m/ul	M: 4.5-6.5, F:3.8-5.8 m/ul	
HCT/PCV	42 %	M: 40-54%, F:37-47%	
MCV	77 fL	76 - 94 fL	
MCH	33 pg	27 - 32 pg	
MCHC	33.4 g/dL	29 - 34 g/dL	
RDW	12.0 %	11 - 16 %	
PDW	36 fL	35 - 56 fl	
Total Platelete Count (PC)	2,97,000 /cumm	150,000-450,000/cumm	
MPV	8.9 fL	7.0 - 11.0 fL	
PCT	0.10 %	0.1 - 0.%	
Bledding Time(BT)	%	10 - 18 %	
Cloting Time(CT)	%	0.1- 0.2 %	

Checked By Medical Technologist

Dr. Sumaiya Khatun

MBBS, MD(Gold Medalist) (BSMMU)

Associate Professor Dept. Of Microbiology

East West Medical College & Hospital.



Bill No	DIA24010615	Receive	Received Date		2024
Patient's Name	MOHAMMAD TARIQUL ISL	AM			ALTONO TO
Patient's Age	43Y 3M 22D	43Y 3M 22D		Sex	Male
Ref. by	Dr. Mir Md. Raihan MBBS,(DU),C	CD(BIRDEM),PGT(Eye),DF	И С	DC NO	C/O/4667
Sample	BLOOD				+

BIOCHEMISTRY REPORT

Test Name	Result	Reference Range
Random Blood Sugar (RBS)	5.7 mmol/l	4.2 – 6.4 mmol/l
Serum Bilirubin (Total)	0.59 mg/dl	0.2 - 1.1 mg/dl
Serum AST (SGOT)	22.0 U/L	Up to 37 U/L
Serum ALT (SGPT)	27.0 U/L	Up to 40 U/L
HbA1C	5.3 %	4.2 - 6.7 %

REMARKS (IF ANY)

IN VIEW OF THE LIVER FUNCTION TEST RESULT, HIS BLOOD IS FREE FROM TOXIC EFFECT OF CHEMICAL.

Checked By

Medical Technologist. Radical Hospital Ltd. Dr. Sumaiya Khatun MBBS, MD (Microbiology) Associate Professor Dept. of Microbiology East West Medical College and Hospital.



Bill No	DIA24010615	Received	Received Date		2024
Patient's Name	MOHAMMAD TARIQUL ISLA	AM			
Patient's Age	43Y 3M 22D	P	Patient's Sex		Male
Ref. by	Dr. Mir Md. Raihan MBBS,(DU),CC	:D(BIRDEM),PGT(Eye),DFM	C	DC NO	C/O/4667
Sample	BLOOD	9			

SEROLOGICAL REPORT

Test Name

Result

HBsAg (Method : (ICT)	Negative
HIV 1 & 2 (Method : (ICT)	Negative
VDRL	Non-reactive

D GROUPING RESULT	
ABO Blood Group	*B" (+ve)
Rh(D)Factor	Positive

Checked By

Medical Technologist. Radical Hospital Ltd. Dr. Sumaiya Khatun MBBS, MD (Microbiology) Associate Professor Dept. of Microbiology East West Medical College and Hospital.



Bill No	DIA24010615	Received Date		31/01/2	2024
Patient's Name	MOHAMMAD TARIQUL ISLAM	***************************************			
Patient's Age	43Y 3M 22D	2D P		s Sex	Male
Ref. by	Dr. Mir Md. Raihan MBBS,(DU),CCD(BIRDE	M),PGT(Eye),DFN	/ C	DC NO	C/O/4667
Sample	URINE				

URINE ROUTINE EXAMINATION

PHYSICAL EXAMINATIONMICROSCOPIC EXAMINATION

Quantity	Sufficient	CELLS / HPF	
Colo	Straw	RBC	Nil
Appearance	Clear	Pus Cells	0-2/HPF
Sediment	Nil	Epithelial	1-2/HPF

CHEMICAL EXAMINATION CASTS / LPF

Reaction	Acidic	RBC	Nil
Albumin	Nil	WBC	Nil
Sugar	Nil	Epithelial	Nil
Ex.Phosphate	Nil	Granular	Nil
		Hyaline	Nil

ON REQUESTCRYSTALS & OTHERS

Bile Salt	Not Done	Urates	Nil	
Bile Pigment	Not Done	Uric Acid	Nil	
Ketones	Not Done	Calcium oxalate	Nil	
Urobilinogen	Not Done	Amor. Phos	Nil	
B.J. Protein	Not Done	Hippurate crystal	Nil	

Checked By

Medical Technologist. Radical Hospital Ltd. Dr. Sumaiya Khatun MBBS, MD (Microbiology) Associate Professor

Dept. of Microbiology East West Medical College and Hospital.

Bill No	DIA24010615	Receive	d Date	31/01/2	2024
Patient's Name	MOHAMMAD TARIQUL ISLAN	Λ			
Patient's Age	43Y 3M 22D		Patient's	s Sex	Male
Ref. by	Dr. Mir Md. Raihan MBBS,(DU),CCD(BIRDEM),PGT(Eye),DFM	И С	DC NO	C/O/4667
Sample	URINE				

DRUG ABUSE TEST

METHOD: Immunochromato graphic Assay (Rapid one Step Test)

Test Name	Result
Drug Level of Urine	
Cocaine	Negative
Morphine	Negative
Marijuana	Negative
Barbiturates	Negative
Amphetamines	Negative
Phencyclidine	Negative
Alcohol	Negative
Benzodiazepines	Negative
Methadone	Negative
Propoxyphene	Negative

Checked By

Medical Technologist. Radical Hospital Ltd.

Dr. Sumaiya Khatun MBBS, MD (Microbiology) Associate Professor Dept. of Microbiology East West Medical College and Hospital.



REF: MT. GINGA BOBCAT

DATE: 31/01/2024

M/S. HAQUE & SONS LTD. RUMMANA HAQUE TOWER 1267/A, GOSHAIL DANGA AGRABAD C/A, CHITTAGONG.

EYE EXAMINATION REPORT

NAME: MOHAMMAD TARIQUL ISLAM RANK: 1A/ENG CDC NO: C/O/4667

VISUAL ACUITY:

RIGHT

LEFT

UNAIDED

AIDED

COLOUR VISION:

NORMAL / BLIND

OPINION

UNFIT / FIT FOR EMPLOYMENT ON BOARD

Dr. Mir Md. Raihan MBBS, PGT (Ophthalmology) Assistant Registrar (EX) East west Medical College & Hospital



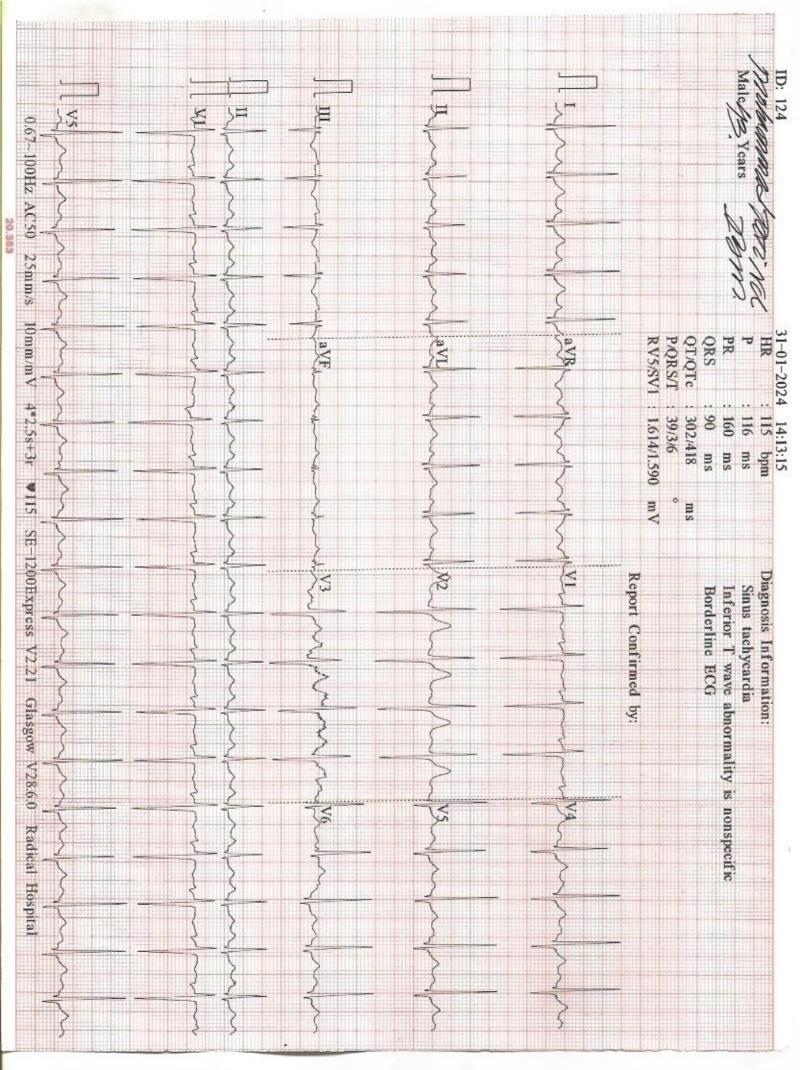

RADICAL HOSPITAL

radical hospitals@yahoo.com, www.radicalhospital.com

DEPARTMENT OF RADIOLOGY & IMAGING

ID. No. : 24010615 Receive:31/01/2024 Print 31/01/2024

Patient's Name : MOHAMMAD TARIQUL ISLAM

Age : 43 YRS Sex : M

Refd. by : Dr. Mir Md. Raihan MBBS,(DU),CCD(BIRDEM),PGT(Eye),DFM

X-RAY OF CHEST (DIGITAL)

Diaphragm : Both hemidiaphragm are normal in position.

C-P angles are clear.

Heart : Normal in T.D.

Lung : Lung fields are clear.

Bony thorax : Reveals no abnormality.

Comments : Normal chest skiagram.

Prof. Dr. Md. Mojibor Rahman

MBBS. DMRD (Radiology & Imaging)
Head of the Department (Radiology & Imaging)
Sylhet Women's Medical College Hospital







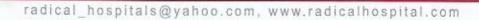

Patient ID	24010615	Voucher No	-1
Test Name	USG OF KUB	Delivery Date	31/01/2024
Patient Name	MOHAMMAD TARIQUL ISLAM		
Age	43Yrs	Sex	Male
Refd. By	Dr. Mir Md. Raihan MBBS,(DU),CCD(BIRDEM),PGT(Eye),DFM		

THANK YOU FOR THE COURTESY OF THIS REFERRAL

RT KIDNEY: - Is normal in size regular in shape and position. Bipolar length – 10.5cm. The cortical echogenicity are normal with clear cortico–medullar differentiation. The cortical thicknesses are normal. The renal sinus shows normal echogenicity and thickness.
P-C systems are not dilated.

LT KIDNEY: - Is normal in size regular in shape and position. Bipolar length – 11.0 cm. The cortical echogenicity are normal with clear cortico-medullar differentiation. The cortical thicknesses are normal. The renal sinus shows normal echogenicity and thickness.

P-C systems are not dilated. Multiple tiny echogenic structure with weak posterior acoustic shadowing are noted in both lower and middle calyx of left kidney measuring about (8.6X5.6)mm, (6.0X4.8)mm

URETER: There is no dilatation in both ureter.

URINARY BLADDER: Is well filled. Wall thickness is regular and within normal limit.

No intravesicle lesion is seen

PROSTATE: Normal in size, volume is- 17cc regular in shape. Echogenicity is homogenous.
No area of calcification is seen.

COMMENT: Suggestive of Left renal tiny calculus. Adv: X-Ray KUB region.

Dr. Asma Ahmed

MBBS,CMU,DMU PGT(Gynae &Obs)

Advanced Training on TVS

Consultant Sonologist

JAH 20	DR. MHR. MD. RAIHAN MBBS (DU), DFM, CCD (Birdem), PGT (Ophth)	9 35, Shah Makhdun S
16 Po	BMDC A-55144, MMC-BGD-016 DG Shipp.ng Bangladesh Approved General Physician Radical Hospitals Limited.	BANGLADEST
)	and the second second	200

The Validity of this certificate shall extend for a period of two years beginning six days after the first injection or the vaccine or in event of a revaccination within such period of two years on the date of that revaccination.

The approved stamp mentioned above must be in a form prescribed by the health administration of the territory in which the vaccination is performed.

Any amendment of this certificate, or erasure, or failure to complete any part of it, may render it invalid.

OTHER VACCINATIONS AUTERS VACCINATION

Date	Nature of vaccine	1 6 1	Physician's Signature
			A CONTRACTOR OF THE
17			
		新夏	
		7 3 3	1.11
# 2			ELL VE DE SAL
		413	
3 1			THE REAL PROPERTY.
1			三月四 五五五十五
			10000000000000000000000000000000000000
# U 3		- 2-	三十二 美事等的