



HAQUE & SONS LTD.

Rummana Haque Tower, 126/7/A, Goshaildanga, Agrabad C/A, Chattogram, Bangladesh.
Tel : +880 31 716214-6, Fax : +880 31 710530

Accredited By: BMDC
Accreditation No: A 55144

PATIENT CONTROL NUMBER:
H1042

MEDICAL EXAMINATION CERTIFICATE

SURNAME HOSSAIN	FIRST NAME MD.	MIDDLE NAME IMRAN
PLACE AND DATE OF BIRTH COMILLA 1-Jan-1996	PASSPORT NUMBER A05977526	SEAMAN'S BOOK NUMBER CO8511
NATIONALITY BANGLADESHI	SEX ☒ Male ☐ Female	VISSIT TYPE CHEM. TANKER
PERMANENT HOME ADDRESS VIII. GOTORA, PO. BAISHGAON, PS. MANOHARGANJ, DIST. COMILLA, BANGLADESH.		TRADING AREA WORLD WIDE
CONTACT NUMBER 017183-61177 (FATHER)/0		RANK 2ND OFFICER

Have you ever had any of the following conditions?

Condition	YES	NO	Condition	YES	NO
1 Eye/vision problem	☐	☒	18 Sleep problems	☐	☒
2 High blood pressure	☐	☒	19 Do you smoke?	☐	☒
3 Heart/vascular disease	☐	☒	20 Operation/surgery	☐	☒
4 Heart surgery	☐	☒	21 Epilepsy/seizures	☐	☒
5 Varicose veins	☐	☒	22 Dizziness/fainting	☐	☒
6 Asthma/bronchitis	☐	☒	23 Loss of consciousness	☐	☒
7 Blood disorder	☐	☒	24 Psychiatric problems	☐	☒
8 Diabetes	☐	☒	25 Depression	☐	☒
9 Thyroid problem	☐	☒	26 Attempted suicide	☐	☒
10 Digestive disorder	☐	☒	27 Loss of memory	☐	☒
11 Kidney problem	☐	☒	28 Balance problem	☐	☒
12 Skin problem	☐	☒	29 Severe headaches	☐	☒
13 Allergies	☐	☒	30 Ear/nose/throat problems	☐	☒
14 Infectious/contagious diseases	☐	☒	31 Restricted mobility	☐	☒
15 Hernia	☐	☒	32 Back problems	☐	☒
16 Genital disorders	☐	☒	33 Amputation	☐	☒
17 Pregnancy	☐	☒	34 Fractures/dislocations	☐	☒

If any of the above questions were answered "yes", please give details.

Additional questions

	YES	NO
35 Have you ever been signed off as sick or repatriated from a ship?	☐	☒
36 Have you ever been hospitalised?	☐	☒
37 Have you ever been declared unfit for sea duty?	☐	☒
38 Has your medical certificate ever been restricted or revoked?	☐	☒
39 Are you aware that you have any medical problems, diseases or illnesses?	☐	☒
40 Do you feel healthy and fit to perform the duties of your designated position/occupation?	☒	☐
41 Are you allergic to any medications?	☐	☒

Comments:

FIT FOR DUTY ON BOARD SHIP

42 Are you taking any non-prescription or prescription medications?	☐	☒
---	--------------------------	-------------------------------------

If yes, please list the medications taken and the purpose(s) and dosage(s)

I hereby authorize the release of all my previous medical records from any health professionals, health institutions and public authorities to Dr. Mir Md. Raihan (approved medical practitioner) I also certify that my history contained above is true and any false statement will disqualify me from my employment, benefits and claims.

Signature of Seafarer

MEDICAL EXAMINATION

Weight	72 kg	Height (cm)	167	BMI	25.8	Blood Pressure: Systolic	100 mmHg	Diastolic	70 mmHg	PULSE	78 bpm
Ear	Hearing by Audiometry										
Right	☐ Adequate	☐ Inadequate	Audiometry				Hearing by Whisper Test				
Left	☐ Adequate	☐ Inadequate	500	1000	2000	3000	☒ Adequate	☐ Inadequate	☒ Adequate	☐ Inadequate	
Hearing meets the standards as laid down in STCW Code Section A-1/9? YES ☒ NO ☐											

	Visual acuity				Visual fields	
	Unaided		Aided		Normal	Defective
	Right eye	Left eye	Right eye	Left eye		
Distant	6/6	6/6			/	
Near					/	

Visual acuity meets the standard laid down in STCW Code Section A 1/9
 Colour vision as per STCW CODE: Section A 1/9: ☒ Normal ☐ Doubtful ☐ Defective

Date of last colour vision test: Date (day/month/year) **09 JAN 2024**

	Normal	Abnormal		Normal	Abnormal
Head	☒	☐	Varicose veins	☒	☐
Sinuses, nose, throat	☒	☐	Vascular (inc. pedal pulses)	☒	☐
Mouth/teeth	☒	☐	Abdomen and viscera	☒	☐
Ears (general)	☒	☐	Hernia	☒	☐
Tympanic membrane	☒	☐	Anus (not rectal exam)	☒	☐
Eyes	☒	☐	G-U system	☒	☐
Ophthalmoscopy	☒	☐	Upper and lower extremities	☒	☐
Pupils	☒	☐	Spine (C/S, T/S and L/S)	☒	☐
Eye movement	☒	☐	Neurologic (full brief)	☒	☐
Lungs and chest	☒	☐	Psychiatric	☒	☐
Breast examination	☒	☐	General appearance	☒	☐
Heart	☒	☐	Skin	☒	☐

RESULTS OF ANCILLARY EXAMINATIONS

Chest X-Ray	☒	BIO CHEMICAL (LIVER FUNCTION TEST)	Marijuana	☐ Positive ☒ Negative	
ECG	☒	BILIRUBIN	Alcohol Test	☐ Positive ☒ Negative	
BLOOD R/E	☒	SGPT	URINE R/E	☒	
DC(differential count)	☒	SGOT	OTHERS	☒	
HAEMOGLOBIN (HGB)	15.9	DRUG AND ALCOHOL TEST		HBsAg	☐ Reactive ☒ Nonreactive
ESR (WESTERGREN)	8.9	Morphine	☐ Positive ☒ Negative	HIV / AIDS Test	☐ Reactive ☒ Nonreactive
WBC	8700	Amphetamine	☐ Positive ☒ Negative	VDRL	☐ Reactive ☒ Nonreactive
BLOOD GLUCOSE LEVEL		Phencyclidine	☐ Positive ☒ Negative	Blood Type	☒
RANDOM	5.3	Barbiturates	☐ Positive ☒ Negative	Psychological Exam	☒
HBA1C	5.97	Cocaine	☐ Positive ☒ Negative	Others(KUB Ultrasound)	☒

Hereby I declare that I am in knowledge of the contents of the Physical examinations:

Signature of Seafarer [Signature] MD. IMRAN HOSSAIN [Signature] **09 JAN 2024**
 Name of Seafarer Date

Assessment of fitness for service at sea:

On the basis of the examinee's personal declaration, my clinical examination and the diagnostic test results recorded above, I declare the examinee medically:

☒ Fit for lookout duties ☐ Not fit for lookout duties

	Deck service	Engine service	Catering service	Other services
Fit	☒	☐	☐	☐
Unfit	☐	☐	☐	☐

☒ Without restrictions ☐ With restrictions

Is the Seafarer free from any medical conditions likely to be aggravated by service at sea or to render the seafarer unfit for such service or to endanger the health of other persons on board?

☒ Yes ☐ No

Describe restrictions (e.g., specific position, type of ship, trade area):

Action taken by medical examiner (e.g., referral):

Fitness Date: **09 JAN 2024** Valid Until: **08 JAN 2026**

DR. MIR. MD. RAIHAN

MBBS (D), DPM, CCO (Biom), PGT (Ophth)

BMDC-A-55144/MMC-BGD-016

DG Shipping Bangladesh Approved

General Physician

Radical Hospitals Limited.



HAQUE & SONS LTD.

Rummana Haque Tower, 1267/A, Goshaidanga,
Agrabad C/A, Chattogram, Bangladesh.
Tel: +88 02333316214-6



Name	MD. IMRAN HOSSAIN	Date	8-Jan-2024
Age	28	Sex	MALE
Passport No	A05977526	CDC No	CO8511
Sample	BLOOD	Rank	2ND OFFICER

BIOCHEMISTRY REPORT COMPARE

Vessel Name:	FANFARE	RHAPSODY	
	After Sign-Off	Before Sign-On	Reference Range
Date of Report	30-08-2023	09-09-2024	
Serum Bilirubin	0.77	0.57	0.2 - 1.1 mg/dl
Serum S.G.O.T/A.S.T	32	18	Up to 37 U/L
Serum S.G.P.T.	44	23	Up to 42 U/L

DOCTOR'S REMARKS:

No Restrictions



Doctor Seal & Signature

DR. MIR. MD. RAIHAN
MBBS (DU), DFM, CCD (Birdem), PGT (Ophth)
BMDC A-55144, MMC-BGD-016
DG Shipping Bangladesh Approved
General Physician
Radical Hospitals Limited

Id No : 0146 **Date** : 09-Jan-2024 **D.Date** : 09-Jan-2024
Patient's Name : MD IMRAN HOSSAIN **Age** : 28Y 0M 8D **Gender** : Male
Specimen : Blood
Doctor Name : Dr. Mir Md. Raihan MBBS,(DU),CCD(BIRDEM),PGT(Eye),DFM C/O/ 8511

Haematology Report

(Relevant estimations were carried out by Mythic-One Auto Haematology Analyzer & checked manually)

Parameter Name	Results	Reference Range
Hemoglobin (Hb)	15.9 gm/dl	M:13-18 gm/dl. F:11.5-16.5 gm/dl. Child:10-13 gm/dl.
ESR(Westergreen)	07 mm/1st hr	Infant: (One year):8-10 gm/dl. Male:0-10, F:0-20 mm/1st hr.
Total WBC Count(TC)	8,100 /cumm	Adult: 4000 - 11000/cumm. Children: 5,000-15,000/cumm Infant(One Year): 6,000-18,000/cumm
Differential WBC Count (DC)		
Neutrophils	54 %	Child: 25-66 %, Adult: 40-75 %
Lymphocytes	41 %	Child: 52-62 %, Adult: 20-50 %
Monocytes	03 %	Child: 03-07 %, Adult: 02-10 %
Eosinophils	02 %	Child: 01-03 %, Adult: 01-06 %
Basophils	00 %	Adult: 00-01 %
Total Cir. Eosinophils	162 /cumm	50-450/cumm
Total RBC Count	5.14 m/ul	M: 4.5-6.5, F:3.8-5.8 m/ul
HCT/PCV	44.1 %	M: 40-54%, F:37-47%
MCV	85.8 fL	76 - 94 fL
MCH	30.9 pg	27 - 32 pg
MCHC	36.1 g/dL	29 - 34 g/dL
RDW	13.4 %	11 - 16 %
PDW	17.3 fL	35 - 56 fL
Total Platelete Count (PC)	1,99,000 /cumm	150,000-450,000/cumm
MPV	10.6 fL	7.0 - 11.0 fL
PCT	0.157 %	0.1 - 0.2 %
Bleeding Time(BT)	%	10 - 18 %
Cloting Time(CT)	%	0.1- 0.2 %



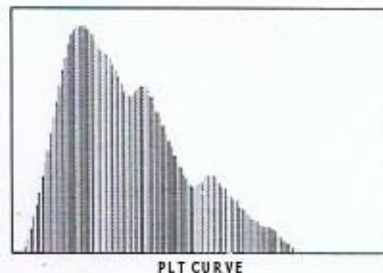

Checked By 

Medical Technologist


Dr. Sumaiya Khatun
MBBS,MD(Gold Medalist) (BSMMU)
Associate Professor
Dept. Of Microbiology
East West Medical College & Hospital.

Bill No	DIA24010146	Received Date	09/01/2024
Patient's Name	MD IMRAN HOSSAIN		
Patient's Age	28Y 0M 8D	Patient's Sex	Male
Ref. by	Dr. Mir Md. Raihan MBBS,(DU),CCD(BIRDEM),PGT(Eye),DFM	CDC NO	C/O/8511
Sample	BLOOD		

BIOCHEMISTRY REPORT

Test Name	Result	Reference Range
Random Blood Sugar (RBS)	5.3 mmol/l	4.2 – 6.4 mmol/l
Serum Bilirubin (Total)	0.51 mg/dl	0.2 - 1.1 mg/dl
Serum AST (SGOT)	18.0 U/L	Up to 37 U/L
Serum ALT (SGPT)	23.0 U/L	Up to 40 U/L
HbA1C	5.2 %	4.2 - 6.7 %

REMARKS (IF ANY)

IN VIEW OF THE LIVER FUNCTION TEST RESULT, HIS BLOOD IS FREE FROM TOXIC EFFECT OF CHEMICALS.

Checked By

Medical Technologist,
Radical Hospital Ltd.


Dr. Sumaiya Khatun
MBBS, MD (Microbiology)
Associate Professor
Dept. of Microbiology
East West Medical College and Hospital.

Bill No	DIA24010146	Received Date	09/01/2024
Patient's Name	MD IMRAN HOSSAIN		
Patient's Age	28Y 0M 8D	Patient's Sex	Male
Ref. by	Dr. Mir Md. Raihan MBBS,(DU),CCD(BIRDEM),PGT(Eye),DFM	CDC NO	C/O/8511
Sample	BLOOD		

SEROLOGICAL REPORT

Test Name

Result

HBsAg (Method : (ICT)	Negative
HIV 1 & 2 (Method : (ICT)	Negative
VDRL	Non-reactive
<u>BLOOD GROUPING Result</u>	
ABO Blood Group	"O" (+ve)
Rh(D)Factor	Positive

Checked By

Medical Technologist,
Radical Hospital Ltd.

Dr. Sumaiya Khatun
MBBS, MD (Microbiology)
Associate Professor
Dept. of Microbiology
East West Medical College and Hospital.

Bill No	DIA24010146	Received Date	09/01/2024
Patient's Name	MD IMRAN HOSSAIN		
Patient's Age	28Y 0M 8D	Patient's Sex	Male
Ref. by	Dr. Mir Md. Raihan MBBS,(DU),CCD(BIRDEM),PGT(Eye),DFM	CDC NO	C/O/8511
Sample	URINE		

DRUG ABUSE TEST

METHOD: Immunochromatographic Assay (Rapid one Step Test)

Test Name	Result
-----------	--------

Drug Level of Urine

Cocaine	Negative
Morphine	Negative
Marijuana	Negative
Barbiturates	Negative
Amphetamines	Negative
Phencyclidine	Negative
Alcohol	Negative
Benzodiazepines	Negative
Methadone	Negative
Propoxyphene	Negative

Checked By

Medical Technologist.
Radical Hospital Ltd.

Dr. Sumaiya Khatun
MBBS, MD (Microbiology)
Associate Professor
Dept. of Microbiology
East West Medical College and Hospital.

Bill No	DIA24010146	Received Date	09/01/2024
Patient's Name	MD IMRAN HOSSAIN		
Patient's Age	28Y 0M 8D	Patient's Sex	Male
Ref. by	Dr. Mir Md. Raihan MBBS,(DU),CCD(BIRDEM),PGT(Eye),DFM	CDC NO	C/O/8511
Sample	URINE		

URINE ROUTINE EXAMINATIONPHYSICAL EXAMINATIONMICROSCOPIC EXAMINATION

Quantity	Sufficient	CELLS / HPF	
Colo	Straw	RBC	Nil
Appearance	Clear	Pus Cells	1-2/HPF
Sediment	Nil	Epithelial	0-1/HPF

CHEMICAL EXAMINATION CASTS / LPF

Reaction	Acidic	RBC	Nil
Albumin	NIL	WBC	Nil
Sugar	NIL	Epithelial	Nil
Ex.Phosphate	Nil	Granular	Nil
		Hyaline	Nil

ON REQUESTCRYSTALS & OTHERS

Bile Salt	Not Done	Urates	Nil
Bile Pigment	Not Done	Uric Acid	Nil
Ketones	Not Done	Calcium oxalate	Nil
Urobilinogen	Not Done	Amor. Phos	Nil
B.J. Protein	Not Done	Hippurate crystal	Nil

Checked By


  Medical Technologist,
 Radical Hospital Ltd.


Dr. Sumaiya Khatun
 MBBS, MD (Microbiology)
 Associate Professor
 Dept. of Microbiology
 East West Medical College and Hospital.



REF: MT. RHAPSODY

DATE: 09/01/2024

M/S. HAQUE & SONS LTD.
RUMMANA HAQUE TOWER
1267/A, GOSHAIL DANGA
AGRABAD C/A, CHITTAGONG.

EYE EXAMINATION REPORT

NAME: MD IMRAN HOSSAIN

RANK: 2ND OFF

CDC NO: C/O/8511

VISUAL ACUITY:

RIGHT

LEFT

UNAIDED

6/6

6/6

AIDED

COLOUR VISION: NORMAL / ~~BLIND~~OPINION : ~~UNFIT~~ / FIT FOR EMPLOYMENT ON BOARD

Dr. Mir Md. Raihan
MBBS, PGT (Ophthalmology)
Assistant Registrar (EX)
East west Medical College & Hospital

ID: 43
Male 28 Years

09-01-2024 15:24:10
HR : 60 bpm
P : 110 ms
PR : 150 ms
QRS : 80 ms
QT/QTc : 380/380 ms
P/QRS/T : 57/25/24 °
RV5/SV1 : 1.369/0.438 mV

Diagnosis Information:
Sinus rhythm
Normal ECG

Report Confirmed by:



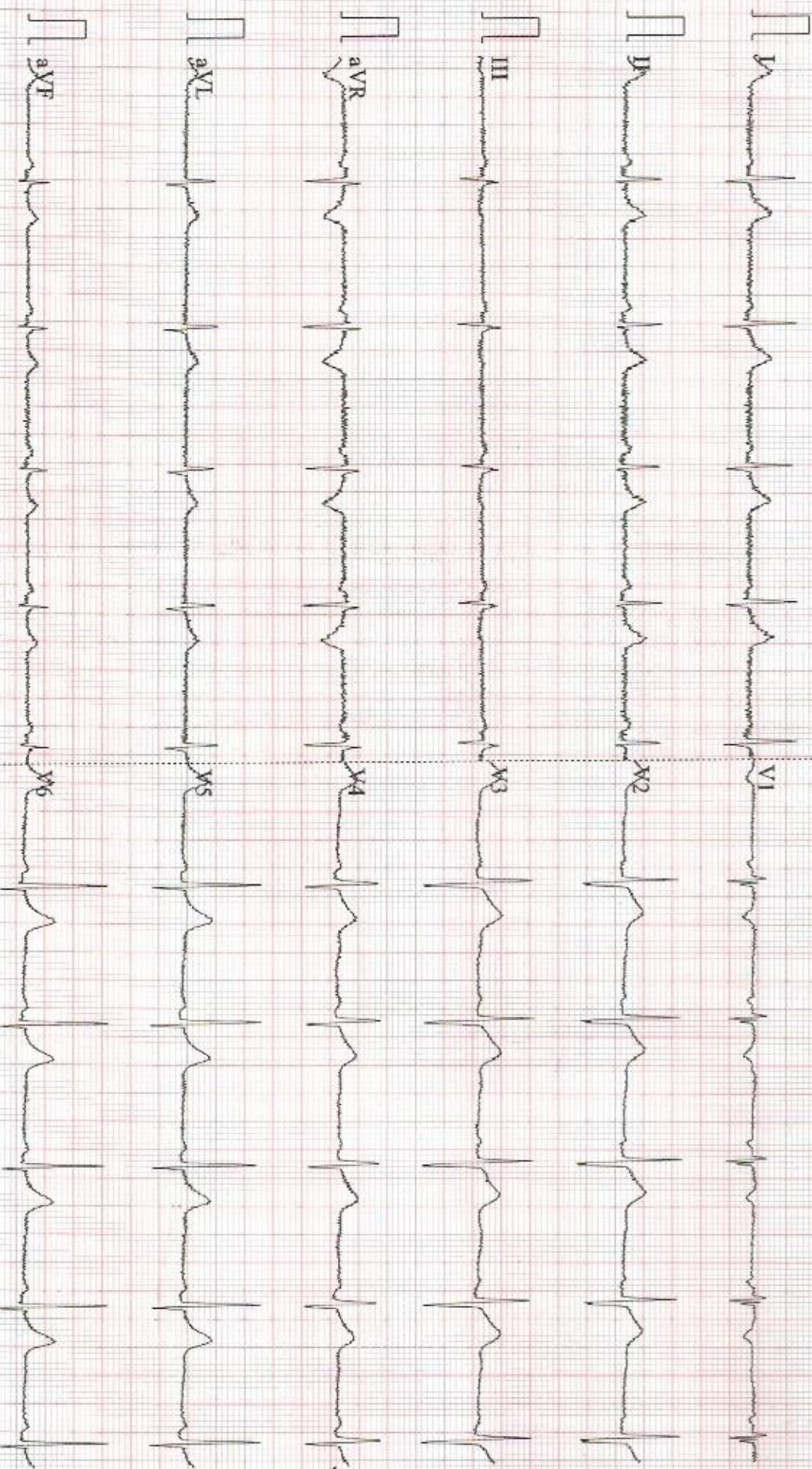

DEPARTMENT OF RADIOLOGY & IMAGING

ID. No. : 24010146 Receive: 09/01/2024 Print: 09/01/2024
Patient's Name : **MD IMRAN HOSSAIN**
Age : 28 YRS Sex : M
Refd. by : Dr. Mir Md. Raihan MBBS,(DU),CCD(BIRDEM),PGT(Eye),DFM

X-RAY OF CHEST (DIGITAL)

Diaphragm : Both hemidiaphragm are normal in position.
C-P angles are clear.

Heart : Normal in T.D.

Lung : Lung fields are clear.

Bony thorax : Reveals no abnormality.

Comments : Normal chest skiagram.



Prof. Dr. Md. Mojibor Rahman
MBBS, DMRD (Radiology & Imaging)
Head of the Department (Radiology & Imaging)
Sylhet Women's Medical College Hospital

Patient ID	24010146	Voucher No	
Test Name	USG OF KUB	Delivery Date	09/01/2024
Patient Name	MD.IMRAN HOSSAIN		
Age	28Yrs	Sex	Male
Refd. By	Dr. Mir Md. Raihan MBBS,(DU),CCD(BIRDEM),PGT(Eye),DFM		

THANK YOU FOR THE COURTESY OF THIS REFERRAL

RT KIDNEY: - Is normal in size regular in shape and position. Bipolar length -9.6 cm. The cortical echogenicity are normal with clear cortico-medullary differentiation. The cortical thicknesses are normal. The renal sinus shows normal echogenicity and thickness.
P-C systems are not dilated.

LT KIDNEY: - Is normal in size regular in shape and position. Bipolar length -9.9 cm. The cortical echogenicity are normal with clear cortico-medullary differentiation. The cortical thicknesses are normal. The renal sinus shows normal echogenicity and thickness.
P-C systems are not dilated.

URETER: There is no dilatation in both ureter .

URINARY BLADDER: Is well filled. Wall thickness is regular and within normal limit.
 No intravesicle lesion is seen

PROSTATE: Normal in size, volume is- 12.0 cc regular in shape. Echogenicity is homogenous.
 No area of calcification is seen.

COMMENT: Suggestive of study.

Dr. Asma Ahmed
 MBBS,CMU,DMU
 PGT(Gynae &Obs)
 Advanced Training on TVS
 Consultant Sonologist

10 09 JAN 2023

10

The approved stamp mentioned above must be in a form prescribed by the health administration of the territory in which the vaccination is performed.

Any amendment of this certificate, or erasure, or failure to complete any part of it, may render it invalid.

013713

[illegible]