

### HAQUE & SONS LTD.



Rummana Haque Tower, 1267/A, Goshaildanga, Agrabad C/A, Chattogram, Bangladesh. Tel: +880 31 716214-6, Fex: +880 31 710530

Accredited By: BMDC Accreditation No. A 55144

PATIENT CONTROL NUMBER. H1422

#### MEDICAL EXAMINATION CERTIFICATE

	S. NO.P	FIRST NA	AME		MIDDLE NA	AME
ACE A	SAROWAR IND DATE OF BIRTH	DAGGGG	DT AU OF TO	MD		GOLAM
	MILLA 17-Jul-1994	PASSPO	RT NUMBE	R 0759390	SEAMAN'S	BOOK NUMBER
TIONA	ALITY: BANGLADESHI SEX:	☑ Male	□ Femal		PE : CHEM. TANKER	TRADING AREA: WORLD W
	ENT HOME ADDRESS:		Ulin carries and	- HERRICAN CONTRACTOR	CONTACT NUMBER	
JLOVI	BARI, VILL: GOARI BHANGA, P.O.	. BIJOY NA	GAR, PS:H	HOMNA, DIST .:	RANK :	
MLLA,	, BANGLADESH.	-11-200-00			KAINK .	2ND ASST ENGINE
lavo v	rou ever had any of the following cor					
lave y	od ever riad any of the following cor	iditions?				
	Condition	YES	NO	Condit	on	YES NO
1	Eye/vision problem		J.	100000 0000000000	roblems	0 8
2	High blood pressure		4	19 Do you	smoke?	пу
3	Heart/vascular disease		1		on/surgery	0 0
4	Heart surgery		5		y/seizures	
5	Varicose veins		F135		ss/fainting	
6	Asthma/bronchitis		U,		consciousness	(B) 0
7	Blood disorder	EI	ď,		tric problems	0/0
8	Diabetes		口.	25 Depres		1/0/0
9	Thyroid problem		Ц.	2320 2320	ed suicide	1 1 10/18
10	Digestive disorder		П,		memory	TARA TARA
11	Kidney problem				problem	11100
12	Skin problem		3		headaches	110 6 8
13	Allergies		C/		e/throat problems	0 K
14	Infectious/contagious diseases		L'	The second secon	ed mobility	
15	Hernia	$\Box$	O.	32 Back pr		
16	Genital disorders		14	33 Amputa		0 6.
17	Pregnancy		NA		es/dislocations	
36	Have you ever been hospitalised?		330			0 0,
37 38 39	Have you ever been declared unfi Has your medical certificate ever l Are you aware that you have any	t for sea duty been restricte medical prob	ed or revoke lems, disea	ses or illnesses?		
37 38	Have you ever been declared unfi Has your medical certificate ever l Are you aware that you have any Do you feel healthy and fit to p	t for sea duty been restricte medical prob perform the co	ed or revoke lems, disea	ses or illnesses?	sition/occupation?	
37 38 39 40 41	Have you ever been declared unfi Has your medical certificate ever l Are you aware that you have any Do you feel healthy and fit to p Are you allergic to any medication	t for sea duty been restricted medical prob perform the of s?	ed or revoke lems, disea futies of yo	ses or illnesses? ur designated po	sition/occupation?	
37 38 39 40 41	Have you ever been declared unfi Has your medical certificate ever l Are you aware that you have any Do you feel healthy and fit to p Are you allergic to any medication	t for sea duty been restricted medical prob perform the of s?	ed or revoke lems, disea futies of yo	ses or illnesses? ur designated po	sition/occupation?	
37 38 39 40 41 comme	Have you ever been declared unfit Has your medical certificate ever large you aware that you have any in Do you feel healthy and fit to put Are you allergic to any medication ents:	t for sea duty been restricte medical prob perform the o s?	ed or revoke lems, disea futies of yo	ses or illnesses? ur designated po	sition/occupation?	
37 38 39 40 41 Comme	Have you ever been declared unfit Has your medical certificate ever lare you aware that you have any in Do you feel healthy and fit to put Are you allergic to any medication ents:  Are you taking any non-prescription	for sea duty been restricte medical prob perform the of s? FIT FOR	ed or revoke elems, disea futies of your	ses or illnesses? ur designated po N BOARD Si	sition/occupation?	
37 38 39 40 41 Comme	Have you ever been declared unfit Has your medical certificate ever large you aware that you have any in Do you feel healthy and fit to put Are you allergic to any medication ents:	for sea duty been restricte medical prob perform the of s? FIT FOR	ed or revoke elems, disea futies of your	ses or illnesses? ur designated po N BOARD Si	sition/occupation?	
37 38 39 40 41 omme	Have you ever been declared unfit Has your medical certificate ever lare you aware that you have any in Do you feel healthy and fit to put Are you allergic to any medication ents:  Are you taking any non-prescription	for sea duty been restricte medical prob perform the of s? FIT FOR	ed or revoke elems, disea futies of your	ses or illnesses? ur designated po N BOARD Si	sition/occupation?	9
37 38 39 40 41 omme	Have you ever been declared unfit Has your medical certificate ever lare you aware that you have any in Do you feel healthy and fit to put Are you allergic to any medication ents:  Are you taking any non-prescription	for sea duty been restricte medical prob perform the of s? FIT FOR	ed or revoke elems, disea futies of your	ses or illnesses? ur designated po N BOARD Si	sition/occupation?	9
37 38 39 40 41 omme	Have you ever been declared unfit Has your medical certificate ever I Are you aware that you have any I Do you feel healthy and fit to p Are you allergic to any medication ents:  Are you taking any non-prescription please list the medications taken and	for sea duty been restricte medical prob perform the o s? FIT FOR on or prescrip d the purpose	ed or revoke elems, disea duties of yo DUTY O otion medica e(s) and dos	ses or illnesses? ur designated po N BOARD Si ations? sage(s)	sition/occupation?	
37 38 39 40 41 omme 42 yes, p	Have you ever been declared unfit Has your medical certificate ever I Are you aware that you have any I Do you feel healthy and fit to p Are you allergic to any medication ents:  Are you taking any non-prescription please list the medications taken and you authorize the release of all my previous Mir Md. Raihan (approved medical process)	for sea duty been restricte medical prob perform the o s?  FIT FOR on or prescrip the purpose vious medical	ed or revoke elems, disea futies of your continuation medical records from the continuation of the continu	ses or illnesses? ur designated po  N BOARD Si ations? sage(s)	sition/occupation?	lutions and public authorities
37 38 39 40 41 comme 42 yes, p	Have you ever been declared unfit Has your medical certificate ever I Are you aware that you have any I Do you feel healthy and fit to p Are you allergic to any medication ents:  Are you taking any non-prescription please list the medications taken and	for sea duty been restricte medical prob perform the o s?  FIT FOR on or prescrip the purpose vious medical	ed or revoke elems, disea futies of your continuation medical records from the continuation of the continu	ses or illnesses? ur designated po  N BOARD Si ations? sage(s)	sition/occupation?	lutions and public authorities
37 38 39 40 41 comme 42 yes, p	Have you ever been declared unfit Has your medical certificate ever I Are you aware that you have any I Do you feel healthy and fit to p Are you allergic to any medication ents:  Are you taking any non-prescription please list the medications taken and you authorize the release of all my previous Mir Md. Raihan (approved medical process)	for sea duty been restricte medical prob perform the o s?  FIT FOR on or prescrip the purpose vious medical	ed or revoke elems, disea futies of your continuation medical records from the continuation of the continu	ses or illnesses? ur designated po  N BOARD Si ations? sage(s)	sition/occupation?	lutions and public authorities
37 38 39 40 41 comme 42 yes, p	Have you ever been declared unfit Has your medical certificate ever I Are you aware that you have any I Do you feel healthy and fit to p Are you allergic to any medication ents:  Are you taking any non-prescription please list the medications taken and you authorize the release of all my previous Mir Md. Raihan (approved medical process)	for sea duty been restricte medical prob perform the o s?  FIT FOR on or prescrip the purpose vious medical	ed or revoke elems, disea futies of your continuation medical records from the continuation of the continu	ses or illnesses? ur designated po  N BOARD Si ations? sage(s)	sition/occupation?	lutions and public authorities
37 38 39 40 41 Comme 42 yes, r	Have you ever been declared unfit Has your medical certificate ever lare you aware that you have any Do you feel healthy and fit to pare you allergic to any medication ents:  Are you taking any non-prescription please list the medications taken and you authorize the release of all my present the present of the present o	for sea duty been restricte medical prob berform the o s?  FIT FOR on or prescrip d the purpose vious medical practioner) I is and claims	DUTY Continued and the continu	ses or illnesses? ur designated po  N BOARD Si  ations? sage(s)  om any health pr hat my history co	ofessionals, health instinationed above is true a	lutions and public authorities
37 38 39 40 41 Comme 42 yes, r	Have you ever been declared unfit Has your medical certificate ever lare you aware that you have any Do you feel healthy and fit to pare you allergic to any medication ents:  Are you taking any non-prescription please list the medications taken and you authorize the release of all my previous medical gify me from my employment, benefit	for sea duty been restricte medical prob berform the o s?  FIT FOR on or prescrip d the purpose vious medical practioner) I is and claims	DUTY O	ses or illnesses? ur designated po  N BOARD Si  ations? sage(s)  om any health pr hat my history co	ofessionals, health instinationed above is true a	lutions and public authorities
37 38 39 40 41 Comme 42 yes, p	Have you ever been declared unfile Has your medical certificate ever lare you aware that you have any Do you feel healthy and fit to pare you allergic to any medication ents:  Are you taking any non-prescription please list the medications taken and you authorize the release of all my premark the form my employment, benefit with the form my employment, benefit signature of Scafarer EXAMINATION	FIT FOR	DUTY O	IN BOARD Since any health property of the second se	ofessionals, health instinationed above is true a	tutions and public authorities and any false statement will
37 38 39 40 41 Commo 42 f yes, p	Have you ever been declared unfile Has your medical certificate ever lare you aware that you have any in Do you feel healthy and fit to put a you allergic to any medication ents:  Are you taking any non-prescription please list the medications taken and you authorize the release of all my present your firm Md. Raihan (approved medical put if you me from my employment, benefit all your firm my employment, benefit all your firm my employment, benefit all your firm my employment.	FIT FOR	DUTY O	IN BOARD Since any health property of the second se	ofessionals, health instinationed above is true a	tutions and public authorities and any false statement will
37 38 39 40 41 Commo 42 f yes, p	Have you ever been declared unfit Has your medical certificate ever lare you aware that you have any in Do you feel healthy and fit to put Are you allergic to any medication ents:  Are you taking any non-prescription please list the medications taken and you authorize the release of all my premium Mir Md. Raihan (approved medical plants) ify me from my employment, benefit Signature of Seafarer EXAMINATION	FIT FOR	DUTY O	ses or illnesses? ur designated po  N BOARD Si  ations? sage(s)  om any health pr hat my history co	ofessionals, health instintained above is true a	tutions and public authorities and any false statement will
37 38 39 40 41 Commo 42 yes, p	Have you ever been declared unfit Has your medical certificate ever lare you aware that you have any in Do you feel healthy and fit to put Are you allergic to any medication ents:  Are you taking any non-prescription please list the medications taken and you authorize the release of all my premium Mir Md. Raihan (approved medical plants) if y me from my employment, benefit signature of Seafarer EXAMINATION  Hearing by Audiometry	FIT FOR  BM 22.10	DUTY O  Blood Pres  Audiomed	ses or illnesses? ur designated po  N BOARD Si ations? sage(s)  om any health pr hat my history co  N BOARD Si sure: Systolic Ju etry	ofessionals, health instintained above is true a	tutions and public authorities and any false statement will
37 38 39 40 41 Commo 42 f yes, p	Have you ever been declared unfit Has your medical certificate ever lare you aware that you have any in Do you feel healthy and fit to put Are you allergic to any medication ents:  Are you taking any non-prescription please list the medications taken and you authorize the release of all my premium Mir Md. Raihan (approved medical plants) ify me from my employment, benefit Signature of Seafarer EXAMINATION	FIT FOR	DUTY O  Blood Pres  Audiomed	ses or illnesses? ur designated po  N BOARD Si  ations? sage(s)  om any health pr hat my history co	ofessionals, health instintained above is true a	tutions and public authorities and any false statement will ber Test Inadequate
37 38 39 40 41 Comme	Have you ever been declared unfile Has your medical certificate ever lare you aware that you have any in Do you feel healthy and fit to put are you allergic to any medication ents:  Are you taking any non-prescription please list the medications taken and you authorize the release of all my prefile medical griffy me from my employment, benefit signature of Seafarer EXAMINATION  Hearing by Audiometry  Adequate Inadequate	FIT FOR  BM 22.10	DUTY O  Blood Pres  Audiomed	ses or illnesses? ur designated po  N BOARD Si ations? sage(s)  om any health pr hat my history co  N BOARD Si sure: Systolic Ju etry	ofessionals, health instintained above is true a	tutions and public authorities and any false statement will ber Test
37 38 39 40 41 42 yes, p Dr. M isqual	Have you ever been declared unfile Has your medical certificate ever lare you aware that you have any in Do you feel healthy and fit to put are you allergic to any medication ents:  Are you taking any non-prescription please list the medications taken and you authorize the release of all my prefile medical griffy me from my employment, benefit signature of Seafarer EXAMINATION  Hearing by Audiometry  Adequate Inadequate	for sea duty been restricte medical prob perform the cos?  FIT FOR the purpose vious medical practioner) L s and claims  FIT FOR  BM 22.0	DUTY O  Blood Pres  Audiomet 1000 20	ses or illnesses? ur designated po  N BOARD Si ations? sage(s)  om any health pr hat my history co  N BOARD Si sure: Systolic Si etry 000 3000	ofessionals, health instintained above is true a	tutions and public authorities and any false statement will ber Test Inadequate

		Visi	ual acuity				Visual fields	
		naided	Aid			Normal	1	Defective
Distant	Right eye	Left eye	Right eye	Left eye	Right gy			
Distant Near	616	600			Left eye			
	meets the str	andard laid dow	vn in STCW Code	Section A-1/9	YES /N			1.30
		V CODE Section			☐ Doubtful	□ Defe	ective	1 fie
				LAM 2026				
Date of last of	olour vision t	est: Date (day/r	month/year) 15	JAN LULA				-
			Normal Abnor	mal			Norma	Abnormal
Head				Varicoso	e veins		Ď,	
Sinuses, nos	e. throat		P 0	Vascula	r (inc. pedal p	ulses)	3	
Mouth/teeth	78,300,000			Abdome	n and viscera			
Ears (genera	il)			2 2 2 2 2 2 2 2 2 2 2 2 2 2 2 2 2 2 2 2			G.	D
Tympanic me	embrane		D 0		ot rectal exam	1)	IS.	
Eyes			D D	S (41187.00) (#0.1		10022400	<u> </u>	
Opthalmosco	ру			D 3 PM 5 COSTA	nd lower extre			D D
Pupils					C/S, T/S and I	.75)		D
Eye moveme					gic (full brief)		0	
Lungs and c			D 0		tric Lappearance		G	110
Breast exam	ination		ully 0		appearance		B	1/0-
Heart			-	OKIII				110
							10	12
ESULTS OF	ANCILLARY	EXAMINATION	4S			11120	111	-10
Chest X-Ray		Mormal	BIO CHEMICAL	L (LIVER FUNCT	ION TEST)	Marijuana		Negative
ECG		Neonmal	BILIRUBIN	6.51	-	Alcohol Test		₽ Negative
7	BLOOD R/		SGPT	24.0	111	URINE R/E	Mill	
DC(different		MAD	SGOT	2010		The second secon	THERS	Nonreactive
	OBIN (HGB)	14.0		AND ALCOHOL T		HBsAg		Nonreactive
ESR (WEST	ERGREN)	05	Morphine	[] Positive		HIV / AIDS Test		Nonreactiv
WBC		7500	Amphetamine	Positive D		VDRL Blood Type	Reactiv	122
	DD GLUCOS		Phencyclidine	Positive P		Psychological Exam	200	20
RANDOM		513	Barbiturates Cocaine	□ Positive ✓		Others(KUB Ultrasound)	-	20
HBA1C		2.0	Cocame	Trali openda	1030010	1		Name of the last
ereby I declar	e that I am in	knowledge of t	the contents of the	Physical examina	ations:		Ser Miles	0001
(A)	11	1111					15 1	AN 2024
1781	4.73	1 /2		MD GOLAM S			1	Date
		N. A.		Name of Se	eatarer -			Date
gnature of Se	afarer	4						Action 1
- 1//-	A	ennico at acc				The state of the	In the Person of the	
ceasement o	f fitness for	service at sea	: eclaration, my clinic	cal examination a	nd the diagno	stic test results recon	ded above, I	declare the
ssessment o	f fitness for the examine	service at sea e's personal de	: eclaration, my clinic	cal examination a	nd the diagno	stic test results recon		declare the
ssessment o	f fitness for the examine	e's personal de	i: eclaration, my clinic t for lookout duties		nd the diagno	stic test results recon		declare the
ssessment o	f fitness for the examine	e's personal de	eclaration, my clinic		П	Not fit for looks	out duties	
ssessment o	f fitness for the examine	e's personal de	eclaration, my clinic	Engine sex	П	Not fit for looks Catering service	out duties	Other services
ssessment on the basis of karminee medi	f fitness for the examine	e's personal de	eclaration, my clinic	Engine sex	nce	Not fit for looks  Catering service	out duties	Other services
ssessment on the basis of karminee medi	f fitness for the examine	e's personal de	eclaration, my clinic t for lookout duties ck service	Engine sex	nce :	Not fit for looks  Catering service	out duties	Other services
ssessment on the basis of xaminee medi	f fitness for the examine cally:	Dec	eclaration, my clinic t for lookout duties ck service	Engine sen	(C)	Not fit for looks  Catering service	out duties	Other services
ssessment o in the basis of xaminee medi	f fitness for the examine cally:	e's personal de	eclaration, my clinic t for lookout duties ck service	Engine sen	nce	Not fit for looks  Catering service	out duties	Other services
ssessment of the basis of the b	f fitness for the examine ically:	Dec	t for lookout duties	Engine sen	estrictions APD SHIP	Not fit for looke	out duties	Other services
in the basis of xaminee medical interest in the seafarer	f fitness for the examine cally: Withou	Dec	t for lookout duties ck service	Engine sen	estrictions APD SHIP	Not fit for looks  Catering service	out duties	Other services
ssessment of the basis of the b	f fitness for the examine cally: Withou	Dec	t for lookout duties ck service	Engine sen	estrictions APD SHIP	Not fit for looke	out duties	Other services
ssessment on the basis of xaminee medical infit	f fitness for the examine cally: Withou	Dec	t for lookout duties ck service	Engine sep	estrictions APD SHIP	Not fit for looke	out duties	Other services
ssessment of the basis of the b	f fitness for the examine cally: Withou	Dec	t for lookout duties ck service	Engine sep 	estrictions	Not fit for looke	out duties	Other services
ssessment on the basis of karminee medical interest in the seafarer and anger the h	Without free from an nealth of other	Dec	t for lookout duties ck service  FIT FOR D ditions likely to be a oard?  Yes	Engine sep	estrictions ARD SHIP	Not fit for looke	out duties	Other services
ssessment on the basis of karminee medical interest in the seafarer and anger the h	Without free from an nealth of other	Dec	t for lookout duties ck service	Engine sep	estrictions	Not fit for looke	out duties	Other services
ssessment on the basis of karminee medical it. Infit.  It is the Seafarer and anger the hardenger th	Without free from an ealth of othe	Dec	t for lookout duties ck service  FIT FOR D ditions likely to be a oard?  Yes  In, type of ship, trad	Engine sep	estrictions ARD SHIP	Not fit for looked	out duties	Other services
ssessment on the basis of carminee medicarminee medicarmi	Without free from an nealth of other	Dec	FIT FOR D  Strict Service  FIT FOR D  Strict Strict Service Se	Engine sep	estrictions ARD SHIP	Not fit for looked	out duties	Other services
sessment on the basis of aminee medital the seafarer and anger the harders the sescribe restricts.	Without free from an nealth of other	December of the service of the servi	FIT FOR D  Strict Service  FIT FOR D  Strict Strict Service Se	Engine sep	estrictions ARD SHIP	Not fit for looke	out duties	Other services
t the Seafarer ndanger the hotel bescribe restriction taken b	Without free from an nealth of other	Dec	FIT FOR D  Strict Service  FIT FOR D  Strict Strict Service Se	Engine sep	estrictions ARD SHIP	Not fit for looked	out duties	Other services

NUDWARE CAROWAR	On #	N NAME (S): MD GOLAM		N-12
SURNAME: SAROWAR	GIVE	N NAME. (S). WID GOLAW		T. T.
DATE OF BIRTH:	PLACE	OF BIRTH		SEX
DAY 17 MONTH 7 YEAR	1994 CITY	COMILLA COUNTRY	BANGLADESH	MALE V FEMALE
POSITION ON BOARD:  MASTER   DECK OFFICER   ENGINEERING OFFICER   RADIO OPERATOR   RATING	MOULO PS:HO	IG ADDRESS OF APPLICAN DVI BARI, VILL: GOARI BH/ MNA, DIST.: COMILLA, BAI LADESH.	NGA, P.O. BIJ	OY NAGAR,
DECLARATION OF THE AUTHORIZED PHYSIC	CIAN			70.000 E.000
VISION		COLOR TEST TYPE		HEARING
RIGHT EYE LEFT EYE	WITH GLASSES	BOOK  LANTERN  YELLOW MYRED MY  GREEN MY) BLUE MY	RIGHT EAR	M)
Confirmation that identification documents were	checked at the point o	f examination: YES NO		
Hearing meets the standards in STCW Code Se	ection A-1/9? YES	NO NOT APLICA	BLE [	
Unaided hearing satisfactory? YE8 NO				
Visual acuity meets standards in STCW Code, S	Section A-1/9? YES	NO 🗌		
Date of the last colour vision test: (Day/Month/Youngle Are glasses or contact lenses necessary to mee Able for watchkeeping? YES NO Septimental Septiment taking any non-prescription or prescription or prescription.	t the required vision st	andards? YES NO	,	
Is the seafarer free from any medical condition lendanger the health of other persons on board?	ikely to be aggravated YES NO	by service at sea or to render th	e seafarers unfit f	for such service or to
Hereby I declare that I am in knowledge of the c	contents of the Physica	i Examination.		
	MD GOLAM SAF	ROWAR	15-Jar	1-2024
Signature of Applicant CIRCLE APPROPIATE CHOICE: (HE / SHENGINEERING OFFICER / RADIO OPER	ATOR / RATING) (V	E (FIT / NOT FIT) FOR DUT	Da Y AS A (MASTI FOLLOWING) I	ER / DECK OFFCIER /
	L		444	
NAME AND DEGREE OF PHYSICIAN: DR. MI ADDRESS: REDICAL HOSPITALS LIMITED, 35,			PERSONAL PROPERTY AND INCIDENCE AND INCIDENC	ADESH.
NAME OF PHYSICIAN'S CERTIFICATING AU			and the property	
DATE OF ISSUE PHYSICIAN'S CERTIFICATE SIGNATURE OF PHYSICIAN:	STAN	IP OF PHYSICIAN:	A HOSOKO	DATE: 15 JAN 202
EXPIRY DATE OF CERTIFICATE: 14 JAN	1 2026	1/3		
DR. MIR	s certificate is issued.	in compliance with the requirement anded and the Maritime Labour	Convention, 2006	

Shipping Bangladesh Appro General Physician Radical Hospitals Limited



## HAQUE & SONS LTD.



Rummana Haque Tower, 1267/A, Goshaildanga, Agrabad C/A, Chattogram, Bangladesh. Tel: +88 02333316214-6

Name	MD GOLAM SAROWAR	Date	15-Jan-2024
Age	29	Sex	MALE
Passport No	EF0759390	CDC No	CO9200
Sample	BLOOD	Rank	2ND ASST ENGINEER

#### BIOCHEMISTRY REPORT COMPARE

Vessel Name:	AMAGI GALAXY	GINGA LYNX	
	After Sign-Off	Before Sign-On	Reference Range
Date of Report	05.06.23	15.01.29	-
Serum Bilirubin	0.68	0151	0.2 - 1.1 mg/dl
Serum S.G.O.T/A.S.T	31.0	20.0	Up to 37 U/L
Serum S.G.P.T.	39.0	29.0	Up to 42 U/L

DOCTOR'S REMARKS:

No Restrictions

Doctor Seal & Signature
DR. MIR. MD. RAIHAN
MBBS (DU), DFM, CCD (Birdem), PGT (Ophth)
BMDC A-55144, MMC-BGD-016
DG Shipp.ng Bangladesh Approved
General Physician
Radical Hospitals Limited.
Revision Date: 24th July 2022

Revision: 5.1





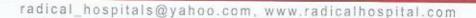

Id No : 0253 Date: 15-Jan-2024

D.Date: 15-Jan-2024

Patient's Name: MD GOLAM SAROWAR

Age: 28Y 3M 16D

Gender: Male

Specimen

: Blood

Doctor Name : Dr. Mir Md. Raihan MBBS,(DU),CCD(BIRDEM),PGT(Eye),DFM-C/O/9200

#### **Haematology Report**

(Relevant estimations were carried out by Mythic-One Auto Haematology Analyzer & checked manually)

Parameter Name	Results	Reference Range	
Hemoglobin (Hb)	<b>14.0</b> gm/dl <b>05</b> mm/1st hr	M:13-18 gm/dl. F:11.5-16.5 gm/dl. Child:10-13 gm/dl. Infant: (One year):8-10 gm/dl. Male:0-10, F:0-20 mm/1st hr.	
ESR(Westergreen)	7,500 /cumm	Adult: 4000 - 11000/cumm.	
Total WBC Count(TC)	<b>7,500</b> /Canim	Children: 5,000-15,000/cumm Infant(One Year): 6,000-18,000/cumm	
Differential WBC Count (DC)			
Neutrophils	<b>65</b> %	Child: 25-66 %, Adult: 40-75 %	
Lymphocytes	30 %	Child: 52-62 %, Adult: 20-50 %	
Monocytes	03 %	Child: 03-07 %, Adult: 02-10 %	
Eosinophils	02 %	Child: 01-03 %, Adult: 01-06 %	
Basophils	00 %	Adult: 00-01 %	
Total Cir. Eosinophils	150 /cumm	50-450/cumm	
Total RBC Count	<b>5.0</b> m/ul	M: 4.5-6.5, F:3.8-5.8 m/ul	
HCT/PCV	36.5 %	M: 40-54%, F:37-47%	
MCV	78 fL	76 - 94 fL	
MCH	<b>30</b> pg	27 - 32 pg	
MCHC	32 g/dL	29 - 34 g/dL	
RDW	13 %	11 - 16 %	
PDW	35 fL	35 - 56 fl	
Total Platelete Count (PC)	2,50,000 /cumm	150,000-450,000/cumm	
MPV	9.0 fL	7.0 - 11.0 fL	
PCT	0.1 %	0.1 - 0.%	
Bledding Time(BT)	%	10 - 18 %	
Cloting Time(CT)	%	0.1- 0.2 %	

Medical Technology

Dr. Sumaiya Khatun

MBBS, MD(Gold Medalist) (BSMMU) Associate Professor Dept. Of Microbiology East West Medical College & Hospital.



REF: GINGA LYNX

DATE: 15/01/2024

M/S. HAQUE & SONS LTD. RUMMANA HAQUE TOWER 1267/A, GOSHAIL DANGA AGRABAD C/A, CHITTAGONG.

### EYE EXAMINATION REPORT

NAME: MD GOLAM SAROWAR RANK: 2<sup>nd</sup> ASST ENGINEER CDC NO: C/O/9200

VISUAL ACUITY:

RIGHT

LEFT

UNAIDED

46

orl

AIDED

COLOUR VISION:

NORMAL / BLIND

OPINION

UNFIT / FIT FOR EMPLOYMENT ON BOARD

Dr. Mir Md. Raihan

MBBS, PGT (Ophthalmology)

Assistant Registrar (EX)

East west Medical College & Hospital



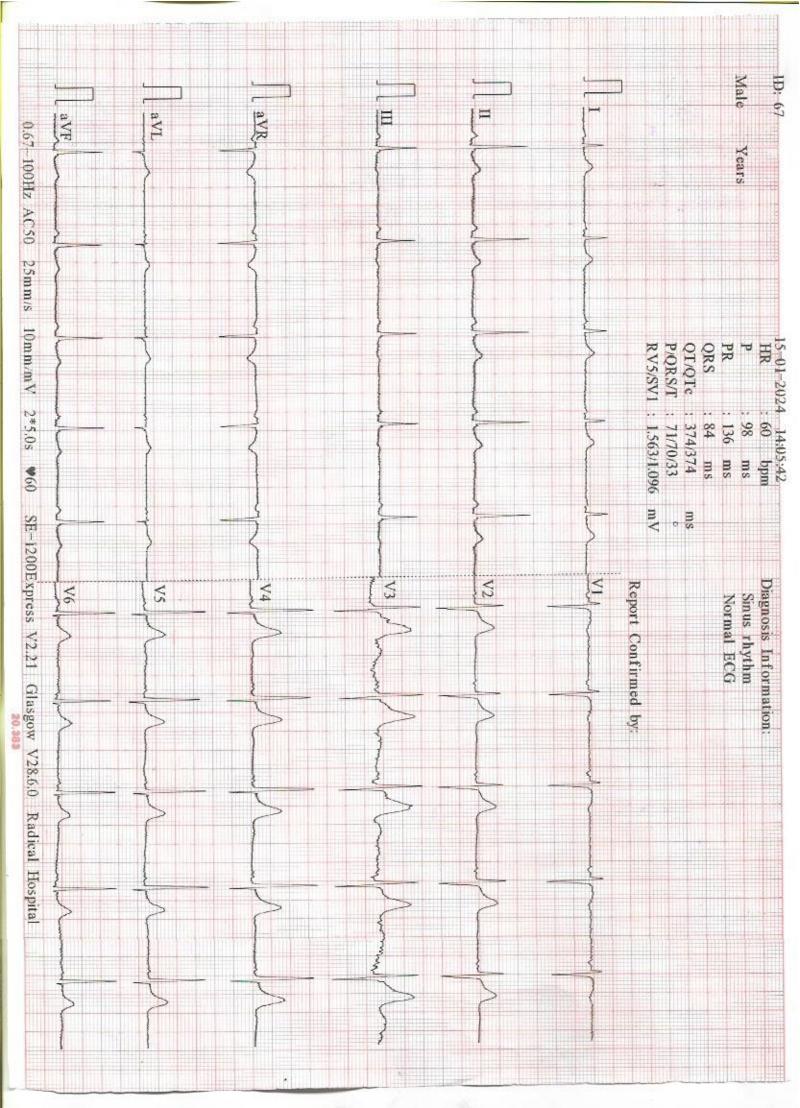

1)1

XI

58

radical\_hospitals@yahoo.com, www.radicalhospital.com



Patient ID	24010253	Voucher No	174
Test Name	USG OF KUB	Delivery Date	15/01/2024
Patient Name	MD GOLAM SAROWAR		1010112021
Age	29Yrs	Sex	Male
Refd. By	Dr. Mir Md. Raihan MBBS,(DU		

#### THANK YOU FOR THE COURTESY OF THIS REFERRAL

RT KIDNEY: - Is normal in size regular in shape and position. Bipolar length -9.0 cm. The cortical echogenicity are normal with clear cortico-medullar differentiation. The cortical thicknesses are normal. The renal sinus shows normal echogenicity and thickness.

P-C systems are not dilated.

LT KIDNEY: - Is normal in size regular in shape and position. Bipolar length -10.3 cm. The cortical echogenicity are normal with clear cortico—medullar differentiation. The cortical thicknesses are normal. The renal sinus shows normal echogenicity and thickness.

P-C systems are not dilated.

URETER: There is no dilatation in both ureter .

URINARY BLADDER: Is well filled. Wall thickness is regular and within normal limit.

No intravesicle lesion is seen

PROSTATE: Normal in size, volume is- 7.2cc regular in shape. Echogenicity is homogenous.

No area of calcification is seen.

COMMENT: Suggestive of study.

Dr. Asma Ahmed MBBS,CMU,DMU

PGT(Gynae &Obs)

Advanced Training on TVS Consultant Sonologist



Bill No	DIA24010253	Received Date	15/01/2024
Patient's Name	MD GOLAM SAROWAR	Treserved Bate	15/01/2024
Patient's Age	28Y 3M 16D	Patient's Sex	Male
Ref. by	Dr. Mir Md. Raihan MBBS,(DU),CC	D(BIRDEM),PGT(Eve),DFM	CDC NO: C/O/9200
Sample	BLOOD	, , , , , , , , , , , , , , , , , , , ,	555 115. Cr0/9200

## BIOCHEMISTRY REPORT

Test Name	Result	Reference Range
Random Blood Sugar (RBS)	5.3 mmol/l	4.2 – 6.4 mmol/l
Serum Bilirubin (Total)	0.51 mg/dl	0.2 - 1.1 mg/dl
Serum AST (SGOT)	20.0 U/L	Up to 37 U/L
Serum ALT (SGPT)	24.0 U/L	Up to 40 U/L
HbA1C	5.0 %	4.2 - 6.7 %

#### REMARKS (IF ANY)

IN VIEW OF THE LIVER FUNCTION TEST RESULT, HIS BLOOD IS FREE FROM TOXIC EFFECT OF CHEMICALS.

Checked By

Medical Technologist, Radical Hospital Ltd. Dr. Sumaiya Khatun MBBS, MD (Microbiology) Associate Professor Dept. of Microbiology East West Medical College and Hospital.





Bill No	DIA24010253	Received Date	15/01/2024
Patient's Name	MD GOLAM SAROWAR	THE SERVED BOTTO	10/01/2024
Patient's Age	28Y 3M 16D	Patient's Sex	Male
Ref. by	Dr. Mir Md. Raihan MBBS,(DU),	CCD(BIRDEM),PGT(Eye),DFM	CDC NO: C/O/9200
Sample	BLOOD	2 177	110110.0000200

### SEROLOGICAL REPORT

Test Name

Result

HBsAg (Method : (ICT)	Negative
HIV 1 & 2 (Method : (ICT)	Negative
VDRL	Non-reactive
BLOOD GROUPING Result	AL MARKET
ABO Blood Group	"O" (+ve)
Rh(D)Factor	Positive

Checked By

Medical Technologist. Radical Hospital Ltd. Dr. Sumaiya Khatun MBBS, MD (Microbiology) Associate Professor Dept. of Microbiology East West Medical College and Hospital.

RADICAL HOSPITAL

radical\_hospitals@yahoo.com, www.radicalhospital.com

Test Name

Bill No	DIA24010253	Received Date	15/01/2024
Patient's Name	MD GOLAM SAROWAR		
Patient's Age	28Y 3M 16D	Patient's Sex	Male
Ref. by	Dr. Mir Md. Raihan MBBS,(DU),CCD(BIRDEN	M),PGT(Eye),DFM	CDC NO: C/O/9200
Sample	URINE		

Result

#### DRUG ABUSE TEST

METHOD: Immunochromatographic Assay (Rapid one Step Test)

Cocaine	Negative	
Morphine	Negative	
Marijuana	Negative	
Barbiturates	Negative	
Amphetamines	Negative	
Phencyclidine	Negative	
Alcohol	Negative	
Benzodiazepines	Negative	
Methadone	Negative	
Propoxyphene	Negative	

Checked By

Medical Technologist. Radical Hospital Ltd. Dr. Sumaiya Khatun
MBBS, MD (Microbiology)
Associate Professor
Dept. of Microbiology
East West Medical College and Hospital.



Bill No	DIA24010253	Pagaine J D J	1 1 1 1 1 1 1 1 1 1 1 1 1 1 1 1 1 1 1 1
Patient's Name	MD GOLAM SAROWAR	Received Date	15/01/2024
Patient's Age	28Y 3M 16D		
		Patient's Sex	Male
Ref. by	Dr. Mir Md. Raihan MBBS,(DU),CCD(	BIRDEM) PGT(Eve) DEM	CDC NO. G/O/DOC
Sample	URINE	or(Lye),Drivi	CDC NO: C/O/9200

### URINE ROUTINE EXAMINATION

# PHYSICAL EXAMINATIONMICROSCOPIC EXAMINATION

Quantity	Sufficient	CELLS / HPF	
Colo	Straw	RBC	Nil
Appearance	Clear	Pus Cells	1-2/HPF
Sediment	Nil	Epithelial	0-1/HPF

## CHEMICAL EXAMINATION CASTS / LPF

Reaction	Acidic	RBC	Nil
Albumin	NIL	WBC	Nil
Sugar	NIL	Epithelial	Nil
Ex.Phosphate	Nil	Granular	Nil
		Hyaline	Nil

### ON REQUESTCRYSTALS & OTHERS

Bile Salt	Not Done	Urates	Nil
Bile Pigment	Not Done	Uric Acid	Nil
Ketones	Not Done	Calcium oxalate	Nil
Urobilinogen	Not Done	Amor. Phos	Nil
B.J. Protein	Not Done	Hippurate crystal	Nil

Checked By

Medical Technologist. Radical Hospital Ltd. Dr. Sumalya Khatun

MBBS, MD (Microbiology)

Associate Professor

Dept. of Microbiology

East West Medical College and Hospital.



## DEPARTMENT OF RADIOLOGY & IMAGING

ID. No. : 24010253 Receive: Print: 15/01/2024

Patient's Name : MD GOLAM SAROWAR

Age : 26 YRS Sex : M

Refd. by : Dr. Mir Md. Raihan MBBS,(DU),CCD(BIRDEM),PGT(Eye),DFM

# **ELECTROCARDIOGRAM (E.C.G) REPORT**

Rate : 60 b/min

Rhythm : Regular

P-Wave : Normal

P-R Interval : Normal

QRS Complex : Normal

ST. Segment : Is electric

T. Wave : Normal

Impression : Findings are within normal limit.

Dr. Debashish Paul

MBBS, MD (Cardiology) Associate Professor

Department of Cardiology

Sylhet Women's Medical College Hospital

This report has been electronically signed

Page 1 of 1



### DEPARTMENT OF RADIOLOGY & IMAGING

ID. No.

24010253

Receive: 15/01/2024

Print: 15/01/2024

Patient's Name

MD GOLAM SAROWAR

Age

28 YRS

Sex

: M

Refd. by

Dr. Mir Md. Raihan MBBS,(DU),CCD(BIRDEM),PGT(Eye),DFM

### X-RAY OF CHEST (DIGITAL)

Diaphragm

Both hemidiaphragm are normal in position.

C-P angles are clear.

Heart

Normal in T.D.

Lung

Lung fields are clear.

Bony thorax

Reveals no abnormality.

Comments

: Normal chest skiagram.

Prof. Dr. Md. Mojibor Rahman

MBBS. DMRD (Radiology & Imaging)
Head of the Department (Radiology &

Head of the Department (Radiology & Imaging) Sylhet Women's Medical College Hospital

### INTERNATIONAL CERTIFICATE OF VACCINATION OR REVACCINATION MD. GOLAM SALOWAL AGAINST CHOLERA 3A 1B-C1019200 Date of birth 17.07.1994 This is to certify that whose signature follows has on the date indicated been vaccinated or revaccinated against Cholera Date Signature and Professional Approved Stamp status of vaccinator DR. MIR. MD. RAIHAN MBBS (DU), DFM, CCD (Birdem), PGT (Ophth) BMDC A-55144, MMC-BGD-016 DG Shipping Bangladesh Approved General Physician Radical Hospitals Limited. DR. 4MR. MD. RAIHAN MBBS (DU), DFM. CCD (Birdem), PGT (Ophth) BMDC A-55144, MMC-BGD-016 35, Shah Makhdun Avenue Uttera, Dhaka DG Shipping Bangladesh Approved General Physician 3 3 15 JAN 702 DR. MIR. MD. RAIHAN MBBS (DU), DFM, CCD (Birdem), PGT (Ophth) BMDC A-55144, MMC-BGD-018 DO Shipp.og Bangladesh Approved General Physician Radical Hospitals Limited. 5 5 6

8

Continued overleaf Suite our erso

8

7