

Date: 22.02.2024

ADD ROLL: 0058

TO WHOM IT MAY CONCERN

THIS IS TO CERTIFY THAT HE **MR K M ABDULLAH BADHON**, AGE-22 YRS, CAME FOR MEDICAL CHECK-UP FROM MAS MARINE ACADEMY ON PHYSICAL EXAMINATION AND SOME RELEVANT INVESTIGATIONS HE IS PHYSICALLY AND MENTALLY FIT TO CONTINUE HIS ACADEMIC LIFE.

THIS IS FOR YOUR KIND INFORMATION AND TAKE NECESSARY ACTION PLEASE.



Dr. Mir Md. Raihan

MBBS, (DU) DFM, CCD (Birdem), PGT (Ophth)

Reg- A55144 BGD-016 (MMC)

DG Shipping Bangladesh Approved

Malaysian Medical Council Approved

General Physician

Radical Hospitals Limited

Id No : 0578 **Date** : 22-Feb-2024 **D.Date** : 22-Feb-2024
Patient's Name : K M ABDULLAH BADHON **Age** : 22Y 3M 24D **Gender** : Male
Specimen : Blood
Doctor Name : Dr. Mir Md. Raihan MBBS,(DU),CCD(BIRDEM),PGT(Eye),DFM-ADD-0058

Haematology Report

(Relevant estimations were carried out by Mythic-One Auto Haematology Analyzer & checked manually)

Parameter Name	Results	Reference Range
Hemoglobin (Hb)	14.8 gm/dl	M:13-18 gm/dl. F:11.5-16.5 gm/dl. Child:10-13 gm/dl.
ESR(Westergreen)	07 mm/1st hr	Infant: (One year):8-10 gm/dl. Male:0-10, F:0-20 mm/1st hr.
Total WBC Count(TC)	8500 /cumm	Adult: 4000 - 11000/cumm. Children: 5,000-15,000/cumm Infant(One Year): 6,000-18,000/cumm
Differential WBC Count (DC)		
Neutrophils	61 %	Child: 25-66 %, Adult: 40-75 %
Lymphocytes	35 %	Child: 52-62 %, Adult: 20-50 %
Monocytes	02 %	Child: 03-07 %, Adult: 02-10 %
Eosinophils	02 %	Child: 01-03 %, Adult: 01-06 %
Basophils	00 %	Adult: 00-01 %
Total Cir. Eosinophils	170 /cumm	50-450/cumm
Total RBC Count	5.02 m/ul	M: 4.5-6.5, F:3.8-5.8 m/ul
HCT/PCV	42 %	M: 40-54%, F:37-47%
MCV	79 fL	76 - 94 fL
MCH	29 pg	27 - 32 pg
MCHC	30 g/dL	29 - 34 g/dL
RDW	11 %	11 - 16 %
PDW	26 fL	35 - 56 fL
Total Platelete Count (PC)	255000 /cumm	150,000-450,000/cumm
MPV	8.2 fL	7.0 - 11.0 fL
PCT	0.1 %	0.1 - 0.4 %
Bleeding Time(BT)	%	10 - 18 %
Cloting Time(CT)	%	0.1- 0.2 %


Checked By
 Medical Technologist


Dr. Sumaiya Khatun
 MBBS,MD(Gold Medalist) (BSMMU)
 Associate Professor
 Dept. Of Microbiology
 East West Medical College & Hospital.

Bill No	DIA24020578	Received Date	22/02/2024
Patient's Name	K M ABDULLAH BADHON		
Patient's Age	22Y 3M 24D	Patient's Sex	Male
Ref. by	Dr. Mir Md. Raihan MBBS,(DU),CCD(BIRDEM),PGT(Eye),DFM	ADD	0058
Sample	BLOOD		

BIOCHEMISTRY REPORT

<u>Test Name</u>	<u>Result</u>	<u>Reference Range</u>
Random Blood Sugar (RBS)	5.9 mmol/l	4.2 – 7.8 mmol/l

REMARKS (IF ANY)

IN VIEW OF THE LIVER FUNCTION TEST RESULT, HIS BLOOD IS FREE FROM TOXIC EFFECT OF CHEMICALS.


  Checked By

Medical Technologist.
 Radical Hospital Ltd.


Dr. Sumaiya Khatun
 MBBS, MD (Microbiology)
 Associate Professor
 Dept. of Microbiology
 East West Medical College and Hospital.

Bill No	DIA24020578	Received Date	22/02/2024
Patient's Name	K M ABDULLAH BADHON		
Patient's Age	22Y 3M 24D	Patient's Sex	Male
Ref. by	Dr. Mir Md. Raihan MBBS,(DU),CCD(BIRDEM),PGT(Eye),DFM	ADD	0058
Sample	BLOOD		

SEROLOGICAL REPORT

<u>Test Name</u>	<u>Result</u>
HBsAg (Method : (ICT)	Negative
HIV 1 & 2 (Method : (ICT)	Negative
VDRL	Non-reactive

Checked By

Medical Technologist.
Radical Hospital Ltd.


Dr. Sumaiya Khatun
MBBS, MD (Microbiology)
Associate Professor
Dept. of Microbiology
East West Medical College and Hospital.

Bill No	DIA24020578	Received Date	22/02/2024
Patient's Name	K M ABDULLAH BADHON		
Patient's Age	22Y 3M 24D	Patient's Sex	Male
Ref. by	Dr. Mir Md. Raihan MBBS,(DU),CCD(BIRDEM),PGT(Eye),DFM	ADD	0058
Sample	URINE		

URINE ROUTINE EXAMINATION

PHYSICAL EXAMINATIONMICROSCOPIC EXAMINATION

Quantity	Sufficient	CELLS / HPF	
Color	Straw	RBC	Nil
Appearance	Clear	Pus Cells	1-2/HPF
Sediment	Nil	Epithelial	0-1/HPF

CHEMICAL EXAMINATION CASTS / LPF

Reaction	Acidic	RBC	Nil
Albumin	Nil	WBC	Nil
Sugar	Nil	Epithelial	Nil
Ex.Phosphate	Nil	Granular	Nil
		Hyaline	Nil

ON REQUESTCRYSTALS & OTHERS

Bile Salt	Not Done	Urates	Nil
Bile Pigment	Not Done	Uric Acid	Nil
Ketones	Not Done	Calcium oxalate	Nil
Urobilinogen	Not Done	Amor. Phos	Nil
B.J. Protein	Not Done	Hippurate crystal	Nil


Checked By

Medical Technologist.
Radical Hospital Ltd.


Dr. Sumaiya Khatun
MBBS, MD (Microbiology)
Associate Professor
Dept. of Microbiology
East West Medical College and Hospital.

Bill No	DIA24020578	Received Date	22/02/2024
Patient's Name	K M ABDULLAH BADHON		
Patient's Age	22Y 3M 24D	Patient's Sex	Male
Ref. by	Dr. Mir Md. Raihan MBBS,(DU),CCD(BIRDEM),PGT(Eye),DFM	ADD	0058
Sample	URINE		

DRUG ABUSE TEST

METHOD: Immunochromato graphic Assay (Rapid one Step Test)

Test Name	Result
-----------	--------

Drug Level of Urine

Cocaine	Negative
Morphine	Negative
Marijuana	Negative
Barbiturates	Negative
Amphetamines	Negative
Phencyclidine	Negative
Alcohol	Negative
Benzodiazepines	Negative
Methadone	Negative
Propoxyphene	Negative

Checked By

Medical Technologist.
Radical Hospital Ltd.


Dr. Sumaiya Khatun
MBBS, MD (Microbiology)
Associate Professor
Dept. of Microbiology
East West Medical College and Hospital.

DEPARTMENT OF RADIOLOGY & IMAGING

ID. No. : 24020578 Receive: 22/02/2024 Print: 22/02/2024
Patient's Name : K M ABDULLAH BADHON
Age : 22 YRS Sex : M
Refd. by : Dr. Mir Md. Raihan MBBS,(DU),CCD(BIRDEM),PGT(Eye),DFM

X-RAY OF CHEST (DIGITAL)

Diaphragm : Both hemidiaphragm are normal in position.
C-P angles are clear.

Heart : Normal in T.D.

Lung : Lung fields are clear.

Bony thorax : Reveals no abnormality.

Comments : Normal chest skiagram.



Prof. Dr. Md. Mojibor Rahman
MBBS, DMRD (Radiology & Imaging)
Head of the Department (Radiology & Imaging)
Sylhet Women's Medical College Hospital

This report has been electronically signed.

Page of 1

ID: 24020574

K M Abdul Wahab Saathar
Male 22 Years

22-02-2024 18:13:06

HR	: 89	bpm
P	: 84	ms
PR	: 160	ms
QRS	: 94	ms
QT/QTc	: 348/424	ms
P/QRS/T	: 56/45/36	°
RV5/SV1	: 2.19/2.16/4	mV

Diagnosis Information:
Sinus rhythm
Normal ECG

Report Confirmed by:



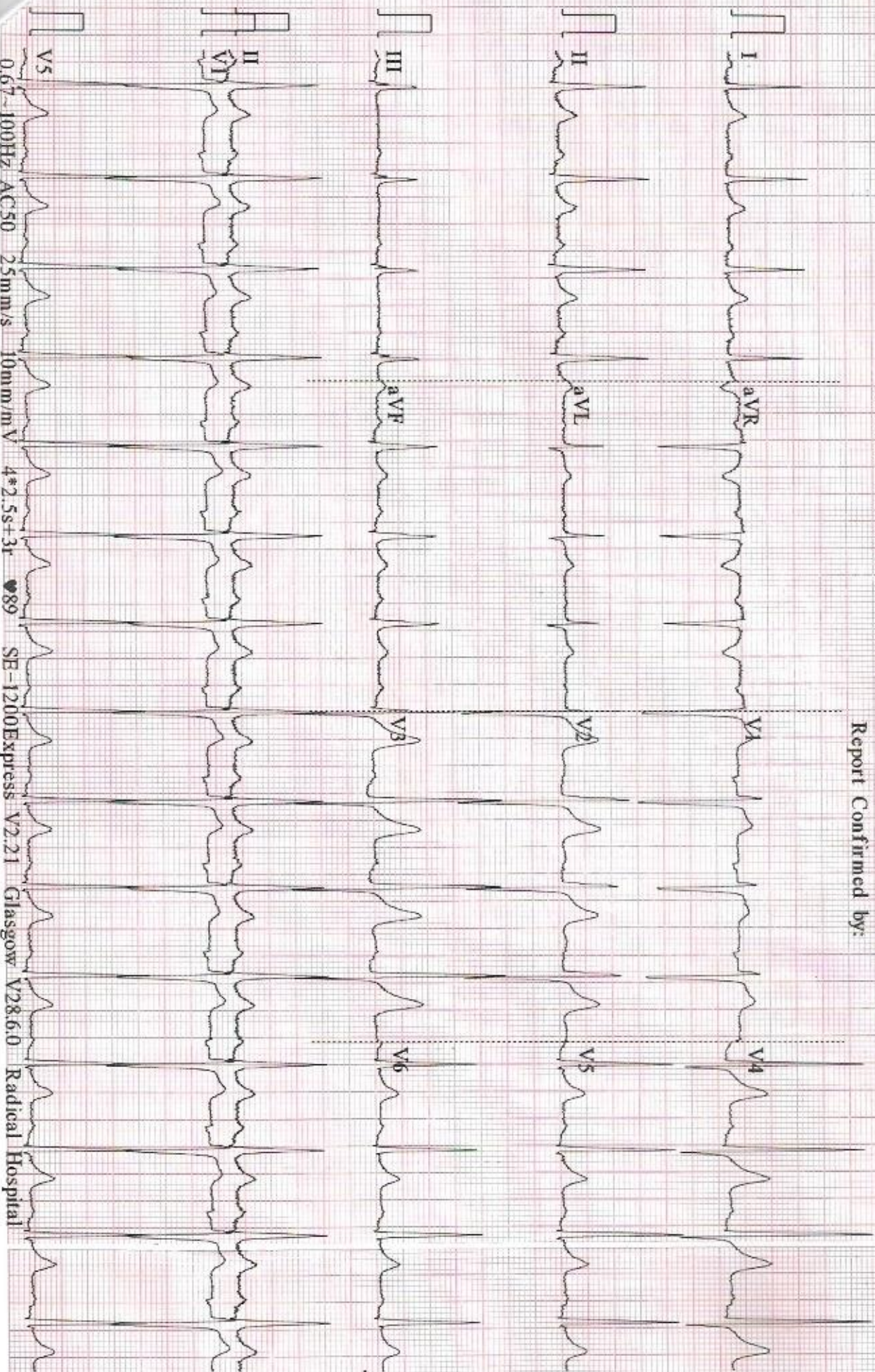

0.67-100Hz AC50 25mm/s 10mm/mV 4*2.5s+3r W89

SE-1200Express V2.21 Glasgow V28.6.0 Radical Hospital

DEPARTMENT OF RADIOLOGY & IMAGING

ID. No. : 24020578 Receive: Print: 22/02/2024
Patient's Name : K M ABDULLAH BADHON
Age : 22 YRS Sex : M
Refd. by : Dr. Mir Md. Raihan MBBS,(DU),CCD(BIRDEM),PGT(Eye),DFM

ELECTROCARDIOGRAM (E.C.G) REPORT

Rate : 89 b/min
Rhythm : Regular
P-Wave : Normal
P-R Interval : Normal
QRS Complex : Normal
ST. Segment : Is electric
T. Wave : Normal

Impression : Findings are within normal limit.



Dr. Debashish Paul
MBBS, MD (Cardiology)
Associate Professor
Department of Cardiology
Sylhet Women's Medical College Hospital

This report has been electronically signed

Page 1 of 1