

Id No : 0299 **Date** : 12-Feb-2024 **D.Date** : 12-Feb-2024
Patient's Name : MD REZAUL KABIR CHOWDHURY **Age** : 31Y 1M 11D **Gender** : Male
Specimen : Blood
Doctor Name : Dr. Mir Md. Raihan MBBS,(DU),CCD(BIRDEM),PGT(Eye),DFM-C/O/8073

Haematology Report

(Relevant estimations were carried out by Mythic-One Auto Haematology Analyzer & checked manually)

Parameter Name	Results	Reference Range
Hemoglobin (Hb)	15.0 gm/dl	M:13-18 gm/dl, F:11.5-16.5 gm/dl. Child:10-13 gm/dl.
ESR(Westergreen)	04 mm/1st hr	Infant: (One year):8-10 gm/dl. Male:0-10, F:0-20 mm/1st hr.
Total WBC Count(TC)	9500 /cumm	Adult: 4000 - 11000/cumm. Children: 5,000-15,000/cumm Infant(One Year): 6,000-18,000/cumm
Differential WBC Count (DC)		
Neutrophils	65 %	Child: 25-66 %, Adult: 40-75 %
Lymphocytes	30 %	Child: 52-62 %, Adult: 20-50 %
Monocytes	04 %	Child: 03-07 %, Adult: 02-10 %
Eosinophils	01 %	Child: 01-03 %, Adult: 01-06 %
Basophils	00 %	Adult: 00-01 %
Total Cir. Eosinophils	95 /cumm	50-450/cumm
Total RBC Count	5.01 m/ul	M: 4.5-6.5, F:3.8-5.8 m/ul
HCT/PCV	42 %	M: 40-54%, F:37-47%
MCV	78 fL	76 - 94 fL
MCH	29 pg	27 - 32 pg
MCHC	31 g/dL	29 - 34 g/dL
RDW	12 %	11 - 16 %
PDW	34 fL	35 - 56 fL
Total Platelete Count (PC)	240000 /cumm	150,000-450,000/cumm
MPV	10.0 fL	7.0 - 11.0 fL
PCT	0.1 %	0.1 - 0.5 %
Bleeding Time(BT)	%	10 - 18 %
Cloting Time(CT)	%	0.1- 0.2 %

Checked By
Medical Technologist


Dr. Sumaiya Khatun
MBBS,MD(Gold Medalist) (BSMMU)
Associate Professor
Dept. Of Microbiology
East West Medical College & Hospital.

Bill No	DIA24020299	Received Date	12/02/2024
Patient's Name	MD REZAUL KABIR CHOWDHURY		
Patient's Age	31Y 1M 11D	Patient's Sex	Male
Ref. by	Dr. Mir Md. Raihan MBBS,(DU),CCD(BIRDEM),PGT(Eye),DFM	CDC NO	C/O/8073
Sample	BLOOD		

BIOCHEMISTRY REPORT

<u>Test Name</u>	<u>Result</u>	<u>Reference Range</u>
Random Blood Sugar (RBS)	5.3 mmol/l	4.2 – 6.4 mmol/l
Serum Bilirubin (Total)	0.6 mg/dl	0.2 - 1.1 mg/dl
Serum AST (SGOT)	28.0 U/L	Up to 37 U/L
HbA1C	5.2 %	4.2 - 6.7 %

REMARKS (IF ANY)

IN VIEW OF THE LIVER FUNCTION TEST RESULT, HIS BLOOD IS FREE FROM TOXIC EFFECT OF CHEMICALS.


Checked By

Medical Technologist,
Radical Hospital Ltd.



Dr. Sumaiya Khatun
MBBS, MD (Microbiology)
Associate Professor
Dept. of Microbiology
East West Medical College and Hospital.

Bill No	DIA24020299	Received Date	12/02/2024
Patient's Name	MD REZAUL KABIR CHOWDHURY		
Patient's Age	31Y 1M 11D	Patient's Sex	Male
Ref. by	Dr. Mir Md. Raihan MBBS,(DU),CCD(BIRDEM),PGT(Eye),DFM	CDC NO	C/O/8073
Sample	BLOOD		

SEROLOGICAL REPORT

<u>Test Name</u>	<u>Result</u>
HBsAg (Method : (ICT)	Negative
HIV 1 & 2 (Method : (ICT)	Negative
VDRL	Non-reactive

Checked By

Medical Technologist,
Radical Hospital Ltd.

Dr. Sumaiya Khatun

MBBS, MD (Microbiology)

Associate Professor

Dept. of Microbiology

East West Medical College and Hospital.

Bill No	DIA24020299	Received Date	12/02/2024
Patient's Name	MD REZAUL KABIR CHOWDHURY		
Patient's Age	31Y 1M 11D	Patient's Sex	Male
Ref. by	Dr. Mir Md. Raihan MBBS,(DU),CCD(BIRDEM),PGT(Eye),DFM	CDC NO	C/O/8073
Sample	Urine		

URINE ROUTINE EXAMINATION

PHYSICAL EXAMINATIONMICROSCOPIC EXAMINATION

Quantity	Sufficient	CELLS / HPF	
Color	Straw	RBC	Nil
Appearance	Clear	Pus Cells	1-2/HPF
Sediment	Nil	Epithelial	1-3/HPF

CHEMICAL EXAMINATION CASTS / LPF

Reaction	Acidic	RBC	Nil
Albumin	Nil	WBC	Nil
Sugar	Nil	Epithelial	Nil
Ex.Phosphate	Nil	Granular	Nil
		Hyaline	Nil

ON REQUESTCRYSTALS & OTHERS

Bile Salt	Not Done	Urates	Nil
Bile Pigment	Not Done	Uric Acid	Nil
Ketones	Not Done	Calcium oxalate	Nil
Urobilinogen	Not Done	Amor. Phos	Nil
B.J. Protein	Not Done	Hippurate crystal	Nil

Checked By

Medical Technologist.
Radical Hospital Ltd.

Dr. Sumaiya Khatun

MBBS, MD (Microbiology)

Associate Professor

Dept. of Microbiology

East West Medical College and Hospital.

Bill No	DIA24020299	Received Date	12/02/2024
Patient's Name	MD REZAUL KABIR CHOWDHURY		
Patient's Age	31Y 1M 11D	Patient's Sex	Male
Ref. by	Dr. Mir Md. Raihan MBBS, (DU), CCD(BIRDEM), PGT(Eye), DFM	CDC NO	C/O/8073
Sample	Urine		

DRUG ABUSE TEST

METHOD: Immunochromato graphic Assay (Rapid one Step Test)

Test Name	Result
-----------	--------

Drug Level of Urine

Cocaine	Negative
Morphine	Negative
Marijuana	Negative
Barbiturates	Negative
Amphetamines	Negative
Phencyclidine	Negative
Alcohol	Negative
Benzodiazepines	Negative
Methadone	Negative
Propoxyphene	Negative

Checked By

Medical Technologist.
Radical Hospital Ltd.

Dr. Sumaiya Khatun
MBBS, MD (Microbiology)
Associate Professor
Dept. of Microbiology
East West Medical College and Hospital.



REF:	SUMMIT LNG	DATE: 12/02/2024
------	------------	------------------

M/S. HAQUE & SONS LTD.
RUMMANA HAQUE TOWER
1267/A, GOSHAIL DANGA
AGRABAD C/A, CHITTAGONG.

EYE EXAMINATION REPORT

NAME:	MD REZAUL KABIR CHOWDHURY	RANK: 4 TH OFF	CDC NO: C/O/8073
-------	---------------------------	---------------------------	------------------

VISUAL ACUITY:

RIGHT

LEFT

UNAIDED

6/6

6/6

AIDED

COLOUR VISION:

NORMAL / BLIND

OPINION

: UNFIT / FIT FOR EMPLOYMENT ON BOARD

Dr. Mir Md. Raihan
MBBS, PGT (Ophthalmology)
Assistant Registrar (EX)
East west Medical College & Hospital

ID: 125
 12-02-2024 10:44:01
 Male 32 Years
 12-02-2024 10:44:01

HR : 95 bpm
 P : 78 ms
 PR : 136 ms
 QRS : 88 ms
 QT/QTc : 346/435 ms
 P/QRS/T : 55/65/29 °
 RV5/SV1 : 1.31/0.822 mV

Diagnosis Information:
 Sinus rhythm
 Normal ECG

Report Confirmed by:



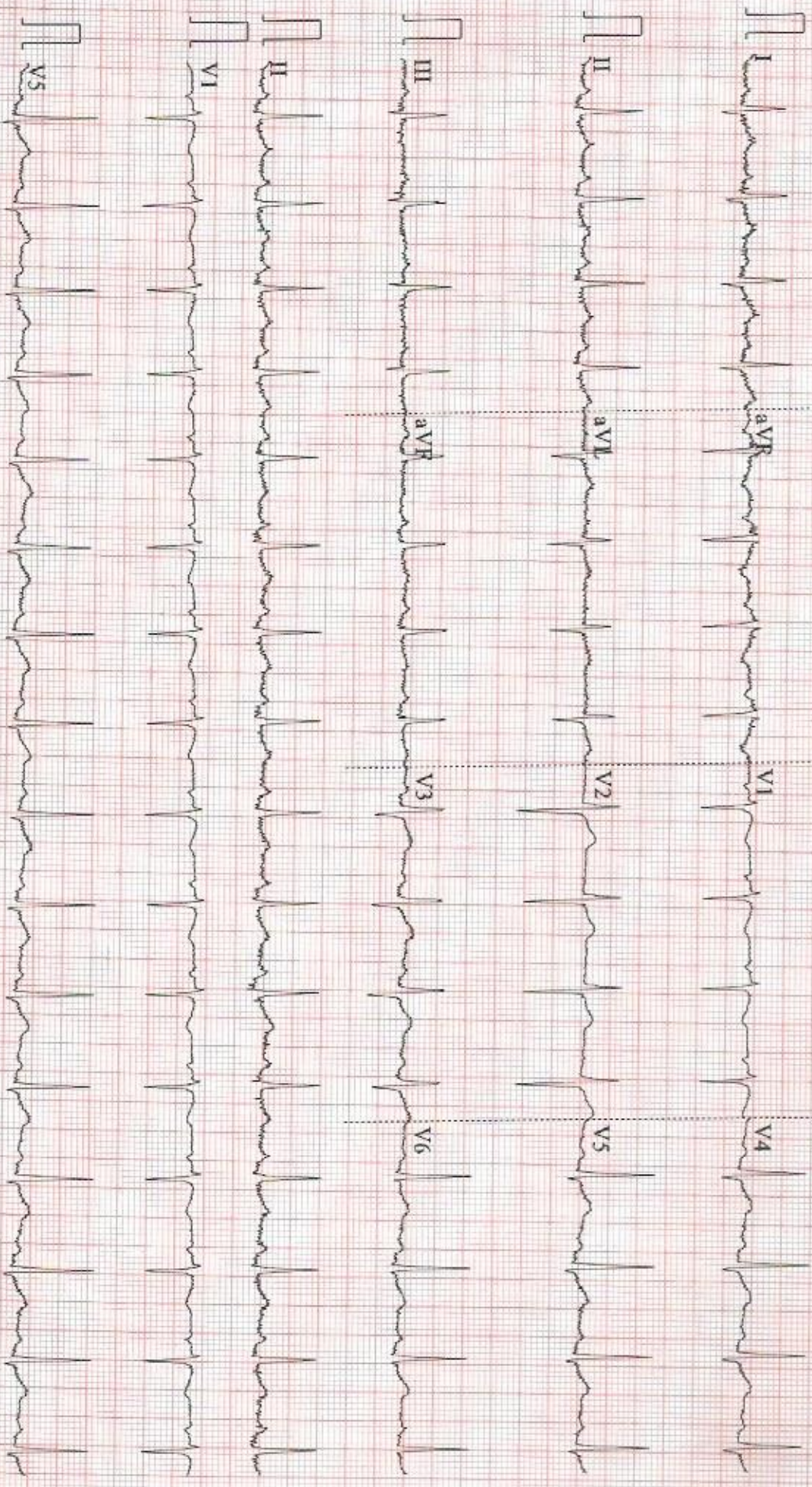

0.67~100Hz AC50 25mm/s 10mm/mV 4*2.5s+3r 95 SE-1200Express V2.21 Glasgow V28.6.0 Radical Hospital

20.363

DEPARTMENT OF RADIOLOGY & IMAGING

ID. No. : 24020299 Receive: 12/02/2024 Print: 12/02/2024
Patient's Name : MD REZAUL KABIR CHOWDHURY
Age : 31 YRS Sex : M
Refd. by : Dr. Mir Md. Raihan MBBS,(DU),CCD(BIRDEM),PGT(Eye),DFM

X-RAY OF CHEST (DIGITAL)

Diaphragm : Both hemidiaphragm are normal in position.
C-P angles are clear.

Heart : Normal in T.D.

Lung : Lung fields are clear.

Bony thorax : Reveals no abnormality.

Comments : Normal chest skiagram.



Prof. Dr. Md. Mojibor Rahman
MBBS. DMRD (Radiology & Imaging)
Head of the Department (Radiology & Imaging)
Sylhet Women's Medical College Hospital

This report has been electronically signed.

Page of 1

Bill No	DIA24020299	Received Date	12/02/2024
Patient's Name	MD REZAUL KABIR CHOWDHURY	Delivery Date	22/02/2024
Patient's Age	31Y 1M 11D	Patient's Sex	Male
Ref. by	Dr. Mir Md. Raihan MBBS,(DU),CCD(BIRDEM),PGT(Eye),DFM CDC NO:C/O/8073		
Sample	BLOOD		

QuantiFERON-TB Gold (TB-IGRA)TEST REPORT

Investigation	Result
QuantiFERON -TB Gold(TB-IGRA)	Negative

Method : ELISA

Interpretation:

1. In this sample positive control (P) is 536.3, Negative control (N) is 7.20, Patient value (T) is 7.37 pg/ml. Result calculation are done according to WANTAI TB –IGRA test protocol.
2. This assay can not be differentiate between latent infection and active tuberculosis.
3. False negative may be obtained if sample is taken prior to development of immune response.
4. Negative result does not preclude the possibility of mycobacterium tuberculosis infection.

-----End of Report -----

Checked By



Medical Technologist
Radical Hospitals Ltd.


Dr. Sumaiya Khatun
MBBS, MD (Microbiology)
Associate Professor
Dept. of Microbiology
East West Medical College and Hospital