

DATE: 23/02/2024

Ref No: 251

TO WHOM IT MAY CONCERN

THIS IS TO CERTIFY THAT HE IS MIR ABDULLAH KHAN PATHAN, AGE 59+ YEARS MALE, CDC NO: C/O/1327, PASSPORT NO: A06980023, SEAMAN CAME TO ME FOR MEDICAL CHECK-UP. ON PHYSICAL EXAMINATION AND ON RELEVANT INVESTIGATIONS HE IS MEDICALLY FIT TO CONTINUE SHIP JOB.

THIS IS FOR YOUR KIND INFORMATION AND TAKE NECESSARY ACTION PLEASE.



DR. MIR MD. RAIHAN

MBBS (DU), Reg. No. A-55144 (BMDC)

Reg. No. BGD-016 (MMC)

DG Shipping Approved (BD)

General Physician

Radical Hospitals Limited



Id No : 0574 **Date** : 22-Feb-2024 **D.Date** : 22-Feb-2024
Patient's Name : ABDULLAH KHAN PATHAN **Age** : 59Y 6M 29D **Gender** : Male
Specimen : Blood
Doctor Name : Dr. Mir Md. Raihan MBBS,(DU),CCD(BIRDEM),PGT(Eye),DFM-C/O/1327

Haematology Report

(Relevant estimations were carried out by Mythic-One Auto Haematology Analyzer & checked manually)

Parameter Name	Results	Reference Range
Hemoglobin (Hb)	14.1 gm/dl	M:13-18 gm/dl. F:11.5-16.5 gm/dl. Child:10-13 gm/dl.
ESR(Westergreen)	06 mm/1st hr	Infant: (One year):8-10 gm/dl. Male:0-10, F:0-20 mm/1st hr.
Total WBC Count(TC)	8000 /cumm	Adult: 4000 - 11000/cumm. Children: 5,000-15,000/cumm Infant(One Year): 6,000-18,000/cumm
Differential WBC Count (DC)		
Neutrophils	65 %	Child: 25-66 %, Adult: 40-75 %
Lymphocytes	32 %	Child: 52-62 %, Adult: 20-50 %
Monocytes	02 %	Child: 03-07 %, Adult: 02-10 %
Eosinophils	01 %	Child: 01-03 %, Adult: 01-06 %
Basophils	00 %	Adult: 00-01 %
Total Cir. Eosinophils	80 /cumm	50-450/cumm
Total RBC Count	5.02 m/ul	M: 4.5-6.5, F:3.8-5.8 m/ul
HCT/PCV	42 %	M: 40-54%, F:37-47%
MCV	79 fL	76 - 94 fL
MCH	29 pg	27 - 32 pg
MCHC	30 g/dL	29 - 34 g/dL
RDW	11 %	11 - 16 %
PDW	26 fL	35 - 56 fL
Total Platelete Count (PC)	260000 /cumm	150,000-450,000/cumm
MPV	8.2 fL	7.0 - 11.0 fL
PCT	0.1 %	0.1 - 0.4 %
Bleeding Time(BT)	%	10 - 18 %
Cloting Time(CT)	%	0.1- 0.2 %

Checked By
Medical Technologist

Dr. Sumaiya Khatun
MBBS,MD(Gold Medalist) (BSMMU)
Associate Professor
Dept. Of Microbiology
East West Medical College & Hospital.

Bill No	DIA24020574	Received Date	22/02/2024
Patient's Name	ABDULLAH KHAN PATHAN		
Patient's Age	59Y 6M 29D	Patient's Sex	Male
Ref. by	Dr. Mir Md. Raihan MBBS,(DU),CCD(BIRDEM),PGT(Eye),DFM	CDC NO	C/O/ 1327
Sample	BLOOD		

BIOCHEMISTRY REPORT

Test Name	Result	Reference Range
Serum Creatinine	0.8 mg/dl	0.3 - 1.3 mg/dl
Random Blood Sugar (RBS)	5.8 mmol/l	4.2 - 6.4 mmol/l
HbA1C	4.9 %	4.0- 6.0 %
Lipid profile		
Serum Cholesterol	154 mg/dl	up to 200 mg/dl
Serum HDL- Cholesterol	42 mg/dl	>35 mg/dl
Serum Triglyceride	145 mg/dl	up to 220 mg/dl
Serum LDL- Cholesterol	83.0 mg/dl	<130 mg/dl

REMARKS (IF ANY)

IN VIEW OF THE LIVER FUNCTION TEST RESULT, HIS BLOOD IS FREE FROM TOXIC EFFECT OF CHEMICALS.

Checked By


Medical Technologist,
 Radical Hospital Ltd.

Dr. Sumaiya Khatun

  MBBS, MD (Microbiology)
 Associate Professor
 Dept. of Microbiology
 East West Medical College and Hospital.

Bill No	DIA24020574	Received Date	22/02/2024
Patient's Name	ABDULLAH KHAN PATHAN		
Patient's Age	59Y 6M 29D	Patient's Sex	Male
Ref. by	Dr. Mir Md. Raihan MBBS,(DU),CCD(BIRDEM),PGT(Eye),DFM	CDC NO	C/O/ 1327
Sample	BLOOD		

SEROLOGICAL REPORT

Test Name

Result

HBS Ag (Method : (ICT)	Negative
------------------------	----------




Checked By

Medical Technologist.
Radical Hospital Ltd.


Dr. Sumaiya Khatun
MBBS, MD (Microbiology)
Associate Professor
Dept. of Microbiology
East West Medical College and Hospital.

Bill No	DIA24020574	Received Date	22/02/2024
Patient's Name	ABDULLAH KHAN PATHAN		
Patient's Age	59Y 6M 29D	Patient's Sex	Male
Ref. by	Dr. Mir Md. Raihan MBBS,(DU),CCD(BIRDEM),PGT(Eye),DFM	CDC NO	C/O/ 1327
Sample	URINE		

URINE ROUTINE EXAMINATION

PHYSICAL EXAMINATIONMICROSCOPIC EXAMINATION

Quantity	Sufficient	CELLS / HPF	
Color	Straw	RBC	Nil
Appearance	Clear	Pus Cells	1-2/HPF
Sediment	Nil	Epithelial	0-1/HPF

CHEMICAL EXAMINATION CASTS / LPF

Reaction	Acidic	RBC	Nil
Albumin	Nil	WBC	Nil
Sugar	Nil	Epithelial	Nil
Ex.Phosphate	Nil	Granular	Nil
		Hyaline	Nil

ON REQUESTCRYSTALS & OTHERS

Bile Salt	Not Done	Urates	Nil
Bile Pigment	Not Done	Uric Acid	Nil
Ketones	Not Done	Calcium oxalate	Nil
Urobilinogen	Not Done	Amor. Phos	Nil
B.J. Protein	Not Done	Hippurate crystal	Nil


Checked By

Medical Technologist.
Radical Hospital Ltd.


Dr. Sumaiya Khatun
MBBS, MD (Microbiology)
Associate Professor
Dept. of Microbiology
East West Medical College and Hospital.



DEPARTMENT OF RADIOLOGY & IMAGING

ID. No. : 24020574 Receive: Print: 22/02/2024
Patient's Name : **ABDULLAH KHAN PATHAN**
Age : 59 YRS Sex : M
Refd. by : Dr. Mir Md. Raihan MBBS,(DU),CCD(BIRDEM),PGT(Eye),DFM

ELECTROCARDIOGRAM (E.C.G) REPORT

Rate : 68 b/min
Rhythm : Regular
P-Wave : Normal
P-R Interval : Normal
QRS Complex : Normal
ST. Segment : Is electric
T. Wave : Normal

Impression : Findings are within normal limit.

Dr. Debashish Paul
MBBS, MD (Cardiology)
Associate Professor
Department of Cardiology
Sylhet Women's Medical College Hospital

ID: 24020574
Abdullah Khan Pathan
Male 59 Years

22-02-2024 15:37:28

HR	: 68	bpm
P	: 116	ms
PR	: 144	ms
QRS	: 92	ms
QT/QTc	: 416/443	ms
P/QRS/T	: 48/60/58	°
RV5/SV1	: 1.904/0.857	mV

Diagnosis Information:
Sinus rhythm
Normal ECG

Report Confirmed by:



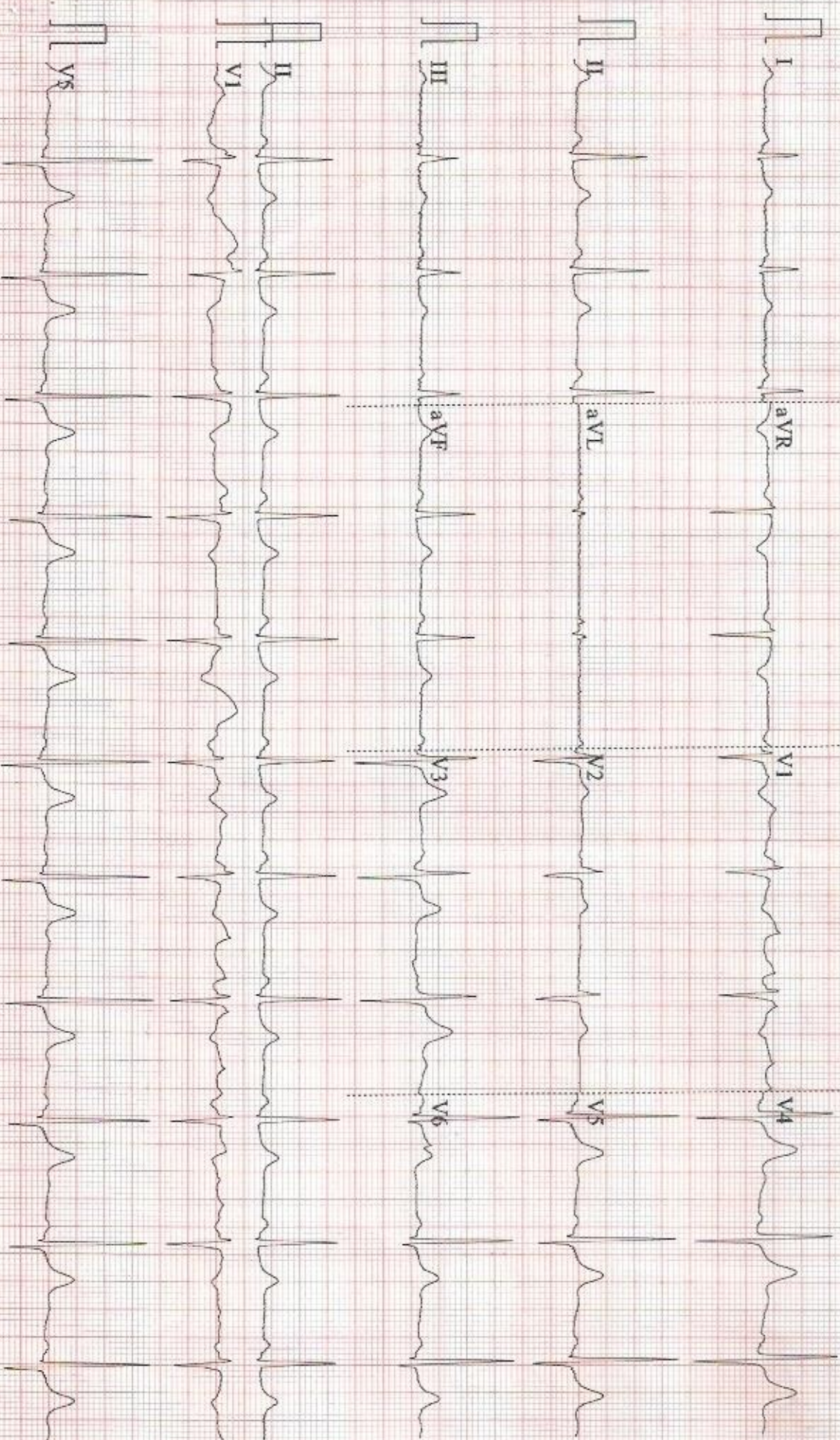

DEPARTMENT OF RADIOLOGY & IMAGING

ID. No.	: 24020574	Receive: 22/02/2024	Print: 22/02/2024
Patient's Name	: ABDULLAH KHAN PATHAN		
Age	: 59 YRS	Sex	: M
Refd. by	: Dr. Mir Md. Raihan MBBS,(DU),CCD(BIRDEM),PGT(Eye),DFM		

X-RAY OF CHEST (DIGITAL)

Diaphragm : Both hemidiaphragm are normal in position.
C-P angles are clear.

Heart : Normal in T.D.

Lung : Lung fields are clear.

Bony thorax : Reveals no abnormality.

Comments : Normal chest skiagram.



Prof. Dr. Md. Mojibor Rahman
 MBBS, DMRD (Radiology & Imaging)
 Head of the Department (Radiology & Imaging)
 Sylhet Women's Medical College Hospital

Optical Advice

M.R. No. 12791

Patient's Name: Abdullah Khan Pathan

Date: 22.2.24
Age: 59 ☒ Male ☐ Female

	OD (RE)					OS (LE)				
	SPH	CYL	AXIS	V/A	PRISM	SPH	CYL	AXIS	V/A	PRISM
DV	+0.25	1.25	180	6/6	/	+0.25	1.50	170	6/6	/
NV	+2.75	1.25	180	N6	/	+2.75	1.50	170	N6	/

Dist PD RE: 33 LE: 33 Near PD RE: 31 LE: 31
 Lens: ☐ Glass ☒ Plastic ☐ White ☐ Tint ☐ Photochromic ☒ AR Coat ☐ Blue Coat
 Multifocal: ☐ PAL ☒ Kryptop ☐ Executive ☐ Univis-D
 Instructions: ☐ Distance only ☐ NV only ☒ Constant wear ☐ Vocational use


Ophthalmologist

“ছোট চোখের বৃহৎ দান, সময় থাকতে চোখ বাঁচান”

রোগী দেখার সময়ঃ শুক্রবার ব্যতিত প্রতিদিন সকাল ৯.০০ থেকে বিকাল ৫.০০টা পর্যন্ত

সমস্যা হলে/.....দিনা
পরে দেখাতে আসবেন।


Dr. Md. Abu Ayub Khan
MBBS (DMC), FCPS (Eye), MCPS (Eye)
BMDC No. A-78953
Consultant & Phaco Surgeon
GUK Eye Hospital, Uttara, Dhaka

“ছোট চোখের বৃহৎ দান, সময় থাকতে চোখ বাঁচান”

IBN SINA D. LAB & CONSULTATION CENTER, UTTARA

TREADMILL STRESS TEST

ISO 9001:2015 Certified



Page 1

I.D. No	: U75883	Received date	: 22 Feb 2024	Printed date	: 22 Feb 2024 09:13PM
Name of Pt.	: ABDULLAH KHAN PATHAN	Age	: 59 y(s)	Sex	: Male
Ref. By	: RADICAL HOSPITAL LTD				
Ref. By	: ETT				

Total Exercise Time	: 07:29 Min	Max.HR attained	: 166 Bpm.
% of max. pred. HR	: 103 %	Max. Pred HR	: 161 Bpm.
Maximum BP	: 140/90 mmhg.	Max. work load attained	: 10.10 METS
Indication	: Screening for IHD.		
Risk Factors	: Nil		
Reason for Termina.	: Fatigue & attainment of THR.		
Test Profile	: BRUCE		
Symptoms	: Fatigue.		

Summary Result ⇒ NEGATIVE

Comments:

- ☐ ABDULLAH KHAN PATHAN performed stress test in Bruce protocol for the evaluation of IHD (angina pectoris).
- ☐ Exercise capacity was good.
- ☐ Inotropic and chronotropic responses were normal.
- ☐ Stress test was terminated because of fatigue & attainment of THR.
- ☐ ECG at rest shows no abnormality.
- ☐ ECG during exercise & recovery shows no significant ST depression.

Conclusion: Stress test is **NEGATIVE** for ECG evidence of provokable myocardial ischaemia.



Dr. Md. Aminur Razzaque

MBBS, MD (Cardiology) NICVD,

Assistant Professor (Cardiology), NICVD

Advance training on Echocardiography JROP (India)

Consultant, IBN SINA D.Lab & Consultation center, Uttara.