

Bill No	DIA24040361	Received Date	18/04/2024
Patient's Name	FAISAL AHMED		
Patient's Age	37Y 6M 22D	Patient's Sex	Male
Ref. by	Dr. Mir Md. Raihan MBBS,(DU),CCD(BIRDEM),PGT(Eye),DFM	CDC NO	C/O/10477
Sample	BLOOD		

BIOCHEMISTRY REPORT

Test Name	Result	Reference Range
Fasting Blood Sugar (FBS)	5.2 mmol/l	4.2 – 6.4 mmol/l
HbA1C	5.0%	<6.5 %
Serum Creatinine	1.00 mg/dl	0.3 - 1.3 mg/dl
Total Protein	6.7 g/dl	6.3-7.9 g/dl
Serum (BUN)	20 mg/dl	7-23 mg/dl
Lipid profile		
Serum Cholesterol	169mg/dl	up to 200 mg/dl
Serum HDL- Cholesterol	42 mg/dl	35-55 mg/dl
Serum Triglyceride	182 mg/dl	50 - 150 mg/dl
Serum LDL- Cholesterol	90 mg/dl	<130 mg/dl

REMARKS (IF ANY)

IN VIEW OF THE LIVER FUNCTION TEST RESULT, HIS BLOOD IS FREE FROM TOXIC EFFECT OF CHEMICALS.

Checked By

Medical Technologist
Radical Hospitals Ltd.


Dr. Sunaiya Khatun
MBBS, MD (Microbiology)
Associate Professor
Dept. of Microbiology
East West Medical College and Hospital



Bill No	DIA24040361	Received Date	18/04/2024
Patient's Name	FAISAL AHMED		
Patient's Age	37Y 6M 22D	Patient's Sex	Male
Ref. by	Dr. Mir Md. Raihan MBBS, (DU), CCD(BIRDEM), PGT(Eye), DFM	CDC NO	C/O/10477
Sample	BLOOD		

SEROLOGICAL REPORT

Test Name

Result

HBs Ag (Method : ICT)	Negative
HCV (Method : ICT)	Negative
HAV (Method : ICT)	Negative

BLOOD GROUPING Result

ABO Blood Group	"O" (+ve)
Rh(D) Factor	Positive

Checked By

Medical Technologist.
Radical Hospital Ltd.

Dr. Sumaiya Khatun

MBBS, MD (Microbiology)

Associate Professor

Dept. of Microbiology

East West Medical College and Hospital.

Bill No	DIA24040361	Received Date	18/04/2024
Patient's Name	FAISAL AHMED		
Patient's Age	37Y 6M 22D	Patient's Sex	Male
Ref. by	Dr. Mir Md. Raihan MBBS,(DU),CCD(BIRDEM),PGT(Eye),DFM	CDC NO	C/O/10477
Sample	BLOOD		

CHEMICAL TEST**TEST NAME****RESULTS**

CARCINOGENIC	NORMAL
ISOCYANATE	NORMAL
VINYL ACETATE	NORMAL
EPICHLOROHYDRIN	NORMAL
PHENOLS CRESOLS	NORMAL

Checked By


Medical Technologist
Radical Hospitals Ltd.

Dr. Supriya Khatun
MBBS, MD (Microbiology)
Associate Professor
Dept. of Microbiology

East West Medical College and Hospital

Bill No	DIA24040361	Received Date	18/04/2024
Patient's Name	FAISAL AHMED		
Patient's Age	37Y 6M 22D	Patient's Sex	Male
Ref. by	Dr. Mir Md. Raihan MBBS,(DU),CCD(BIRDEM),PGT(Eye),DFM	CDC NO	C/O/10477
Sample	STOOL		

STOOL ANALYSIS

Physical Examination:

Color : Brown
 Consistency : Soft
 Worm : Nil
 Mucus : Nil
 Blood : Nil

Chemical Examination:

Reaction : Acid
 Occult Blood Test (OBT) : Not done
 Reducing Substance (RS) : Not done

Microscopic Examination:

Ova	: Not found	Mucus flakes	: Nil
Cyst	: Not found	Cyst of Giardia	: Not found
Protozoa (Trophozoite)	: Not found	Macrophage	: Not found
Larva	: Not found	Fat Globules	: Nil
Epithelial Cell	: 1-2	Vegetable Cell	: Nil
Pus Cell	: 0-1	Starch	: Nil
RBC	: Nil	Muscle fibre	: Nil

Checked By


  Medical Technologist
 Radical Hospitals Ltd.


  Dr. Sunaiya Khatun
 MBBS, MD (Microbiology)
 Associate Professor
 Dept. of Microbiology

East West Medical College and Hospital

Patient's Name	: FAISAL AHMED	Date	: 18/04/2024
Age	: 38 Yrs	CDC NO:	C/O/10477
Sex	: Male		
Referred by	: Dr. Mir Md. Raihan - MBBS, (DU), DFM		

Psychometric Test

Test Name	Remarks
1.APTITUDE TEST	
Numerical Reasoning test	Poor / Good / very good / excellent
Verbal Reasoning test	Poor / Good / very good / excellent
Inductive reasoning test	Poor / Good / very good / excellent
Diagrammatic Reasoning test	Poor / Good / very good / excellent
Logical Reasoning test.	Poor / Good / very good / excellent
Error checking test	Poor / Good / very good / excellent
2.Skill Test	Poor / Good / very good / excellent
3.Personality Test	INFJ / ENFJ / ISFJ / ENTP / ESFJ / ESFP
4.Watson Glaser test(Critical Thinking Test)	
Arguments	Poor / Good / very good / excellent
Assumptions	Poor / Good / very good / excellent
Deductions	Poor / Good / very good / excellent
Interpreting Information's	Poor / Good / very good / excellent
Inferences	Poor / Good / very good / excellent
5.Situational Judgment Test.	Poor / Good / very good / excellent
Poor: <6 Good: 6-7 very good: 7-8 excellent: 8-10	

COMMENTS: HE IS MENTALLY FIT FOR SHIP JOB


Dr. Mir Md. Raihan

MBBS (DU), DFM, CCD (Birdem), PGT (ophth)
 Reg- A55144 BGD-016(MMC)
 DG Shipping Bangladesh Approved
 Malaysian Medical Council Approved
 General Physician
 Radical Hospitals Limited

Patient ID	24040361	Test Date	18/04/2024		
Patient Name	FAISAL AHMED	Age	38 YRS	Sex	Male
Ref. By	Dr. Mir Md. Raihan MBBS (DU),DFM				

BMI REPORT

Body Mass Index = $\frac{\text{Weight in kg}}{(\text{Height in Meter})^2}$

$$= \frac{69 \text{ kg}}{(1.68)^2}$$

$$= 24.4$$

BMI Categories

- ❖ Under Weight in = <18.5
- ❖ Normal Weight= 18.5 - 24.9
- ❖ Over Weight=25 - 29.9
- ❖ Obeshyz = BMI of 30 or greater.

RADICAL
HOSPITAL
 LIMITED



Dr. Mir Md. Raihan

MBBS (DU,) CCD (Birdem), PGT (ophth)
 Reg- A55144 BGD-016(MMC)
 DG Shipping Bangladesh Approved
 Malaysian Medical Council Approved
 General Physician
 Radical Hospitals Limited

ID: 24020579

Radical Hospital
Female 38 Years

18-04-2024 12:56:15

HR	: 75	bpm
P	: 100	ms
PR	: 118	ms
QRS	: 90	ms
QT/QTc	: 358/400	ms
P/QRS/T	: 24/56/35	°
RV5/SV1	: 1.904/1.202	mV

Diagnosis Information:
Sinus rhythm
Normal ECG

Report Confirmed by:



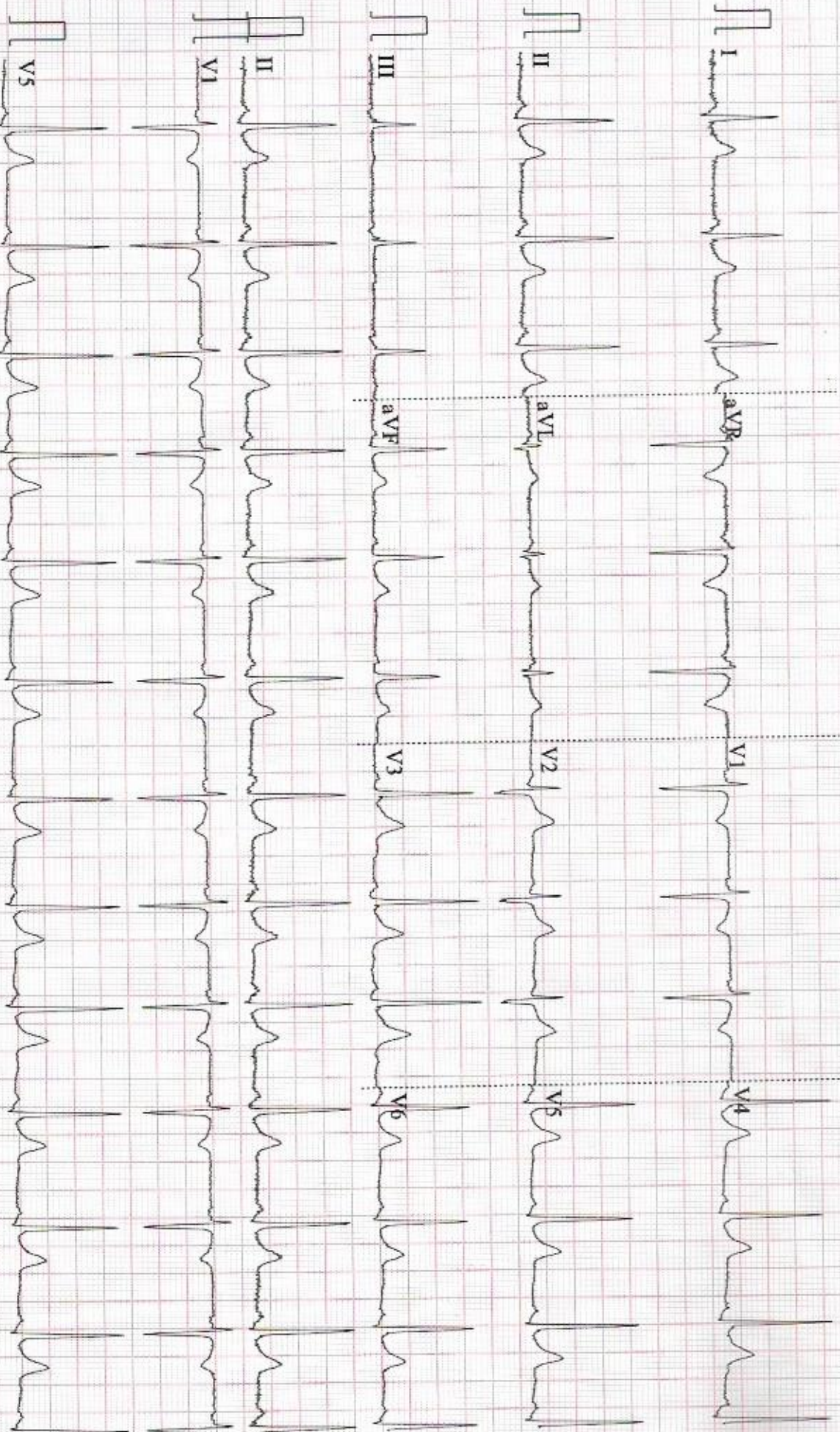

0.67-100Hz AC50 25mm/s 10mm/mV 4*2.5s+3r 75 SE-1200Express V2.21 Glasgow V28.6.0 Radical Hospital

DEPARTMENT OF RADIOLOGY & IMAGING

ID. No. : 24040361 Receive: Print: 18/04/2024
Patient's Name : FAISAL AHMED
Age : 38 YRS Sex : M
Refd. by : Dr. Mir Md. Raihan MBBS,(DU),CCD(BIRDEM),PGT(Eye),DFM

ELECTROCARDIOGRAM (E.C.G) REPORT

Rate : 75 b/min
Rhythm : Regular
P-Wave : Normal
P-R Interval : Normal
QRS Complex : Normal
ST. Segment : Is electric
T. Wave : Normal

Impression : Findings are within normal limit.



Dr. Debashish Paul
MBBS, MD (Cardiology)
Associate Professor
Department of Cardiology
Sylhet Women's Medical College Hospital

Patient's Name	:	FAISAL AHMED	ID NO	:	24040361
Age	:	38 Yrs	Date	:	18/04/2024
Sex	:	Male			
Referred by	:	Dr. Mir Md. Raihan MBBS,(DU),CCD (BIRDEM),PGT(Eye),DFM			

Dental Examination Reports

On Examination

- | | | |
|-----------------------------|---|--------|
| 1. Dental Caries | : | Absent |
| 2. Calculus | : | Absent |
| 3. Missing | : | Absent |
| 4. Gum Condition | : | Normal |
| 5. Filling | : | No |
| 6. Root Canal Treatment | : | No |
| 7. Any Bridge/Denture/Crown | : | No |
| 8. Oral Hygiene | : | Normal |

Comments : Normal


Dr. Mir Md. Raihan

MBBS (DU), DFM, CCD (Birdem), PGT(opth)
 Reg- A55144 BGD-016(MMC)
 DG Shipping Bangladesh Approved
 Malaysian Medical Council Approved
 General Physician
 Radical Hospitals Limited

Patient's Name	: FAISAL AHMED	ID NO	: 24040361
Age	: 38 Yrs	Date	: 18/04/2024
Sex	: Male		
Referred by	: Dr. Mir Md. Raihan MBBS,(DU), DFM		
Nature of Specimen	:		

PULMONARY FUNCTION TEST (SPIROMETRY)

FVC = 6
FEV = 5
FEV/FVC = 80%

Comments: Normal Lung Function

**Dr. Mir Md. Raihan**

MBBS (DU) CCD(Birdem),PGT (ophth)
Reg- A55144 BGD-016(MMC)
DG Shipping Bangladesh Approved
Malaysian Medical Council Approved
General Physician
Radical Hospitals Limited