

DATE: 02.04.2024

ADD ROLL: 02316

TO WHOM IT MAY CONCERN

THIS IS TO CERTIFY THAT HE **MR. TANVIR AHAMED SIDDIKI**, AGE-21 YRS, CAME FOR MEDICAL CHECK-UP FROM INTERNATIONAL MARITIME ACADEMY (IMA). ON PHYSICAL EXAMINATION AND SOME RELEVANT INVESTIGATIONS HE IS PHYSICALLY AND MENTALLY FIT TO CONTINUE HIS ACADEMIC LIFE.

THIS IS FOR YOUR KIND INFORMATION AND TAKE NECESSARY ACTION PLEASE.



Dr. Mir Md. Raihan

MBBS, (DU) DFM, CCD (Birdem), PGT (Ophth)

Reg- A55144 BGD-016 (MMC)

DG Shipping Bangladesh Approved

Malaysian Medical Council Approved

General Physician

Radical Hospitals Limited

ID NO : 24040033

Patient's Name : TANVIR AHMED SIDDIKI

Ref. By : Dr. Mir Md. Raihan MBBS,(DU),CCD(BIRDEM),PGT(Eye),DMF -ROLL- 2316

Specimen : Blood

Date : 02/04/2024

Age : 20Y 4M 2D

Sex : Male

(Relevant estimations were carried out by KT-44 Haematology Analyzer with checked manually)

HAEMATOLOGY REPORT

Parameter	Results	Reference Values	Histogram
Haemoglobin(Hb)	14.6	g/dl	M:12-16, F:10-14.0 g/dl
ESR(Westergren)	06	mm/1st hr	M:0-10, F:0-20 mm/1st hr
TOTAL WBC COUNT	8,400	/cumm	4,000 - 11,000 /cumm
<u>DIFFERENTIAL COUNT</u>			
Neutrophils	70	%	(40 - 75)%
Lymphocytes	22	%	(20-45)%
Monocytes	05	%	(2-10)%
Eosinophils	03	%	(1-6)%
Basophil	00	%	0-1 %
TOTAL CIR. EOSINOPHIL COUNT	252	/cumm	40 - 450 /cumm
TOTAL PLATELET COUNT(PC)	275,000	/cumm	1,50,000-4,50,000 /cumm
MPV	12.3	fL	7.0 -11.0 fL
PDW-CV	17	%	10 - 18 %
PCT	0.34	%	0.10 - 0.28
P-LCR	41.5	%	9.00 - 45.00%
P-LCC	114	$\times 10^3/\mu\text{L}$	13 - 129 $\times 10^3/\mu\text{L}$
RBC COUNT	5.4	m/μL	M: 4.5-6.5, F: 3.8-5.8 m/ μL
HCT/PCV	47.9	%	M: 40-54%, F: 37-47%
MCV	88.6	fL	76-94 fL
MCH	27	pg	27-32 pg
MCHC	30.5	g/dL	29-34 g/dL
RDW SD	54	fL	30.0-57.0 fL
RDW CV	18.6	%	10-16%



Checked By...
 Medical Technologist.
 Radical Hospital Ltd.
 Uttara, Dhaka.

Dr. Sumaiya Khatun
 MBBS,MD (Gold Medilist) (BSMMU)
 Associate Professor
 Dept.Of Microbiology
 East West Medical College & Hospital.



Bill No	DIA24040033	Received Date	04/02/2024
Patient's Name	TANVIR AHMED SIDDIKI		
Patient's Age	20Y 4M 2D	Patient's Sex	Male
Ref. by	Dr. Mir Md. Raihan MBBS,(DU),CCD(BIRDEM),PGT(Eye),DFM	ROLL	2316
Sample	BLOOD		

BIOCHEMISTRY REPORT

Test Name	Result	Reference Range
Random Blood Sugar (RBS)	5.5 mmol/L	4.2 – 6.4 mmol/L
Serum Creatinine	0.81 mg/dl	0.3 - 1.3 mg/dl
Serum Bilirubin (Total)	0.53 mg/dl	0.2 - 1.1 mg/dl
Serum AST (SGOT)	18.0 U/L	Up to 37 U/L
HbA1C	5.0 %	4.0- 6.0 %

REMARKS (IF ANY)

IN VIEW OF THE LIVER FUNCTION TEST RESULT, HIS BLOOD IS FREE FROM TOXIC EFFECT OF CHEMICALS.

Checked By

Medical Technologist.
Radical Hospital Ltd.

Dr. Sumaiya Khatun
MBBS, MD (Microbiology)
Associate Professor
Dept. of Microbiology
East West Medical College and Hospital.



Bill No	DIA24040033	Received Date	04/02/2024
Patient's Name	TANVIR AHMED SIDDIKI		
Patient's Age	20Y 4M 2D	Patient's Sex	Male
Ref. by	Dr. Mir Md. Raihan MBBS,(DU),CCD(BIRDEM),PGT(Eye),DFM	ROLL	2316
Sample	BLOOD		

Test Name

Result

HBs Ag (Method : (ICT)	Negative
HIV 1 & 2 (Method : (ICT)	Negative
VDRL	Non-reactive
TB (M.T.)	Negative

Checked By

Medical Technologist.
Radical Hospital Ltd.

Dr. Sumaiya Khatun
MBBS, MD (Microbiology)
Associate Professor
Dept. of Microbiology
East West Medical College and Hospital.

Bill No	DIA24040033	Received Date	04/02/2024
Patient's Name	TANVIR AHMED SIDDIKI		
Patient's Age	20Y 4M 2D	Patient's Sex	Male
Ref. by	Dr. Mir Md. Raihan MBBS,(DU),CCD(BIRDEM),PGT(Eye),DFM	ROLL	2316
Sample	URINE		

URINE ROUTINE EXAMINATION

PHYSICAL EXAMINATIONMICROSCOPIC EXAMINATION

Quantity	Sufficient	CELLS / HPF	
Color	Straw	RBC	Nil
Appearance	Clear	Pus Cells	0-1/HPF
Sediment	Nil	Epithelial	1-2/HPF

CHEMICAL EXAMINATION CASTS / LPF

Reaction	Acidic	RBC	Nil
Albumin	Nil	WBC	Nil
Sugar	Nil	Epithelial	Nil
Ex.Phosphate	Nil	Granular	Nil
		Hyaline	Nil

ON REQUEST CRYSTALS & OTHERS

Bile Salt	Not Done	Urates	Nil
Bile Pigment	Not Done	Uric Acid	Nil
Ketones	Not Done	Calcium oxalate	Nil
Urobilinogen	Not Done	Amor. Phos	Nil
B.J. Protein	Not Done	Hippurate crystal	Nil

Checked By

Medical Technologist,
Radical Hospital Ltd.



Dr. Sumaiya Khatun
MBBS, MD (Microbiology)
Associate Professor
Dept. of Microbiology
East West Medical College and Hospital.

Bill No	DIA24040033	Received Date	04/02/2024
Patient's Name	TANVIR AHMED SIDDIKI		
Patient's Age	20Y 4M 2D	Patient's Sex	Male
Ref. by	Dr. Mir Md. Raihan MBBS,(DU),CCD(BIRDEM),PGT(Eye),DFM	ROLL	2316
Sample	URINE		

DRUG ABUSE TEST

METHOD: Immunochromato graphic Assay (Rapid one Step Test)

Test Name	Result
-----------	--------

Drug Level of Urine

Cocaine	Negative
Morphine	Negative
Marijuana	Negative
Barbiturates	Negative
Amphetamines	Negative
Phencyclidine	Negative
Alcohol	Negative
Benzodiazepines	Negative
Methadone	Negative
Propoxyphene	Negative

Checked By



Medical Technologist.
Radical Hospital Ltd.



Dr. Sumaiya Khatun

MBBS, MD (Microbiology)

Associate Professor

Dept. of Microbiology

East West Medical College and Hospital.

DEPARTMENT OF RADIOLOGY & IMAGING

ID. No. : 24040033 Receive: 02/04/2024 Print: 02/04/2024
Patient's Name : **TANVIR AHAMED SIDDIKI**
Age : 21 YRS Sex : M
Refd. by : Dr. Mir Md. Raihan MBBS,(DU),CCD(BIRDEM),PGT(Eye),DFM

X-RAY OF CHEST (DIGITAL)

Diaphragm : Both hemidiaphragm are normal in position.
C-P angles are clear.

Heart : Normal in T.D.

Lung : Lung fields are clear.

Bony thorax : Reveals no abnormality.

Comments : Normal chest skiagram.



Prof. Dr. Md. Mojibor Rahman
MBBS, DMRD (Radiology & Imaging)
Head of the Department (Radiology & Imaging)
Sylhet Women's Medical College Hospital

ID: 24020579

Tamim Ahmed
Male 22 Years *Siddique*

02-04-2024 15:46:21

HR : 90 bpm
P : 100 ms
PR : 146 ms
QRS : 84 ms
QT/QTc : 352/431 ms
P/QRS/T : 74/66/47 °
RV5/SV1 : 1.44/0.973 mV

Diagnosis Information:

Sinus rhythm
Normal ECG

Report Confirmed by:



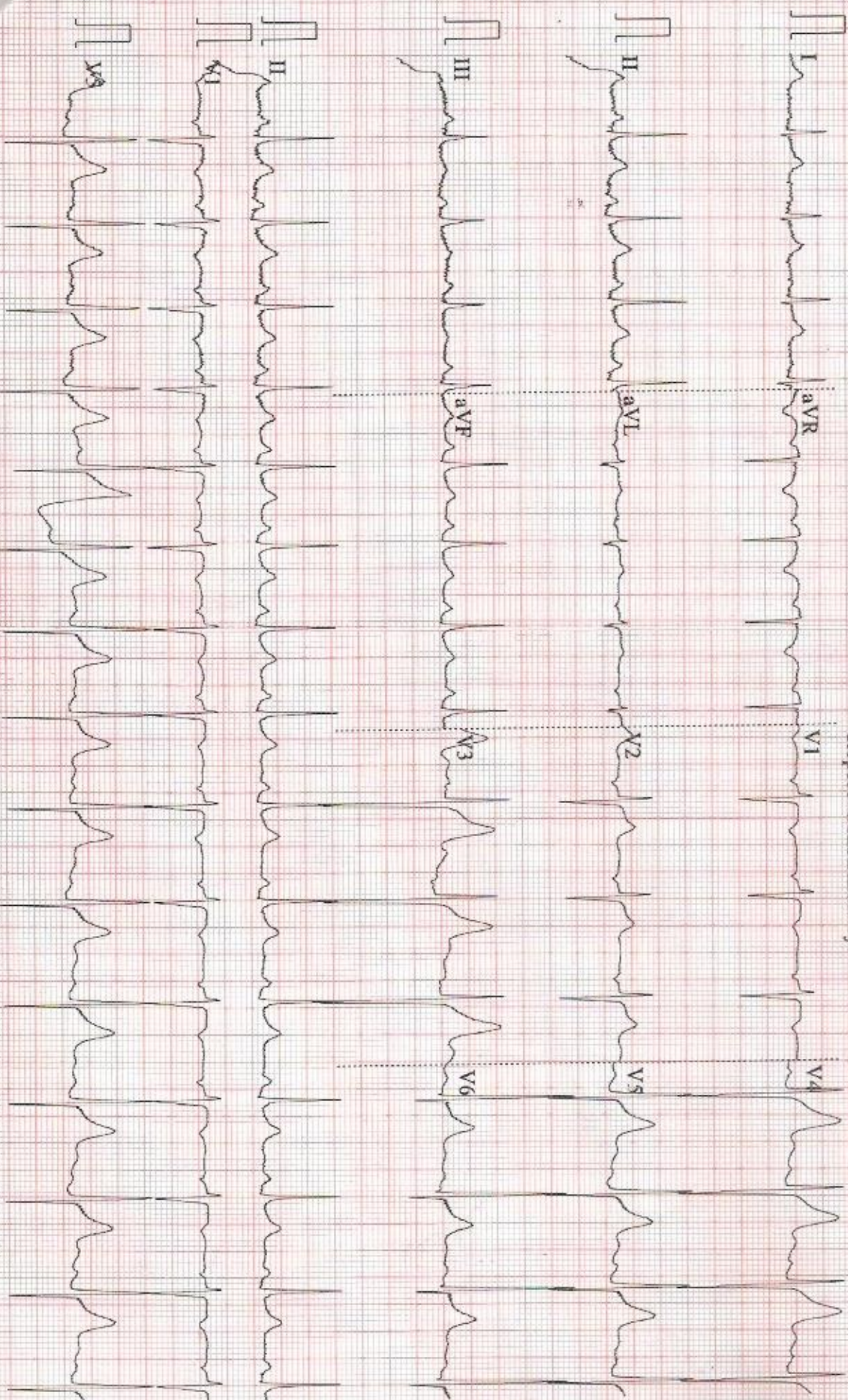

DEPARTMENT OF RADIOLOGY & IMAGING

ID. No. : 24040033 Receive: Print: 02/04/2024
Patient's Name : TANVIR AHAMED SIDDIKI
Age : 21 YRS Sex : M
Refd. by : Dr. Mir Md. Raihan MBBS,(DU),CCD(BIRDEM),PGT(Eye),DFM

ELECTROCARDIOGRAM (E.C.G) REPORT

Rate : 90 b/min

Rhythm : Regular

P-Wave : Normal

P-R Interval : Normal

QRS Complex : Normal

ST. Segment : Is electric

T. Wave : Normal

Impression : Findings are within normal limit.



Dr. Debashish Paul

MBBS, MD (Cardiology)

Associate Professor

Department of Cardiology

Sylhet Women's Medical College Hospital

This report has been electronically signed

Page 1 of 1