

DATE: 01.04.2024

ADD ROLL: 05196

TO WHOM IT MAY CONCERN

THIS IS TO CERTIFY THAT HE **MR. MD TANJIN ROBAYET ROHAN**, AGE-20 YRS, CAME FOR MEDICAL CHECK-UP FROM INTERNATIONAL MARITIME ACADEMY (IMA). ON PHYSICAL EXAMINATION AND SOME RELEVANT INVESTIGATIONS HE IS PHYSICALLY AND MENTALLY FIT TO CONTINUE HIS ACADEMIC LIFE.

THIS IS FOR YOUR KIND INFORMATION AND TAKE NECESSARY ACTION PLEASE.



Dr. Mir Md. Raihan

MBBS, (DU) DFM, CCD (Birdem), PGT (Ophth)

Reg- A55144 BGD-016 (MMC)

DG Shipping Bangladesh Approved

Malaysian Medical Council Approved

General Physician

Radical Hospitals Limited

ID NO : 24040014

Date : 01/04/2024

Patient's Name : MD.TANJIN ROBAYET ROHAN

Age : 20Y

Ref. By : DR.MIR MD.RAIHAN MBBS,(DU),CCD(BIRDEM),PGT(EYE),DFM-05196

Sex : Male

Specimen : Blood

(Relevant estimations were carried out by KT-44 Haematology Analyzer with checked manually)

HAEMATOLOGY REPORT

Parameter	Results	Reference Values	Histogram
Haemoglobin(Hb)	16.4	g/dl	M:12-16, F:10-14.0 g/dl
ESR(Westergren)	05	mm/1st hr	M:0-10, F:0-20 mm/1st hr
TOTAL WBC COUNT	7,300	/cumm	4,000 - 11,000 /cumm
<u>DIFFERENTIAL COUNT</u>			
Neutrophils	69	%	(40 - 75)%
Lymphocytes	23	%	(20-45)%
Monocytes	05	%	(2-10)%
Eosinophils	03	%	(1-6)%
Basophil	00	%	0-1 %
TOTAL CIR. EOSIONOPHIL COUNT	219	/cumm	40 - 450 /cumm
TOTAL PLATELET COUNT(PC)	380,000	/cumm	1,50,000-4,50,000 /cumm
MPV	9.6	fL	7.0 -11.0 fL
PDW-CV	16.3	%	10 - 18 %
PCT	0.37	%	0.10 - 0.28
P-LCR	24.6	%	9.00 - 45.00%
P-LCC	94	$\times 10^3/\mu\text{L}$	13 - 129 $\times 10^3/\mu\text{L}$
RBC COUNT	5.82	m/ul	M: 4.5-6.5, F: 3.8-5.8 m/ul
HCT/PCV	53.2	%	M: 40-54%, F: 37-47%
MCV	91.4	fL	76-94 fL
MCH	28.1	pg	27-32 pg
MCHC	30.8	g/dL	29-34 g/dL
RDW SD	50	fL	30.0-57.0 fL
RDW CV	16.5	%	10-16%



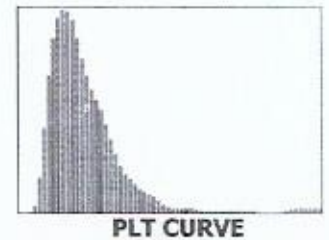

Checked By.....
Medical Technologist.
Radical Hospital Ltd.
Uttara,Dhaka.

Dr. Sumaiya Khatun
MBBS,MD (Gold Medilist) (BSMMU)
Associate Professor
Dept.Of Microbiology
East West Medical College & Hospital.

Bill No	DIA24040014	Received Date	01/04/2024
Patient's Name	MD TANJIN ROBAYET ROHAN		
Patient's Age	20Y 00M 0D	Patient's Sex	Male
Ref. by	Dr. Mir Md. Raihan MBBS,(DU),CCD(BIRDEM),PGT(Eye),DFM	AD ROLL	05196
Sample	BLOOD		

BIOCHEMISTRY REPORT

Test Name	Result	Reference Range
HbA1C	5.0 %	4.0- 6.0 %
Random Blood Sugar (RBS)	5.1 mmol/L	4.2 – 6.4 mmol/L
Serum Creatinine	0.86 mg/dl	0.3 - 1.3 mg/dl
Serum Bilirubin (Total)	0.49 mg/dl	0.2 - 1.1 mg/dl
Serum AST (SGOT)	20.0 U/L	Up to 37 U/L

REMARKS (IF ANY)

IN VIEW OF THE LIVER FUNCTION TEST RESULT, HIS BLOOD IS FREE FROM TOXIC EFFECT OF CHEMICALS.

Checked By

Medical Technologist.
Radical Hospital Ltd.

Dr. Sumaiya Khatun
MBBS, MD (Microbiology)
Associate Professor
Dept. of Microbiology
East West Medical College and Hospital.

radical_hospitals@yahoo.com, www.radicalhospital.com

Bill No	DIA24040014	Received Date	01/04/2024
Patient's Name	MD TANJIN ROBAYET ROHAN		
Patient's Age	20Y 00M 0D	Patient's Sex	Male
Ref. by	Dr. Mir Md. Raihan MBBS,(DU),CCD(BIRDEM),PGT(Eye),DFM	AD ROLL	05196
Sample	BLOOD		

SEROLOGICAL REPORTTest NameResult

HBs Ag (Method : (ICT)	Negative
HIV 1 & 2 (Method : (ICT)	Negative
VDRL	Non-reactive
TB (M.T.)	Negative

Checked By

Medical Technologist,
Radical Hospital Ltd.

Dr. Sumaiya Khatun
MBBS, MD (Microbiology)
Associate Professor
Dept. of Microbiology
East West Medical College and Hospital.

Bill No	DIA24040014	Received Date	01/04/2024
Patient's Name	MD TANJIN ROBAYET ROHAN		
Patient's Age	20Y 00M 0D	Patient's Sex	Male
Ref. by	Dr. Mir Md. Raihan MBBS,(DU),CCD(BIRDEM),PGT(Eye),DFM	AD ROLL	05196
Sample	URINE		

URINE ROUTINE EXAMINATION

PHYSICAL EXAMINATIONMICROSCOPIC EXAMINATION

Quantity	Sufficient	CELLS / HPF	
Color	Straw	RBC	Nil
Appearance	Clear	Pus Cells	1-2/HPF
Sediment	Nil	Epithelial	0-1/HPF

CHEMICAL EXAMINATION CASTS / LPF

Reaction	Acidic	RBC	Nil
Albumin	Nil	WBC	Nil
Sugar	Nil	Epithelial	Nil
Ex.Phosphate	Nil	Granular	Nil
		Hyaline	Nil

ON REQUESTCRYSTALS & OTHERS

Bile Salt	Not Done	Urates	Nil
Bile Pigment	Not Done	Uric Acid	Nil
Ketones	Not Done	Calcium oxalate	Nil
Urobilinogen	Not Done	Amor. Phos	Nil
B.J. Protein	Not Done	Hippurate crystal	Nil

Checked By

Medical Technologist,
Radical Hospital Ltd.

Dr. Sumaiya Khatun

MBBS, MD (Microbiology)

Associate Professor

Dept. of Microbiology

East West Medical College and Hospital.



Bill No	DIA24040014	Received Date	01/04/2024
Patient's Name	MD TANJIN ROBAYET ROHAN		
Patient's Age	20Y 00M 0D	Patient's Sex	Male
Ref. by	Dr. Mir Md. Raihan MBBS,(DU),CCD(BIRDEM),PGT(Eye),DFM	AD ROLL	05196
Sample	URINE		

DRUG ABUSE TEST

METHOD: Immunochromato graphic Assay (Rapid one Step Test)

Test Name	Result
-----------	--------

Drug Level of Urine

Cocaine	Negative
Morphine	Negative
Marijuana	Negative
Barbiturates	Negative
Amphetamines	Negative
Phencyclidine	Negative
Alcohol	Negative
Benzodiazepines	Negative
Methadone	Negative
Propoxyphene	Negative

Checked By

Medical Technologist,
Radical Hospital Ltd.

Dr. Sumaiya Khatun
MBBS, MD (Microbiology)
Associate Professor
Dept. of Microbiology
East West Medical College and Hospital.

DEPARTMENT OF RADIOLOGY & IMAGING

Id No. : 24040014 **Print :** 01/04/24 04:48 PM
Name : Md Tanjin Robayet Rohan
Age : 20Y 0M 0D **Sex:** Male
Refd. by : Dr. Mir Md. Raihan MBBS,(DU),CCD(BIRDEM),PGT(Eye),DFM

X-RAY CHEST PA VIEW

Findings:

position and outline of the trachea is normal.
both hemidiaphragms are normal in position, contour and definition.
area just below the diaphragm are normal.
heart is normal in transverse diameter.
roots of the great vessels are normal.
both lung fields are normal.
density, position and shape of the hila are normal.
no hilar lymphadenopathy is noted.
no mediastinal displacement is seen.
bony areas appear insignificant.
ask for a review for suspected bony evaluation.
soft tissue of the chest cage showed no abnormality.

IMPRESSION: No significant abnormality noted.

Dr. Bari

Dr. Md. Razibul Bari

Asst. Professor & Ex-Head Department of Radiology & Imaging, SSKMC
MBBS (SBMC, Dhaka University), BCS (27th), M. Phil (Radiology & Imaging)
(BSMMU)

PhD, University of Tokyo, Japan. (Student ID 41-167337)

Advanced training in CT&MRI (04 Years)(University of Tokyo)

BMDC Reg.No: A-41925, Mobile: 01711-115355

Male
20 Years
Rohan

HR : 87 bpm
P : 82 ms
PR : 122 ms
QRS : 88 ms
QT/QTc : 344/414 ms
P/QRS/T : 75/81/53 °
RV5/SV1 : 1.895/1.020 mV

Diagnosis Information:

Sinus rhythm
Possible left atrial abnormality
Borderline ECG

Report Confirmed by:



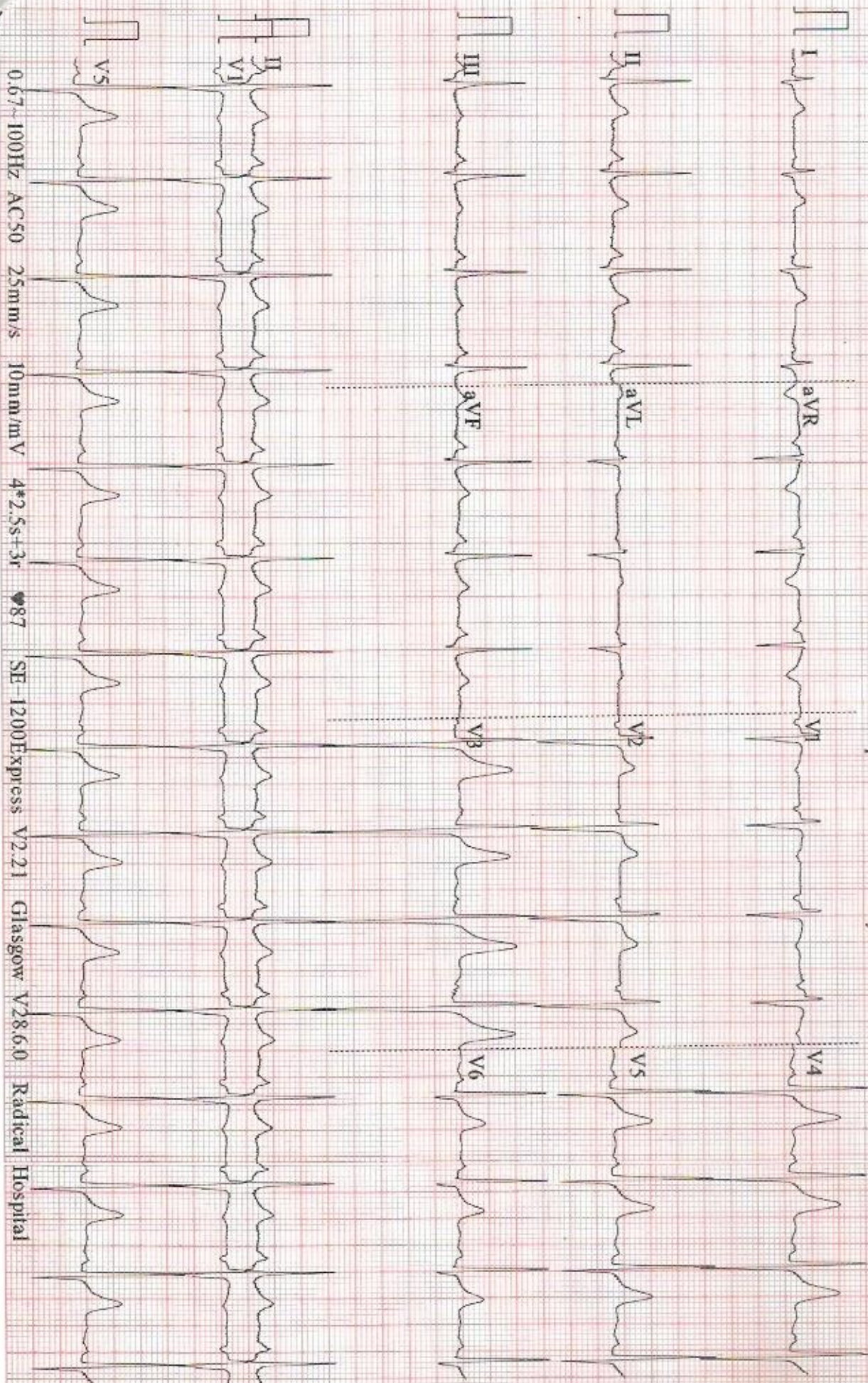

DEPARTMENT OF RADIOLOGY & IMAGING

Id No. : 24040014 Print : 01/04/24 05:26 PM
Name : Md Tanjin Robayet Rohan
Age : 20Y 0M 0D Sex: Male
Refd. by : Dr. Mir Md. Raihan MBBS,(DU),CCD(BIRDEM),PGT(Eye),DFM

ELECTROCARDIOGRAM (E.C.G) REPORT

Rate : 85 b/min
Rhythm : Regular
P-Wave : Normal
P-R Interval : Normal
QRS Complex : Normal
ST. Segment : Isoelectric
T. Wave : Normal
Impression : Findings are within normal limit.



PROF. DR. SHAH JAMAL HOSSAIN
MD.Ph.D (Cardiology)
Professor, Dept. of Cardiology
JRR Medical College Hospital, Sylhet
Reg. No : A 13191