

DATE: 08.04.2024

ADD ROLL: 05052

TO WHOM IT MAY CONCERN

THIS IS TO CERTIFY THAT HE **MR. S M LABIB HOSSAIN SHURID**, AGE-19 YRS, CAME FOR MEDICAL CHECK-UP FROM INTERNATIONAL MARITIME ACADEMY (IMA). ON PHYSICAL EXAMINATION AND SOME RELEVANT INVESTIGATIONS HE IS PHYSICALLY AND MENTALLY FIT TO CONTINUE HIS ACADEMIC LIFE.

THIS IS FOR YOUR KIND INFORMATION AND TAKE NECESSARY ACTION PLEASE.



Dr. Mir Md. Raihan

MBBS, (DU) DFM, CCD (Birdem), PGT (Ophth)
Reg- A55144 BGD-016 (MMC)

DG Shipping Bangladesh Approved
Malaysian Medical Council Approved
General Physician
Radical Hospitals Limited

ID NO : 24040186

Patient's Name : S M LABIB HOSSAIN SHURID

Ref. By : Dr. Mir Md. Raihan MBBS,(DU),CCD(BIRDEM),PGT(Eye),DMF-ROLL NO-05052

Specimen : Blood

Date : 08/04/2024

Age : 19Y 0M 30D

Sex : Male

(Relevant estimations were carried out by KT-44 Haematology Analyzer with checked manually)

HAEMATOLOGY REPORT

Parameter	Results	Reference Values	Histogram
Haemoglobin(Hb)	14.3	g/dl	M:12-16, F:10-14.0 g/dl
ESR(Westergren)	07	mm/1st hr	M:0-10, F:0-20 mm/1st hr
TOTAL WBC COUNT	6,800	/cumm	4,000 - 11,000 /cumm
DIFFERENTIAL COUNT			
Neutrophils	55	%	(40 - 75)%
Lymphocytes	33	%	(20-45)%
Monocytes	07	%	(2-10)%
Eosinophils	05	%	(1-6)%
Basophil	00	%	0-1 %
TOTAL CIR. EOSINOPHIL COUNT	340	/cumm	40 - 450 /cumm
TOTAL PLATELET COUNT(PC)	219,000	/cumm	1,50,000-4,50,000 /cumm
MPV	12.8	fL	7.0 -11.0 fL
PDW-CV	17.6	%	10 - 18 %
PCT	0.28	%	0.10 - 0.28
P-LCR	43.6	%	9.00 - 45.00%
P-LCC	95	$\times 10^3/\mu\text{L}$	13 - 129 $\times 10^3/\mu\text{L}$
RBC COUNT	4.92	m/ μL	M: 4.5-6.5, F: 3.8-5.8 m/ μL
HCT/PCV	45.4	%	M: 40-54%, F: 37-47%
MCV	92.4	fL	76-94 fL
MCH	29.1	pg	27-32 pg
MCHC	31.5	g/dL	29-34 g/dL
RDW SD	52	fL	30.0-57.0 fL
RDW CV	17	%	10-16%



WBC CURVE



PLT CURVE



RBC CURVE

Checked By: 

Medical Technologist
Radical Hospital Ltd.
Uttara, Dhaka.


Dr. Sumaiya Khatun
MBBS,MD (Gold Medilist) (BSMMU)
Associate Professor
Dept.Of Microbiology
East West Medical College & Hospital.



Bill No	DIA24040186	Received Date	08/04/2024
Patient's Name	S M LABIB HOSSAIN SHURID		
Patient's Age	19Y 0M 30D	Patient's Sex	Male
Ref. by	Dr. Mir Md. Raihan MBBS,(DU),CCD(BIRDEM),PGT(Eye),DFM		ROLL NO 05052
Sample	BLOOD		

BIOCHEMISTRY REPORT

Test Name	Result	Reference Range
Random Blood Sugar (RBS)	5.2 mmol/L	4.2 – 6.4 mmol/L
Serum Creatinine	0.73 mg/dl	0.3 - 1.3 mg/dl
Serum Bilirubin (Total)	0.49 mg/dl	0.2 - 1.1 mg/dl
Serum AST (SGOT)	18.0 U/L	Up to 37 U/L
HbA1C	5.0 %	4.0- 6.0 %

REMARKS (IF ANY)

IN VIEW OF THE LIVER FUNCTION TEST RESULT, HIS BLOOD IS FREE FROM TOXIC EFFECT OF CHEMICALS.

Checked By

Medical Technologist,
Radical Hospital Ltd.

Dr. Sumaiya Khatun
 MBBS, MD (Microbiology)
 Associate Professor
 Dept. of Microbiology
 East West Medical College and Hospital.

Bill No	DIA24040186	Received Date	08/04/2024
Patient's Name	S M LABIB HOSSAIN SHURID		
Patient's Age	19Y 0M 30D	Patient's Sex	Male
Ref. by	Dr. Mir Md. Raihan MBBS,(DU),CCD(BIRDEM),PGT(Eye),DFM	ROLL NO	05052
Sample	BLOOD		

SEROLOGICAL REPORT

Test Name

Result

HBs Ag (Method : (ICT)	Negative
HIV 1 & 2 (Method : (ICT)	Negative
VDRL	Non-reactive
TB (M.T.)	Negative

Checked By



Medical Technologist.
Radical Hospital Ltd.



Dr. Sumaiya Khatun
 MBBS, MD (Microbiology)
 Associate Professor
 Dept. of Microbiology
 East West Medical College and Hospital.

Bill No	DIA24040186	Received Date	08/04/2024
Patient's Name	S M LABIB HOSSAIN SHURID		
Patient's Age	19Y 0M 30D	Patient's Sex	Male
Ref. by	Dr. Mir Md. Raihan MBBS,(DU),CCD(BIRDEM),PGT(Eye),DFM	ROLL NO	05052
Sample	URINE		

URINE ROUTINE EXAMINATION

PHYSICAL EXAMINATIONMICROSCOPIC EXAMINATION

Quantity	Sufficient	CELLS / HPF	
Color	Straw	RBC	Nil
Appearance	Clear	Pus Cells	0-1/HPF
Sediment	Nil	Epithelial	1-2/HPF

CHEMICAL EXAMINATION CASTS / LPF

Reaction	Acidic	RBC	Nil
Albumin	Nil	WBC	Nil
Sugar	Nil	Epithelial	Nil
Ex.Phosphate	Nil	Granular	Nil
		Hyaline	Nil

ON REQUESTCRYSTALS & OTHERS

Bile Salt	Not Done	Urates	Nil
Bile Pigment	Not Done	Uric Acid	Nil
Ketones	Not Done	Calcium oxalate	Nil
Urobilinogen	Not Done	Amor. Phos	Nil
B.J. Protein	Not Done	Hippurate crystal	Nil

Checked By


  Medical Technologist.
 Radical Hospital Ltd.



Dr. Sumaiya Khatun
 MBBS, MD (Microbiology)
 Associate Professor
 Dept. of Microbiology
 East West Medical College and Hospital.

Bill No	DIA24040186	Received Date	08/04/2024
Patient's Name	S M LABIB HOSSAIN SHURID		
Patient's Age	19Y 0M 30D	Patient's Sex	Male
Ref. by	Dr. Mir Md. Raihan MBBS,(DU),CCD(BIRDEM),PGT(Eye),DFM	ROLL NO	05052
Sample	URINE		

DRUG ABUSE TEST

METHOD: Immunochromato graphic Assay (Rapid one Step Test)

Test Name	Result
-----------	--------

Drug Level of Urine

Cocaine	Negative
Morphine	Negative
Marijuana	Negative
Barbiturates	Negative
Amphetamines	Negative
Phencyclidine	Negative
Alcohol	Negative
Benzodiazepines	Negative
Methadone	Negative
Propoxyphene	Negative

Checked By

Medical Technologist.
Radical Hospital Ltd.



Dr. Sumaiya Khatun

MBBS, MD (Microbiology)

Associate Professor

Dept. of Microbiology

East West Medical College and Hospital.

DEPARTMENT OF RADIOLOGY & IMAGING

ID. No. : 2404186 Receive: 08/04/2024 Print: 08/04/2024
Patient's Name : **S M LABIB HOSSAIN SHURID**
Age : 19 YRS Sex : M
Refd. by : Dr. Mir Md. Raihan MBBS,(DU),CCD(BIRDEM),PGT(Eye),DFM

X-RAY OF CHEST (DIGITAL)

Diaphragm : Both hemidiaphragm are normal in position.
C-P angles are clear.

Heart : Normal in T.D.

Lung : Lung fields are clear.

Bony thorax : Reveals no abnormality.

Comments : Normal chest skiagram.



Prof. Dr. Md. Mojibor Rahman
MBBS, DMRD (Radiology & Imaging)
Head of the Department (Radiology & Imaging)
Sylhet Women's Medical College Hospital

ID: 24020579

08-04-2024 20:17:01

Sm Habib Hossain
Male 29 Years Sherida

HR	: 84	bpm
P	: 116	ms
PR	: 164	ms
QRS	: 84	ms
QT/QTc	: 348/412	ms
P/QRS/T	: 57/58/25	°
RV5/SV1	: 1.334/1.313	mV

Diagnosis Information:
Sinus rhythm
Normal ECG

Report Confirmed by:



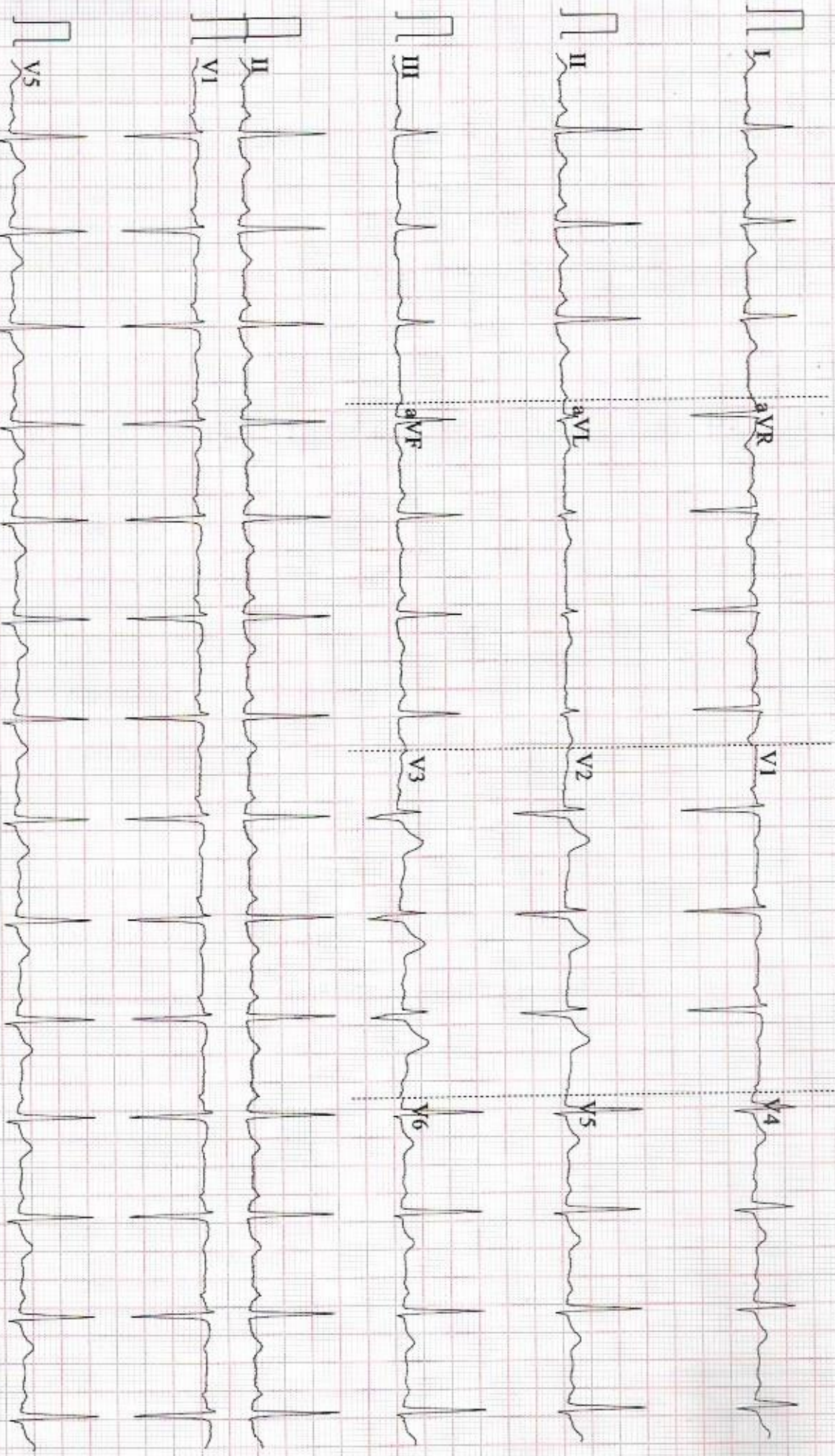

DEPARTMENT OF RADIOLOGY & IMAGING

ID. No. : 24040186 Receive: Print: 08/04/2024
Patient's Name : S M LABIB HOSSAIN SHURID
Age : 19 YRS Sex : M
Refd. by : Dr. Mir Md. Raihan MBBS,(DU),CCD(BIRDEM),PGT(Eye),DFM

ELECTROCARDIOGRAM (E.C.G) REPORT

Rate : 84 b/min
Rhythm : Regular
P-Wave : Normal
P-R Interval : Normal
QRS Complex : Normal
ST. Segment : Is electric
T. Wave : Normal

Impression : Findings are within normal limit.


Dr. Debashish Paul
MBBS, MD (Cardiology)
Associate Professor
Department of Cardiology
Sylhet Women's Medical College Hospital

This report has been electronically signed

Page 1 of 1