

DATE: 22.04.2024

ADD ROLL: 00830

TO WHOM IT MAY CONCERN

THIS IS TO CERTIFY THAT HE **MR. MOHAMMAD AMANAT CHOWDHURY**, AGE-21 YRS, CAME FOR MEDICAL CHECK-UP FROM INTERNATIONAL MARITIME ACADEMY (IMA). ON PHYSICAL EXAMINATION AND SOME RELEVANT INVESTIGATIONS HE IS PHYSICALLY AND MENTALLY FIT TO CONTINUE HIS ACADEMIC LIFE.

THIS IS FOR YOUR KIND INFORMATION AND TAKE NECESSARY ACTION PLEASE.



Dr. Mir Md. Raihan

MBBS, (DU) DFM, CCD (Birdem), PGT (Ophth)

Reg- A55144 BGD-016 (MMC)

DG Shipping Bangladesh Approved

Malaysian Medical Council Approved

General Physician

Radical Hospitals Limited

ID NO : 24040464

Date : 22/04/2024

Patient's Name : MOHAMMAD AMANAT CHOWDHURY

Age : 22Y 1M 20D

Ref. By : Dr. Mir Md. Raihan MBBS,(DU),CCD(BIRDEM),PGT(Eye),DMF-ROLL NO-830

Sex : Male

Specimen : Blood

(Relevant estimations were carried out by KT-44 Haematology Analyzer with checked manually)

HAEMATOLOGY REPORT

Parameter	Results		Reference Values	Histogram
Haemoglobin(Hb)	13.7	g/dl	M:12-16, F:10-14.0 g/dl	

ESR(Westergren)	08	mm/1st hr	M:0-10, F:0-20 mm/1st hr	
TOTAL WBC COUNT	10,400	/cumm	4,000 - 11,000 /cumm	
DIFFERENTIAL COUNT				
Neutrophils	74	%	(40 - 75)%	

Lymphocytes	21	%	(20-45)%	
Monocytes	03	%	(2-10)%	
Eosinophils	02	%	(1-6)%	
Basophil	00	%	0-1 %	
TOTAL CIR. EOSIONOPHIL COUNT	208	/cumm	40 - 450 /cumm	

TOTAL PLATELET COUNT(PC)	240,000	/cumm	1,50,000-4,50,000 /cumm	
MPV	9.1	fL	7.0 -11.0 fL	
PDW-CV	16	%	10 - 18 %	
PCT	0.22	%	0.10 - 0.28	
P-LCR	21.8	%	9.00 - 45.00%	
P-LCC	52	x10 ³ /uL	13 - 129 x10 ³ /uL	
RBC COUNT	6.14	m/uL	M: 4.5-6.5, F: 3.8-5.8 m/uL	
HCT/PCV	44.3	%	M: 40-54%, F: 37-47%	
MCV	72.1	fL	76-94 fL	
MCH	22.4	pg	27-32 pg	
MCHC	31	g/dL	29-34 g/dL	
RDW SD	42	fL	30.0-57.0 fL	
RDW CV	17.2	%	10-16%	

Checked By.....
 Medical Technologist.
 Radical Hospital Ltd.
 Uttara,Dhaka.

Dr. Sumaiya Khatun
 MBBS,MD (Gold Medilist) (BSMMU)
 Associate Professor
 Dept.Of Microbiology
 East West Medical College & Hospital.

Bill No	DIA24040464	Received Date	22/04/2024
Patient's Name	MOHAMMAD AMANAT CHOWDHURY		
Patient's Age	22Y 1M 20D	Patient's Sex	Male
Ref. by	Dr. Mir Md. Raihan MBBS,(DU),CCD(BIRDEM),PGT(Eye),DFM	ROLL NO	830
Sample	BLOOD		

BIOCHEMISTRY REPORT

<u>Test Name</u>	<u>Result</u>	<u>Reference Range</u>
Random Blood Sugar (RBS)	5.1 mmol/L	4.2 – 6.4 mmol/L
Serum Bilirubin (Total)	0.55 mg/dl	0.2 - 1.1 mg/dl
Serum Creatinine	0.75 mg/dl	0.3 - 1.3 mg/dl
Serum AST (SGOT)	20.0 U/L	Up to 37 U/L
HbA1C	5.0 %	4.0- 6.0 %

REMARKS (IF ANY)

IN VIEW OF THE LIVER FUNCTION TEST RESULT, HIS BLOOD IS FREE FROM TOXIC EFFECT OF CHEMICALS.

Checked By

Medical Technologist.
Radical Hospital Ltd.


Dr. Sumaiya Khatun

MBBS, MD (Microbiology)

Associate Professor

Dept. of Microbiology

East West Medical College and Hospital.

Bill No	DIA24040464	Received Date	22/04/2024
Patient's Name	MOHAMMAD AMANAT CHOWDHURY		
Patient's Age	22Y 1M 20D	Patient's Sex	Male
Ref. by	Dr. Mir Md. Raihan MBBS,(DU),CCD(BIRDEM),PGT(Eye),DFM	ROLL NO	830
Sample	BLOOD		

SEROLOGICAL REPORT

Test Name

Result

HBs Ag (Method : (ICT)	Negative
HIV 1 & 2 (Method : (ICT)	Negative
VDRL	Non-reactive
TB (M.T.)	Negative

Checked By

Medical Technologist,
Radical Hospital Ltd.

Dr. Sumaiya Khatun

MBBS, MD (Microbiology)

Associate Professor

Dept. of Microbiology

East West Medical College and Hospital.

Bill No	DIA24040464	Received Date	22/04/2024
Patient's Name	MOHAMMAD AMANAT CHOWDHURY		
Patient's Age	22Y 1M 20D	Patient's Sex	Male
Ref. by	Dr. Mir Md. Raihan MBBS,(DU),CCD(BIRDEM),PGT(Eye),DFM	ROLL NO	830
Sample	URINE		

URINE ROUTINE EXAMINATION

PHYSICAL EXAMINATIONMICROSCOPIC EXAMINATION

Quantity	Sufficient	CELLS / HPF	
Color	Straw	RBC	Nil
Appearance	Clear	Pus Cells	0-1/HPF
Sediment	Nil	Epithelial	0-1/HPF

CHEMICAL EXAMINATION CASTS / LPF

Reaction	Acidic	RBC	Nil
Albumin	Nil	WBC	Nil
Sugar	Nil	Epithelial	Nil
Ex.Phosphate	Nil	Granular	Nil
		Hyaline	Nil

ON REQUESTCRYSTALS & OTHERS

Bile Salt	Not Done	Urates	Nil
Bile Pigment	Not Done	Uric Acid	Nil
Ketones	Not Done	Calcium oxalate	Nil
Urobilinogen	Not Done	Amor. Phos	Nil
B.J. Protein	Not Done	Hippurate crystal	Nil

Checked By

Medical Technologist.
Radical Hospital Ltd.



Dr. Sumaiya Khatun
MBBS, MD (Microbiology)
Associate Professor
Dept. of Microbiology
East West Medical College and Hospital.

Bill No	DIA24040464	Received Date	22/04/2024
Patient's Name	MOHAMMAD AMANAT CHOWDHURY		
Patient's Age	22Y 1M 20D	Patient's Sex	Male
Ref. by	Dr. Mir Md. Raihan MBBS,(DU),CCD(BIRDEM),PGT(Eye),DFM	ROLL NO	830
Sample	URINE		

DRUG ABUSE TEST

METHOD: Immunochromato graphic Assay (Rapid one Step Test)

Test Name	Result
-----------	--------

Drug Level of Urine

Cocaine	Negative
Morphine	Negative
Marijuana	Negative
Barbiturates	Negative
Amphetamines	Negative
Phencyclidine	Negative
Alcohol	Negative
Benzodiazepines	Negative
Methadone	Negative
Propoxyphene	Negative

Checked By

Medical Technologist.
Radical Hospital Ltd.

Dr. Sumaiya Khatun

Dr. Sumaiya Khatun
MBBS, MD (Microbiology)
Associate Professor
Dept. of Microbiology
East West Medical College and Hospital.

DEPARTMENT OF RADIOLOGY & IMAGING

ID. No. : 24040464 Receive: 22/04/2024 Print: 22/04/2024
 Patient's Name : **MOHAMMAD AMANAT CHOWDHURY**
 Age : 21 YRS Sex : M
 Refd. by : Dr. Mir Md. Raihan MBBS, (DU), CCD (BIRDEM), PGT (Eye), DFM

X-RAY OF CHEST (DIGITAL)

Diaphragm : Both hemidiaphragm are normal in position.
 C-P angles are clear.

Heart : Normal in T.D.

Lung : Lung fields are clear.

Bony thorax : Reveals no abnormality.

Comments : Normal chest skiagram.



Prof. Dr. Md. Mojibor Rahman
 MBBS, DMRD (Radiology & Imaging)
 Head of the Department (Radiology & Imaging)
 Sylhet Women's Medical College Hospital

ID: 24020579

22-04-2024 09:15:18

Muhammad Amara
Male 29 Years *Shoubharts*

HR : 87 bpm

P : 104 ms

PR : 128 ms

QRS : 80 ms

QT/QTc : 332/400 ms

P/QRS/T : 75/71/56 °

RV5/SV1 : 1.959/1.418 mV

Diagnosis Information:

Sinus rhythm

Normal ECG

Report Confirmed by:



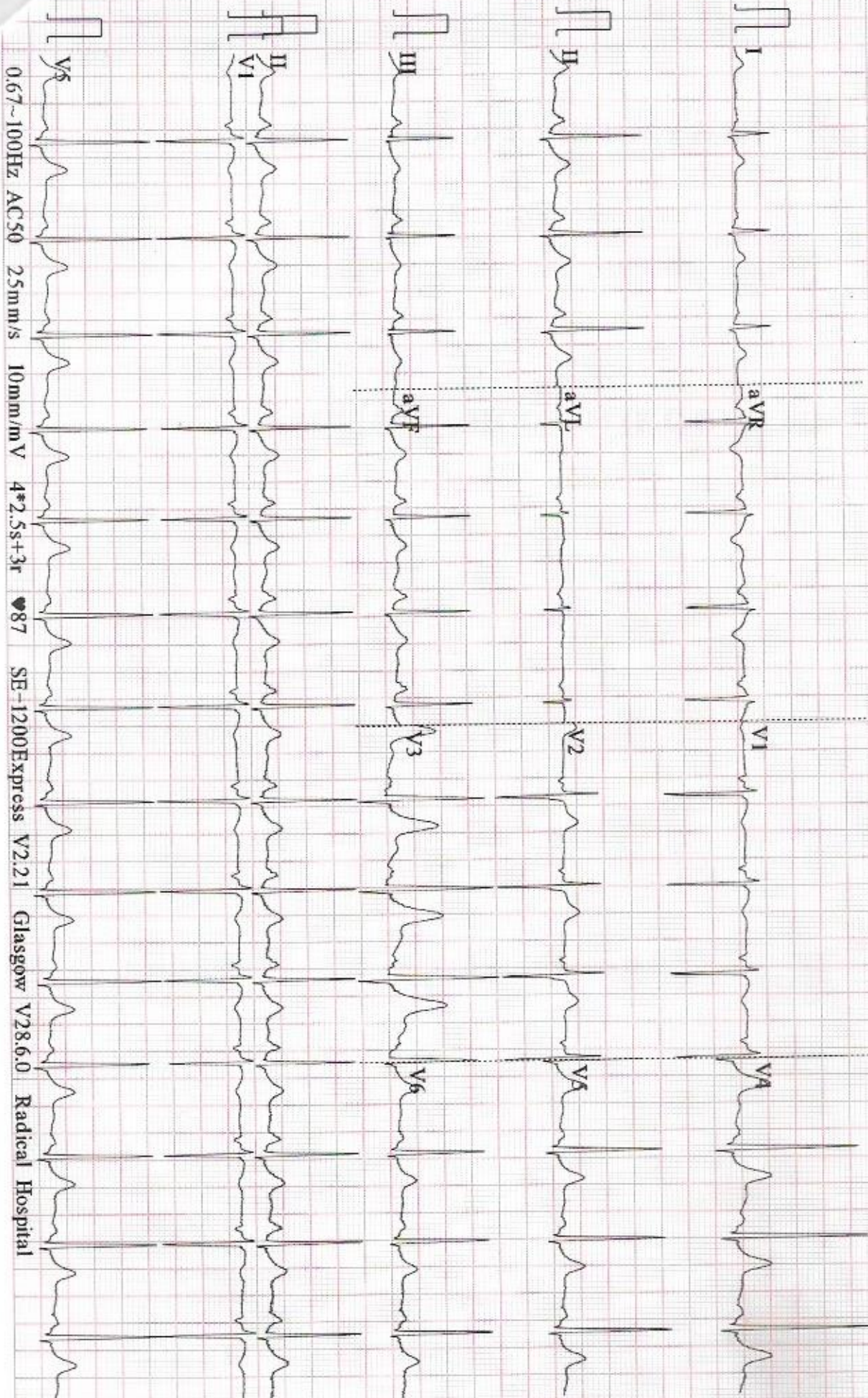

DEPARTMENT OF RADIOLOGY & IMAGING

ID. No. : 24040464 Receive: Print: 22/04/2024
Patient's Name : MOHAMMAD AMANAT CHOWDHURY
Age : 21 YRS Sex : M
Refd. by : Dr. Mir Md. Raihan MBBS,(DU),CCD(BIRDEM),PGT(Eye),DFM

ELECTROCARDIOGRAM (E.C.G) REPORT

Rate : 87 b/min
Rhythm : Regular
P-Wave : Normal
P-R Interval : Normal
QRS Complex : Normal
ST. Segment : Is electric
T. Wave : Normal

Impression : Findings are within normal limit.


Dr. Debashish Paul
MBBS, MD (Cardiology)
Associate Professor
Department of Cardiology
Sylhet Women's Medical College Hospital

This report has been electronically signed

Page 1 of 1