

ID NO : 24030765

Date : 27/03/2024

Patient's Name : MOHAMMAD IMRUL HOSSAIN

Age : 31Y 3M 9D

Ref. By : DR.MIR MD.RAIHAN MBBS,(DU),CCD(BIRDEM),PGT(EYE),DFM- C/O/ 7575

Sex : Male

Specimen : Blood

(Relevant estimations were carried out by KT-44 Haematology Analyzer with checked manually)

HAEMATOLOGY REPORT

Parameter	Results	Reference Values	Histogram
Haemoglobin(Hb)	14.4 g/dl	M:12-16, F:10-14.0 g/dl	

ESR(Westergren)	08 mm/1st hr	M:0-10, F:0-20 mm/1st hr	
TOTAL WBC COUNT	6,600 /cumm	4,000 - 11,000 /cumm	

DIFFERENTIAL COUNT			
Neutrophils	56 %	(40 - 75)%	

Lymphocytes	37 %	(20-45)%	
Monocytes	04 %	(2-10)%	
Eosinophils	03 %	(1-6)%	
Basophil	00 %	0-1 %	
TOTAL CIR. EOSINOPHIL COUNT	198 /cumm	40 - 450 /cumm	
TOTAL PLATELET COUNT(PC)	234,000 /cumm	1,50,000-4,50,000 /cumm	
MPV	12 fL	7.0 -11.0 fL	
PDW-CV	17.1 %	10 - 18 %	
PCT	0.28 %	0.10 - 0.28	
P-LCR	40.2 %	9.00 - 45.00%	
P-LCC	94 x10 ³ /uL	13 - 129 x10 ³ /uL	
RBC COUNT	5.93 m/uL	M: 4.5-6.5, F: 3.8-5.8 m/uL	
HCT/PCV	46.3 %	M: 40-54%, F: 37-47%	
MCV	78.1 fL	76-94 fL	
MCH	24.3 pg	27-32 pg	
MCHC	31.1 g/dL	29-34 g/dL	
RDW SD	44 fL	30.0-57.0 fL	
RDW CV	16.6 %	10-16%	

Checked By: 

Medical Technologist.
Radical Hospital Ltd.
Uttara, Dhaka.


Dr. Sumaiya Khatun
MBBS,MD (Gold Medilist) (BSMMU)
Associate Professor
Dept.Of Microbiology
East West Medical College & Hospital.

Bill No	DIA24030765	Received Date	27/03/2024
Patient's Name	MOHAMMAD IMRUL HOSSAIN		
Patient's Age	31Y 3M 9D	Patient's Sex	Male
Ref. by	Dr. Mir Md. Raihan MBBS,(DU),CCD(BIRDEM),PGT(Eye),DFM	CDC NO	C/O/ 7575
Sample	BLOOD		

BIOCHEMISTRY REPORT

Test Name	Result	Reference Range
Random Blood Sugar (RBS)	5.5 mmol/L	4.2 – 6.4 mmol/L
Serum Bilirubin (Total)	0.54 mg/dl	0.2 - 1.1 mg/dl
Serum AST (SGOT)	20.0 U/L	Up to 37 U/L
HbA1C	5.2 %	4.0- 6.0 %

REMARKS (IF ANY)

IN VIEW OF THE LIVER FUNCTION TEST RESULT, HIS BLOOD IS FREE FROM TOXIC EFFECT OF CHEMICALS.

Checked By

Medical Technologist.
Radical Hospital Ltd.



Dr. Sumaiya Khatun
MBBS, MD (Microbiology)
Associate Professor
Dept. of Microbiology
East West Medical College and Hospital.

Bill No	DIA24030765	Received Date	27/03/2024
Patient's Name	MOHAMMAD IMRUL HOSSAIN		
Patient's Age	31Y 3M 9D	Patient's Sex	Male
Ref. by	Dr. Mir Md. Raihan MBBS,(DU),CCD(BIRDEM),PGT(Eye),DFM	CDC NO	C/O/ 7575
Sample	BLOOD		

SEROLOGICAL REPORT

<u>Test Name</u>	<u>Result</u>
HBs Ag (Method : (ICT)	Negative
HIV 1 & 2 (Method : (ICT)	Negative
VDRL	Non-reactive

Checked By

Medical Technologist.
Radical Hospital Ltd.

Dr. Sumaiya Khatun

MBBS, MD (Microbiology)

Associate Professor

Dept. of Microbiology

East West Medical College and Hospital.

Bill No	DIA24030765	Received Date	27/03/2024
Patient's Name	MOHAMMAD IMRUL HOSSAIN		
Patient's Age	31Y 3M 9D	Patient's Sex	Male
Ref. by	Dr. Mir Md. Raihan MBBS,(DU),CCD(BIRDEM),PGT(Eye),DFM	CDC NO	C/O/ 7575
Sample	URINE		

DRUG ABUSE TEST

METHOD: Immunochromato graphic Assay (Rapid one Step Test)

Test Name	Result
-----------	--------

Drug Level of Urine

Cocaine	Negative
Morphine	Negative
Marijuana	Negative
Barbiturates	Negative
Amphetamines	Negative
Phencyclidine	Negative
Alcohol	Negative
Benzodiazepines	Negative
Methadone	Negative
Propoxyphene	Negative

Checked By


Medical Technologist.
Radical Hospital Ltd.


Dr. Sumaiya Khatun
MBBS, MD (Microbiology)
Associate Professor
Dept. of Microbiology
East West Medical College and Hospital.

Bill No	DIA24030765	Received Date	27/03/2024
Patient's Name	MOHAMMAD IMRUL HOSSAIN		
Patient's Age	31Y 3M 9D	Patient's Sex	Male
Ref. by	Dr. Mir Md. Raihan MBBS,(DU),CCD(BIRDEM),PGT(Eye),DFM	CDC NO	C/O/ 7575
Sample	URINE		

URINE ROUTINE EXAMINATION

PHYSICAL EXAMINATIONMICROSCOPIC EXAMINATION

Quantity	Sufficient	CELLS / HPF	
Color	Straw	RBC	Nil
Appearance	Clear	Pus Cells	0-1/HPF
Sediment	Nil	Epithelial	1-2/HPF

CHEMICAL EXAMINATION CASTS / LPF

Reaction	Acidic	RBC	Nil
Albumin	Nil	WBC	Nil
Sugar	Nil	Epithelial	Nil
Ex.Phosphate	Nil	Granular	Nil
		Hyaline	Nil

ON REQUESTCRYSTALS & OTHERS

Bile Salt	Not Done	Urates	Nil
Bile Pigment	Not Done	Uric Acid	Nil
Ketones	Not Done	Calcium oxalate	Nil
Urobilinogen	Not Done	Amor. Phos	Nil
B.J. Protein	Not Done	Hippurate crystal	Nil

Checked By

Medical Technologist.
Radical Hospital Ltd.


Dr. Sumaiya Khatun
 MBBS, MD (Microbiology)
 Associate Professor
 Dept. of Microbiology
 East West Medical College and Hospital.

REF: SUMMIT LNG

DATE: 27/03/2024

M/S. HAQUE & SONS LTD.
RUMMANA HAQUE TOWER
1267/A, GOSHAIL DANGA
AGRABAD C/A, CHITTAGONG.

EYE EXAMINATION REPORT

NAME: MOHAMMAD IMRUL HOSSAIN

RANK: 4TH ENG

CDC NO: C/O/7575

VISUAL ACUITY:

RIGHT

LEFT

UNAIDED

6/6

6/6

AIDED

COLOUR VISION: NORMAL / ~~BLIND~~OPINION : ~~UNFIT~~ / FIT FOR EMPLOYMENT ON BOARD

Dr. Mir Md. Raihan
MBBS, PGT (Ophthalmology)
Assistant Registrar (EX)
East west Medical College & Hospital

performed initial ECG

Male 32 years

12-1-12
88 bpm
PR : 108 ms
QRS : 150 ms
QT/QTc : 140/412 ms
P/QRS/T : 53/38/29 °
RV5/SV1 : 1.399/1.567 mV

Diagnosis / Interpretation:
Sinus Rhythm
Normal ECG

Report Confirmed by:



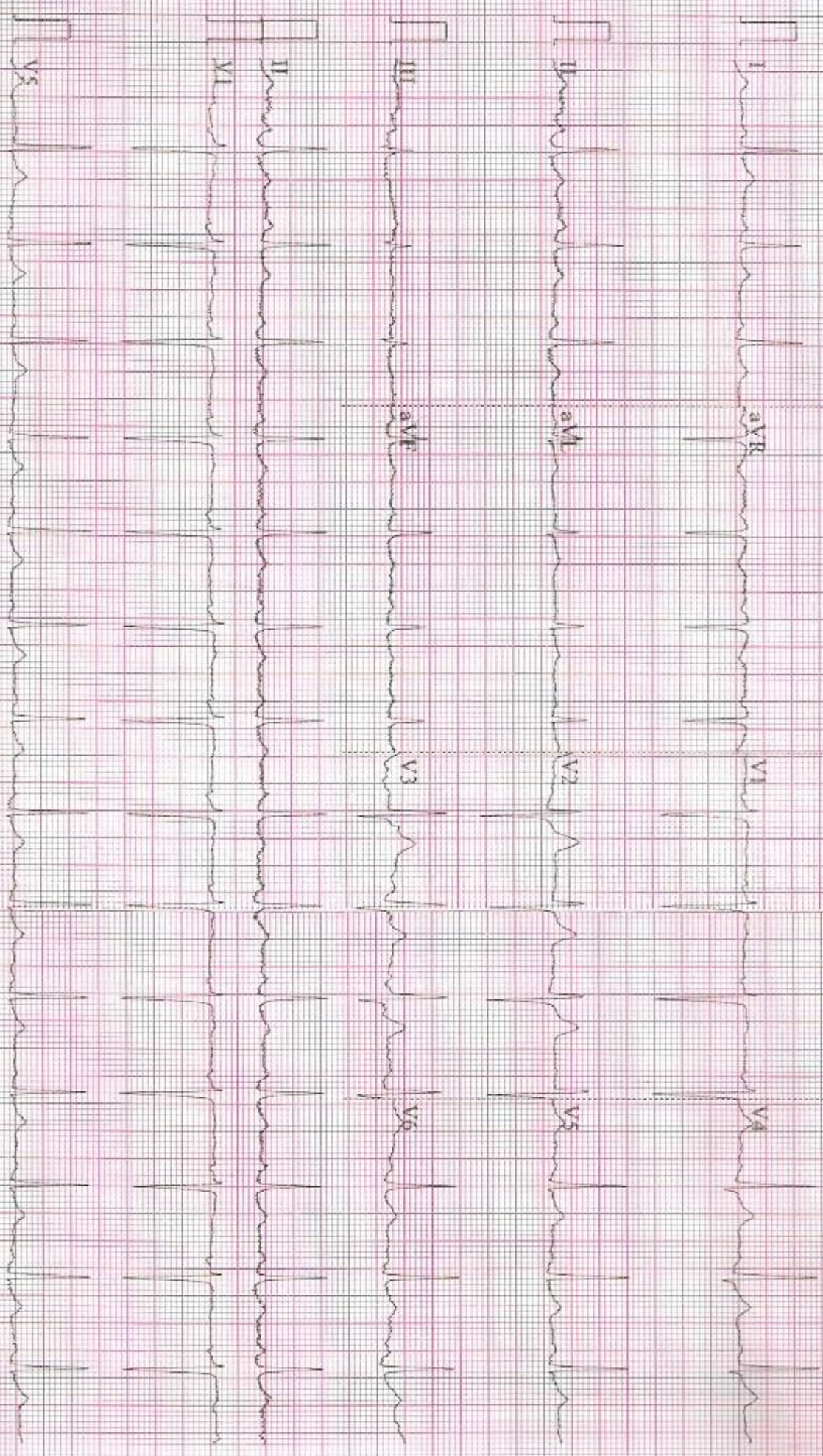

0.05 100Hz AC 50 25mm/s 100mmV 4*2.5+3t W88 SE-1200Express V2.2.1 Glasgow V28.6.0 Radical Hospital

DEPARTMENT OF RADIOLOGY & IMAGING

ID. No. : 24030765 Receive: 27/03/2024 Print: 27/03/2024
Patient's Name : **MOHAMMAD IMRUL HOSSAIN**
Age : 31 YRS Sex : M
Refd. by : Dr. Mir Md. Raihan MBBS,(DU),CCD(BIRDEM),PGT(Eye),DFM

X-RAY OF CHEST (DIGITAL)

Diaphragm : Both hemidiaphragm are normal in position.
C-P angles are clear.

Heart : Normal in T.D.

Lung : Lung fields are clear.

Bony thorax : Reveals no abnormality.

Comments : Normal chest skiagram.



Prof. Dr. Md. Mojibor Rahman
MBBS. DMRD (Radiology & Imaging)
Head of the Department (Radiology & Imaging)
Sylhet Women's Medical College Hospital

This report has been electronically signed.

Page of 1

Bill No	DIA24030765	Received Date	27/03/2024
Patient's Name	MOHAMMAD IMRUL HOSSAIN	Delivery Date	4/04/2024
Patient's Age	31Y 3M 9D	Patient's Sex	Male
Ref. by	Dr. Mir Md. Raihan MBBS, (DU), CCD(BIRDEM), PGT(Eye), DFM CDC NO: C/O/7575		
Sample	BLOOD		

QuantiFERON-TB Gold (TB-IGRA) TEST REPORT

Investigation	Result
QuantiFERON -TB Gold(TB-IGRA)	Negative

Method : ELISA

Interpretation:

1. In this sample positive control (P) is 536.3, Negative control (N) is 7.20, Patient value (T) is 7.37 pg/ml. Result calculation are done according to WANTAI TB -IGRA test protocol.
2. This assay can not be differentiate between latent infection and active tuberculosis.
3. False negative may be obtained if sample is taken prior to development of immune response.
4. Negative result does not preclude the possibility of mycobacterium tuberculosis infection.

-----End of Report -----

Checked By

Medical Technologist
Radical Hospitals Ltd.


Dr. Sumaiya Khatun
MBBS, MD (Microbiology)
Associate Professor
Dept. of Microbiology
East West Medical College and Hospital