

## HAQUE & SONS LTD.

Accredited By BMDC

Accreditation No. A 55144

### MEDICAL EXAMINATION CERTIFICATE

PATIENT	CONTROL	NUMBER:
	201750	

IRNAME NO.A.5	FIRST NA			I	MIDDLE NAME		77
RAHMAN			ID.			MOSHFIQUR	
ACE AND DATE OF BIRTH	PASSPO	RT NUMBER			SEAMAN'S BOO	K NUMBER	
NAOGAON 2-May-1985 TIONALITY: BANGLADESHI SEX			68126			CO4488	
RMANENT HOME ADDRESS:	: ☑ Male	☐ Female	VESSEL T		M. TANKER TRAI		
L: SHAHAPUR, P.O: BALUBHORA, F	S NAOGAON	DIST- NAC	CAON	CONTA	CT NUMBER :	01710-219427	(SELF)/0
NGLADESH	.s. NAOGAON,	DIST: NAU	GAON,	RANK :		CHIEF EN	GINEER
Have you ever had any of the following	conditions?						
Condition	YES	NO I	Condit	tion		YES	NO
1 Eye/vision problem				problems			B-
2 High blood pressure	D			smoke?			
3 Heart/vascular disease				tion/surgery		ū	P
4 Heart surgery	[]	13		sy/seizures			
5 Varicose veins		of		ess/fainting			
6 Asthma/bronchitis		ET .	228 8 8	f conscious	ness	(D)	0
7 Blood disorder		M		atric proble		0	了
8 Diabetes		R	25 Depres			( ) 2	1
9 Thyroid problem	D	12		ted suicide	70	11/0/	U
10 Digestive disorder		B		f memory	-	100	TI.
11 Kidney problem		P		e problem	-1: 1)	15	G/
12 Skin problem		u		headache	5   1	VU a	19
13 Allergies	E1	19		se/throat p		- 0	PPR
14 Infectious/contagious disease	es 🗆	D/		ted mobility			0.
15 Hernia		D'		roblems			0
16 Genital disorders	U	R	33 Amputa				
	wered "yes", plea	asc give deta	34 Fractur	res/dislocat	ions	VES	NO.
If any of the above questions were answ	wered "yes", plea	ase give deta	34 Fractur	The second second	ions	YES	NO +
Additional questions  Have you ever been signed of 36 Have you ever been hospitalis	wered "yes", plea ff as sick or repa sed?	ase give deta	34 Fractur	The second second	ions	YES	NO ]
Additional questions  Have you ever been signed of Have you ever been hospitalis Have you ever been declared	wered "yes", plea ff as sick of repa sed? unfit for sea duty	ase give deta triated from a	34 Fractui	The second second	ions	YES	8 d d 00
Additional questions  Have you ever been signed of Have you ever been hospitalis Have you ever been declared Have you ever been declared Have your medical certificate ever	wered "yes", plea f as sick or repa sed? unfit for sea duty ver been restrict	ase give deta triated from a y? ed or revoked	34 Fractui	es/dislocat	ions	YES	88998
Additional questions  Have you ever been signed of Have you ever been hospitalis Have you ever been declared Has your medical certificate e	wered "yes", plea if as sick or repa sed? unfit for sea duty ver been restrict any medical prob	triated from a  y? ed or revoked blems, diseas	34 Fractulis. ship?	es/dislocat		YES	8 d d 00
Additional questions  Have you ever been signed of Have you ever been hospitalis Have you ever been declared Have you ever been declared Has your medical certificate ever been declared Are you aware that you have a	wered "yes", plea if as sick or repa sed? unfit for sea duty ver been restrict any medical prob to perform the	triated from a  y? ed or revoked blems, diseas	34 Fractulis. ship?	es/dislocat		YES	88998
Additional questions  Have you ever been signed of Have you ever been hospitalis Have you ever been declared Have you ever been declared Has your medical certificate even been hospitalis Are you aware that you have a do no you feel healthy and fit Are you allergic to any medical	wered "yes", plea if as sick or repa sed? unfit for sea duty ver been restrict any medical prob to perform the	triated from a  y? ed or revoked blems, diseas	34 Fractulis. ship?	es/dislocat		YES	रिदयन देव
Additional questions  Have you ever been signed of Have you ever been hospitalis Have you ever been declared Are you aware that you have a Do you feel healthy and fit Are you allergic to any medical comments:	wered "yes", plea if as sick or repa sed? unfit for sea duty ver been restrict any medical prob to perform the outions?	triated from a  y? ed or revoked blems, diseas duties of you	34 Fractul ils. ship? 12 es or illnesses r designated po	es/dislocat		YES	0 8 6 8 6 9 50
Additional questions  35 Have you ever been signed of Have you ever been hospitalis 37 Have you ever been declared 38 Have you ever been declared 38 Has your medical certificate even and the service of	ff as sick or repa sed? unfit for sea duty ver been restrict any medical prob to perform the outlons?	triated from a  y? ed or revoked blems, diseas duties of you	34 Fractulis. ship? d? es or illnesses'r designated po	es/dislocat		YES	0 \$ 6 d d d ox
Additional questions  35 Have you ever been signed of Have you ever been hospitalis 37 Have you ever been declared 38 Have you ever been declared 38 Have you ever been declared 39 Are you aware that you have a Do you feel healthy and fit Are you allergic to any medical Comments:	ff as sick or repa sed? unfit for sea duty ver been restrict any medical prob to perform the outlons?	triated from a  y? ed or revoker elems, diseas duties of you  TY ON BO otion medicat	34 Fractulis. ship? d? es or illnesses' r designated prions?	es/dislocat		YES	0 \$ 6 d d d ox
Additional questions  35 Have you ever been signed of 36 Have you ever been hospitalis 37 Have you ever been declared 38 Have you ever been declared 49 Are you aware that you have a 40 Do you feel healthy and fit 41 Are you allergic to any medical comments:	ff as sick or repa sed? unfit for sea duty ver been restrict any medical prob to perform the outlons?	triated from a  y? ed or revoker elems, diseas duties of you  TY ON BO otion medicat	34 Fractulis. ship? d? es or illnesses' r designated prions?	es/dislocat		YES	0 8 6 8 9 9 50
Additional questions  35 Have you ever been signed of 36 Have you ever been hospitalis 37 Have you ever been declared 38 Has your medical certificate e 39 Are you aware that you have a 40 Do you feel healthy and fit 41 Are you allergic to any medical comments:	ff as sick or repa sed? unfit for sea duty ver been restrict any medical prob to perform the outlons?	triated from a  y? ed or revoker elems, diseas duties of you  TY ON BO otion medicat	34 Fractulis. ship? d? es or illnesses' r designated prions?	es/dislocat		YES	0 8 6 8 9 9 50
Additional questions  35 Have you ever been signed of 36 Have you ever been hospitalis 37 Have you ever been declared 38 Has your medical certificate e 39 Are you aware that you have a 40 Do you feel healthy and fit 41 Are you allergic to any medical comments:	ff as sick or repa sed? unfit for sea duty ver been restrict any medical prob to perform the outlons?	triated from a  y? ed or revoker elems, diseas duties of you  TY ON BO otion medicat	34 Fractulis. ship? d? es or illnesses' r designated prions?	es/dislocat		YES	NO SO SO
Additional questions  35 Have you ever been signed of 36 Have you ever been hospitalis 37 Have you ever been declared 38 Has your medical certificate e 39 Are you aware that you have a 40 Do you feel healthy and fit 41 Are you allergic to any medical comments:  42 Are you taking any non-prescrif yes, please list the medications taken	ff as sick or repaided? unfit for sea dutyour been restrict any medical probto perform the outlons?  FIT FOR DUTY	triated from a y? ed or revoked blems, diseas duties of you  TY ON BO otion medicate e(s) and dose	34 Fractularity in Ship?  d? es or illnesses or designated point of the ship?  ARD SHIP ions?  age(s)	es/dislocat	ipation?	YES	10 5 9 9 9 9 9 9 9 9 9 9 9 9 9 9 9 9 9 9
Additional questions  35 Have you ever been signed of 36 Have you ever been hospitalis 37 Have you ever been declared 38 Has your medical certificate e 39 Are you aware that you have a 40 Do you feel healthy and fit 41 Are you allergic to any medical comments:  42 Are you taking any non-prescrif yes, please list the medications taken hereby authorize the release of all my	ff as sick or repaided? unfit for sea dutyour been restrict any medical probto perform the strions?  FIT FOR DUTYON and the purpose and the purpose previous medical previous me	triated from a  y? ed or revoked blems, diseas duties of you  TY ON BO  otion medicate e(s) and dose	34 Fracturills.  ship?  d? es or illnesses's r designated points? age(s)	es/dislocat	ipation?	YES	NO P B B B B B B B B B B B B B B B B B B
Additional questions  35 Have you ever been signed of 36 Have you ever been hospitalis 37 Have you ever been declared 38 Has your medical certificate e 39 Are you aware that you have a 40 Do you feel healthy and fit 41 Are you allergic to any medical comments:  42 Are you taking any non-prescrif yes, please list the medications taken thereby authorize the release of all my to Dr. Mir Md. Raihan (approved medical)	ff as sick or repaided? unfit for sea dutyour been restrict any medical probto perform the strions?  FIT FOR DUTY into or prescript and the purpose previous medical practioner) I	triated from a  y? ed or revoked blems, diseas duties of you  TY ON BO  ption medicate e(s) and dose al records from also certify the	34 Fracturills.  ship?  d? es or illnesses's r designated points? age(s)	es/dislocat	ipation?	YES	NO TO TO TO THE STATE OF THE ST
Additional questions  35 Have you ever been signed of 36 Have you ever been hospitalis 37 Have you ever been declared 38 Has your medical certificate e 39 Are you aware that you have a 40 Do you feel healthy and fit 41 Are you allergic to any medical Comments:  42 Are you taking any non-prescrif yes, please list the medications taken thereby authorize the release of all my to Dr. Mir Md. Raihan (approved medical)	ff as sick or repaided? unfit for sea dutyour been restrict any medical probto perform the strions?  FIT FOR DUTY into or prescript and the purpose previous medical practioner) I	triated from a  y? ed or revoked blems, diseas duties of you  TY ON BO  ption medicate e(s) and dose al records from also certify the	34 Fracturills.  ship?  d? es or illnesses's r designated points? age(s)	es/dislocat	ipation?	YES	NO TO TO THE STREET
Additional questions  35 Have you ever been signed of 36 Have you ever been hospitalis 37 Have you ever been declared 38 Have you ever been declared 39 Are you aware that you have a 40 Do you feel healthy and fit 41 Are you allergic to any medical Comments:  42 Are you taking any non-prescrif yes, please list the medications taken thereby authorize the release of all my to Dr. Mir Md. Raihan (approved medical disqualify me from my employment, ber	ff as sick or repaided?  If as sick or repaided?  In a	triated from a  y? ed or revoked blems, diseas duties of you  TY ON BO  ption medicate e(s) and dose al records from also certify the	34 Fracturills.  ship?  d? es or illnesses's r designated points? age(s)	es/dislocat	ipation?	YES	NO S C C C C C C C C C C C C C C C C C C
Additional questions  35 Have you ever been signed of 36 Have you ever been hospitalis 37 Have you ever been declared 38 Has your medical certificate er 39 Are you aware that you have a 40 Do you feel healthy and fit 41 Are you allergic to any medical Comments:  42 Are you taking any non-prescrif yes, please list the medications taken thereby authorize the release of all my to Dr. Mir Md. Raihan (approved medical signality me from my employment, between the comments of the	ff as sick or repaided?  If as sick or repaided?  In a	triated from a  y? ed or revoked blems, diseas duties of you  TY ON BO  ption medicate e(s) and dose al records from also certify the	34 Fracturills.  ship?  d? es or illnesses's r designated points? age(s)	es/dislocat	ipation?	YES	NO TO TO THE STREET
Additional questions  35 Have you ever been signed of 36 Have you ever been hospitalis 37 Have you ever been declared 48 Has your medical certificate e 39 Are you aware that you have a 40 Do you feel healthy and fit 41 Are you allergic to any medical Comments:  42 Are you taking any non-prescriff yes, please list the medications taken thereby authorize the release of all my to Dr. Mir Md. Raihan (approved medical signature of Seafarer	ff as sick or repaided?  If as sick or repaided?  In a	triated from a  y? ed or revoked blems, diseas duties of you  TY ON BO  ption medicate e(s) and dose al records from also certify the	34 Fracturills.  ship?  d? es or illnesses's r designated points? age(s)	es/dislocat	ipation?	YES	NO TO TO THE STREET
Additional questions  35 Have you ever been signed of 36 Have you ever been hospitalis 37 Have you ever been declared 38 Has your medical certificate e 39 Are you aware that you have a 40 Do you feel healthy and fit 41 Are you allergic to any medical comments:  42 Are you taking any non-prescrif yes, please list the medications taken to Dr. Mir Md. Raihan (approved medical disqualify me from my employment, ber 10 Md. Mo. Mo. Falue Falue 10 Md. Mo. Mo. Falue Falue 10 Md. Examination of Seafarer DICAL EXAMINATION	ff as sick or repaided?  If as sick or repaided?  In a	triated from a  y? ed or revoked blems, diseas duties of you  TY ON BO  otion medicate e(s) and dosa al records from also certify the	34 Fracturills.  ship?  d? es or illnesses's r designated points? age(s)	es/dislocat	ipation?	YES	NO TO TO TO THE STATE OF THE ST
Additional questions  35 Have you ever been signed of 36 Have you ever been hospitalis 37 Have you ever been declared 38 Has your medical certificate e 39 Are you aware that you have a 40 Do you feel healthy and fit 41 Are you allergic to any medical comments:  42 Are you taking any non-prescrif yes, please list the medications taken to Dr. Mir Md. Raihan (approved medical disqualify me from my employment, being the modern of Seafarer DICAL EXAMINATION  Weight Height (cm) 6	ff as sick or repaised? unfit for sea dutyor been restrict any medical probto perform the ations?  FIT FOR DUTYOR DUTYOR AND TO THE PROPERTY AND THE PROPERTY A	triated from a  y? ed or revoked blems, diseas duties of you  TY ON BO  ption medicate e(s) and dose al records from also certify the second of the second o	34 Fractulis.  ship?  d? es or illnesses's r designated polymore.  ARD SHIP ions? age(s)  m any health properties at my history column.	es/dislocat	s, health institution ove is true and an	YES  O  O  Ins and public authory false statement	NO TO TO THE STREET
Additional questions  35 Have you ever been signed of 36 Have you ever been hospitalis 37 Have you ever been declared 38 Has your medical certificate e 39 Are you aware that you have a 40 Do you feel healthy and fit 41 Are you allergic to any medical Comments:  42 Are you taking any non-prescrif yes, please list the medications taken to Dr. Mir Md. Raihan (approved medical disqualify me from my employment, ber 10 Md. Mc. Mc. Mc. Mc. Mc. Mc. Mc. Mc. Mc. Mc	ff as sick or repaised? unfit for sea dutyour been restrict any medical probto perform the ations?  FIT FOR DUTY into or prescript and the purpose previous medical practioner) I nefits and claims	triated from a  y? ed or revoked blems, diseas duties of you  TY ON BO  otion medicate e(s) and dose al records from also certify the  Blood Press  Audiomet	34 Fractularity a ship?  17 es or illnesses'r designated poly  18 page (s)  19 page (s)  19 page (s)  19 page (s)  10 page (s)  11 page (s)  12 page (s)  13 page (s)  14 page (s)  15 page (s)  16 page (s)  17 page (s)  18 page (s)  19 page	es/dislocat	s, health institution ove is true and an Diastolic \$70 mm	YES  O  O  Ins and public authory false statement	NO S S S S S S S S S S S S S S S S S S S
Additional questions  35 Have you ever been signed of 36 Have you ever been hospitalis 37 Have you ever been declared 38 Have you ever been declared 39 Are you aware that you have a 40 Do you feel healthy and fit 41 Are you allergic to any medical Comments:  42 Are you taking any non-prescrif yes, please list the medications taken if yes, please list the yes, please list the medications taken if yes, please list the yes, plea	ff as sick or repaired?  If as sick or repaire	triated from a  y? ed or revoked blems, diseas duties of you  TY ON BO  ption medicate e(s) and dose al records from also certify the second of the second o	34 Fractularity a ship?  17 es or illnesses'r designated poly  18 page (s)  19 page (s)  19 page (s)  19 page (s)  10 page (s)  11 page (s)  12 page (s)  13 page (s)  14 page (s)  15 page (s)  16 page (s)  17 page (s)  18 page (s)  19 page	es/dislocat	s, health institution ove is true and an Diastolic \$\infty\$ Two	YES  O  O  Ins and public authory false statement  PULSE:   est equate	NO S S S S S S S S S S S S S S S S S S S
Additional questions  35 Have you ever been signed of 36 Have you ever been hospitalis 37 Have you ever been declared 38 Has your medical certificate e 39 Are you aware that you have a 40 Do you feel healthy and fit 41 Are you allergic to any medical comments:  42 Are you taking any non-prescrif yes, please list the medications taken to Dr. Mir Md. Raihan (approved medical disqualify me from my employment, ber 10 Md. Mo. Mo. Signature of Seafarer DICAL EXAMINATION  Weight Hearing by Audiometry	ff as sick or repaired?  If as sick or repaire	triated from a  y? ed or revoked olems, diseas duties of you obtain medicate e(s) and dose all records from also certify the second of the sec	34 Fractularity a ship?  17 es or illnesses'r designated poly  18 page (s)  19 page (s)  19 page (s)  19 page (s)  10 page (s)  11 page (s)  12 page (s)  13 page (s)  14 page (s)  15 page (s)  16 page (s)  17 page (s)  18 page (s)  19 page	es/dislocat	s, health institution ove is true and an Diastolic VIV	YES  O  O  Ins and public authory false statement  PULSE:   est equate	NO S S S S S S S S S S S S S S S S S S S

		Vis	sual acuity				Visual f	ields
-	***************************************	naided		Aided		Non	mal	Defective
Distant	Right eye	Left eye	Right eye	Left eye	[Disks			
Near	000	606		-	Right ey Left eye		_	
0.00	meets the sta	andard laid do	wn in STCW Code	e Section A-1/0				
Colour vision	as per STCV	V CODE Secti	ion A-1/9: ——-t	Normal	Doubtful		efective	
Date of last of	olour vision te	est: Date (day	/month/year <mark>0_1_/</mark>	wj.:7.	=			
	# A C T			ormal			No	rmal Abnorma
Head					cose veins			
Sinuses, nose	e, throat				cular (inc. pedal p	50.01 (T.C.) (1)		0
Mouth/teeth				☐ Abde	omen and viscera			
Ears (general	i)		17	☐ Herr	nia		89 3	
Tympanic me	embrane			Anu:	s (not rectal exam	)		P 11
Eyes			8 (	☐ G-U	system			P D
Opthalmosco	ру		D- 1		er and lower extre	emities		
Pupils	m Alle		H I		ne (C/S, T/S and L			B D
Eye moveme	nt		19		rologic (full brief)	p. 10 2 8 11		B' []
Lungs and ch			T I		chiatric			000
Breast exami					eral appearance			RIL
Heart			1 -1 16	□ Skin				IT \ \II
ricuit.					Pos.	7	11/	2/12
ESULTS OF A	NCILLARY F	OTANIMAX	NS				44	
Chest X-Ray	the second secon	MAN		AL (LIVER FUN	ICTION TEST)	Marijuana	I   Posi	tive Negative
ECG		Will so	BILIRUBIN	1 0		Alcohol Test.		tive Negative
2.00	BLOOD R/E	11/2	SGPT	0	20	URINE R/E	C111 031	Wegative
DC(differentia		na	SGOT	-	2	OMNE IVE	OTHERS	11000
		1012		4500 01 00110	400	LID-A-		
HAEMOGLO		14.3		AND ALCOHO		HBsAg	The second second	ctiv Nonreacti
ESR (WESTE	ERGREN)	05	Morphine			HIV / AIDS Test		ctiv Et Nonreact
WBC		5200	Amphetamine			VDRL	□ Rea	ctiv ET Nonreact
BLOOI	D GLUCOSE	LEVEL.	Phencyclidine	and the second s	and the second s	Blood Type	1	(100)
RANDOM		3.6	Barbiturates			Psychological Exa		MAD
HBA1C		5.2%	Cocaine	Positive	Negative	Others(KUB Ultrasour	nd)	レカロ
ereby I declare	that I am in k	nowledge of t	the contents of the	Physical exan	ninations:			
	an Palimen	11/1		MD MOSHE	IQUR RAHMAN		0	1 APR 2024
nd moules		3.00			f Seafarer		_	Date
				INGING OF	Gearaici			
gnature of Sear seessment of the basis of the saminee medical	farer fitness for s he examinee	's personal de			n and the diagnost	tic test results reco		
gnature of Sea ssessment of the the basis of the	farer fitness for s he examinee	's personal de	claration, my clini t for lookout duties			Not fit for look	kout duties	e, I declare the
gnature of Sear esessment of the basis of the aminee medical	farer fitness for s he examinee	's personal de	claration, my clini t for lookout duties	5 Engine s	sorvice	Not fit for look	kout duties	e, I declare the Other services
gnature of Sear essessment of the basis of the raminee medical	farer fitness for s he examinee	's personal de	claration, my clini for lookout duties	Engine s	sorvice	Not fit for look	kout duties	Other services
gnature of Sea ssessment of to the basis of the	farer fitness for s he examinee	's personal de	claration, my clini t for lookout duties	5 Engine s	sorvice	Not fit for look	kout duties	e, I declare the Other services
gnature of Sear ssessment of the nation that the same of the caminee medical	farer fitness for s he examinee ally	's personal de	claration, my clini for lookout duties ck service	Engine s	sovice	Not fit for look	kout duties	Other services
gnature of Seatessessment of the hasis of the seafarer frindanger the hesis	farer fitness for s he examinee ally  Without ree from any alth of other	s personal de Fit Dec restrictions medical condi	claration, my clini for lookout duties ck service	Engine s  Engine s  With	sovice hi restrictions	Not fit for look	kout duties	Other services
ssessment of the same medical state of the seafarer front anger the here	fitness for s he examinee ally  Without ree from any alth of other ions (e.g., sp	restrictions medical condipersons on bo	claration, my clini for lookout duties k service	Engine s  Engine s  With	sovice hi restrictions	Not fit for look	kout duties	Other services
gnature of Seatessessment of the hasis of the seafarer frindanger the hesis	fitness for s he examinee ally  Without ree from any alth of other ions (e.g., sp	restrictions medical condipersons on bo	claration, my clini t for lookout duties ck service  chick service chick	Engine s  Engine s  With	sovice hi restrictions	Not fit for look	rer unfit for	Other services
ssessment of the same medical state of the seafarer front anger the here	fitness for s he examinee ally  Without ree from any alth of other ions (e.g., sp	restrictions medical condipersons on bo	claration, my clini t for lookout duties ck service  chick service chick	Engine s  Engine s  With	sovice hi restrictions	Not fit for look	kout duties	Other services
ssessment of the same medical state of the seafarer front anger the head session taken by restrict of the seafarer front anger the head session taken by restrict of the seafarer front anger the head session taken by restrict of the seafarer front anger the head session taken by restrict of the seafarer front anger the head session taken by restrict of the seafarer front and the seafarer	fitness for s he examinee ally  Without ree from any alth of other ions (e.g., sp	restrictions medical condipersons on bo	claration, my clini t for lookout duties ck service  chick service chick	Engine s  Engine s  With	h restrictions	Not fit for look	rer unfit for	Other services

In Accordance with Medical Examination (Seafarers) Convention (1946(Nog 78)) and STCW 1978/1996 as Amended, MLC 2006

1 DG Shipping Bangladesh Approved
General Physician
Raoical Hospitals Limited

Revision Date : 24th July 2022

	MEDICAL CER	TIFICATE FOR	PERSONNEL SERVICE	ON BOARD
SURNAME: RAHMA	AN	GIVI	EN NAME (S): MD. MOSHF	IQUR
DATE OF BIRTH:		PLACE	OF BIRTH	SEX
DAY 2	MONTH 5 YEAR	1985 CITY	NAOGAON COUNTRY	BANGLADESH MALE 7 FEMALE
POSITION ON BOAF	RD:	MAILIN	G ADDRESS OF APPLICAN	
MASTER DECK OFFICER			K-B, # ROAD-5, HOUSE-147	ř.
DECK OFFICER ENGINEERING OFFI	ICEB [X		A6, BASHUNDHARA R/A, DHAKA,	
RADIO OPERATOR			LADESH.	
RATING				
DECLARATION OF	THE AUTHORIZED PHYSIC	CIAN	12	IATIO ANTONIO DE ANTON
	VISION		COLOR TEST TYPE	HEARING
	WITHOUT GLASSES	WITH GLASSES	ВООК	
RIGHT EYE	600	_	LANTERN	RIGHT EAR MM
			YELLOW MAY RED MAY	
LEFT EYE	616.	_	GREEN MAY BLUEMAY	LEFT EAR M
Confirmation that idea	ntification documents were o	checked at the point of	examination: YES NO	
Hearing meets the sta	andards in STCW Code, Se	ction A-1/9? YES	NO NOT APLICAB	LE
Unaided hearing satis	sfactory? YES NO			
Visual acuity meets s	tandards in STCW Code, Se	ection A-1/9? YES	NO 🗆	
Colour vision meets s	standards in STCW Code, S	ection A-1/9? YES	No □	
10 10 10	quired every six years)	t-o-		
Date of the last colou	r vision test: (Day/Month/Ye	ar) 0,1 APR	2024	
Text of En	ct lenses necessary to meet		ndards? YES NOT	
Able for watchkeeping				
Is applicant taking an	y non-prescription or prescri	iption medications? YE	S NO	
Is the seafarer free fre		cely to be aggravated b		seafarers unfit for such service or to
Hereby I declare that	I am in knowledge of the co	intents of the Physical	Examination.	
22	N	MD. MOSHFIQUR R	RAHMAN	1-Apr-2024
med moufag	up formen.			. , . , . ,
Signature of	Applicant	Name of Applica	ant	Date
CIRCLE APPROPI	ATE CHOICE: (HE / SHE	E) IS FOUND TO BE	(FIT NOT FIT) FOR DUTY	AS A (MASTER / DECK OFFCIER / DLLOWING) RESTRICTIONS:
		FIT FOR DUTY O		-109-110
NAME AND DEGREE			B.S.(D.U.), REG. NO. A-551	44
ADDRESS: REDICAL	HOSPITALS LIMITED, 35, S	HAH MAKHDUM AVEN	UE, SECTOR-12, UTTARA, DHAK	A-1230, BANGLADESH.
NAME OF PHYSICIA	N'S CERTIFICATING AUTH	HORITY: DG SHIPPIN	NG BANGLADESH	
DATE OF ISSUE PHY	YSICIAN'S CERTIFICATE!	06-05-2014	· White	
SICALATURE OF DUA	Fu		OF PHYSICIAN:	0 1 APR 2024
SIGNATURE OF PHY		31 MAR 2026	11/2	DATE:
EXPIRY DATE OF CI		AT A SECTION OF THE S	Banglet	
			compliance with the requiremen led and the Maritime Labour Cor	
	DR. MIR. MD.	FOR MALES AND		

M8BS (UU), DFM, CCU (Birdem), PGT (Opish) BMDC A 55144, MMC-BGD-016 DG Shipping Bangladesh Approved General Physician Radical Hospitals Limited



# HAQUE & SONS LTD.



Rummana Haque Tower, 1267/A, Goshaildanga, Agrabad C/A, Chattogram, Bangladesh. Tel: +88 02333316214-6

Name	MD. MOSHFIQUR RAHMAN	Date	1-Apr-2024
Age	38	Sex	MALE
Passport No	B00068126	CDC No	CO4488
Sample	BLOOD	Rank	CHIEF ENGINEER

## BIOCHEMISTRY REPORT COMPARE

Vessel Name:	GINGA OCELOT	GINGA LION	
	After Sign-Off	Before Sign-On	Reference Range
Date of Report	24-12-2022	09-04-2824	-
Serum Bilirubin	0.52	0.60	0.2 - 1.1 mg/dl
Serum S.G.O.T/A.S.T	19	24	Up to 37 U/L
Serum S.G.P.T.	22	27	Up to 42 U/L

DOCTOR'S REMARKS:

No Restrictions



Doctor Seal & Signature

DR. MIR. MD. RAIHAN
MESS (DU) DFM. CCD (Birdem), PGT (Ophth)
BMDC A-55144, MMC-BGD-016
DG Shipping Bangladesh Approved
General Physician

Radical Hospitals Limited Revision Date : 24th July 2022



ID NO : 24040007

01/04/2024 Date

Patient's Name: MD.MOSHFIQUR RAHMAN

38Y 10M 30 Age

: DR.MIR MD.RAIHAN MBBS,(DU),CCD(BIRDEM),PGT(EYE),DFM-C/O/4488

Male

Specimen

: Blood

Sex

## (Relevent estimations were carried out by KT-44 Haematology Analyzer with checked manually)

#### HAEMATOLOGY REPORT

Parameter	Re	esul <b>ts</b>	Reference Values	Histogram
Haemoglobin(Hb)	14.3	g/di	M:12-16, F:10-14.0 g/dl	.ds.
ESR(Westergren)	05	mm/1st hr	M:0-10, F:0-20 mm/1st hr	
TOTAL WBC COUNT	5,200	/cumm	4,000 - 11,000 /cumm	4 4
DIFFERENTIAL COUNT	0.5000.000			
Neutrophils	54	%	(40 - 75)%	and/SSEREESERSE
Lymphocytes	36	%	(20-45)%	WBC CURVE
Monocytes	06	%	(2-10)%	
Eosinophils	04	%	(1-6)%	ille
Basophil	00	%	0-1 %	
TOTAL CIR. EOSIONOPHIL COUNT	208	/cumm	40 - 450 /cumm	
TOTAL PLATELET COUNT(PC)	239,000	/cumm	1,50,000-4,50,000 /cumm	
MPV	9.5	fL	7.0 -11.0 fL	
PDW-CV	16.2	%	10 - 18 %	PLT CURVE
PCT	0.23	%	0.10 - 0.28	. L. OUNT
P-LCR	23.2	%	9.00 - 45.00%	A
P-LCC	55	x10^3/uL	13 - 129 x10^3/uL	A
RBC COUNT	5.21	m/ul	M: 4.5-6.5, F: 3.8-5.8 m/ul	
HCT/PCV	46.1	%	M: 40-54%, F: 37-47%	
MCV	88.5	fL	76-94 fL	
MCH	27.4	pg	27-32 pg	RBC CURVE
MCHC	31	g/dL	29-34 g/dL	NDC CORVE
RDW SD	46	fL	30.0-57.0 fL	
	040 <u>22</u> 00 <u>2</u> 8		40 4004	

10-16%

15.4

Checked By Medical Technologist. Redical Hospital Ltd. Uttara, Dhaka.

RDW CV

Dr. Sumaiya Khatun MBBS,MD (Gold Medilist) (BSMMU) Associate Professor Dept Of Microbiology East West Medical College & Hospital.



Bill No	DIA24040007	Received D	ate 01/04/	2024
Patient's Name	MD MOSHFIQUR RAHMAN	1,1000,100 B	01/04/	2024
Patient's Age	38Y 10M 30	Par	tient's Sex	Male
Ref. by	Dr. Mir Md. Raihan MBBS,(DU),CCD(BIRD	1945-1947	CDC NO	C/O/4488
Sample	BLOOD	,, ,,,,,,,,,,,,,,,,,,,,,,,,,,,,,,,,,,,,	ODCINO	C/O/4400

# BIOCHEMISTRY REPORT

Test Name	Result	Reference Range
Random Blood Sugar (RBS)	5.6 mmol/l	4.2 – 6.4 mmol/l
Serum Bilirubin (Total)	0.60 mg/dl	0.2 - 1.1 mg/dl
Serum AST (SGOT)	24.0 U/L	Up to 37 U/L
Serum ALT (SGPT)	27.0 U/L	Up to 40 U/L
HbA1C	5.2 %	4.2 - 6.7 %

#### REMARKS (IF ANY)

IN VIEW OF THE LIVER FUNCTION TEST RESULT, HIS BLOOD IS FREE FROM TOXIC EFFECT OF CHEMICALS.

Checked

Medical Technologist. Radical Hospital Ltd. Dr. Sumarya Khatun MBBS, MD (Microbiology) Associate Professor Dept. of Microbiology East West Medical College and Hospital.



Bill No	DIA24040007	Pagainad Da	-t- 04/04	10001
Patient's Name	MD MOSHFIQUR RAHMAN	Received Da	ate 01/04/	2024
Patient's Age	38Y 10M 30	Pati	ent's Sex	Male
Ref. by	Dr. Mir Md. Raihan MBBS,(DU),CCD(BIRDEM),PG	T/Eve) DEM	September 2000	Male
Sample	BLOOD	T(Lye),DFW	CDC NO	C/O/4488

# SEROLOGICAL REPORT

<u>Test Name</u>	Result
HBs Ag (Method : (ICT)	Negative
HIV 1 & 2 (Method : (ICT)	Negative
VDRL	Non-reactive

OOD GROUPING RESULT	/	
ABO Blood Group	"A" (+ve)	
Rh (D)Factor	Positive	

CheckerBy

Medical Technologist. Radical Hospital Ltd. Dr. Sumaiya Khatun

MBBS, MD (Microbiology)

Associate Professor

Dept. of Microbiology

East West Medical College and Hospital.



Bill No	DIA24040007	Received Date 0		01/04/2	2024
Patient's Name	MD MOSHFIQUR RAHMAN			0.10.112	
Patient's Age	38Y 10M 30		Patient's Sex		Male
Ref. by	Dr. Mir Md. Raihan MBBS,(DU),CCD(BIRDEN	/I),PGT(Eye),DFN	И С	DC NO	C/O/4488
Sample	URINE				0.0.1100

#### URINE ROUTINE EXAMINATION

# PHYSICAL EXAMINATIONMICROSCOPIC EXAMINATION

Quantity	Sufficient	CELLS / HPF	
Color	Straw	RBC	Nil
Appearance	Clear	Pus Cells	1-2/HPF
Sediment	Nil	Epithelial	1-2/HPF

### CHEMICAL EXAMINATION CASTS / LPF

Reaction	Acidic	RBC	Nil
Albumin	Nil	• WBC	Nil
Sugar	Nil	Epithelial	Nil
Ex.Phosphate	Nil	Granular	Nil
		Hyaline	Nil

### ON REQUESTCRYSTALS & OTHERS

Bile Salt	Not Done	Urates	Nil	
Bile Pigment	Not Done	Uric Acid	Nil	
Ketones	Not Done	Calcium oxalate	Nil	
Urobilinogen	Not Done	Amor. Phos	Nil	
B.J. Protein	Not Done	Hippurate crystal	Nil	

CheckerBy

Medical Technologist. Radical Hospital Ltd. Dr. Sumafya Khatun MBBS, MD (Microbiology) Associate Professor Dept. of Microbiology East West Medical College and Hospital.

**Test Name** 



Bill No	DIA24040007	Received Da	ate 01/04/	2024
Patient's Name	MD MOSHFIQUR RAHMAN			
Patient's Age	38Y 10M 30	Pat	ient's Sex	Male
Ref. by	Dr. Mir Md. Raihan MBBS,(DU),CCD(BIRDEM),Po	GT(Eye),DFM	CDC NO	C/O/4488
Sample	URINE			2.077700

### DRUG ABUSE TEST

METHOD: Immunochromato graphic Assay (Rapid one Step Test)

Cocaine	Negative
Morphine	Negative
Marijuana	Negative
Barbiturates	Negative
Amphetamines	Negative
Phencyclidine	Negative
Alcohol	Negative
Benzodiazepines	Negative
Methadone	Negative
Propoxyphene	Negative

Result

Checked By

Medical Technologist. Radical Hospital Ltd. Dr. Sustaiya Khatun
MBBS, MD (Microbiology)
Associate Professor
Dept. of Microbiology
East West Medical College and Hospital.



REF: MT. GINGA LION

DATE: 01/04/2024

M/S. HAQUE & SONS LTD. RUMMANA HAQUE TOWER 1267/A, GOSHAIL DANGA AGRABAD C/A, CHITTAGONG.

## EYE EXAMINATION REPORT

NAME: MD MOSHFIQUR RAHMAN RANK: CH.ENG CDC NO: C/O/4488

VISUAL ACUITY:

RIGHT

LEFT

GLL

UNAIDED

AIDED

COLOUR VISION:

1

OPINION

UNFIT / FIT FOR EMPLOYMENT ON BOARD

Dr. Mir Md. Raihan MBBS, PGT (Ophthalmology)

Assistant Registrar (EX)

East west Medical College & Hospital



Patient ID	24040007	Voucher No	
Test Name	USG OF KUB	Delivery Date	01/04/2024
Patient Name	MD.MOSHFIQUR RAHMAN		0110412024
Age	39 Yrs	Sex	Male
Refd. By	Dr. Mir Md. Raihan MBBS,(DU),CCD(BIRDEM),PGT(Eye),DFM		

#### THANK YOU FOR THE COURTESY OF THIS REFERRAL

RT KIDNEY: - Is normal in size regular in shape and position. Bipolar length – 10.4cm. The cortical echogenicity are normal with clear cortico–medullar differentiation. The cortical thicknesses are normal. The renal sinus shows normal echogenicity and thickness.
P-C systems are not dilated.

LT KIDNEY: - Is normal in size regular in shape and position. Bipolar length – 10.5 cm. The cortical echogenicity are normal with clear cortico–medullar differentiation. The cortical thicknesses are normal. The renal sinus shows normal echogenicity and thickness.

P-C systems are not dilated.

URETER: There is no dilatation in both ureter .

URINARY BLADDER: Is well filled. Wall thickness is regular and within normal limit.

No intravesicle lesion is seen

PROSTATE: Normal in size, volume is- 12.7cc regular in shape. Echogenicity is homogenous.
No area of calcification is seen.

COMMENT: Suggestive of Normal study.

Dr. Asma Ahmed MBBS,CMU,DMU

PGT(Gynae &Obs) Advanced Training on TVS

Consultant Sonologist





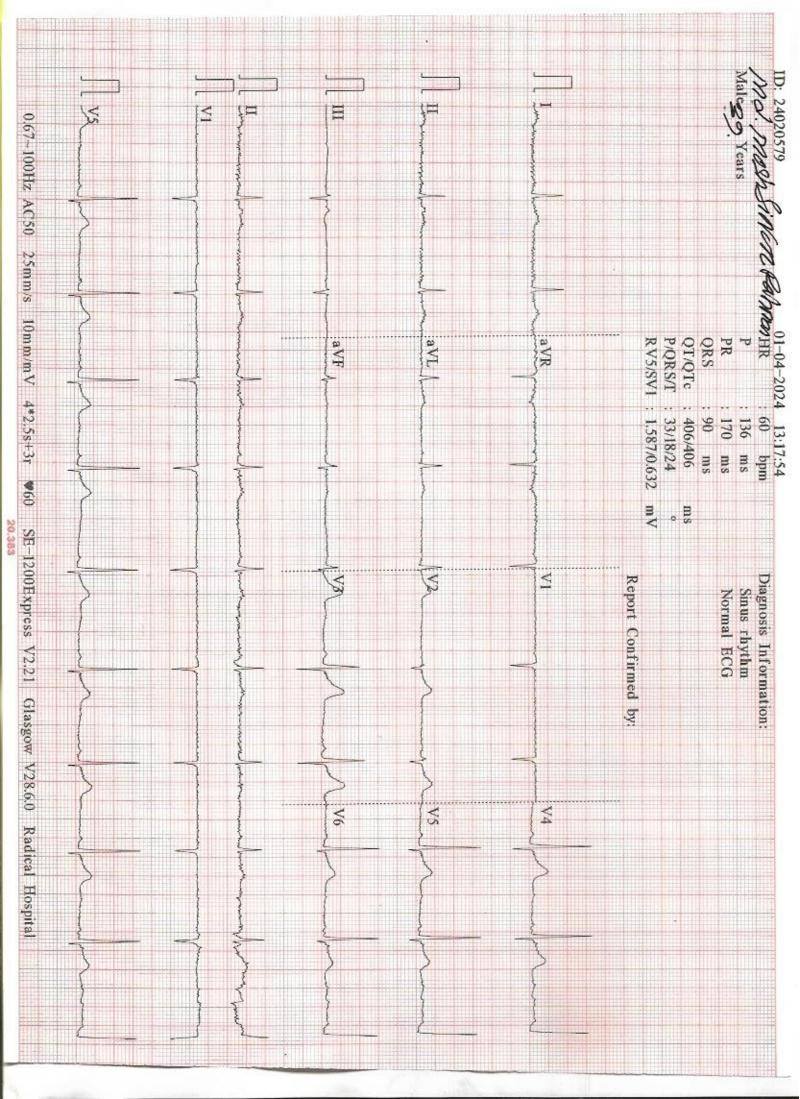

### **DEPARTMENT OF RADIOLOGY & IMAGING**

ID. No.

24040007

Receive:01/04/2024

Print: 01/04/2024

Patient's Name

MD MOSHFIQUR RAHMAN

30 VPC

Sex

M

Refd. by

Age

55 11(5

Dr. Mir Md. Raihan MBBS,(DU),CCD(BIRDEM),PGT(Eye),DFM

### X-RAY OF CHEST (DIGITAL)

Diaphragm

: Both hemidiaphragm are normal in position.

C-P angles are clear.

Heart

: Normal in T.D.

Lung

: Lung fields are clear.

Bony thorax

Reveals no abnormality.

Comments

Normal chest skiagram.

Prof. Dr. Md. Mojibor Rahman

MBBS. DMRD (Radiology & Imaging) Head of the Department (Radiology & Imaging) Sylhet Women's Medical College Hospital

### INTERNATIONAL CERTIFICATE OF VACCINATION OR REVACCINATION AGAINST CHOLERA

Date of birth 02 05 | 1985 Sex This is to certify that whose signature follows md moufigue ruman. has on the date indicated been vaccinated or revaccinated against Cholera Date Signature and Professional Approved Stamp status of vaccinator MIR. MD. RAIHAN MBBS (DU), DFM, CCD (Birdem), PGT (Ophth) BMDC A-55144, MMC-BGD-016 DG Shipping Bangtadesh Approved General Physician Radical Hospitals Limited. Uttara, Dhalo 01 AFR 2024 FOR VAC MPRS (DITA DEM CCD (Budew) PGT (Doluth) Averus DEC 1 A 55144 MAG EGO 016 Ottare, Obako CC Unit ing Enrighteen Approved Radical Fluephous Limited. 3 3 4 4 5 5 6 7 7 8 8

Continued overleaf Suite our erso